

Are your MRI contrast agents cost-effective?

Learn more about generic Gadolinium-Based Contrast Agents.



FRESENIUS
KABI

caring for life

AJNR

Application of ^{62}Cu -Diacetyl-Bis (N⁴-Methylthiosemicarbazone) PET Imaging to Predict Highly Malignant Tumor Grades and Hypoxia-Inducible Factor-1 α Expression in Patients with Glioma

This information is current as of April 17, 2024.

K. Tateishi, U. Tateishi, M. Sato, S. Yamanaka, H. Kanno, H. Murata, T. Inoue and N. Kawahara

AJNR Am J Neuroradiol 2013, 34 (1) 92-99

doi: <https://doi.org/10.3174/ajnr.A3159>

<http://www.ajnr.org/content/34/1/92>

Application of ^{62}Cu -Diacetyl-Bis (N^4 -Methylthiosemicarbazone) PET Imaging to Predict Highly Malignant Tumor Grades and Hypoxia-Inducible Factor-1 α Expression in Patients with Glioma

K. Tateishi, U. Tateishi, M. Sato, S. Yamanaka, H. Kanno, H. Murata, T. Inoue, and N. Kawahara



ABSTRACT

BACKGROUND AND PURPOSE: Hypoxic tissue evaluation in glioma is important for predicting treatment response and establishing antihypoxia therapy. In this preliminary study, ^{62}Cu -ATSM PET was used to determine its validity as a biomarker for distinguishing tumor grade and tissue hypoxia.

MATERIALS AND METHODS: ^{62}Cu -ATSM PET was performed in 22 patients with glioma, and the ^{62}Cu -ATSM SUV_{max} and T/B ratio were semiquantitatively evaluated. ^{62}Cu -ATSM uptake distribution was qualitatively evaluated and compared with MR imaging findings. HIF-1 α expression, a hypoxia marker, was compared with ^{62}Cu -ATSM uptake values.

RESULTS: The ^{62}Cu -ATSM SUV_{max} and T/B ratio were significantly higher in grade IV than in grade III gliomas ($P = .014$ and $.018$, respectively), whereas no significant differences were found between grade III and grade II gliomas. At a T/B ratio cutoff threshold of 1.8, ^{62}Cu -ATSM uptake was predictive of HIF-1 α expression, with 92.3% sensitivity and 88.9% specificity. The mean T/B ratio was also significantly higher in HIF-1 α -positive glioma tissue than in HIF-1 α -negative tissue ($P = .001$). Using this optimal threshold of T/B ratio, ^{62}Cu -ATSM PET showed regional uptake in 61.9% (13/21) of tumors within the contrast-enhanced region on MR imaging, which was significantly correlated with presence of a necrotic component ($P = .002$).

CONCLUSIONS: Our results demonstrated that ^{62}Cu -ATSM uptake is relatively high in grade IV gliomas and correlates with the MR imaging findings of necrosis. Moreover, the ^{62}Cu -ATSM T/B ratio showed significant correlation with HIF-1 α expression. Thus, ^{62}Cu -ATSM appears to be a suitable biomarker for predicting highly malignant grades and tissue hypoxia in patients with glioma.

ABBREVIATIONS: ^{62}Cu -ATSM = ^{62}Cu -diacetyl-bis (N^4 -methylthiosemicarbazone); ^{18}F -FMISO = ^{18}F -fluoromisonidazole; HIF-1 α = hypoxia-inducible factor-1 α ; pO_2 = partial pressure of oxygen; ROC = receiver operating characteristic; SUV = standard uptake value; T/B ratio = tumor/ background ratio; WHO = World Health Organization

Gliomas are common treatment-resistant primary CNS tumors.¹ The 2007 WHO classification defines diffusely infiltrative astrocytic tumors with cytologic atypia as grade II, those showing anaplasia and mitotic activity as grade III, and those with microvascular proliferation and/or necrosis as glioblastomas (grade IV).² Although glioblastomas are highly vascularized hu-

man tumors, their microcirculation is functionally insufficient compared with metabolic demand, leading to relative tissue hypoxia and necrosis.^{3,4} The hypoxic microenvironment confers increased radiation therapy and chemotherapy resistance.⁴

Several approaches have been attempted to detect tissue hypoxia in glioma. To validate the tissue hypoxia in glioma, direct oxygen measurement is a promising technique. Direct measurement of tumor oxygenation using polarographic electrodes revealed that the oxygen pressure in tumor was lower than that in the surrounding tissue.⁵ However, this technique is invasive and technically demanding, and only a few studies have been performed.^{5,6} On the other hand, advances in noninvasive molecular imaging approaches using PET have provided alternatives to assess tumor hypoxia. In hypoxic PET imaging, one of the most popular radiotracers in glioblastoma has been ^{18}F -FMISO.^{7,8} However, ^{18}F -FMISO has several limitations, such as slow clearance and low tissue uptake, depending on the high lipophilicity and slow kinetics.⁹ Therefore, alternative radiotracers for hypoxic

Received February 13, 2012; accepted after revision March 27.

From the Departments of Neurosurgery (K.T., M.S., H.K., H.M., N.K.) and Radiology (U.T., T.I.), Graduate School of Medicine, Yokohama City University, Yokohama, Japan; and Department of Pathology (S.Y.), Yokohama City University Hospital, Yokohama, Japan.

This study was partly supported by the Japan Advanced Molecular Imaging Program (J-AMP) from the Japan Science and Technology Agency, Saitama, Japan.

Please address correspondence to Nobutaka Kawahara, MD, PhD, Department of Neurosurgery, Graduate School of Medicine, Yokohama City University, 3-9 Fukuura, Kanazawa-ku, Yokohama, Kanagawa 236-0004, Japan; e-mail: nkawa@yokohama-cu.ac.jp

Indicates open access to non-subscribers at www.ajnr.org

<http://dx.doi.org/10.3174/ajnr.A3159>

Table 1: Clinical characteristics of patients with glioma

Case No.	Age (years), Sex		Histologic Diagnosis ^a	Tumor Diagnosis	Previous RT	Location
	Age	Sex				
1	30, F		AOA, grade III	New		Rt frontal
2	61, F		GB, grade IV	New		Rt temporal
3	53, M		DA, grade II	Rec	No	Lt parietal
4	50, M		AA, grade III	Rec	Yes	Lt thalamus
5	66, F		AOD, grade III	New		Lt thalamus
6	69, F		GB, grade IV	New		Lt parietal
7	66, F		AOD, grade III	New		Lt frontal
8	28, F		GB, grade IV	New		Rt frontal
9	23, F		OA, grade II	New		Rt frontal
10	60, M		AOD, grade III	Rec	No	Rt parietal
11	63, F		GB, grade IV	Rec	Yes	Rt temporal
12	75, F		GB, grade IV	New		Rt occipital
13	42, F		OA, grade II	Rec	No	Rt frontal
14	79, F		GB, grade IV	Rec	Yes	Rt frontal
15	59, M		GB, grade IV	New		Rt frontal
16	69, F		DA, grade II	New		Lt frontal
17	41, M		AOA, grade III	Rec	Yes	Lt parietal
18	75, M		GB, grade IV	New		Lt temporal
19	37, F		AOA, grade III	New		Lt frontal
20	71, F		GB, grade IV	Rec	Yes	Lt parietal
21	59, F		GB, grade IV	New		Lt temporal
22	65, F		GB, grade IV	Rec	Yes	Lt frontal

Note:—AA indicates anaplastic astrocytoma; AOA, anaplastic oligoastrocytoma; AOD, anaplastic oligodendrogloma; DA, diffuse astrocytoma; F, female; GB, glioblastoma; Lt, left; M, male; New, new lesion; OA, oligoastrocytoma; Rec, recurrent; Rt, right; RT, radiation therapy.

^a Histologic diagnosis and grading according to the 2007 WHO classification.

imaging such as ⁶²Cu-ATSM and FRP-170 1-(2-[¹⁸F]fluoro-1-[hydroxymethyl]ethoxy)methyl-2-nitroimidazole, a hydrophilic 2-nitroimidazole analog, have been developed.¹⁰

Cu-ATSM has a suitable molecular size and lipophilicity for penetrating tumor cells, and is proposed as a promising hypoxic tracer for PET.^{11,12} In vivo studies have demonstrated that tissue Cu-ATSM uptake is dependent on oxygen concentration.^{11,13} Recent human studies on lung, cervical, and head and neck cancers demonstrated the utility of Cu-ATSM PET in hypoxic imaging.¹⁴⁻¹⁸ In glioma, Cu-ATSM uptake is also considered to predict tissue hypoxia in an experimental animal model.^{11,19,20} To our knowledge, however, no clinical studies to assess its significance in glioma have been reported. Therefore, we investigated ⁶²Cu-ATSM PET to evaluate its ability to predict tumor grade, to validate it histologically by HIF-1 α immunostaining as a hypoxic imaging tracer, and to compare it with MR findings of necrosis in patients with glioma.

MATERIALS AND METHODS

Patients

Between December 2010 and October 2011, we performed preoperative ⁶²Cu-ATSM PET and MR imaging in 22 consecutive pathologically confirmed glioma patients (6 men and 16 women aged 23–79 years; mean age, 56.4 \pm 16.3 years). Thirteen patients were newly diagnosed and 9 patients had recurrence. Among recurrent cases, 6 of the 9 patients had received radiation therapy. All recurrent lesions were found on the operated side. Tumors were graded according to the 2007 WHO classification as follows: 4 grade II gliomas (2 diffuse astrocytomas and 2 oligoastrocytomas), 7 grade III gliomas (1 anaplastic astrocytoma, 3 anaplastic oligodendroglomas, and 3 anaplastic oligoastrocytomas), and 11 grade IV gliomas (11 glioblastomas).

Table 2: Summary of tumor grades, ⁶²Cu-ATSM uptake values, MR findings, and HIF-1 α expression

Case No.	WHO Grade	⁶² Cu-ATSM			Enhancement on MRI	HIF-1 α Expression ^a
		SUV _{max}	SUV _{mean} \pm SD	T/B Ratio		
1	III	0.51	0.38 \pm 0.07	0.7	E	Negative
2	IV	4.33	1.79 \pm 0.58	9.7	E+N	Positive
3	II	0.59	0.43 \pm 0.10	0.7	None	Negative
4	III	0.92	0.59 \pm 0.14	1.8	E	Positive
5	III	0.73	0.51 \pm 0.09	2.3	E+N	Negative
6	IV	1.84	1.30 \pm 0.21	2.5	E+N	Positive
7	III	1.02	0.73 \pm 0.24	1.6	E	Negative
8	IV	1.15	0.76 \pm 0.14	2.0	E+N	Positive
9	II	0.44	0.32 \pm 0.07	1.0	E	Negative
10	III	1.01	0.58 \pm 0.16	1.5	E	Negative
11	IV	2.04	1.29 \pm 0.17	1.9	E+N	Positive
12	IV	1.17	0.84 \pm 0.10	3.0	E+N	Positive
13	II	0.67	0.33 \pm 0.09	1.3	E	Negative
14	IV	1.32	0.96 \pm 0.09	4.3	E+N	Positive
15	IV	1.35	0.84 \pm 0.19	1.9	E+N	Positive
16	II	1.59	0.80 \pm 0.14	1.8	E	Positive
17	III	0.46	0.30 \pm 0.05	0.4	E	Negative
18	IV	1.62	0.69 \pm 0.17	1.5	E+N	Positive
19	III	1.46	0.80 \pm 0.13	1.3	E	Negative
20	IV	1.54	0.77 \pm 0.09	1.9	E+N	Positive
21	IV	1.82	0.91 \pm 0.15	2.6	E+N	Positive
22	IV	0.94	0.68 \pm 0.17	2.3	E+N	Positive

Note:—E indicates contrast enhancement without necrosis; E+N, contrast enhancement with necrosis; None, no enhancement; SUV_{max}, maximum standard uptake value; SUV_{mean}, mean standard uptake value.

^a Negative indicates <5% HIF-1 α -positive cells; positive indicates \geq 5% HIF-1 α -positive cells.

Table 1 summarizes patient clinical characteristics. Our institutional review board approved the study, and written informed consent was obtained from all patients.

Preparation of ⁶²Cu-ATSM

⁶²Cu-glycine (no-carrier-added ⁶²Cu) solution was obtained from a ⁶²Zn/⁶²Cu generator system supplied by the National Institute of Radiologic Sciences (Chiba, Japan). ⁶²Cu-ATSM tracer was prepared by mixing 5 mL ⁶²Cu-glycine solution with 0.2 mL ATSM solution (0.5 mmol/L in dimethyl-sulfoxide) in a sterilized vial. Unlabeled Cu-ATSM was used for retention time determination. Radiochemical purities of ⁶²Cu-ATSM samples were confirmed by high-performance liquid chromatography before initial injections.

Image Acquisition

A whole-body PET/CT scanner (Aquiduo PCA-7000B; Toshiba Medical Systems, Tokyo, Japan) with a CT component having a 16-row detector was used. An image quality phantom (NEMA NU 2–2001) was used for cross-calibration, as such phantoms are widely used and can estimate optimum acquisition times. For PET/CT, low-dose CT data were acquired at 120 kVp using an auto-exposure control system, a beam pitch of 0.875 or 1, and a 1.5- or 2-mm \times 16-row mode. No iodinated contrast material was administered. After intravenous bolus injection of approximately 740 MBq ⁶²Cu-ATSM, patients were placed in a supine “arm-up” position. Dynamic data acquisition was performed between 0 and 40 minutes. PET/CT images were reconstructed for data acquired during the last 10 minutes (30–40 minutes) to minimize the effect of cerebral blood flow. The following acquisition settings were used: 3D data acquisition mode; 180 seconds/bed;

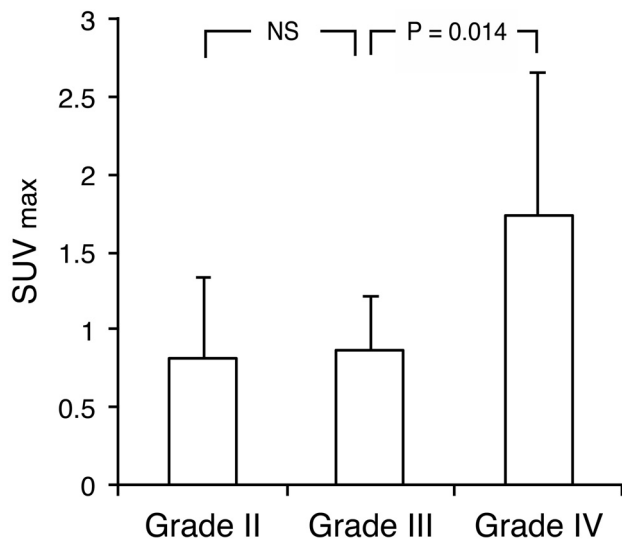

FIG 1. ^{62}Cu -ATSM SUV_{max} in gliomas of different grades (2007 WHO grading) showing a significant difference in uptake between grades IV and III tumors but not between grades III and II tumors ($P = .88$, Steel-Dwass test). NS = not significant.

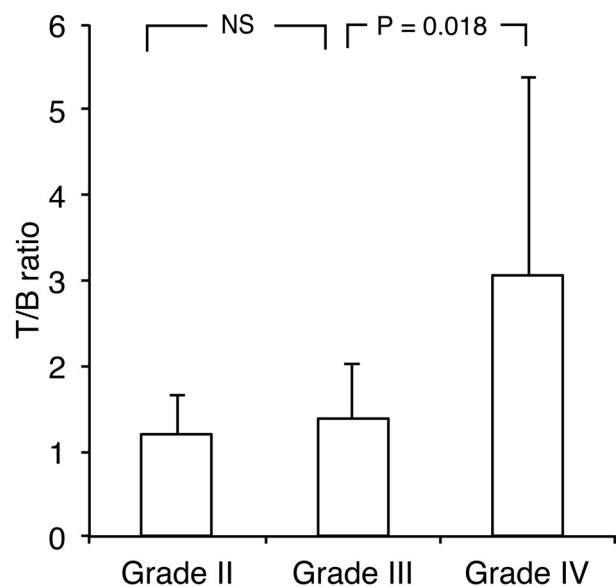

FIG 2. ^{62}Cu -ATSM T/B ratio in gliomas of different grades (2007 WHO grading) showing a significant difference between grades IV and III tumors but not between grades III and II tumors ($P = .92$, Steel-Dwass test).

field of view, 500 mm; 4 iterations; 14 subsets; matrix size, 128×128 ; 8-mm Gaussian filter, full width at half maximum; reconstruction, ordered subset expectation maximization.

MR imaging was performed on a 1.5T system (Magnetom Symphony; Siemens, Erlangen, Germany). 3D T1-weighted MR imaging with a magnetization-prepared rapid acquisition of gradient echo sequence was used in this study. Axial T1-weighted images were obtained after administration of 0.2 mL/kg gadolinium-diethylene-triamine pentaacetate using these parameters: field of view, $250 \times 250 \text{ mm}^2$; matrix size, 512×512 ; TR = 1960 ms; TE = 3.9 ms; TI = 1100 ms; and flip angle, 15° . In total, 120 contiguous 2-mm images were obtained from each patient.



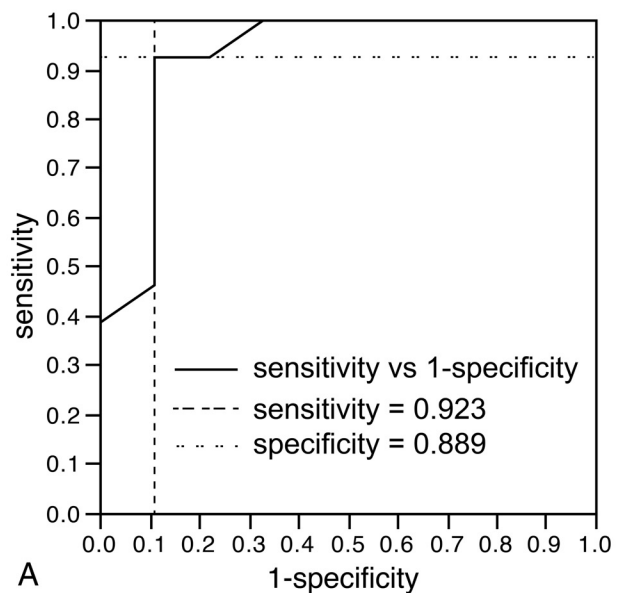

A



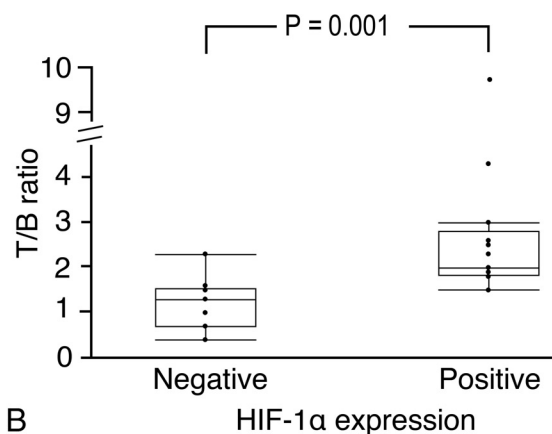

B

FIG 3. A, ROC analysis indicating that ^{62}Cu -ATSM uptake is predictive of HIF-1 α positivity, with a sensitivity of 92.3% and a specificity of 88.9% for a T/B ratio cutoff threshold of 1.8 (area under the curve = 0.92). B, The ^{62}Cu -ATSM T/B ratio is significantly higher in HIF-1 α -positive than in HIF-1 α -negative gliomas ($P = .001$, Wilcoxon signed rank test). Circles above bars represent outliers (1.5 \times , the interquartile range).

Image Analysis

PET images were analyzed visually and quantitatively by 2 independent reviewers who recorded their findings after reaching a consensus. ROIs were outlined within areas of increased tracer uptake and measured on each section. In extensively heterogeneous lesions, ROIs covered all lesion components. For quantitative interpretations, SUV was determined by a standard formula, with activity ROIs recorded as Bq/mL of injected dose, before being converted to Bq/kg. The T/B ratio was calculated relative to uptake in the contralateral normal brain. ^{62}Cu -ATSM uptake was determined by assessing the maximum SUV (SUV_{max}), mean SUV (SUV_{mean}), and T/B ratio. PET images were merged with MR images using Dr View version R 2.5 for Linux (AJS, Tokyo, Japan) and visually compared with enhancement on MR imaging based on the optimal threshold of T/B ratio, as described in the results. This optimal threshold uptake was further compared with

Table 3: Comparison of ^{62}Cu -ATSM uptake and MR findings in gliomas

Necrosis on MRI	No. Tumors with ^{62}Cu -ATSM Uptake	
	Uptake	Non-Uptake
Yes	11	1
No	2	7

Note:— ^{62}Cu -ATSM uptake was defined as T/B cutoff threshold of ≥ 1.8 . No indicates contrast-enhanced lesion without necrotic component; Yes indicates contrast-enhanced lesion with necrotic component;

tumor necrosis on MR imaging, which was defined as a zone with hypointensity surrounded by a contrast-enhanced region on T1-weighted images. Merged PET/MR images were exported to the neuronavigation system (StealthStation; Medtronic, Minneapolis, Minnesota) for precise tissue sampling.

Immunohistochemistry

Tissue specimens were obtained from lesions with the highest ^{62}Cu -ATSM uptake. HIF-1 α immunostaining was performed to confirm hypoxia. In brief, resected specimens were immediately submerged into 10% neutral-buffered formalin to decrease postresection changes and embedded in paraffin. Before immunostaining, 5- μm -thick sections were deparaffinized, rehydrated, and heated for 20 minutes at 95°C in Tris-ethylenediaminetetraacetic acid buffer for antigen retrieval. Endogenous peroxidase

was inactivated with 0.3% H_2O_2 for 30 minutes at room temperature. Sections were incubated with 1:200 mouse monoclonal anti-HIF-1 α antibody (BD Transduction Laboratories, Lexington, Kentucky) for 30 minutes at room temperature. The signal was amplified by the Catalyzed Signal Amplification II System (Dako, Carpinteria, California) and developed with 3,3'-diaminobenzidine tetrahydrochloride. Finally, sections were counterstained with hematoxylin and mounted. HIF-1 α expression was determined by assessing positively stained tumor cells using a BZ-9000 microscope ($\times 200$; Keyence, Chicago, Illinois). Specimens with $< 5\%$ of positive cells were rated as negative HIF-1 α expression, whereas those with $\geq 5\%$ were rated as positive HIF-1 α expression, respectively.

Statistical Analysis

All parameters were expressed as mean \pm standard deviation. Overall difference among histologic grades was determined by the Kruskal-Wallis test; when significant, the Steel-Dwass test was used for post hoc comparisons. To determine the ^{62}Cu -ATSM T/B ratio for discriminating HIF-1 α -positive and HIF-1 α -negative tumors, ROC analysis was performed by varying the ^{62}Cu -ATSM T/B ratio cutoff threshold over the entire range of values, and calculating the optimal sensitivity and specificity. The correlation between HIF-1 α expression and the ^{62}Cu -ATSM T/B ratio

was tested by the Wilcoxon signed rank test. To compare the relationship between ^{62}Cu -ATSM uptake and tumor necrosis on MR findings, statistical analysis was performed using the Fisher exact probability test. *P* values less than .05 were considered significant. Statistical analyses were performed using JMP 9 statistical software (SAS Institute, Cary, North Carolina).

RESULTS

^{62}Cu -ATSM Uptake in Tumors of Different Grades

Table 2 shows ^{62}Cu -ATSM uptake values in patients. The overall mean ^{62}Cu -ATSM SUV_{max} and SUV_{mean} in tumors were 1.30 ± 0.83 (range, 0.44–4.33) and 0.75 ± 0.36 (range, 0.30–1.79), respectively. The overall mean ^{62}Cu -ATSM T/B ratio was 2.18 ± 1.88 (range, 0.4–9.7). The mean ^{62}Cu -ATSM SUV_{max} for grades II, III, and IV were 0.82 ± 0.52 , 0.87 ± 0.34 , and 1.74 ± 0.92 , respectively. The ^{62}Cu -ATSM SUV_{max} was significantly higher in grade IV than in grade III tumors ($P = .014$); no significant differences existed between grades III and II tumors ($P = .88$; Fig 1). Similarly, the ^{62}Cu -ATSM SUV_{mean} was significantly higher in grade IV than in grade III tumors ($P = .010$); no significant difference was noted between grade III and II tumors ($P = .84$).

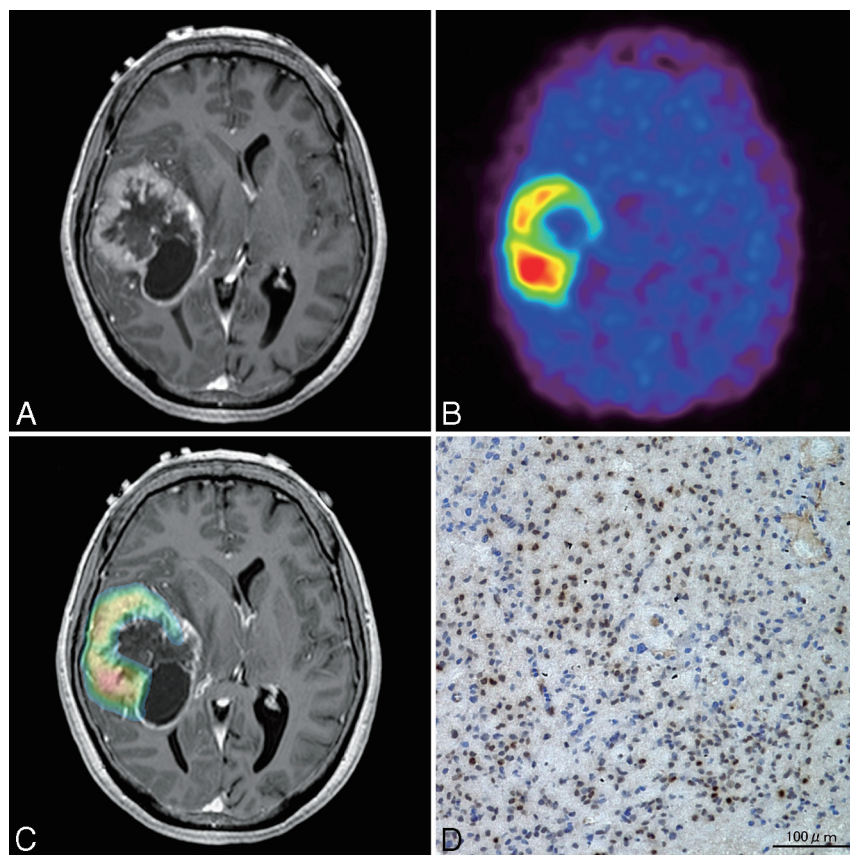

FIG 4. Case 2. A 61-year-old woman with glioblastoma. A, Axial T1-weighted gadolinium-enhanced MR imaging demonstrating an enhanced lesion with necrosis in the right temporal lobe. B, ^{62}Cu -ATSM PET showing high uptake in the lesion. C, PET/MR imaging fusion image showing ^{62}Cu -ATSM uptake (T/B cutoff threshold of ≥ 1.8) within contrast-enhanced lesion. D, Photomicrographs of tissue with the highest ^{62}Cu -ATSM uptake stained with anti-HIF-1 α showing intense HIF-1 α immunoreactivity. Original magnification $\times 200$.

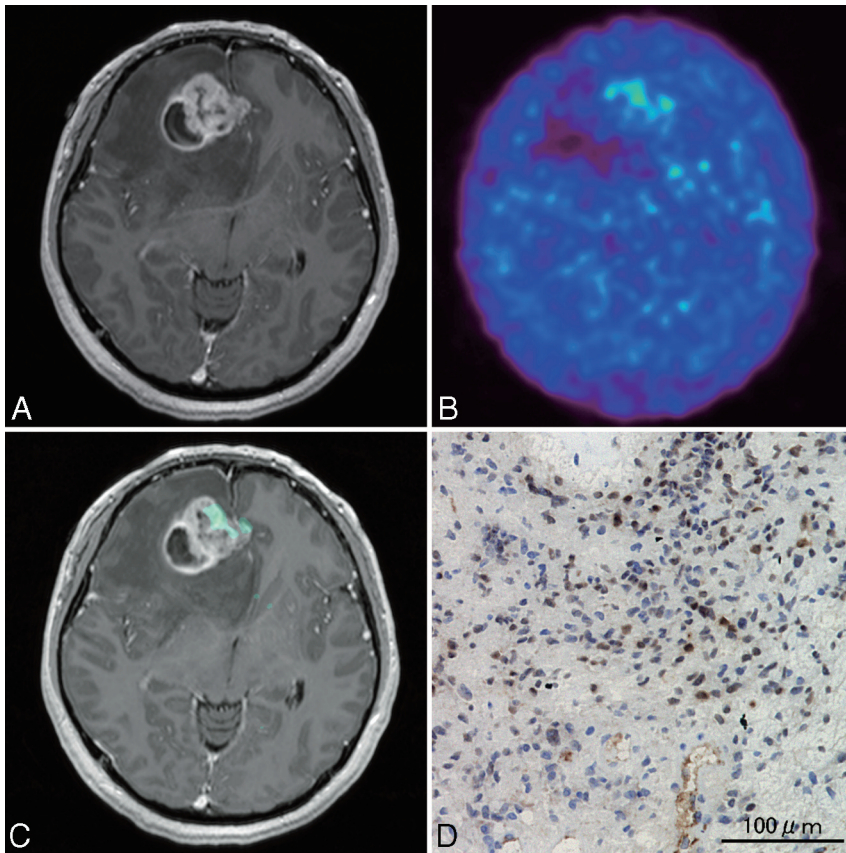

FIG 5. Case 8. A 28-year-old woman with glioblastoma. A, Axial T1-weighted gadolinium-enhanced MR imaging demonstrating an enhanced lesion with necrosis in the right frontal lobe. B, ^{62}Cu -ATSM PET showing mild uptake in the tumor. C, PET/MR imaging fusion image demonstrating ^{62}Cu -ATSM accumulation (T/B cutoff threshold of ≥ 1.8) within contrast-enhanced lesion. D, Photomicrograph of a tissue sample with ^{62}Cu -ATSM accumulation showing high HIF-1 α expression. Original magnification $\times 200$.

Furthermore, the mean ^{62}Cu -ATSM T/B ratios for grade II, III, and IV tumors were 1.20 ± 0.47 , 1.37 ± 0.65 , and 3.05 ± 2.33 , respectively; the ratio was significantly higher in grade IV than in grade III tumors ($P = .018$), with no significant difference between grade III and grade II tumors ($P = .92$; Fig 2).

Correlation between ^{62}Cu -ATSM T/B Ratio and HIF-1 α Expression

Overall, positive HIF-1 α expression was observed in 13 of 22 gliomas (59.1%), including all 11 grade IV (100%), 1 of 7 grade III (14.3%), and 1 of 4 grade II gliomas (25%), respectively (Table 2). At a T/B ratio cutoff threshold of 1.8, ^{62}Cu -ATSM uptake predicted HIF-1 α positivity with 92.3% sensitivity and 88.9% specificity (area under the curve, 0.92; Fig 3A). The mean T/B ratio was 1.20 ± 0.58 (range, 0.4–2.3) in HIF-1 α -negative tumors and 2.86 ± 2.18 (range, 1.5–9.7) in HIF-1 α -positive tumors ($P = .001$; Fig 3B).

Distribution of ^{62}Cu -ATSM Uptake Compared with MR Findings

In the present study, MR images revealed contrast-enhanced lesions in 95.5% (21/22) of tumors, among which a necrotic component was visualized in 57.1% (12/21). Based on the optimal T/B ratio cutoff threshold of 1.8, as described in the previous section, ^{62}Cu -ATSM uptake was observed in 61.9% (13/21) of contrast-

enhanced lesions on MR imaging, which was significantly correlated with the presence of a necrotic component (Table 3, $P = .002$). This optimal uptake region was confined within contrast-enhanced lesion in all 13 cases, whereas no uptake was found within the necrotic component in any of the cases.

Illustrative Cases

Case 2

A 61-year-old woman presented with headache and left hemiparesis. Initial MR imaging revealed an enhanced lesion with a necrotic component in the right temporal lobe (Fig 4A). PET showed marked ^{62}Cu -ATSM uptake (T/B ratio = 9.7, $\text{SUV}_{\text{max}} = 4.33$; Fig 4B), and merged PET/MR imaging revealed ^{62}Cu -ATSM uptake within the contrast-enhanced lesion (Fig 4C). After stereotactic biopsy for precise tissue sampling, the patient underwent gross total resection. The histologic diagnosis was consistent with glioblastoma. In the region of maximum ^{62}Cu -ATSM uptake, intense HIF-1 α immunoreactivity was observed (Fig 4D).

Case 8

A 28-year-old woman presented with headache. MR imaging revealed an enhanced lesion in the right frontal lobe with a necrotic component (Fig 5A). PET showed mild ^{62}Cu -ATSM uptake (T/B ratio = 2.0, $\text{SUV}_{\text{max}} = 1.15$; Fig 5B), and merged PET/MR imaging revealed partial ^{62}Cu -ATSM uptake within the contrast-enhanced region (Fig 5C). The patient underwent total tumor resection. Histologically, a glioblastoma with HIF-1 α -positive staining was diagnosed (Fig 5D).

Case 13

A 42-year-old woman presented with tumor recurrence 3 years after initial diagnosis of oligoastrocytoma. Current MR imaging revealed a slightly enhanced lesion in the right frontal lobe (Fig 6A). PET imaging (Fig 6B, -C), however, did not reveal clear ^{62}Cu -ATSM accumulation (T/B ratio = 1.3, $\text{SUV}_{\text{max}} = 0.67$). The patient underwent gross total resection. Histologic diagnosis was oligoastrocytoma without malignant transformation (grade II). Very few HIF-1 α -positive cells were observed (Fig 6D).

DISCUSSION

Our study showed that the ^{62}Cu -ATSM SUV_{max} and T/B ratio were significantly higher in grade IV gliomas than in grade III gliomas ($P = .014$ and $P = .018$, respectively), whereas there were no differences between grade III and II gliomas (Figs 1 and 2). We also showed that the ^{62}Cu -ATSM T/B ratio was highly correlated

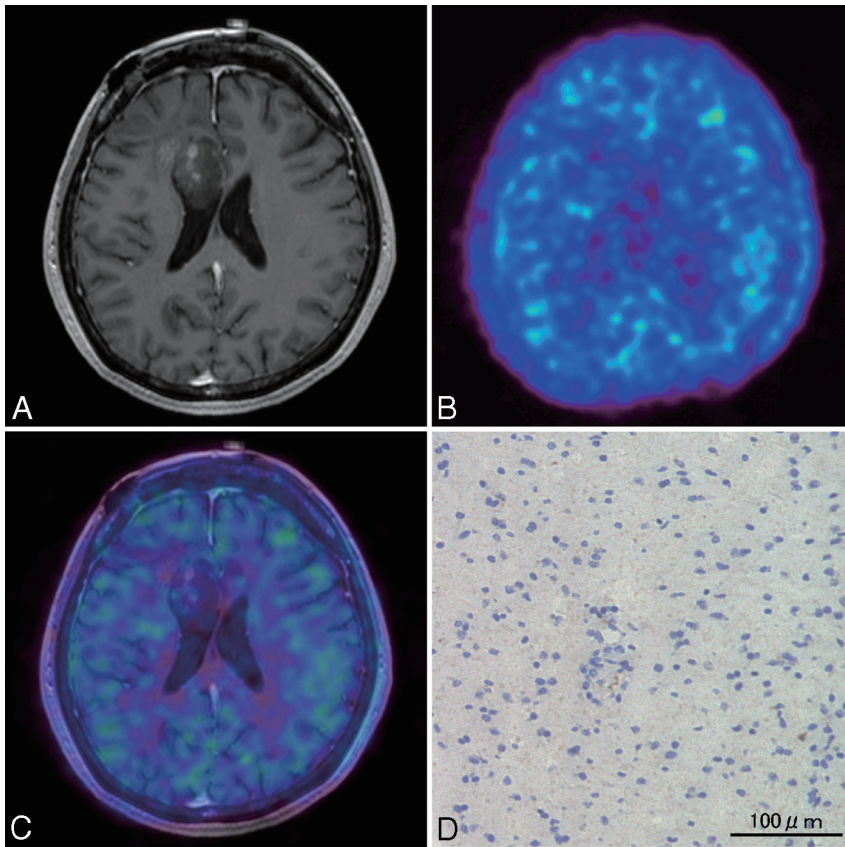

FIG 6. Case 13. A 42-year-old woman with oligoastrocytoma. A, Axial T1-weighted gadolinium-enhanced MR imaging demonstrating a mildly enhanced lesion in the right frontal lobe. ^{62}Cu -ATSM PET image (B) and PET/MR imaging fusion image (C), showing absent ^{62}Cu -ATSM uptake in the tumor. D, Photomicrograph of a lesion tissue sample showing no HIF-1 α immunoreactivity. Original magnification $\times 200$.

with immunohistologic HIF-1 α expression, which is a marker of tissue hypoxia (Figs 3A, -B).

ATSM labeled with a positron-emitting Cu isotope was developed as a hypoxia-selective uptake tracer for ischemic myocardium and hypoxic tumors.^{21,22} Under hypoxic conditions, the bound Cu^{++} in Cu-ATSM is reduced to Cu^{+} , which is instantly released from ATSM and trapped exclusively in hypoxic tissue.²¹ Experimental *in vivo* studies have demonstrated that this process is dependent on tissue oxygen pressure, thereby validating its usefulness as a hypoxic imaging tracer.^{11,13} In addition to tissue hypoxia, human cancer studies indicate that Cu-ATSM correlates with the treatment response and poor prognosis.^{14,15,18} These results suggested that Cu-ATSM uptake might be a predictive biomarker of treatment resistance and poor outcome in human cancer.

Many clinical PET studies have attempted to evaluate the tumor grade of gliomas. These studies have widely used metabolic tracers, such as ^{18}F -fluorodeoxyglucose and ^{11}C -methionine, to distinguish tumor grades.²³⁻²⁷ These clinical studies have demonstrated correlations with histologic grade, but a clear discrimination between grade IV and grade III gliomas has not been conclusively established, particularly in the presence of oligodendroglial tumors where a relatively high uptake has been demonstrated.^{23,26} In the present study, we detected high regional uptake of ^{62}Cu -ATSM (mean T/B ratio = 3.05 ± 2.33) in grade IV

gliomas, which was significantly different from that in grade III gliomas, suggesting that ^{62}Cu -ATSM might be used as a predictive radiotracer for distinguishing highly malignant gliomas. Corroborating our results, similar differentiation between glioblastoma and less-malignant gliomas has been demonstrated by hypoxic PET imaging using ^{18}F -FMISO.⁸ In this study, most of the grade II and III gliomas were composed of oligodendroglial component (7 oligodendroglial or oligoastrocytic tumors of 9 gliomas).⁸ However, the present study revealed relatively high ^{62}Cu -ATSM uptake in 1 anaplastic astrocytoma (case 4) and 1 diffuse astrocytoma (case 16), leaving a possibility that ^{62}Cu -ATSM uptake might be relatively high in astrocytic tumors compared with that in oligodendroglial tumors. Given the relatively high proportion of oligodendroglial tumors in the present study as well as in the FMISO study,⁸ these results might rather suggest that hypoxic PET imaging is a superior radiotracer for distinguishing grade IV gliomas from grade III oligodendroglial tumors. Because of the small number of patients in these studies, further analysis in a large number of patients is needed to conclude whether hypoxic PET imaging can distinguish grade IV gliomas from

grade III astrocytic tumors.

In contrast, we found no significant difference in tracer uptake between grade III and II gliomas. Theoretically, tissue hypoxia is caused by an imbalance between oxygen supply (vascularization) and its demand, the latter of which is presumably defined by mitotic activity and cell attenuation. In this regard, grade III gliomas with moderate mitotic activity might be generally accompanied by sufficient neovascularization, whereas grade II gliomas might not need increased oxygen supply when considering their low mitotic activity. In other words, our results might indicate matched oxygen supply and demand in grade II and III gliomas, which is disrupted in grade IV gliomas with higher mitotic activity. Because we also showed that ^{62}Cu -ATSM uptake is highly correlated with evidence of tumor necrosis (a final form of tissue hypoxia) on MR imaging (Table 3), grade II and III might be grouped together to represent tumors without hypoxia and necrosis, which is also a feature of histologic grading. Because the number of cases in these groups is also small, further study would be required to confirm this observation.

We also demonstrated that ^{62}Cu -ATSM imaging was highly correlated with immunohistologic expression of HIF-1 α , with 92.3% sensitivity and 88.9% specificity when using a T/B ratio cutoff threshold of 1.8. Although the number of patients was limited, a hypoxic PET imaging study using FRP-170 also reported similar correlation with HIF-1 α expression.¹⁰ HIF-1 is a dimer of

HIF-1 α and HIF-1 β , and is a critical mediator of the cellular hypoxic response. HIF-1 β is constitutively expressed independent of oxygen levels, whereas HIF-1 α is rapidly degraded under normoxia.²⁸ However, the ubiquitin-dependent degradation of HIF-1 α is suppressed under hypoxia, leading to increased HIF-1 α expression.^{28,29} Indeed, many experimental in vitro studies have demonstrated the increased expression of HIF-1 α within an appropriate range of O₂ tension.^{28,30} Recent in vitro³¹ and in vivo³² studies have used this as a marker of hypoxia to detect a strong correlation between Cu-ATSM uptake and HIF-1 α expression. Considering these observations, the HIF-1 α expression observed in our study probably indicates the presence of hypoxia in highly malignant gliomas, though mechanisms other than hypoxia cannot be excluded in complex tumor tissues.

In addition to being a hypoxic marker, HIF-1 α expression is known to be an independent marker of high malignancy in glioma.^{4,33-36} Experimental studies have shown that HIF-1 α directly induces a microenvironment that is suitable for tumor growth by increasing several factors, such as vascular endothelial growth factor³⁶ and notch,³⁷ and its selective inhibition leads to the inhibition of tumorigenesis and invasiveness.³⁸ Clinical studies based on genome-wide expression analysis have also shown that the HIF-1 α -dependent pathway is a highly significant pathway when distinguishing between grade IV and grade III gliomas.³⁹ Moreover, the level of HIF-1 α has also been shown to directly correlate with treatment resistance, even among grade IV gliomas.⁴⁰ Because ⁶²Cu-ATSM imaging was shown to be highly predictive of HIF-1 α expression in the present study, it might also provide a valuable noninvasive tool for detecting highly malignant and treatment-resistant lesions in glioma.

Hypoxia is usually defined as decreased O₂ availability or pO₂ below a critical threshold, which results in metabolic dysfunction.⁴¹ A tissue pO₂ less than 10 mm Hg is generally associated with intracellular depletion of adenosine triphosphate and acidosis, whereas mitochondrial oxidative phosphorylation and the electron transport system are only disturbed when the pO₂ level falls below 0.5 mm Hg.⁴¹ The reductive retention of Cu-ATSM theoretically requires an intact electron transport system, such as NADPH-cytochrome b5 reductase,¹² and thus its increased uptake suggests moderate hypoxia.⁴² In fact, the direct measurement of pO₂ in glioblastoma is known to be less than 2.5 mm Hg, which is an independent predictor of poor radiation therapy response.⁶ On the other hand, severe hypoxic condition could not be detected by Cu-ATSM imaging due to a disturbed electron transport system, which presumably leads to tissue necrosis. These findings could account for our observation that ⁶²Cu-ATSM uptake was only confined within enhanced regions but not in the necrotic component. Accordingly, a heterogeneous Cu-ATSM pattern might indicate a heterogeneous oxygen microenvironment as the tumor grows rapidly. Furthermore, a "hot lesion" detected during moderate hypoxia might be a good treatment target, particularly for surgical removal, when we consider that radioresistant glioma stemlike cells or tumor-initiating cells probably induced by hypoxia could preferentially survive in such environments by utilizing glycolytic pathways.⁴³⁻⁴⁵

This study has several limitations. First, we did not perform direct measurements of tissue pO₂ to validate the utility of our

method as a hypoxic tracer. Second, selection bias resulting from a small patient sample size, and inclusion of recurrent cases could not be ruled out. Third, the effect of blood-brain barrier disruption on the uptake could not be completely eliminated either, though the presence of nonuptake region within an enhanced lesion on MR imaging suggested a minor effect. Nonetheless, our preliminary study suggested that ⁶²Cu-ATSM might be a promising tracer for predicting treatment-resistant hypoxic regions within highly malignant gliomas. Although other hypoxic imaging studies are also providing similar preliminary results, as described previously, the short half-life of ⁶²Cu-ATSM (t_{1/2} = 9.7 minutes) compared with ¹⁸F-FMISO and FRP-170 (t_{1/2} = 110 minutes)⁴⁶ might be an advantage in obtaining a high signal-to-noise ratio within a shorter interval, as well as in reducing the radiation exposure of the patients. Further research involving large-scale studies would be warranted to validate clinical significances.

CONCLUSIONS

⁶²Cu-ATSM PET can help distinguish highly malignant gliomas. In addition, the ⁶²Cu-ATSM T/B ratio may predict HIF-1 α expression, suggesting that ⁶²Cu-ATSM is a suitable biomarker for predicting highly malignant grades and tissue hypoxia in patients with glioma.

ACKNOWLEDGMENTS

We thank Tsuneo Saga, Masayuki Inubishi, Toshimitsu Fukumura, and Yasuhisa Fujibayashi of the Diagnostic Imaging and Molecular Probe Groups, Molecular Imaging Center, National Institute of Radiologic Sciences, Chiba, Japan; Hidehiko Okazawa of the Department of Radiology, Biomedical Imaging Research Center, Faculty of Medical Sciences, University of Fukui, Fukui, Japan; and Hirofumi Fujii, Functional Imaging Division, Research Center for Innovative Oncology, National Cancer Center Hospital East, Chiba, Japan, for their assistance.

REFERENCES

- Ohgaki H, Kleihues P. **Population-based studies on incidence, survival rates, and genetic alterations in astrocytic and oligodendroglial gliomas.** *J Neuropathol Exp Neurol* 2005;64:479–89
- Louis DN, Ohgaki H, Wiestler OD, et al. **The 2007 WHO classification of tumours of the central nervous system.** *Acta Neuropathol* 2007;114:97–109
- Jensen RL. **Hypoxia in the tumorigenesis of gliomas and as a potential target for therapeutic measures.** *Neurosurg Focus* 2006;20:E24
- Jensen RL. **Brain tumor hypoxia: tumorigenesis, angiogenesis, imaging, pseudoprogression, and as a therapeutic target.** *J Neurooncol* 2009;92:317–35
- Kayama T, Yoshimoto T, Fujimoto S, et al. **Intratumoral oxygen pressure in malignant brain tumor.** *J Neurosurg* 1991;74:55–59
- Rampling R, Cruickshank G, Lewis AD, et al. **Direct measurement of pO₂ distribution and bioreductive enzymes in human malignant brain tumors.** *Int J Radiat Oncol Biol Phys* 1994;29:427–31
- Swanson KR, Chakraborty G, Wang CH, et al. **Complementary but distinct roles for MRI and 18F-fluoromisonidazole PET in the assessment of human glioblastomas.** *J Nucl Med* 2009;50:36–44
- Hirata K, Terasaka S, Shiga T, et al. **(18)F-Fluoromisonidazole positron emission tomography may differentiate glioblastoma multiforme from less malignant gliomas.** *Eur J Nucl Med Mol Imaging* 2012 Feb 4 [Epub ahead of print]
- Sorger D, Patt M, Kumar P, et al. **[18F]Fluoroazomycinarabinofura-**

- noside (18FAZA) and [18F]Fluoromisonidazole (18FMISO): a comparative study of their selective uptake in hypoxic cells and PET imaging in experimental rat tumors. *Nucl Med Biol* 2003;30:317–26
10. Shibahara I, Kumabe T, Kanamori M, et al. **Imaging of hypoxic lesions in patients with gliomas by using positron emission tomography with 1-(2-[18F] fluoro-1-[hydroxymethyl]ethoxy)methyl-2-nitroimidazole, a new 18F-labeled 2-nitroimidazole analog.** *J Neurosurg* 2010;113:358–68
 11. Lewis JS, Sharp TL, Laforest R, et al. **Tumor uptake of copper-diacetyl-bis(N(4)-methylthiosemicarbazone): effect of changes in tissue oxygenation.** *J Nucl Med* 2001;42:655–61
 12. Obata A, Yoshimi E, Waki A, et al. **Retention mechanism of hypoxia selective nuclear imaging/radiotherapeutic agent cu-diacetyl-bis(N4-methylthiosemicarbazone) (Cu-ATSM) in tumor cells.** *Ann Nucl Med* 2001;15:499–504
 13. O'Donoghue JA, Zanzonico P, Pugachev A, et al. **Assessment of regional tumor hypoxia using 18F-fluoromisonidazole and 64Cu(II)-diacetyl-bis(N4-methylthiosemicarbazone) positron emission tomography: comparative study featuring microPET imaging, Po2 probe measurement, autoradiography, and fluorescent microscopy in the R3327-AT and FaDu rat tumor models.** *Int J Radiat Oncol Biol Phys* 2005;61:1493–502
 14. Dehdashti F, Grigsby PW, Lewis JS, et al. **Assessing tumor hypoxia in cervical cancer by PET with 60Cu-labeled diacetyl-bis(N4-methylthiosemicarbazone).** *J Nucl Med* 2008;49:201–05
 15. Dehdashti F, Grigsby PW, Mintun MA, et al. **Assessing tumor hypoxia in cervical cancer by positron emission tomography with 60Cu-ATSM: relationship to therapeutic response—a preliminary report.** *Int J Radiat Oncol Biol Phys* 2003;55:1233–38
 16. Lewis JS, Laforest R, Dehdashti F, et al. **An imaging comparison of 64Cu-ATSM and 60Cu-ATSM in cancer of the uterine cervix.** *J Nucl Med* 2008;49:1177–82
 17. Lohith TG, Kudo T, Demura Y, et al. **Pathophysiologic correlation between 62Cu-ATSM and 18F-FDG in lung cancer.** *J Nucl Med* 2009;50:1948–53
 18. Minagawa Y, Shizukuishi K, Koike I, et al. **Assessment of tumor hypoxia by 62Cu-ATSM PET/CT as a predictor of response in head and neck cancer: a pilot study.** *Ann Nucl Med* 2011;25:339–45
 19. Dence CS, Ponde DE, Welch MJ, et al. **Autoradiographic and small-animal PET comparisons between (18)F-FMISO, (18)F-FDG, (18)F-FLT and the hypoxic selective (64)Cu-ATSM in a rodent model of cancer.** *Nucl Med Biol* 2008;35:713–20
 20. Sheehan JP, Popp B, Monteith S, et al. **Trans sodium crocetin: functional neuroimaging studies in a hypoxic brain tumor.** *J Neurosurg* 2011;115:749–53
 21. Fujibayashi Y, Taniuchi H, Yonekura Y, et al. **Copper-62-ATSM: a new hypoxia imaging agent with high membrane permeability and low redox potential.** *J Nucl Med* 1997;38:1155–60
 22. Lewis JS, McCarthy DW, McCarthy TJ, et al. **Evaluation of 64Cu-ATSM in vitro and in vivo in a hypoxic tumor model.** *J Nucl Med* 1999;40:177–83
 23. Kato T, Shinoda J, Nakayama N, et al. **Metabolic assessment of gliomas using 11C-methionine, [18F] fluorodeoxyglucose, and 11C-choline positron-emission tomography.** *AJNR Am J Neuroradiol* 2008;29:1176–82
 24. Nariai T, Tanaka Y, Wakimoto H, et al. **Usefulness of L-[methyl-11C] methionine-positron emission tomography as a biological monitoring tool in the treatment of glioma.** *J Neurosurg* 2005;103:498–507
 25. Padma MV, Said S, Jacobs M, et al. **Prediction of pathology and survival by FDG PET in gliomas.** *J Neurooncol* 2003;64:227–37
 26. Shinozaki N, Uchino Y, Yoshikawa K, et al. **Discrimination between low-grade oligodendrogliomas and diffuse astrocytoma with the aid of 11C-methionine positron emission tomography.** *J Neurosurg* 2011;114:1640–47
 27. Singhal T, Narayanan TK, Jain V, et al. **11C-L-methionine positron emission tomography in the clinical management of cerebral gliomas.** *Mol Imaging Biol* 2008;10:1–18
 28. Huang LE, Arany Z, Livingston DM, et al. **Activation of hypoxia-inducible transcription factor depends primarily upon redox-sensitive stabilization of its alpha subunit.** *J Biol Chem* 1996;271:32253–59
 29. Huang LE, Gu J, Schau M, et al. **Regulation of hypoxia-inducible factor 1 alpha is mediated by an O2-dependent degradation domain via the ubiquitin-proteasome pathway.** *Proc Natl Acad Sci U S A* 1998;95:7987–92
 30. Jiang BH, Semenza GL, Bauer C, et al. **Hypoxia-inducible factor 1 levels vary exponentially over a physiologically relevant range of O2 tension.** *Am J Physiol* 1996;271:C1172–80
 31. Weeks AJ, Paul RL, Marsden PK, et al. **Radiobiological effects of hypoxia-dependent uptake of 64Cu-ATSM: enhanced DNA damage and cytotoxicity in hypoxic cells.** *Eur J Nucl Med Mol Imaging* 2010;37:330–38
 32. Skovgaard D, Kjaer M, Madsen J, et al. **Noninvasive 64Cu-ATSM and PET/CT assessment of hypoxia in rat skeletal muscles and tendons during muscle contractions.** *J Nucl Med* 2009;50:950–58
 33. Birner P, Preusser M, Gelpi E, et al. **Expression of hypoxia-related tissue factors correlates with diminished survival of adjuvantly treated patients with chromosome 1p aberrant oligodendroglial neoplasms and therapeutic implications.** *Clin Cancer Res* 2004;10:6567–71
 34. Kaur B, Khwaja FW, Severson EA, et al. **Hypoxia and the hypoxia-inducible-factor pathway in glioma growth and angiogenesis.** *Neuro Oncol* 2005;7:134–53
 35. Korkolopoulou P, Patsouris E, Konstantinidou AE, et al. **Hypoxia-inducible factor 1 alpha/vascular endothelial growth factor axis in astrocytomas. Associations with microvessel morphometry, proliferation and prognosis.** *Neuropathol Appl Neurobiol* 2004;30:267–78
 36. Mashiko R, Takano S, Ishikawa E, et al. **Hypoxia-inducible factor 1 alpha expression is a prognostic biomarker in patients with astrocytic tumors associated with necrosis on MR image.** *J Neurooncol* 2011;102:43–50
 37. Qiang L, Wu T, Zhang HW, et al. **HIF-1 alpha is critical for hypoxia-mediated maintenance of glioblastoma stem cells by activating notch signaling pathway.** *Cell Death Differ* 2012;19:284–94
 38. Méndez O, Zavadil J, Esencay M, et al. **Knock down of HIF-1alpha in glioma cells reduces migration in vitro and invasion in vivo and impairs their ability to form tumor spheres.** *Molecular Cancer* 2010;9:133
 39. Dreyfuss JM, Johnson MD, Park PJ. **Meta-analysis of glioblastoma multiforme versus anaplastic astrocytoma identifies robust gene markers.** *Molecular Cancer* 2009;8:71
 40. Irie N, Matsuo T, Nagata I. **Protocol of radiotherapy for glioblastoma according to the expression of HIF-1.** *Brain Tumor Pathol* 2004;21:1–6
 41. Höckel M, Vaupel P. **Tumor hypoxia: definitions and current clinical, biologic, and molecular aspects.** *J Natl Cancer Inst* 2001;93:266–76
 42. Oh M, Tanaka T, Kobayashi M, et al. **Radio-copper-labeled Cu-ATSM: an indicator of quiescent but clonogenic cells under mild hypoxia in a Lewis lung carcinoma model.** *Nucl Med Biol* 2009;36:419–26
 43. Bar EE, Lin A, Mahairaki V, et al. **Hypoxia increases the expression of stem-cell markers and promotes clonogenicity in glioblastoma neurospheres.** *Am J Pathol* 2010;177:1491–502
 44. Mathieu J, Zhang Z, Zhou W, et al. **HIF induces human embryonic stem cell markers in cancer cells.** *Cancer Res* 2011;71:4640–52
 45. Zhou Y, Zhou Y, Shingu T, et al. **Metabolic alterations in highly tumorigenic glioblastoma cells: preference for hypoxia and high dependency on glycolysis.** *J Biol Chem* 2011;286:32843–53
 46. Wong TZ, Lacy JL, Petry NA, et al. **PET of hypoxia and perfusion with 62Cu-ATSM and 62Cu-PTSM using a 62Zn/62Cu generator.** *AJR Am J Roentgenol* 2008;190:427–32