

The **next generation** GBCA
from Guerbet is here

Explore new possibilities >

Guerbet | 

© Guerbet 2024 GUOB220151-A

AJNR

On the Use of DSC-MRI for Measuring Vascular Permeability

J.T. Skinner, P.L. Moots, G.D. Ayers and C.C. Quarles

AJNR Am J Neuroradiol 2016, 37 (1) 80-87

doi: <https://doi.org/10.3174/ajnr.A4478>

<http://www.ajnr.org/content/37/1/80>

This information is current as
of March 20, 2024.

On the Use of DSC-MRI for Measuring Vascular Permeability

J.T. Skinner, P.L. Moots, G.D. Ayers, and C.C. Quarles



ABSTRACT

BACKGROUND AND PURPOSE: Contrast agent extravasation has been shown to confound brain tumor perfusion measurements with DSC–MR imaging, necessitating the use of correction techniques (eg, Weisskoff, Bjornerud). Leakage parameters (K_2 and K_a) postulated to reflect vessel permeability can be extracted from these correction methods; however, the biophysical interpretation of these parameters and their relationship to commonly used MR imaging measures of vascular permeability (eg, contrast agent volume transfer constant, [K^{trans}]) remain unclear. Given that vascular density, as assessed by blood volume, and vascular permeability, as reflected by K^{trans} (and potentially K_2 or K_a), report on unique and clinically informative vascular characteristics, there is a compelling interest to simultaneously assess these features.

MATERIALS AND METHODS: We acquired multiecho DSC–MR imaging data, allowing the simultaneous computation and voxelwise comparison of single- and dual-echo derived measures of K_2 , K_a and K^{trans} in patients with glioma. This acquisition enabled the investigation of competing T1 and T2* leakage effects and TE dependency on these parameters.

RESULTS: K_2 and K_a displayed nonsignificant ($P = .150$ and $P = .060$, respectively) voxelwise linear correlations with K^{trans} , while a significant ($P < .001$) inverse relationship was observed between K_2 and K_a (coefficient of determination [r^2] = 0.466–0.984). Significantly different ($P < .005$) mean estimates were found between voxels exhibiting predominately T1 and T2* effects for K_2 and K_a . K^{trans} , however, was observed to be similar between these voxels (0.109 versus 0.092 minutes⁻¹). Significant differences ($P < .001$) in extracellular-extravascular volume fraction (v_e) (0.285 versus 0.167) were also observed between cohorts. Additionally, K_2 and K_a were found to have a significant quadratic relationship ($P = .031$ and $P = .005$, respectively) with v_e .

CONCLUSIONS: Estimates of vascular permeability in brain tumors may be simultaneously acquired from multiple-echo DSC–MR imaging via K^{trans} ; however, caution should be used in assuming a similar relationship for K_2 and K_a .

ABBREVIATIONS: CA = contrast agent; DCE = dynamic contrast-enhanced; Gd = gadolinium; K_a = apparent transfer constant; K_2 = leakage parameter; K^{trans} = volume transfer constant; R_1 = longitudinal relaxation rate; R_2 = transverse relaxation rate; v_e = extracellular extravascular volume fraction; R_2^* = effective transverse relaxation rate

Brain tumors are characterized by abnormal, poorly constructed vasculature that is often permeable,¹ making them identifiable on contrast-enhanced MR images. With dynamic

contrast-enhanced (DCE)–MR imaging methods, contrast agent (CA) wash-in and extravasation alter the tissue T1 relaxation time, and kinetic analysis of the associated signal change permits the computation of the CA volume transfer constant (K^{trans}), which reflects vascular permeability and perfusion. In dynamic susceptibility contrast MR imaging studies, CA flowing through blood vessels decreases tissue T2*, and the acquired signal changes can be used to estimate tumor blood volume. However, CA extravasation has been shown to confound measurements of tissue perfusion (eg, underestimation of blood volume), particularly in high-grade brain tumors.^{2–4} When corrected for CA leakage effects, DSC–MR imaging measures of blood volume correlate with brain tumor grade and may be useful for monitoring treatment response.^{2,5}

CA extravasation leads to simultaneous and competing T1 and

Received March 26, 2015; accepted after revision May 12.

From the Vanderbilt University Institute of Imaging Science (J.T.S., C.C.Q.), Departments of Cancer Biology (C.C.Q.), and Biomedical Engineering (C.C.Q.), Vanderbilt University, Nashville, Tennessee; and Departments of Radiology and Radiological Sciences (J.T.S., C.C.Q.), Neurology (P.L.M.), and Biostatistics (G.D.A.), Vanderbilt University School of Medicine, Nashville, Tennessee.

This work was supported by National Institutes of Health R01CA158079, National Cancer Institute 2R25CA092043, and Vanderbilt-Ingram Cancer Center's Young Ambassadors Grant (C.C.Q.).

Please address correspondence to C. Chad Quarles, PhD, Division of Neuroimaging Research Barrow Neurological Institute, St. Joseph's Hospital and Medical Center, 350 W Thomas Rd, Phoenix, AZ 85013; e-mail: christopher.quarles@dignityhealth.org

Indicates open access to non-subscribers at www.ajnr.org

<http://dx.doi.org/10.3174/ajnr.A4478>

Table 1: Patient demographics

Patient	Age (yr)	Sex	Prior Resection	Pathology	OS (mo)
1	61	Female	Yes	Grade IV glioblastoma	17.9
2	66	Male	Yes	Grade IV glioblastoma	18.2
3	65	Male	Yes	Grade III anaplastic astrocytoma	NA
4	51	Male	Yes	Grade IV glioblastoma	4.3
5	55	Male	No	Grade III oligodendroglioma	13.1
6	40	Male	Yes	Grade IV glioblastoma	11.0
7	42	Female	Yes	Grade IV glioblastoma	NA

Note:—OS indicates overall survival after radiologically confirmed tumor recurrence/progression; NA, not applicable.

T2* effects that can substantially alter the temporal dynamics of DSC–MR imaging signals^{2,6} and necessitate the use of correction techniques. One such technique, developed by Weisskoff et al⁷ and Boxerman et al,² incorporates knowledge of the average signal time course across the brain in nonenhancing voxels to model and correct time courses in tumor voxels. As a result, a leakage parameter termed “ K_2 ” can be extracted and reflects the degree of CA extravasation. Although initially developed to correct T1 leakage effects, the Weisskoff method has been adapted to also account for T2* leakage effects.⁸ A known limitation of this method, however, is that it assumes that the mean transit times of both healthy and diseased tissue are equal; this has been observed to not be true in gliomas.⁹ To address this issue, Bjornerud et al¹⁰ recently developed an MTT-insensitive approach for correcting both T1 and T2* leakage effects on DSC–MR imaging signals.¹¹ In this method, the tissue residue function, which describes the CA passage through a voxel, is separated into an intravascular and an extravascular component, from which an apparent transfer constant “ K_a ” (similar to K_2) can be estimated. A third technique aims to remove T1-based CA leakage effects through the use of multiple gradient-echo acquisitions.^{3,12–14} A feature of this approach is that dynamic T1-weighted information can be separated and quantified.^{15–17} Traditional pharmacokinetic modeling^{18,19} can then be applied to these data to extract a measure of K^{trans} in a manner similar to that in DCE–MR imaging. This approach has been validated in animal brain tumor models and has been recently applied in patients with high-grade gliomas.^{16,17,20} For one to collect both DCE–MR imaging and DSC–MR imaging datasets, an alternative strategy is to acquire traditional DCE–MR imaging data during a preload injection of contrast agent, which is a technique also commonly used to reduce T1 leakage effects in single-echo-based DSC–MR imaging data.³

In the case of brain tumors, K^{trans} is largely considered to reflect vascular permeability¹⁹ and has demonstrated promise in tumor grading^{21,22} and identifying disease progression and treatment response.^{23–26} It has been postulated that measures of K_2 and K_a may also directly report on vascular permeability; however, their relationship with imaging biomarkers such as K^{trans} is not entirely clear and may be dependent on CA kinetics, tissue microstructure, and imaging parameters. Preliminary studies have also investigated the use of K_2 and K_a for assessing tumor type,²⁷ grade,^{28,29} and treatment response.¹¹

Inherent to the aforementioned DSC–MR imaging correction techniques, estimates of K_2 and K_a may assume positive or negative values depending on whether T1 (+ K_2 , $-K_a$) or T2* ($-K_2$, + K_a) leakage effects are the dominating source of signal error. Unlike K_2 and K_a , estimates of K^{trans} assume the use of a “purely”

T1-weighted signal and, therefore, presume insensitivity to competing T1 and T2* leakage effects. In this regard, a previous simulation study reported a nonlinear relationship between K_a and K^{trans} when large flip angles ($>70^\circ$) were used.¹⁰ In a follow-up in vivo study,¹¹ a positive quadratic relationship between K_a and K^{trans} was observed. A more recent study found a positive linear correlation between K_2 and K^{trans} when comparing maximum whole-tumor values across patients.³⁰ These studies, however, were limited to ROI-based estimates and measures of K^{trans} acquired from separate DCE–MR imaging acquisition and did not take into consideration the dominating CA leakage effect.

As suggested by previous works, the presence of simultaneous T1 and T2* leakage effects within a tumor may influence the magnitude and interpretation of K_2 and K_a . The overarching goal of this study, therefore, was to investigate the contribution of both T1 and T2* effects on K_2 and K_a , while evaluating these parameters as imaging biomarkers of vascular permeability in brain tumors. This goal was achieved through voxelwise comparisons of DSC–MR imaging–derived measures of K_2 , K_a , and K^{trans} using the previously described methods. The multiecho nature of this study allowed simultaneous measurement of these parameters from the same dataset, permitting a more accurate comparison free of registration errors and/or sequence-specific differences. In addition, the multiecho data allowed further exploration of potential TE dependencies of both Weisskoff and Bjornerud correction techniques.

MATERIALS AND METHODS

MR imaging data were acquired in patients with high-grade gliomas ($n = 7$, Table 1) under Vanderbilt University Institutional Review Board guidelines at 3T (Achieva; Philips Healthcare, Best, the Netherlands) using a 32-channel head coil. Multiple flip angle data (TR = 7.6 ms, TE = 4.6 ms, flip angle = 2° – 20° in 2° increments) were acquired to compute precontrast longitudinal relaxation rate (R_{10}) maps. Dual-echo DSC–MR imaging data were then acquired by using either a dual gradient-echo EPI or spin- and gradient-echo EPI protocol^{17,31} with the following parameters: TR = 1.5 seconds (dual gradient-echo) or 1.8 seconds (spin- and gradient-echo), TE₁/TE₂ = 7.0/31.0 ms (dual gradient-echo) or 8.3/25 ms (spin- and gradient-echo), sensitivity encoding = 2, FOV = 240×240 mm², reconstructed voxel size = $2.5 \times 2.5 \times 5.0$ mm³, and sections = 15. For spin- and gradient-echo data, only the first 2 echoes were used in the analysis. Measurements were made before, during, and after administration of Gd-DTPA (0.1 mmol/kg, 4-mL/s infusion rate followed by a 20-mL saline flush). The scan duration was 7.5 minutes, including 80 seconds of prebolus baseline data. A high-resolution T1-weighted dataset was collected following the DSC–MR imaging experiment. Dynamic estimates of ΔR_2^* were computed for each echo ($\Delta R_{2,TE1}^*$ and $\Delta R_{2,TE2}^*$) and for the dual-echo data ($\Delta R_{2,DE}^*$) as previously described.^{12,13}

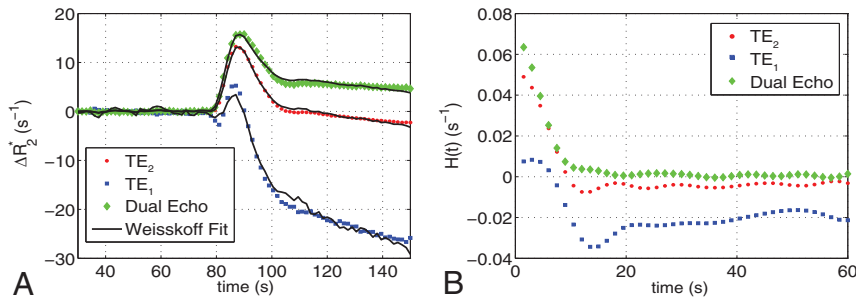

FIG 1. A, Representative uncorrected tumor ΔR_2^* time course and the associated Weisskoff model fit (solid) used to compute K_2 at TE₁ (square), TE₂ (dot), and dual-echo (diamond). B, Corresponding tissue residue functions used to compute K_a at TE₁, TE₂, and dual-echo.

K_2 Computation

The method proposed by Weisskoff et al⁷ allows the extraction of K_2 from Equation 1,

$$1) \quad \Delta \widetilde{R}_2^*(t) \approx K_1 \times \overline{\Delta R_2^*(t)} - K_2 \int_0^t \overline{\Delta R_2^*(t')} dt',$$

where $\overline{\Delta R_2^*}$ is the average ΔR_2^* from a mask of nonenhancing brain voxels and $\Delta \widetilde{R}_2^*$ is the leakage affected estimate of ΔR_2^* . A voxelwise least squares fit to Equation 1 was performed to extract K_2 by using 80 seconds of prebolus baseline data and 70 seconds of postbolus data (2.5 minutes total), consistent with previous reports.^{2,3,29}

K_a Computation

In the presence of CA extravasation, the tissue concentration time course, $C_t(t)$, can be represented as

$$2) \quad C_t(t) = f \int_0^t R(t) \times C_p(t - \tau) d\tau + K_a \int_{T_c}^{t'} C_p(t' - \tau) \times \exp(-K_a(\tau - T_c)/v_e) d\tau,$$

where f is proportional to tissue blood flow, $R(t)$ is defined as the tissue-specific residue function, T_c is the capillary transit time of the CA, v_e is the extracellular extravascular volume fraction (v_e), and C_p is the CA concentration in plasma (computed from an arterial input function extracted from the dual-echo data by using an automated selection process^{32,33}). In DSC-MR imaging, $C_t(t)$ is estimated in relative terms through measurements of $\Delta R_{2,t}^*(t)$,¹⁰ where $\Delta R_{2,t}^*(t) \propto r_2^* \times C_t(t)$ and r_2^* is the effective transverse relaxivity. Circular deconvolution of Equation 2 with the arterial input function³⁴ (during the same time course used in the Weisskoff correction) results in a composite residue function $H(t)$ described by an early vascular phase ($0 \leq t < T_c$) and an extravasation phase ($t \geq T_c$)¹⁰:

$$3) \quad \begin{aligned} H(t) &\approx f \times R(t) & 0 \leq t < T_c \\ H(t) &\approx K_a \times \exp(-K_a(t - T_c)/v_e) & t \geq T_c \end{aligned}$$

In the context of a single-echo DSC-MR imaging acquisition, $H(t) \approx K_a$ for $t \gg T_c$. In this study, K_a was estimated as the mean value from $H(t = T_c)$, where T_c is equal to $1.5 \times$ the mean transit time, to $H(t = 60$ seconds).

K^{trans} Computation

To compute an estimate of K^{trans} from multiecho DSC-MR imaging data, a T1-weighted signal time course [$S_{T1w}(t)$] was first extracted from dual-echo data via Equation 4.^{15,16,35}

$$4) \quad S_{T1w}(t) = S_{TE_1}(t) \times e^{\ln\left(\frac{S_{TE_2}(t)}{S_{TE_1}(t)}\right) \times \left(\frac{TE_1}{TE_2 - TE_1}\right)}.$$

A R_{10} map was combined with the $S_{T1w}(t)$ data to produce dynamic longitudinal relaxation rate time courses [$R_{1t}(t)$] for each voxel.^{36,37} K^{trans} and v_e were estimated by fitting $R_{1t}(t)$ and $C_p(t)$ (arterial input function) with the standard Tofts model.^{18,19}

Voxel Selection

Voxels selected for this analysis were obtained from enhancing regions on the postgadolinium (Gd) T1-weighted images, determined using a 50% signal threshold (based on the maximum signal intensity in tumor-containing sections) over a manually drawn tumor ROI. These voxels were further categorized by the predominate leakage effect (T1 or T2*) exhibited in their dynamic ΔR_2^* time course. In this study, “T2* voxels” were defined by a positive mean ΔR_2^* during the last 20 seconds of the time course used for computation of K_a and K_2 . “T1 voxels” were defined as those in which this estimate was negative.

Statistical Analysis

Voxelwise measures of K_2 and K_a were compared with K^{trans} and v_e to examine the relationship between these parameters. Associations between the aforementioned parameters were first analyzed on an individual basis by using simple linear regression and reported using the r^2 statistic (coefficient of determination). Unless otherwise noted, group voxelwise comparisons were conducted using analysis of covariance in a generalized linear model for repeated measures. Generalized estimating equations were used with an exchangeable covariance structure to model the correlation among voxels across patients.

RESULTS

Figure 1A shows a representative uncorrected tumor ΔR_2^* time course for each TE and the dual-echo signal, along with the associated Weisskoff model fit. Figure 1B shows the corresponding tissue residue functions used to compute K_a from the same patient. The computed K^{trans} , K_2 , and K_a maps (overlaid on post-Gd T1-weighted images) for this patient (at TE₂) can be seen in Fig 2B–D, respectively, along with the corresponding post-Gd T1-weighted image (Fig 2A). Figure 3A, -B shows a sample voxelwise comparison of K_2 and K_a (computed at TE₂) with the parameter K^{trans} . The range of correlations at TE₂ were $r^2 = 0.014$ – 0.430 for K_2 and $r^2 = 0.0001$ – 0.403 for K_a . Across patients, both K_2 and K_a were found to have nonsignificant ($P = .150$ and $P = .060$, respectively) linear correlations with K^{trans} . A significant ($P < .001$) inverse relationship was observed (Fig 3C), however, between K_2

and K_a ($r^2 = 0.466-0.984$). To help elucidate these observed relationships, further analysis was performed.

With the availability of multiecho data, the effect of TE on K_2 and K_a was investigated. Figure 4 shows boxplots using the median values of K_2 and K_a across all patients. A statistically significant difference (Mann-Whitney U test) was observed between K_2 at TE₁ and TE₂ ($P < .001$), K_2 at TE₁ and dual-echo ($P < .001$), and K_2 at TE₂ and dual-echo ($P < .01$) acquisitions. Similar differences were observed for K_a . For TE₂, voxelwise estimates of K_2 were observed to be predominately positive for high-grade gliomas, whereas K_a was predominately negative. A decrease in TE₁ resulted in a broader voxelwise distribution of values across patients, with estimates of K_2 becoming increasingly positive and K_a becoming increasingly negative. The computation of K_2 using the $\Delta R_{2,DE}$ time course

resulted in a negative shift in the distribution of values, with an increase in the number of voxels near $K_2 = 0$. A similar shift in the distribution toward positive values was observed for K_a .

Figure 5 shows the contribution of both T1 and T2* leakage effects on the relaxation rate time courses. Figure 5A shows the mean ΔR_2^* time course (TE₂) for a tumor ROI from patient 2. The resulting ΔR_1 time course from the same tumor can be seen in Fig 5B. Although the ΔR_2^* time course appears to show no appreciable signs of CA leakage, the ΔR_1 time course exhibits large changes in R_1 with bolus passage. This indicates CA extravasation and results in a moderate estimate of K^{trans} . Similarly, focusing on the smallest 10% of all voxels (based on the magnitude of K_a) in a given patient results in $K_a = -0.043 \pm 0.050 \text{ minutes}^{-1}$, $K_2 = 0.113 \pm 0.553 \text{ minutes}^{-1}$, and $K^{\text{trans}} = 0.060 \pm 0.099 \text{ minutes}^{-1}$ (weighted mean \pm pooled standard deviation). Figure 5C, -D shows mean ΔR_2^*

and ΔR_1 time courses from the same tumor with voxels separated by predominate T1 or T2* leakage effects. Note that in Fig 5C, -D, voxels from the same tumor exhibited positive and negative values of K_2 and K_a , while K^{trans} was observed to be almost identical between the 2 cohorts.

Table 2 displays the mean estimates of K_2 , K_a , and K^{trans} (separated by T1 and T2* voxels) across all patients. On average, 63% of voxels in the high-grade gliomas were found to predominately exhibit T1 leakage effects. In addition, a significant difference ($P < .005$, paired t test) was observed across patients between mean estimates from T1 and T2* voxel cohorts for both K_2 and K_a . While the difference between T1 and T2* cohorts for K^{trans} trended toward significance ($P \approx .05$), the weighted mean for each cohort across patients was similar ($0.109 \text{ minutes}^{-1}$ versus $0.092 \text{ minutes}^{-1}$). In all voxels across patients, we observed $v_e = 0.241 \pm 0.207$. When separated by leakage effect, a significant difference ($P < .001$, paired t test) in mean estimates of v_e was also observed. Additionally, both K_2 and K_a were found

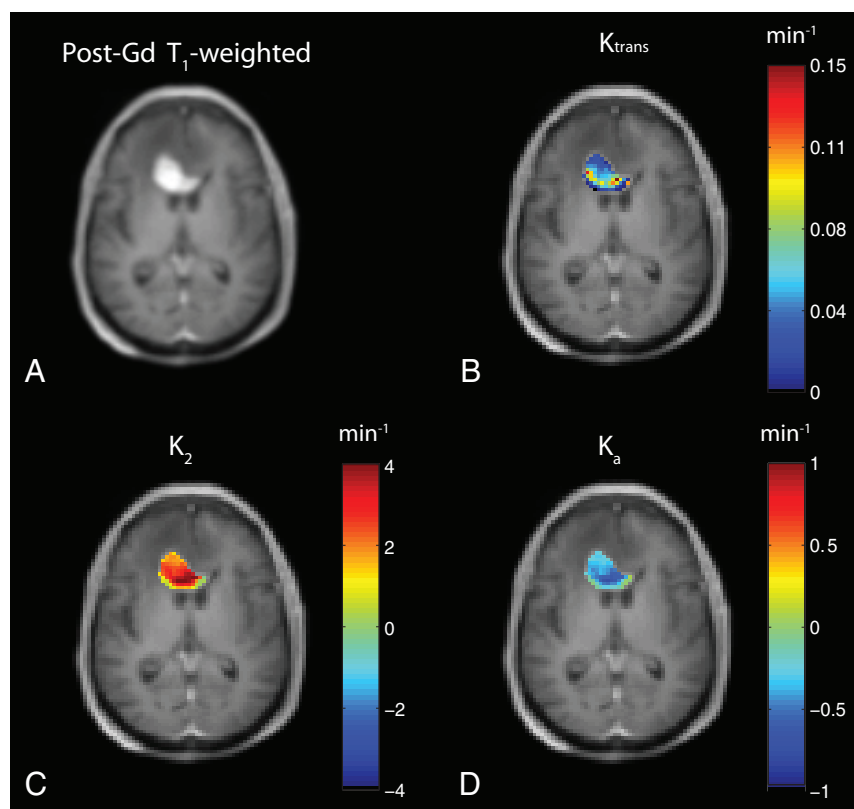

FIG 2. A, T1-weighted post-Gd anatomic image showing a high-grade brain tumor. Sample computed permeability maps (units in minute^{-1}), K^{trans} (B), K_2 (C), and K_a (D).

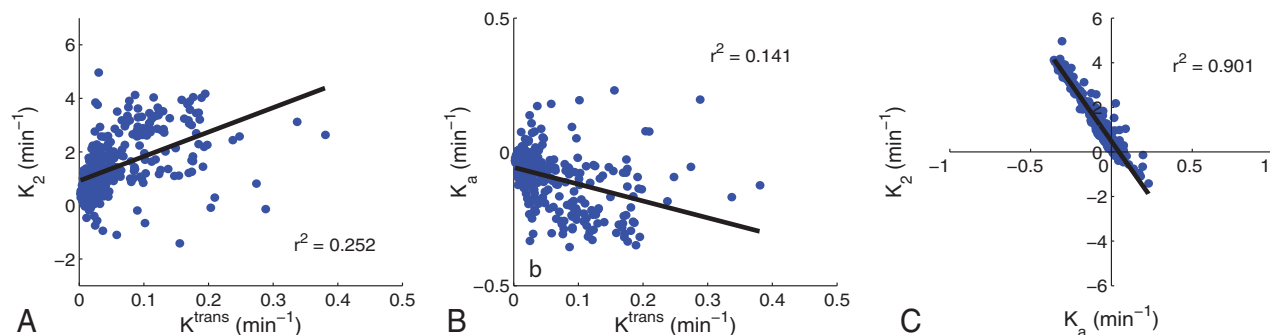

FIG 3. A, Sample voxelwise comparison between K_2 at TE₂ and K^{trans} . B, Sample voxelwise comparison between K_a at TE₂ and K^{trans} . C, Voxelwise comparison between K_2 (y-axis) and K_a (x-axis). Linear regression line shown in black.

to have a significant quadratic relationship ($P = .031$ and $P = .005$, respectively) with v_e .

DISCUSSION

DCE-MR imaging estimates of vascular permeability, often reported via K^{trans} , have been shown to be helpful in deciphering

brain tumor grade²¹ and in predicting disease prognosis.^{25,38} Unlike DCE-MR imaging, DSC-MR imaging acquisitions can actually be confounded by the increased vascular permeability present in brain tumors, requiring strategies for leakage correction of the MR imaging signal time courses. Rate constants (K_2 and K_a) computed from these correction techniques have been suggested to

reflect vessel permeability.^{7,28} To evaluate this relationship, we performed a simultaneous comparison between K^{trans} and the parameters K_2 and K_a using multiecho DSC-MR imaging. In general, the range of K_2 and K_a estimates in this study was observed to be larger than that of K^{trans} , though they were consistent with previous measures in brain tumors.^{8,10,28} Voxelwise linear relationships between K_2 and K_a and the parameter K^{trans} were found to be non-significant when computed from the same dataset. Although a nonlinear relationship between K_a and K^{trans} was previously presented in simulations,¹⁰ this work provides additional in vivo confirmation. The individual correlations observed here between K_2 and K^{trans} in gliomas were similar to those observed by Bonekamp et al³⁰ using maximum K^{trans} and K_2 values from whole-tumor ROIs. Although the lack of a strong linear correlation with K^{trans} suggests potential limitations with extracting permeability estimates from DSC-MR imaging correction methods themselves, it should not, however, be interpreted as a failure of these techniques to reliably correct CBV measures for CA leakage.

The effect of TE on K_2 and K_a was also studied. From Fig 4, we observed a significant increase (decrease) in estimates of K_2 (K_a) with a shorter TE. This is due, in part, to the decrease in T_2^* weighting with decreasing TE and subsequent dominance of T1 leakage effects. Liu et al⁸ previously explored the effect of TE on K_2 in numeric simula-

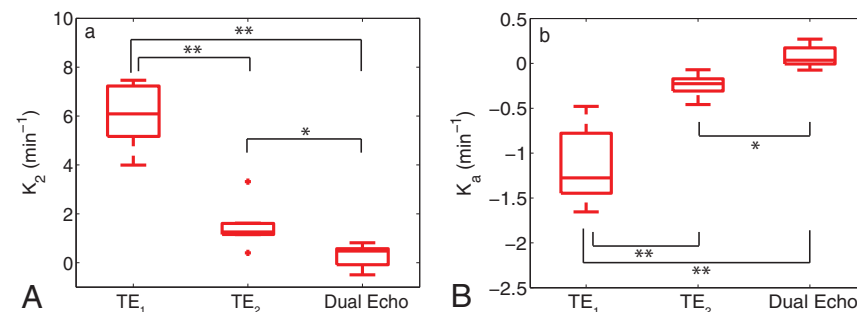

FIG 4. Boxplots of median parameter estimates (from all patients) calculated at various TEs for K_2 (A) and K_a (B). Boxplots display the median, 25th, and 75th percentiles (edges of box) and extreme data points (whiskers). Outliers are plotted individually (plus sign). Significance was determined by the Mann-Whitney U test. * indicates $P < .01$; **, $P < .001$. Note: Positive outlier for K_2 at TE₁ not pictured.

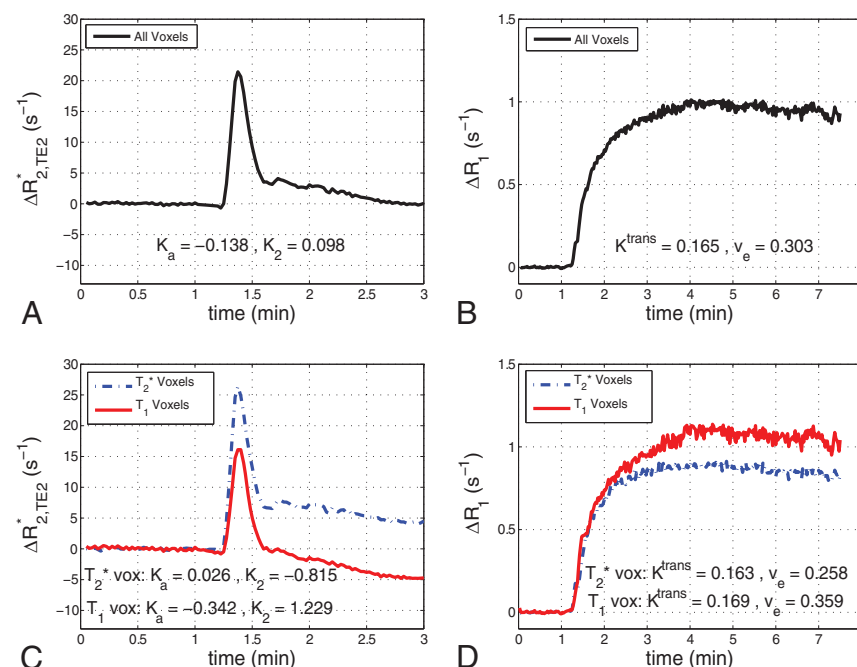

FIG 5. Sample mean $\Delta R_{2,TE2}^*$ time course (TE = 31 ms) for a tumor ROI (A) and the resulting ΔR_1 time course (B). Mean $\Delta R_{2,TE2}^*$ (C) and ΔR_1 (D) time courses from the same tumor with voxels separated by whether they predominately exhibit T2^{*} leakage effects (T2^{*} voxels) or T1 leakage effects (T1 voxels).

Table 2: Patient-specific estimates of DSC-MRI and DCE-MRI parameters separated by the predominant leakage effect

Patient No.	No. of Voxels (%)		K_2 (min ⁻¹)		K_a (min ⁻¹)		K^{trans} (min ⁻¹)		v_e	
	T1	T2*	T1	T2*	T1	T2*	T1	T2*	T1	T2*
1	44 (79%)	12 (21%)	1.807	1.205	-0.373	-0.250	0.223	0.066	0.221	0.072
2	214 (45%)	265 (55%)	1.229	-0.815	-0.342	0.026	0.169	0.163	0.359	0.258
3	126 (61%)	79 (39%)	2.374	0.822	-0.372	-0.117	0.089	0.038	0.328	0.150
4	368 (47%)	417 (53%)	1.767	0.700	-0.536	-0.469	0.104	0.078	0.228	0.140
5	187 (56%)	147 (44%)	1.975	0.787	-0.149	-0.025	0.069	0.044	0.284	0.107
6	734 (93%)	52 (7%)	3.726	0.240	-0.256	0.004	0.099	0.050	0.290	0.138
7	16 (64%)	9 (36%)	2.591	0.025	-0.418	0.024	0.200	0.179	0.203	0.107
Mean _w			2.627	0.289	-0.329	-0.208	0.109	0.092	0.285	0.167

Note:—Mean_w indicates weighted mean.

tions and noted that changes in the actual vascular permeability should not affect the polarity of K_2 , though changes in imaging parameters (eg, TE) could. Before the current study, a similar analysis with K_a had not yet been performed, to our knowledge.

In addition to TE, the intrinsic presence of competing and simultaneous T1 and T2* leakage effects, within a given voxel, were integral in determining the value of K_2 and K_a . As shown in Fig 5, competing T1 and T2* leakage effects can produce a ΔR_2^* time course that paradoxically appears to be free of CA extravasation effects. This is misleading because the dynamic ΔR_2^* information reveals appreciable CA leakage, resulting in moderate estimates of K^{trans} . As noted by Bjørnerud et al,¹⁰ the presence of both T1 and T2* relaxation effects in the extracellular extravascular space may drive K_a (and K_2) toward zero, resulting in artifactually low estimates. As an example, in the smallest 10% of all voxels (based on the magnitude of K_a), the mean K^{trans} was observed to be 50% larger than $|K_a|$. Conversely, the magnitude of the mean K_a was $\approx 3\times$ larger than K^{trans} when computed using all voxels. Additionally, the mean value of K_2 and K_a , computed from the aforementioned subset of voxels (smallest 10%), was almost an order of magnitude smaller than the respective mean K_2 and K_a computed using all voxels. These findings clearly have implications for the reliability of these parameters as measures of vascular permeability.

In general, the relationship of K_2 and K_a with K^{trans} may indicate an inaccurate assumption that these parameters solely reflect vessel permeability in brain tumors. When separated into T1 and T2* voxel cohorts, the mean values of K_2 and K_a across patients were found to be significantly different from one another (Table 2). The same was true for v_e . Similar to the previous observation between K_a and K^{trans} in vivo,¹¹ a significant quadratic relationship was observed between K_2 and K_a and v_e across all patients. To this end, a recent theoretic study by Liu et al³⁹ demonstrated a potential relationship between v_e and the ratio of the parameters K_1 and K_2 from the Weisskoff correction method. These results indicate that K_2 and K_a may also be influenced by the extravasation space of the CA.

The data in Table 2 also revealed that T1 voxels demonstrated larger v_e values than those found in T2* voxels. This result likely originates from the underlying biophysical basis of T1 and T2* leakage effects. As in DCE-MR imaging, T1 leakage effects result from the direct interaction of CA with the extracellular extravascular water. Accordingly, the physiologic factors that drive the tissue CA concentration (compartmental volume fractions, perfusion, and vascular permeability) and physical properties (CA T1 relaxivity, precontrast T1) and pulse sequence parameters (TR, flip angle) all influence the shape and magnitude of T1 leakage effects on DSC-MR imaging signals. In addition to physiologic factors and imaging parameters, T2* leakage effects are influenced by intravoxel susceptibility differences created by the spatial distribution of the CA within a voxel. Recently, Semmineh et al⁴⁰ demonstrated that these effects are predominantly influenced by cellular properties, including density, size, distribution, and shape. Consistent with the results presented herein, stronger T2* leakage effects were observed for tissues with higher cell density (or lower v_e). In general, the dependency of T2* leakage effects on tumor cellularity manifests as changes in the effective T2* relaxivity of the CA. So unlike T1 leakage effects, where the T1 relax-

ivity of the CA is essentially constant within and across tumors, the T2* relaxivity may vary from voxel to voxel as the cellular properties change.⁴¹

The variable CA T2* relaxivity also has important implications for the interpretation of the extracted K_2 and K_a parameters. Although voxels were designated as predominantly exhibiting either T1 or T2* leakage effects, the signal of each voxel is the summation of these competing effects, as previously discussed. In the limiting case in which T2* leakage effects are absent and the signals only reflect T1 leakage effects, the K_2 and K_a parameters are primarily driven by the underlying CA kinetics and the assumptions built into the correction models and can be understood accordingly. However, when there are competing T1 and T2* effects, K_2 and K_a represent a complex balance between the CA kinetics and the tissue microstructure. Practically, this implies that a positive and negative estimate of K_2 or K_a of the same absolute value may not reflect the same combination of vascular permeability, tissue compartment size, or microstructural geometry. Similarly, K_2 and K_a values that are equivalent within or across tumors may not reflect the same underlying physiologic environment because they could originate from unique combinations of competing T1 and T2* effects. This observation may help further explain the discrepancies in using K_2 and K_a to evaluate tumor grade and to assess treatment response.^{11,28,29} Computational studies that account for the underlying biophysical basis of the DSC-MR imaging signal could be used to systematically investigate and provide insight into the complex interaction between T1 and T2* leakage effects and the derived K_2 and K_a values.

The use of multiecho DSC-MR imaging in this study enabled measures of DCE-MR imaging signals and, subsequently, computation of the associated K^{trans} maps. As mentioned above, an alternative approach to collect both datasets in the same examination is to acquire DCE-MR imaging data during a preload of CA. This step enables the use of traditional DCE-MR imaging pulse sequences, ones that typically have higher spatial (and lower temporal) resolution. For the purpose of the study, this approach would have enabled the comparison of more conventionally derived K^{trans} values with K_2 and K_a . However, the addition of a preload to this study would have reduced T1 leakage effects and increased T2* leakage effects. It is unclear how this change would influence the correlation among K^{trans} , K_2 , and K_a . Another limitation of this study is the small sample size. While the findings are likely to hold in a larger population of patients with gliomas, it would be valuable to expand the tumor types considered (eg, primary central nervous system lymphoma and brain metastasis) as different histologic subtypes have been shown to express varying degrees of T1 and T2* leakage effects.

CONCLUSIONS

This study investigated the use of DSC-MR imaging for estimating vascular permeability in brain tumors. Implementation of common DSC-MR imaging leakage-correction techniques afforded the computation of rate constants (K_2 and K_a) postulated to report on vessel permeability. Additionally, the acquisition of multiecho data allowed the computation of the DCE-MR imaging pharmacokinetic parameter K^{trans} . A voxelwise comparison among the parameters K_2 , K_a , and K^{trans} revealed nonsignificant linear correlations that may be attributed, in part, to competing

T1 and T2* leakage effects and the effect of TE on K_2 and K_a . Further investigation also revealed a significant quadratic relationship between K_2 and K_a and the DCE-MR imaging parameter v_e . On the basis of these findings, caution should be used in assuming a direct relationship between K_2 and K_a and vascular permeability in brain tumors. Furthermore, the acquisition of K^{trans} from multiecho DSC-MR imaging data may provide a convenient method for simultaneously measuring vascular permeability and perfusion in brain tumors.

Disclosures: Jack T. Skinner—RELATED: Grant: National Institutes of Health.* C. Chad Quarles—RELATED: Grant: National Institutes of Health.* *Money paid to the institution.

REFERENCES

- Shubik P. Vascularization of tumors: a review. *J Cancer Res Clin Oncol* 1982;103:211–26 CrossRef Medline
- Boxerman JL, Schmainda KM, Weisskoff RM. Relative cerebral blood volume maps corrected for contrast agent extravasation significantly correlate with glioma tumor grade, whereas uncorrected maps do not. *AJNR Am J Neuroradiol* 2006;27:859–67 Medline
- Paulson ES, Schmainda KM. Comparison of dynamic susceptibility-weighted contrast-enhanced MR methods: recommendations for measuring relative cerebral blood volume in brain tumors. *Radiology* 2008;249:601–13 CrossRef Medline
- Quarles CC, Gochberg DF, Gore JC, et al. A theoretical framework to model DSC-MRI data acquired in the presence of contrast agent extravasation. *Phys Med Biol* 2009;54:5749–66 CrossRef Medline
- Schmainda KM, Prah M, Connelly J, et al. Dynamic-susceptibility contrast agent MRI measures of relative cerebral blood volume predict response to bevacizumab in recurrent high-grade glioma. *Neuro Oncol* 2014;16:880–88 CrossRef Medline
- Paulson E, Prah DE, Schmainda KM. Compensation of confounding T1 and T2 dipolar and residual susceptibility effects in DSC-MRI using dual-echo SPIRAL. In: *Proceedings of the Annual Meeting of the International Society for Magnetic Resonance in Medicine*, Berlin, Germany. May 19–25, 2007:2811
- Weisskoff RM, Boxerman JL, Sorensen AG. Simultaneous blood volume and permeability mapping using a single Gd-based contrast agent. In: *Proceedings of the Annual Meeting of the International Society for Magnetic Resonance in Medicine*, San Francisco, California. August 6–12, 1994:279
- Liu HL, Wu YY, Yang WS, et al. Is Weisskoff model valid for the correction of contrast agent extravasation with combined T1 and T2* effects in dynamic susceptibility contrast MRI? *Med Phys* 2011;38:802–09 CrossRef Medline
- Quarles CC, Ward BD, Schmainda KM. Improving the reliability of obtaining tumor hemodynamic parameters in the presence of contrast agent extravasation. *Magn Reson Med* 2005;53:1307–16 CrossRef Medline
- Bjornerud A, Sorensen AG, Mouridsen K, et al. T1- and T2*-dominant extravasation correction in DSC-MRI: part I—theoretical considerations and implications for assessment of tumor hemodynamic properties. *J Cereb Blood Flow Metab* 2011;31:2041–53 CrossRef Medline
- Emblem KE, Bjornerud A, Mouridsen K, et al. T(1)- and T(2)(*)-dominant extravasation correction in DSC-MRI: part II—predicting patient outcome after a single dose of cediranib in recurrent glioblastoma patients. *J Cereb Blood Flow Metab* 2011;31:2054–64 CrossRef Medline
- Vonken EJ, van Osch MJ, Bakker CJ, et al. Measurement of cerebral perfusion with dual-echo multi-slice quantitative dynamic susceptibility contrast MRI. *J Magn Reson Imaging* 1999;10:109–17 Medline
- Miyati T, Banno T, Mase M, et al. Dual dynamic contrast-enhanced MR imaging. *J Magn Reson Imaging* 1997;7:230–35 CrossRef Medline
- Uematsu H, Maeda M, Sadato N, et al. Blood volume of gliomas determined by double-echo dynamic perfusion-weighted MR imaging: a preliminary study. *AJNR Am J Neuroradiol* 2001;22:1915–19 Medline
- Vonken EP, van Osch MJ, Bakker CJ, et al. Simultaneous quantitative cerebral perfusion and Gd-DTPA extravasation measurement with dual-echo dynamic susceptibility contrast MRI. *Magn Reson Med* 2000;43:820–27 Medline
- Quarles CC, Gore JC, Xu L, et al. Comparison of dual-echo DSC-MRI- and DCE-MRI-derived contrast agent kinetic parameters. *Magn Reson Imaging* 2012;30:944–53 CrossRef Medline
- Skinner JT, Robison RK, Elder CP, et al. Evaluation of a multiple spin- and gradient-echo (SAGE) EPI acquisition with SENSE acceleration: applications for perfusion imaging in and outside the brain. *Magn Reson Imaging* 2014;32:1171–80 CrossRef Medline
- Tofts PS. Modeling tracer kinetics in dynamic Gd-DTPA MR imaging. *J Magn Reson Imaging* 1997;7:91–101 CrossRef Medline
- Tofts PS, Brix G, Buckley DL, et al. Estimating kinetic parameters from dynamic contrast-enhanced T(1)-weighted MRI of a diffusable tracer: standardized quantities and symbols. *J Magn Reson Imaging* 1999;10:223–32 Medline
- Schmiedeskamp H, Andre JB, Straka M, et al. Simultaneous perfusion and permeability measurements using combined spin- and gradient-echo MRI. *J Cereb Blood Flow Metab* 2013;33:732–43 CrossRef Medline
- Zhang N, Zhang L, Qiu B, et al. Correlation of volume transfer coefficient K^{trans} with histopathologic grades of gliomas. *J Magn Reson Imaging* 2012;36:355–63 CrossRef Medline
- Cha S, Yang L, Johnson G, et al. Comparison of microvascular permeability measurements, $K^{(trans)}$, determined with conventional steady-state T1-weighted and first-pass T2*-weighted MR imaging methods in gliomas and meningiomas. *AJNR Am J Neuroradiol* 2006;27:409–17 Medline
- Ah-See ML, Makris A, Taylor NJ, et al. Early changes in functional dynamic magnetic resonance imaging predict for pathologic response to neoadjuvant chemotherapy in primary breast cancer. *Clin Cancer Res* 2008;14:6580–89 CrossRef Medline
- George ML, Dzik-Jurasz AS, Padhani AR, et al. Non-invasive methods of assessing angiogenesis and their value in predicting response to treatment in colorectal cancer. *Br J Surg* 2001;88:1628–36 CrossRef Medline
- Armitage PA, Schwindack C, Bastin ME, et al. Quantitative assessment of intracranial tumor response to dexamethasone using diffusion, perfusion and permeability magnetic resonance imaging. *Magn Reson Imaging* 2007;25:303–10 CrossRef Medline
- Batchelor TT, Sorensen AG, di Tomaso E, et al. AZD2171, a pan-VEGF receptor tyrosine kinase inhibitor, normalizes tumor vasculature and alleviates edema in glioblastoma patients. *Cancer Cell* 2007;11:83–95 CrossRef Medline
- Toh CH, Wei KC, Chang CN, et al. Differentiation of primary central nervous system lymphomas and glioblastomas: comparisons of diagnostic performance of dynamic susceptibility contrast-enhanced perfusion MR imaging without and with contrast-leakage correction. *AJNR Am J Neuroradiol* 2013;34:1145–49 CrossRef Medline
- Provenzale JM, Wang GR, Brenner T, et al. Comparison of permeability in high-grade and low-grade brain tumors using dynamic susceptibility contrast MR imaging. *AJR Am J Roentgenol* 2002;178:711–16 CrossRef Medline
- Donahue KM, Krouwer HG, Rand SD, et al. Utility of simultaneously acquired gradient-echo and spin-echo cerebral blood volume and morphology maps in brain tumor patients. *Magn Reson Med* 2000;43:845–53 Medline
- Bonekamp D, Deike K, Wiestler B, et al. Association of overall survival in patients with newly diagnosed glioblastoma with contrast-enhanced perfusion MRI: comparison of intraindividually matched T1- and T2 (*)-based bolus techniques. *J Magn Reson Imaging* 2015;42:87–96 CrossRef Medline
- Schmiedeskamp H, Straka M, Newbould RD, et al. Combined spin-

- and gradient-echo perfusion-weighted imaging. *Magn Reson Med* 2012;68:30–40 CrossRef Medline
32. Carroll TJ, Rowley HA, Haughton VM. Automatic calculation of the arterial input function for cerebral perfusion imaging with MR imaging. *Radiology* 2003;227:593–600 CrossRef Medline
 33. Newton AT, Skinner JT, Quarles CC. Automatic AIF estimation in multi-echo DSC-MRI of pediatric patients: avoiding the noise floor. In: *Proceedings of the Annual Meeting of the International Society for Magnetic Resonance in Medicine*, Salt Lake City, Utah. April 20–26, 2013
 34. Liu HL, Pu Y, Liu Y, et al. Cerebral blood flow measurement by dynamic contrast MRI using singular value decomposition with an adaptive threshold. *Magn Reson Med* 1999;42:167–72 Medline
 35. Kuperman VY, Karczmar GS, Blomley MJ, et al. Differentiating between T1 and T2* changes caused by gadopentetate dimeglumine in the kidney by using a double-echo dynamic MR imaging sequence. *J Magn Reson Imaging* 1996;6:764–68 CrossRef Medline
 36. Landis CS, Li X, Telang FW, et al. Determination of the MRI contrast agent concentration time course in vivo following bolus injection: effect of equilibrium transcytolemmal water exchange. *Magn Reson Med* 2000;44:563–74 Medline
 37. Skinner JT, Yankeelov TE, Peterson TE, et al. Comparison of dynamic contrast-enhanced MRI and quantitative SPECT in a rat glioma model. *Contrast Media Mol Imaging* 2012;7:494–500 CrossRef Medline
 38. Mills SJ, Patankar TA, Haroon HA, et al. Do cerebral blood volume and contrast transfer coefficient predict prognosis in human glioma? *AJNR Am J Neuroradiol* 2006;27:853–58 Medline
 39. Liu Y, Ding W, Bensheng Q. Extravascular extracellular space fraction measurement by DSC-MRI: a theoretical study. In: *Proceedings of the Annual Meeting of the International Society for Magnetic Resonance in Medicine and European Society for Magnetic Resonance in Medicine*, Milan, Italy. May 10–16, 2014
 40. Semmineh NB, Xu J, Boxerman JL, et al. An efficient computational approach to characterize DSC-MRI signals arising from three-dimensional heterogeneous tissue structures. *PLoS One* 2014;9:e84764 CrossRef Medline
 41. Semmineh NB, Xu J, Skinner JT, et al. Assessing tumor cytoarchitecture using multiecho DSC-MRI derived measures of the transverse relaxivity at tracer equilibrium (TRATE). *Magn Reson Med* 2015;74:772–84 CrossRef Medline