

Are your MRI contrast agents cost-effective?

Learn more about generic Gadolinium-Based Contrast Agents.



**AJNR**

**Bilateral Aberrant Internal Carotid Arteries  
with Bilateral Persistent Stapedial Arteries  
and Bilateral Duplicated Internal Carotid  
Arteries**

John D. Roll, Martin A. Urban, Theodore C. Larson,  
Philippe Gailloud, Pradeep Jacob and H. Ric Harnsberger

This information is current as  
of April 18, 2024.

*AJNR Am J Neuroradiol* 2003, 24 (4) 762-765  
<http://www.ajnr.org/content/24/4/762>

## Case Report

# Bilateral Aberrant Internal Carotid Arteries with Bilateral Persistent Stapedial Arteries and Bilateral Duplicated Internal Carotid Arteries

John D. Roll, Martin A. Urban, Theodore C. Larson III, Philippe Gailloud, Pradeep Jacob, and H. Ric Harnsberger

**Summary:** A 5-year-old boy was evaluated for a left retrotympanic mass found at otoscopy. Subsequent petrous bone CT and MR angiographic examinations demonstrated bilateral aberrant internal carotid, bilateral stapedial artery persistence, and bilateral duplicated internal carotid arteries. Imaging findings and their clinical relevance are discussed. A second case of unilateral aberrant internal carotid artery with a persistent stapedial artery is included for comparison.

An aberrant internal carotid artery (ICA) in the middle ear is a rare congenital finding. If the diagnosis is not made before middle ear surgery is performed, hemorrhage, stroke, or death may occur as a result of injury to the vessel.

A persistent stapedial artery (PSA) is a more benign congenital diagnosis; however, symptoms of hearing loss and tinnitus may be present. Tinnitus was noted to resolve in one case after lysis and cauterization of the PSA (1). Stapes surgery is complicated by the presence of a PSA because the artery passes through the obturator foramen of the stapes. Stapes surgery may result in injury to the PSA; however, Govaerts et al (2) are not aware of cases in which damage to the PSA has led to unfavorable results.

A duplicated ICA is a rare congenital variant of little consequence other than possible associated findings such as an aberrant ICA. If neck or tonsil surgery is contemplated, knowledge of the presence of duplicated ICAs may be important.

retrotympanic mass was noted during otoscopy of the left ear. Subsequent CT of the petrous bones demonstrated bilateral aberrant ICAs (Fig 1A), and an absent foramen spinosum bilaterally (Fig 2A). Bilateral PSAs were identified in the middle ear and facial nerve canal (Fig 3A). The exocranial orifice of the carotid canal was noted to be present but hypoplastic (Fig 4A, 5).

The patient had no symptoms related to these anatomic findings. Audiograms showed mild low-frequency hearing loss involving the left ear and normal hearing in the right ear. This has remained stable over the past 5 years.

When the patient was aged 10 years, his parents noticed a left-ear bruit when they placed their ear next to the left ear of the patient. With exercise, this increased to a palpable thrill. A subtle right-ear bruit was audible with a stethoscope. However, the patient only reported hearing a mild bruit immediately after exertion. Repeat CT demonstrated no apparent change. MR angiography (MRA) demonstrated the known bilateral aberrant ICAs with the PSAs and confirmed flow in the native hypoplastic carotid canals (Fig 6). Also noted was the origin of right occipital artery from the larger of the duplicated right cervical ICA.

### Case 2

An otolaryngologist evaluated a 10-year-old girl for otitis media. At otoscopy, a left retrotympanic pulsatile mass was noted. Subsequent CT scans of the petrous bone demonstrated a left aberrant ICA (Fig 1B), an absent left foramen spinosum (Fig 2B), a left PSA (Fig 3B), and a hypoplastic native exocranial carotid canal on the left side (Fig 4B). No further imaging studies were performed. Audiograms revealed a mild low-frequency hearing loss involving the left ear and normal hearing in the right ear. No clinical symptoms were referable to these anatomic findings.

## Case Reports

### Case 1

A 5-year-old boy presented to his pediatrician for a follow-up visit after treatment for otitis media of the left ear. A

Received July 10, 2002; accepted July 18.

Presented at the 40th Annual Meeting of the American Society of Neuroradiology, Vancouver, B.C., May 10–17, 2002.

From the Departments of Radiology, Vanderbilt University Medical Center, Nashville, TN (J.D.R., T.C.L.); Saint Anthony Medical Center, Rockford, IL (M.A.U.); the Johns Hopkins Hospital, Baltimore, MD (P.G.); the University of Tennessee, Knoxville (P.J.); and the University of Utah, Salt Lake City (H.R.H.).

Address reprint requests to John D. Roll, MD, Vanderbilt University Medical Center, Department of Radiology and Radiological Sciences, 21st Ave South, Nashville, TN 37232-2675.

© American Society of Neuroradiology

## Discussion

Many authors (1–6) have discussed the embryologic development of the cervical and cranial vasculature. Now, an aberrant ICA is generally accepted to be a collateral pathway that occurs as a result of agenesis of the first embryonic segment of the ICA. The inferior tympanic branch of the ascending pharyngeal artery anastomoses with the caroticotympanic artery (hyoid artery remnant) of the ICA. The aberrant ICA variant may therefore be more accurately referred to as “the inferior tympano-caroticotympanic variant,” as suggested by Lasjaunias (3). The inferior tympanic artery passes through the inferior tympanic canal (Jacobsen canal) at the skull base, with a resultant characteristic narrowing of the vessel.

Characteristic angiographic findings of aberrant

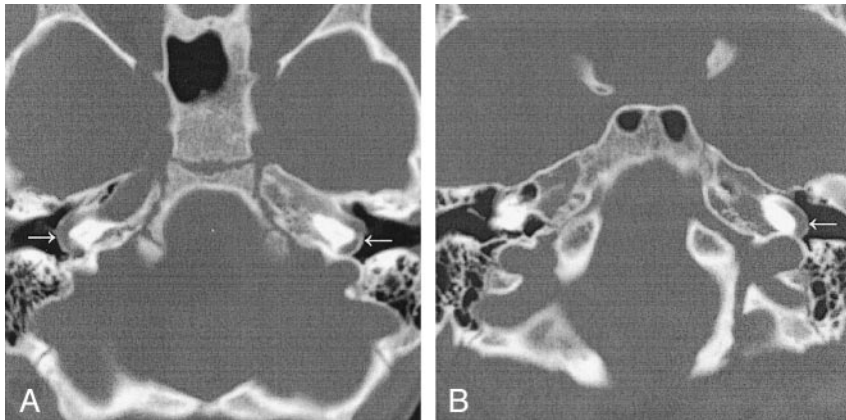

FIG 1. Aberrant ICAs (*arrows*) in the middle ear.

A, Case 1. CT scan demonstrates bilateral aberrant ICAs.

B, Case 2. CT scan demonstrates left aberrant ICA.

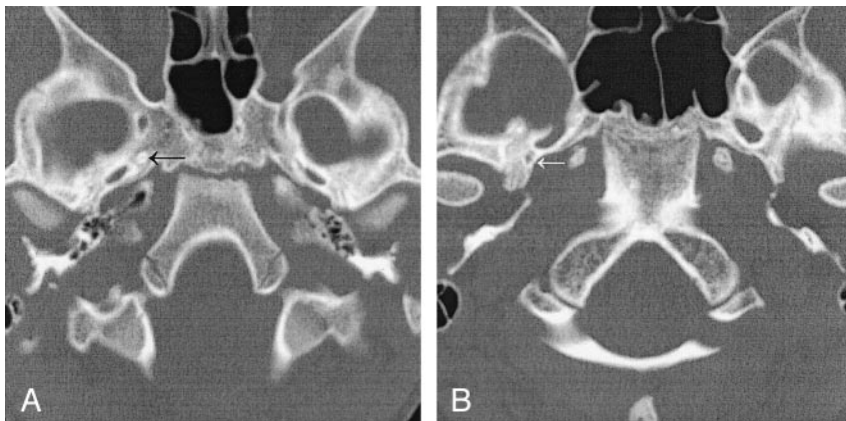

FIG 2. Absent foramen spinosum.

A, Case 1. CT scan demonstrates bilateral absence of the foramen spinosum. A foramen of Vesalius is noted on this image on the right (*arrow*) and was present on the left on additional images (not shown).

B, Case 2. CT scan demonstrates a right foramen spinosum on the right (*arrow*) and absence on the left.

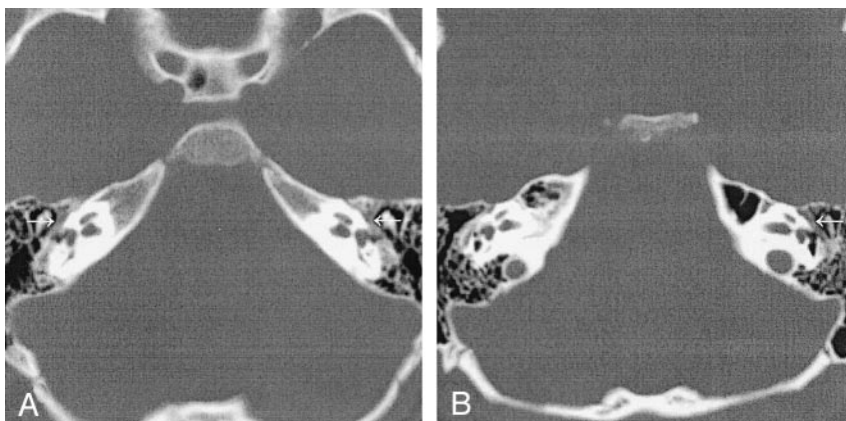

FIG 3. Thickened contents of the horizontal facial canal.

A, Case 1. CT scan shows bilateral thickening from PSAs.

B, Case 2. CT scan shows left-sided thickening.

ICA include lateral extension of the ICA well beyond the vestibular line of Lapayowker (7).

CT is considered one of the most reliable ways to diagnose an aberrant ICA (8–10). Findings include the following: A reduced-caliber aberrant ICA enters the middle ear through the enlarged inferior tympanic canal within the caroticojugular spine. The vessel takes a sharp turn anteriorly and crosses the promontory to continue on to the horizontal portion of the petrous carotid. Because the aberrant ICA is present in the middle ear, the normal bone covering the artery is absent. The vertical portion of the carotid canal may be absent or hypoplastic.

Dephasing of the spins due to turbulence, with loss

of the signal intensity on the three-dimensional (3D) time-of-flight MRA image in case 1, is evident beyond the expected location of the inferior tympanic canal; this effect accounted for the patient's bruits. MRA findings of aberrant ICA have been described (11); these include a lateral and superior location of the carotid genu in the middle ear on the anteroposterior projection and the posterior and superior location of this structure on the lateral projection.

The stapedia artery is persistent when the embryonic stapedia artery does not regress completely. This condition usually results in the stapedia artery supplying the middle meningeal artery territory. Congenital absence of the foramen spinosum is present in



FIG 4. Carotid canals and inferior tympanic canals.

A, Case 1. CT scan shows bilateral hypoplastic carotid canals (*horizontal arrows*) and enlarged bilateral inferior tympanic canals (*vertical arrows*) through which the aberrant ICA (inferior tympanic artery portion) passes.

B, Case 2. CT scan shows a normal carotid canal (*horizontal arrow on the patient's right*), a hypoplastic carotid canal (*horizontal arrow on the patient's left*), and the inferior tympanic canal (*vertical arrow*) with the aberrant ICA.

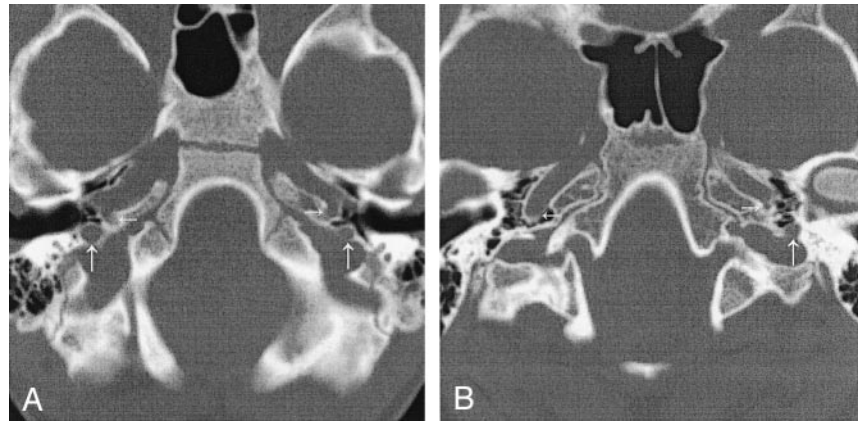

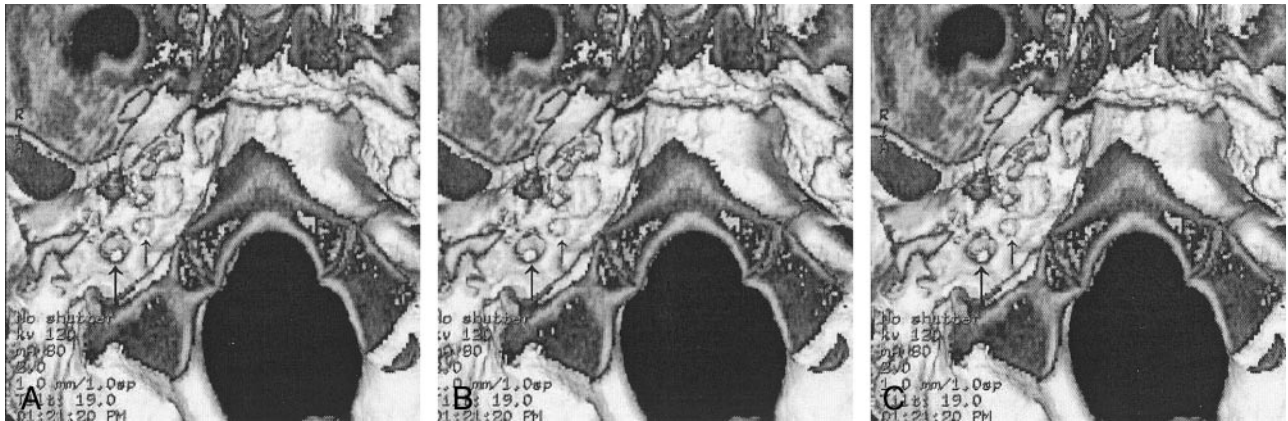

FIG 5. Case 1. 3D CT scans of the of the exocranial foramen with stereoscopic views. Images A and B are for cross-eyed viewing, and images B and C are for parallel-eye viewing. The right inferior tympanic canal (*left arrow*) shows a bony constriction. The hypoplastic right carotid canal is shown with the *right arrow*.

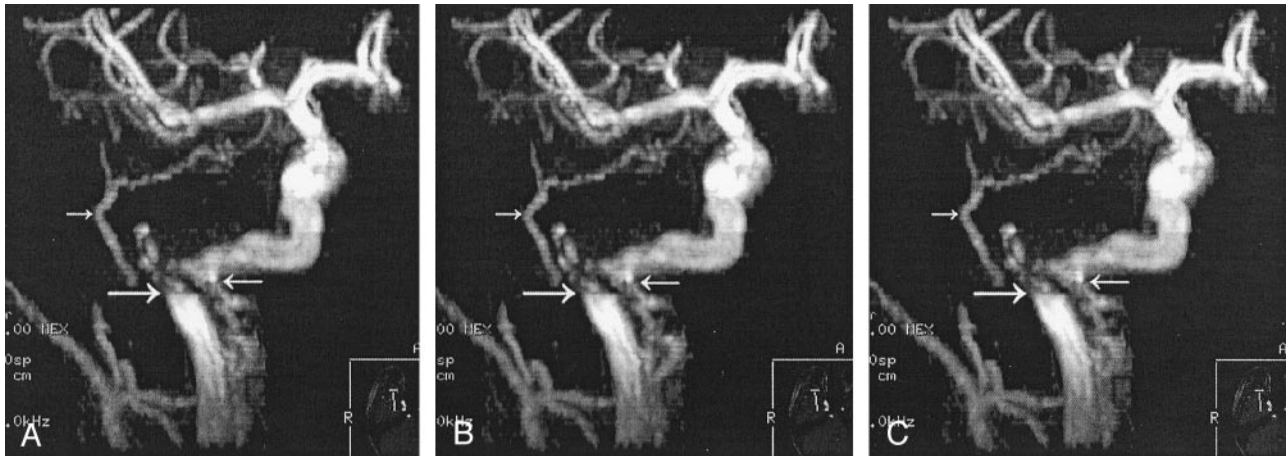

FIG 6. Case 1. Stereoscopic MRA images of the right carotid. Images A and B are for cross-eyed viewing, and images B and C are for parallel-eyed viewing. The *top left arrow* shows the PSA supplying the middle meningeal distribution. The *right arrow* shows the duplicated ICA (carotid branch of the ascending pharyngeal artery). The *bottom left arrow* points to the turbulent blood flow at the inferior tympanic canal in the aberrant ICA. Views of the left ICA showed similar findings (not shown).

3.2% of the population (12); therefore, additional findings demonstrating the course of the PSA are needed to confirm its presence. These findings include a small canaliculus exiting the carotid canal (in cases in which aberrant ICA is not present), the presence of a linear soft-tissue attenuation crossing the

middle ear over the promontory, an enlarged facial nerve canal, or a separate and parallel canal (13).

In a case presented by Lasjaunias (3), courtesy of R. Willinsky, the duplicated ICAs had an appearance strikingly similar to that of case 1. The anatomic explanation of the two channels carrying the ICA flow

is that one channel is the inferior tympanic artery branch of the ascending pharyngeal artery, and the other channel is the carotid branch of the superior pharyngeal branch of the pharyngeal trunk of the ascending pharyngeal artery. In case 1, we propose the same anatomic explanation for the bilateral duplicated channels of the ICAs. We hypothesize that the stenosis at the inferior tympanic canal bilaterally results in the need for an additional collateral supply from the carotid branch of the ascending pharyngeal artery.

The surgical incidence of PSA is quoted as 1:5,000 to 1:10,000 (0.02–0.01%) with stapes surgery (2). This incidence is different from that from a histopathologic study in which five PSAs were found in 1,045 temporal bones, for an incidence of 0.48% (14).

The incidence of aberrant ICA and the incidence of aberrant ICA with PSA is unknown; however, several case reports exist (1, 6, 15, 16). Retrospective and prospective evaluation of cases of aberrant ICA may be helpful to determine the true incidence of this association. The incidence of a duplicated ICA is also unknown.

Six previous reports of bilateral aberrant ICAs (17–22) and 13 previous cases of bilateral PSAs (2, 6, 23) are known. No cases of bilateral duplicated ICAs or cases of bilateral aberrant carotid arteries with bilateral PSAs have been previously reported.

### Conclusion

Recognizing the findings of an aberrant ICA is important to avoid potentially severe surgical complications. The identification of PSAs is also helpful in the evaluation of tinnitus and hearing loss.

We present what we believe to be the first reported case of bilateral aberrant ICAs with bilateral PSAs and bilateral duplicated ICAs.

### References

1. Silbergleit R, Quint DJ, Mehta BA, Patel SC, Metes JJ, Noujaim SE. **The persistent stapedia artery.** *AJNR Am J Neuroradiol* 2000; 21:572–577
2. Govaerts PJ, Marquet TF, Cremers CWRJ, Offeciers FE. **Persis-**

- tent stapedia artery: does it prevent successful surgery?** *Ann Otol Rhinol Laryngol* 1993;102:724–728
3. Lasjaunias P, Berenstein A, Ter Brugge KG. *Surgical Neuroangiography, Clinical Vascular Anatomy and Variations.* 2nd ed. New York: Springer-Verlag; 2001
4. Padgett DH. **The development of the cranial arteries in the human embryo.** *Contrib Embryol* 1948;32:205–261
5. Congdod ED. **Transformation of the aortic-arch system during the development of the human embryo.** *Contrib Embryol* 1922;14:47–110
6. Steffen TH. **Vascular anomalies of the middle ear.** *Laryngoscope* 1968;78:171–197
7. Lapayowker MS, Liebman EP, Ronis ML, Safer JN. **Presentation of the internal carotid artery as a tumor of the middle ear.** *Radiology* 1971;98:293–297
8. Swartz JD, Buzarnic ML, Naidich TP, Lowry LD, Doan HT. **Aberrant internal carotid artery lying within the middle ear.** *Neuroradiology* 1985;27:322–326
9. Lo WWM, Solti-Bohman LG, McElveen JT. **Aberrant Carotid artery: radiologic diagnosis with emphasis on high-resolution computed tomography.** *Radiographics* 1985;5:985–993
10. McElveen JT, Lo WWM, El Gabri TH, Nigri P. **Aberrant internal carotid artery: classic findings on computed tomography.** *Otolaryngol Head Neck Surg* 1986;94:616–621
11. Davis WL, Harnsberger HR. **MR Angiography of an aberrant internal carotid artery.** *AJNR Am J Neuroradiol* 1991;12:1225
12. Ginsberg LE, Pruett SW, Chen MYM, Elster AD. **Skull-based foramina of the middle cranial fossa: reassessment of normal variation with high-resolution CT.** *AJNR Am J Neuroradiol* 1994; 15:283–291
13. Thiers FA, Sukai O, Poe DS, Curtin HD. **Persistent stapedia artery: CT findings.** *AJNR Am J Neuroradiol* 2000;21:1551–1554
14. Moreano EH, Puparella MM, Zelterman D, Goycoolea MV. **Prevalence of facial canal dehiscence and of persistent stapedia artery in the human middle ear: a report of 1000 temporal bones.** *Laryngoscope* 1994;104:309–320
15. Guinto FC, Garrabrant EC, Radcliffe WB. **Radiology of the persistent stapedia artery.** *Radiology* 1972;105:365–369
16. Lasjaunias P, Moret J, Manelfe C, Théron J, Hasso T, Seeger J. **Arterial anomalies at the base of the skull.** *Neuroradiology* 1977; 13:267–272
17. Goldman NC, Singleton GT, Holly EH. **Aberrant internal carotid artery.** *Arch Otolaryngol* 1971;94:269–273
18. Saito H, Chikamory Y, Yanagihara N. **Aberrant carotid artery in the middle ear.** *Arch Oto Rhino Laryngol* 1975;209:83–87
19. Campbell G, Renner G, Estrem SA. **Bilateral aberrant internal carotid arteries.** *Otolaryngol Head Neck Surg* 1992;107:124–128
20. Glasscock ME, Seshul M, Seshul MB. **Bilateral aberrant internal carotid artery case presentation.** *Arch Otolaryngol Head Neck Surg* 1993;119:335–339
21. Ashikaga R, Araki Y, Ishida O. **Bilateral aberrant internal carotid arteries.** *Neuroradiology* 1995;37:655–657
22. Benton C, Bellet PS. **Imaging of congenital anomalies of the temporal bone.** *Neuroimaging Clin N Am* 2000;10:35–53
23. Marion M, Hinojosa R, Kahn AA. **Persistence of the stapedia artery: a histopathologic study.** *Otolaryngol Head Neck Surg* 1985; 93:298–312