# Are your MRI contrast agents cost-effective? Learn more about generic Gadolinium-Based Contrast Agents.





## Diffusion-Weighted MR Imaging of Subdural Empyemas in Children

Alex M. Wong, Robert A. Zimmerman, Erin M. Simon, Avrum N. Pollock and Larissa T. Bilaniuk

*AJNR Am J Neuroradiol* 2004, 25 (6) 1016-1021 http://www.ajnr.org/content/25/6/1016

This information is current as of April 19, 2024.

### Diffusion-Weighted MR Imaging of Subdural Empyemas in Children

Alex M. Wong, Robert A. Zimmerman, Erin M. Simon, Avrum N. Pollock, and Larissa T. Bilaniuk

BACKGROUND AND PURPOSE: Subdural empyema (SDE), an infection of the subdural space, occurs most often in pediatric patients as a complication of meningitis, sinusitis, or otitis media. Diffusion-weighted imaging (DWI) has been used in the past to investigate intracerebral infections. The purpose of this study was to determine the signal intensity characteristics of SDE on DWIs as well as the corresponding apparent diffusion coefficient (ADC) maps.

*METHODS:* MR studies of 10 patients with SDEs were retrospectively reviewed. Included were routine sequences and DWI, which consisted of an axial single-shot echo-planar spin-echo sequence (TR/TE, 4000/110) with b values of 0, 500, and  $1000 \text{ s/mm}^2$ . Signal-intensity characteristics on routine MR images and DWIs were evaluated. In seven patients, ADC values of the lesions were calculated by using two b values. Follow-up imaging study was performed in seven patients.

RESULTS: In nine patients, the empyema was hyperintense on DWIs. In the remaining patient, the empyema showed mixed hyperintensity and hypointensity. ADC values were lower than those of normal cortical gray matter and much lower than those of reactive subdural effusions. In all seven patients with persistent clinical signs of infection, the empyemas were hyperintense on follow-up DWIs.

CONCLUSION: SDE had high signal intensity on DWIs and low signal intensity on ADC maps, with an ADC value lower than that of the normal cortical gray matter. Diffusion MR imaging can be valuable in distinguishing SDE from effusion and in the follow-up of subdural collections.

Subdural empyema (SDE) is an infection of the potentially extensible subdural space (1). In infants, SDE is most commonly a complication of purulent meningitis, while in older children, the source of SDE is typically direct extension of sinusitis or otitis media into the extracranial spaces (2, 3). SDE, which is associated with venous sinus thrombosis and thrombophlebitis, may cause cerebral abscess or infarction (4, 5). Early and accurate diagnosis, timely surgical intervention, and appropriate antibiotic therapy are the keys to a more favorable clinical outcome.

CT and MR imaging have been the mainstays of the imaging diagnosis of SDE (2, 6). A fluid collection surrounded by a contrast-enhancing rim is characteristic of SDE. MR imaging is superior to CT in demonstrating extra-axial fluid and its rim enhancement (2). However, no MR imaging features definitely distinguish SDE

from reactive subdural effusion (RSE) (3, 7), which may also occur in the setting of meningitis or penetrating trauma or after cranial surgery.

The value of diffusion-weighted imaging (DWI) for

The value of diffusion-weighted imaging (DWI) for the diagnosis of various intracranial infectious processes has been described (8-12). DWI has proved to be more sensitive than conventional MR in detecting the intra-axial involvement (8, 11). Reduced water diffusion can be found in the center of a brain abscess and is shown as increased signal intensity on trace images and decreased signal intensity on corresponding apparent diffusion coefficient (ADC) maps. This characteristic feature has also been reported in other pyogenic infections such as ventriculitis (13). One case report described the DWI features of SDE (14). However, reports in a series of DWI of SDEs are lacking in the literature. The purpose of this study was to determine the DWI characteristics of SDE and the role of DWI in the diagnosis and follow-up of inflammatory subdural collections.

### Methods

We reviewed our imaging experience and found 10 patients with intra-axial SDE who had undergone conventional and diffusion MR studies between 1997 and 2003 (Table 1). They included seven male patients and three female patients aged 5 weeks to 17 years. The source of infection was meningitis in

Received June 20, 2003; accepted after revision December 22. From the Department of Radiology, the Children Hospital of Philadelphia, PA (A.M.W., R.A.Z., E.M.S., A.N.P., LT.B.), and the Department of Diagnostic Radiology, Chang Gung Memorial Hospital, Kwei Shan, Tao Yuan, Taiwan, ROC (A.M.W.).

Address reprint requests to Robert A. Zimmerman, MD, Department of Radiology, Children Hospital of Philadelphia, 34th Street and Civic Center Boulevard, Philadelphia, PA 19104-4399.

© American Society of Neuroradiology

TABLE 1: Clinical features of 10 patients with SDE

Patient (No)/ Sex/Age	Source of Infection	Clinical Findings at Admission*/Duration, d	WBC Count, $\times 10^3/dL$	Pathogen	Treatment
1/M/4 mo 1/M/14 y	Meningitis Sinusitis S, E, M	Fever; irritability; stiff neck/15 Fever; swollen, painful L eye/4	4.4	Escherichia coli (CSF) Moraxella species (sinus)	Antibiotics, burr hole drainage Antibiotics, FESS, orbital drainage
3/F/13 y	Sinusitis F, S, E, M	Fever; headache; slurred speech, R extremity weakness/14	17.4	Group A Streptococcus (subdural collection)	Antibiotics, Craniotomy
4/M/5  wk	Meningitis	Fever; vomiting/4	24.9	Pasteurella multocida (CSF)	Antibiotics
5/M/16 y	Sinusitis F, S, E, M	Fever; swollen, painful L eye, photophobia,	12.6	Streptococcus milleri species (subdural	Antibiotics, FESS, craniotomy,
		impaired gaze; seizure/4		collection)	preseptal drainage
6/M/13 y	Meningitis	Fever; hallucinations/4	30.6	Peptostreptococcus anaerobius, Prevotella melaninogenica (CSF)	Antibiotics, FESS
7/M/10 y	Right mastoiditis	Fever; headache; seizure/10	6.1	Streptococcus equiinus, Micrococcus species (subdural collection)	Antibiotics, Craniotomy
8/F/17 y	Sinusitis F	Fever; headache; L extremity weakness/3	13.4	S milleri species (subdural collection)	Antibiotics, FESS, craniotomy
9/F/8 y	Sinusitis S, E, M	Fever; seizure, R hemiparesis, R facial palsy/5	19.8	Streptococcus mitis (blood)	Antibiotics, FESS, craniotomy
10/M/13 y	Sinusitis F, S, E, M	Fever; headache; painful neck; photophobia/7	22.1	Veillonella species, Propionibacterium	Antibiotics, FESS, anticoagulants
				granulosum (sinus)	

Note.—Patient 6 died; all others recovered. E indicates ethmoid; F, frontal; FESS, functional endoscopic sinus surgery; M, maxillary; and S, sphenoid.

\* Systemic and neurologic signs.

TABLE 2: Initial and follow-up imaging findings in 10 patients with SDE

			/po												
Follow-up MR Study*	DWI		linear Hyper, hypo	Hyper	NA.	Hyper	NA A	NA			Hyper	Hyper	Hyper	1	Hyper
Follow-up	Enhanced <sup>†</sup>		Thick, linear	Thick, linear	NA	Thick, linear	NA	NA			Thick, linear	Thick, linear	Thin, linear		Thick, linear
Clinical Features at Follow-up MR Imaging			Fever	Fever	NA	Fever, seizure	NA	NA			Fever	Fever, chills	Fever, R hemiparesis	Afebrile, leukocytosis	(poold)
Duration between Initial and Follow-up MR Studies, d			21	16	NA	12	NA	NA			S	23	9		10
Associated Associated	Abnormalities	L RSE (thin,	linear)*	L orbital cellulites	NA	NA	L orbital cellulites		R RSE (thin,	linear) <sup>†</sup> infected	later	NA	NA	Cavernous sinus	infection
ADC, $\times 10^{-3}$ mm <sup>2</sup> /s			0.892	NA	NA	0.644	0.306	NA			0.642	0.698	0.438		0.608
	DWI		Hyper, hypo	Hyper	Hyper	Hyper	Hyper	Hyper			Hyper	Hyper	Hyper		Hyper
Initial MR Study*	Enhanced <sup>†</sup>		Thick, linear	Thick, linear	Thick, irregular	Thick, linear	Thick, linear	Thick, linear			Thick, linear	Thick, linear	Thin, linear		Thick, linear
	T2WI		Mild hyper	Hyper	Hyper	Mild hyper	Hyper	Hyper			Iso	Mild hyper	Mild hyper		Hyper
	T1WI		Hypo	Hypo	Iso	Iso	Iso	Hypo			Mild hypo	Iso	Iso		Hypo
Patient Location of (No.)			R FP	LF	L FP	B FPO	LF	Mid F base		R pF, R	PO, R T	BF, R pF	L FP, L pF		L CPA
Patient (No.)			1	2	ю	4	5	9			7	∞	6		10

Note.—B indicates bilateral; CPA, cerebellopontine angle; F, frontal; FP, frontoparietal; FPO, fronto-occipitoparietal; Hyper, hyperintense; hypo, hypointense; Iso, isointense; NA, not available or not applicable; pF, parafalcine; PO, parieto-occipital; T, temporal; T1WI, T1-weighted image; and T2WI, T2-weighted image.

<sup>\*</sup> Signal intensity relative to that of gray matter.

<sup>†</sup> Morphology of the enhancing membrane.

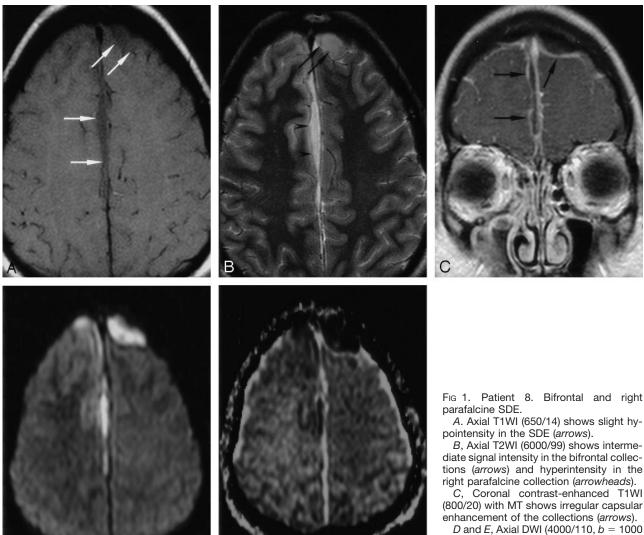

three patients, paranasal sinusitis in six, and mastoiditis in one. The diagnosis of SDE was made by means of craniotomy in five patients, burr-hole drainage in one, and clinical follow-up after antibiotic therapy in four. Follow-up MR studies were available in seven patients. Institutional review board approval for this study was obtained before the data were compiled.

All MR studies were performed on a 1.5-T system (Vision; Siemens, Erlangen, Germany). Conventional MR imaging sequences included: axial and sagittal spin-echo T1-weighted imaging (T1WI; TR/TE, 650/14), axial and coronal turbo spinecho T2-weighted imaging (T2WI; 6000/99), and axial and coronal fluid-attenuated inversion recovery imaging (TR/TE/ TI, 9000/119/2200). Postgadolinium images were obtained with axial, sagittal, and coronal spin-echo T1WI (800/20). A magnetization transfer (MT) pulse was applied after the administration of a gadolinium-based contrast agent. For all conventional MR images, the field of view was 20 cm, the matrix was  $256 \times 256$ , and the section thickness was 5 mm without an intersection gap.

Diffusion-weighted MR imaging was performed in all patients with an axial single-shot echo-planar spin-echo sequence (4000/110, 22-cm field of view,  $96 \times 200$  matrix,  $\hat{5}$ -mm section thickness). The images were acquired with bvalues of 0, 500, and 1000 s/mm<sup>2</sup>. Three images were generated for each nonzero b value to give diffusion weighting (800/20) with MT shows irregular capsular enhancement of the collections (arrows). D and E, Axial DWI (4000/110, b = 1000

s/mm<sup>2</sup>) and ADC map show reduced water diffusion in the SDE.

in three orthogonal directions corresponding to the x, y, and z directions of the magnet. Images in the z direction were selected for analysis of signal intensity. ADC maps were generated for all patients on a pixel-by-pixel basis, and ADC values were calculated in seven patients according to the following equation: ADC =  $-[1/(b_2 - b_1)]\ln(SI_2/SI_1)$ , where SI<sub>1</sub> and SI<sub>2</sub> are the signal intensity in the regions of interest (ROIs) obtained with two different gradient factors (seconds per millimeter squared) of  $b_1$  and  $b_2$ , respectively (15).

Images with diffusion gradient factors of b = 0 and 1000 in the z direction were used to calculate the ADC values. One radiologist (A.M.W.) performed the quantitative ADC measurements by manually placing circular ROIs over the SDE on DWIs. The mean area of the ROI was 0.477 cm<sup>2</sup>. In patients with multiple lesions, the largest lesion was measured. Lesions were measured three to five times to obtain a mean value. ADC values of normal cortical gray matter were also calculated in the same fashion.

A two-tailed independent Student t test was used to assess the difference of mean ADC values between the normal and the lesion groups (normal cortical gray matter vs SDE, normal cortical gray matter vs RSE). A P value less than .05 (twotailed) was considered to indicate a statistically significant difference.

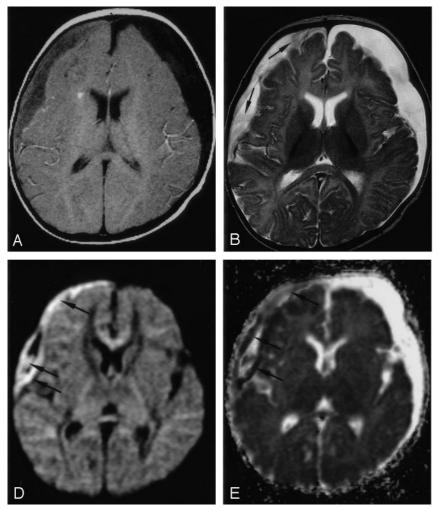

Fig 2. Patient 1. Right SDE and left RSE. A, Axial T1WI (650/14) shows intermediate signal intensity in the right SDE and hypointensity in the left RSE.

- B, Axial T2WI (6000/99) shows high signal intensity in both subdural collections. Strands of intermediate signal intensity (arrows) are noted in the right SDE.
- C, Axial contrast-enhanced T1WI (800/20) with MT shows peripheral enhancement of both subdural collections. The enhancement is thicker in the right SDE (arrows) than in the left RSE (arrowheads).
- D, Axial DWI (4000/110, b = 1000 s/mm<sup>2</sup>) shows mixed high (arrows) and low signal intensities in the right SDE.
- E, Corresponding ADC map shows mixed low (arrows) and high signal intensities in the right SDE, indicating heterogeneous water motion. Increased water motion is noted in the left RSE.

#### Results

All 10 patients had reduced water diffusion in their SDE (Table 2). On DWIs, SDE showed high signal intensity in nine patients (90%) (Fig 1) and mixed hyperintensity and hypointensity in one (Fig 2). The mean ADC value of the seven SDE was  $0.604 \pm 0.18$  $mm^2/s$  (mean  $\pm$  SD) and lower than that of normal cortical gray matter (1.029  $\pm$  0.175 mm<sup>2</sup>/s; P = .001). On T1WIs, the SDE were isointense in five patients (50%) (Fig 1), mildly hypointense in one (10%), and hypointense in four (40%) (Fig 2). On T2WIs, they were hyperintense in five patients (50%) (Fig 2), mildly hyperintense in four (40%), and isointense in one (10%) (Fig 1). Postcontrast T1WI showed smooth, linear, capsular enhancement in nine patients (90%) with SDEs (Fig 1) and irregular capsular enhancement in one (10%). The SDE showed mass effect on brain parenchyma in eight patients (80%).

RSE were also present in two patients (patients 1 and 7) and showed low signal intensity (Figs 2 and 3) on the DWIs and high signal intensity (Fig 2) on the corresponding ADC maps; this indicated increased water motion. The mean ADC value of the RSE measured  $3.332 \pm 0.237 \, \text{mm}^2/\text{s}$  and was significantly greater than that of normal cortical gray matter (P < .001). The RSE was hypointense on T1WIs and

hyperintense on T2WIs and showed no mass effect on brain parenchyma in these two patients.

In the seven patients with follow-up imaging studies, the SDE remained hyperintense on DWIs in all (Table 2). All had persistent clinical signs of infection at the time of the follow-up study. In addition, the right-sided RSE in patient 7 became hyperintense on the follow-up DWIs (Fig 3) and hypointense on the corresponding ADC maps, concerning for superimposed infection. However, postcontrast T1WI showed no change in the degree and extent of the contrast enhancement of this subdural collection (Fig 3).

#### **Discussion**

An SDE is composed of small abscesses in the subdural space (1). Microscopically, it has the same composition as an abscess, consisting of pus, inflammatory cells and granulation tissue. Previous reports have shown that abscesses generally have reduced ADC values due to reduced water diffusion (9–12). Furthermore, it has been suggested that the high viscosity of the pus within an abscess cavity is responsible. Therefore, we hypothesized that empyemas could have the same diffusion characteristics as abscesses.

Fig 3. Patient 7. Follow-up DWI show superimposed infection of a right RSE in this 10-year-old boy with right temporal and parafalcine SDEs.

- A, Coronal contrast-enhanced T1WI (800/20) with MT shows capsular enhancement (arrows) of the right parietal subdural collection and the anterior aspect of the right temporal base SDE.
- B, Axial DWI (4000/110, b = 1000 s/mm<sup>2</sup>) shows increased diffusion in the collections.
- C, Follow-up coronal contrast-enhanced T1WI (800/20) with MT shows no substantial change in the capsular contrast enhancement of the collection.
- D, Follow-up axial DWI (4000/110,  $b=1000 \text{ s/mm}^2$ ) shows increased signal intensity in the collection (arrows) and the interhemispheric fissure, suggesting superimposed infection.

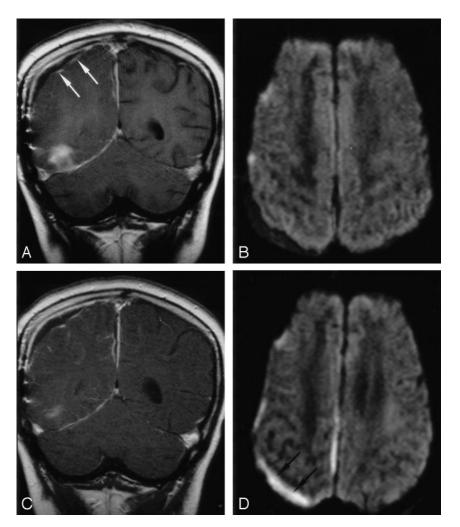

One patient in our series had SDEs of heterogeneous DWI signal intensity. We speculate that this signal-intensity heterogeneity may have been related to three unusual clinical features in this patient. First, he had an unusually low white blood cell count. Second, the responsible pathogen was *Escherichia coli*, which can produce mixed acids and gas through anaerobic fermentation. Third, he had the longest disease course among the patients; this may have allowed for the coexistence of newly and chronically infected materials.

DWI may be helpful in the imaging follow-up of subdural collections and appears to provide definite and specific information about the nature of the collection. In cases with clinical progression of the infection, as in patient 7, DWI tended to show changes of the lesions earlier than did contrast-enhanced T1WI on follow-up imaging (Fig 3). Pathologically, the enhancing capsule represents an inflammatory membrane of granulation tissue (6, 16). This forms in the late stages of the infection (1), and therefore, capsular enhancement is unusual when imaged early (3). The time needed for the granulation tissue to resolve may also explain the persistent enhancement of the subdural collection, even if the infection appeared to be resolving.

RSE is a frequent complication of meningitis, especially in infants. It is due to tears in the arachnoid membrane leading to CSF leakage in the subdural space (1). In patients with meningitis, differentiating between SDE and RSE is critical, as RSE tends to spontaneously regress (3), whereas SDE generally requires aggressive intervention. This differentiation can occasionally be difficult based on conventional imaging characteristics alone. At MR imaging, both may be hyperintense on T2WI, and both may show enhancement on postcontrast T1WIs along the cerebral surface of the lesion (3, 16, 17). In patient 1, both subdural collections had capsular contrast enhancement, though the enhancing rim of the right SDE was thicker than that of the left RSE (Fig 2). DWI may aid in distinguishing these two processes. Moreover, DWI may be useful in the follow-up of RSE, particularly if secondary infection is a clinical concern.

Because of its high sensitivity to off-resonance effects and inhomogeneities in magnetic field, echoplanar diffusion imaging is particularly susceptible to artifacts from paramagnetic objects (18). These susceptibility artifacts can be most commonly observed at the brain surface near the skull base, the frontal sinuses, or other areas with an air-brain interface. Therefore, it could be difficult to differentiate SDE

from artifact solely on the basis of DWI findings. In all MR applications, distinguishing true findings from artifact requires careful interpretation of conventional MR images, DWIs/ADC maps, in their proper clinical context.

Limitations in our study include the small number of patients and the lack of microbiological confirmation of the SDE in some patients.

In conclusion, we have shown that SDEs have reduced diffusion with an ADC lower than that of normal cortical gray matter. We speculate that this finding may be due to the viscosity of the empyema. We recommend the use of DWI to aid in the diagnosis and follow-up of inflammatory subdural collections.

#### Acknowledgment

We thank Morris M. F. Wu for his invaluable help in the statistical evaluation.

#### References

- Reid H, Fallon RJ. Bacterial infections. In: Adams JH, Duchen LW, eds. *Greenfield's neuropathology*. 6th ed. New York: Oxford university press, 1992;302–334
- Rich PM, Deasy NP, Jarosz JM. Intracranial dural empyema. Br J Radiol 2000;73:1329–1336
- Barkovich AJ. Pediatric neuroimaging. 3rd ed. Philadelphia: Lippincott Williams & Wilkins, 2000;715–770
- Helfgott DC, Weingarten K, Hartman BJ. Subdural empyema. In: Scheld WM, Whitley RJ, Durack DT, eds. *Infections of the Central Nervous System* 2nd ed. Philadelphia: Lippincott-Raven, 1997;495–505

- Kanamalla US, Ibarra RA, Jinkins JR. Imaging of cranial meningitis and ventriculitis. Neuroimaging Clin North Am 2000;10:309–331
- Weingarten K, Zimmerman RD, Becker RD, Heier LA, Haimes AB, Deck MDF. Subdural and epidural empyemas: MR imaging. AJNR Am J Neuroradiol 1989;10:81–87
- Chen CY, Huang CC, Chang YC, Chow NH, Chio CC, Zimmerman RA. Subdural empyemas in 10 infants: US characteristics and clinical correlates. *Radiology* 1998;207:609–617
- Teixeira J, Zimmerman RA, Haselgrove JC, Bilaniuk LT, Hunter JV. Diffusion imaging in pediatric central nervous system infections. Neuroradiology 2001;43:1031–1039
- Desprechins B, Stadnik T, Koerts G, Shabana W, Breucq C, Osteaux M. Use of diffusion-weighted MR imaging in differential diagnosis between intracerebral necrotic tumors and cerebral abscesses. AJNR Am J Neuroradiol 1999:20:1252–1257
- Noguchi K, Watanabe N, Nagayoshi T, et al. Role of diffusionweighted echo-planar MRI in distinguishing between brain abscess and tumour: a preliminary report. Neuroradiology 1999;41:171–174
- Chang SC, Lai PH, Chen WL, et al. Diffusion-weighted MRI features of brain abscess and cystic or necrotic brain tumors: comparison with conventional MRI. Clin Imaging 2002;26:227–236
- Guo AC, Provenzale JM, Cru Jr LCH, Petrella JR. Cerebral abscesses: investigation using apparent diffusion coefficient maps. Neuroradiology 2001;43:370-374
- Pezzullo JA, Tung GA, Mudigonda S, Rogg JM. Diffusionweighted MR imaging of pyogenic ventriculitis. AJR Am J Roentgenol 2003;180:71–75
- Ramsay DW, Aslam M, Cherryman GR. Diffusion-weighted imaging of cerebral abscess and subdural empyema. AJNR Am J Neuroradiol 2000;21:1171
- Burdette JH, Elster AD, Ricci PE. Calculation of apparent diffusion coefficients (ADCs) in brain using two-point and six-point methods. J Comput Assist Tomogr 1998;22:792–794
- Zimmerman RD, Leeds NE, Danziger A. Subdural empyema: CT findings. Radiology 1984;150:417–422
- Castillo M. Neuroradiology. Philadelphia: Lippincott Williams & Wilkins, 2002;273–300
- Forbes KP, Pipe JG, Karis JP, Heiserman JE. Improved image quality and detection of acute cerebral infarction with PROPEL-LER diffusion-weighted MR imaging. Radiology 2002;225:551–555