

# Foramen Tympanicum, or Foramen of Huschke: Pathologic Cases and Anatomic CT Study

Alexis Lacout, Kathlyn Marsot-Dupuch, Wendy R. K. Smoker, and Pierre Lasjaunias

**BACKGROUND AND PURPOSE:** A persistent foramen tympanicum, or foramen of Huschke, is an anatomic variation of the tympanic portion of the temporal bone due to a defect in normal ossification in the first 5 years of life. The foramen is located at the anteroinferior aspect of the external auditory canal (EAC), posteromedial to the temporomandibular joint (TMJ). We sought to define its prevalence, location, and size on high-resolution spiral CT (HRCT).

**METHODS:** We prospectively examined 102 consecutive HRCT studies of the temporal bone (204 ears). HRCT was performed by using 120 kV, 400 mAs, an ultra-high-resolution filter, 0.6-mm section thickness, 0.3-mm section increment, 728 × 728 matrix, and 160-mm field of view. We noted the size and location of the foramen tympanicum relative to the tympanic membrane and calculated its prevalence. Patients with focally decreased tympanic bone thickness of <1 mm at the anteroinferior EAC (between the 3- and 6-o'clock positions) were considered separately.

**RESULTS:** We found a foramen tympanicum was found in six (4.6%) of 130 ears. Mean axial diameter was 4.2 mm, and mean sagittal diameter was 3.6 mm. Focally reduced bone thickness in the same location was found in 45 (35%) ears, with a female preponderance ( $P = .003$ ).

**CONCLUSION:** HRCT is sensitive for detection of the foramen tympanicum because of its thin sections, high spatial resolution, and multiplanar capabilities. Awareness of this anatomic entity may be useful in evaluating patients with transient otorrhea in whom no otologic cause (e.g., ear infection, TMJ disease) is identified.

The foramen tympanicum, also known as the foramen of Huschke, is an anatomic variation in the tympanic portion of the temporal (tympanic) bone. When present, it is located at the anteroinferior aspect of the external auditory canal (EAC), posteromedial to the temporomandibular joint (TMJ) (1, 2) (Fig 1). Focal reduction of tympanic bone thickness may also be observed in the same location (3) (Fig 2).

A foramen tympanicum may predispose individuals to TMJ pathology (4), or it may be associated with salivary discharge into the EAC during mastication (5, 6). During TMJ arthroscopy, inadvertent passage of the arthroscope into the EAC and resultant otologic complications has also been reported (7, 8). Persistence of the foramen tympanicum may also pre-

dispose the person to the spread of infection or tumor from the EAC to the infratemporal fossa, and vice versa (1, 6, 9). The purpose of this study is to define the prevalence, precise location, and size of the foramen tympanicum by using high-resolution spiral CT (HRCT).

## Methods

We prospectively evaluated 102 consecutive HRCT studies of the temporal bone (204 ears). Each study (MX 8000 quad; Philips Medical Systems, Eindhoven, the Netherlands) was performed by using the following parameters: 120 kV, 400 mAs, ultra-high-resolution filter, 0.6-mm section thickness, 0.3-mm section increment, 728 × 728 matrix, and 160-mm field of view. Therefore, the in-plane resolution was equivalent to 0.21 mm. We considered the bony foramen was present when its dimension was greater than twice the pixel size (0.42 mm). Axial and multiplanar reformatted images in sagittal and coronal planes were studied. Axial images were acquired in the orbitomeatal plane.

Patients with a history of ear surgery or temporal bone trauma or fracture and those younger than 5 years were excluded. We also excluded technically suboptimal HRCT scans. A senior neuroradiologist (K.M.-D.) and one in training radiologist (A.L.) independently analyzed the HRCT studies. We considered only anteroinferior bony dehiscences because they corresponded to the anatomic site of the foramen tympanicum where the developmental ossification prominences fuse (e.g., between the 3- and 6-o'clock posi-

Received May 25, 2004; accepted after revision December 11.

From the Department of Neuroradiology, Bicêtre Hospital, Paris XI University, France (A.L., K.M.-D., P.L.), and the Department of Radiology, University of Iowa Hospitals and Clinics, Iowa City (W.R.K.S.).

Presented at the 42nd Annual Meeting of the American Society of Neuroradiology, Seattle, WA, June 5–11, 2004.

Address correspondence to Kathlyn Marsot-Dupuch, Department of Neuroradiology, Bicêtre Hospital, Paris XI University, 78 rue du Général Leclerc, 94270 Le Kremlin Bicêtre, France.

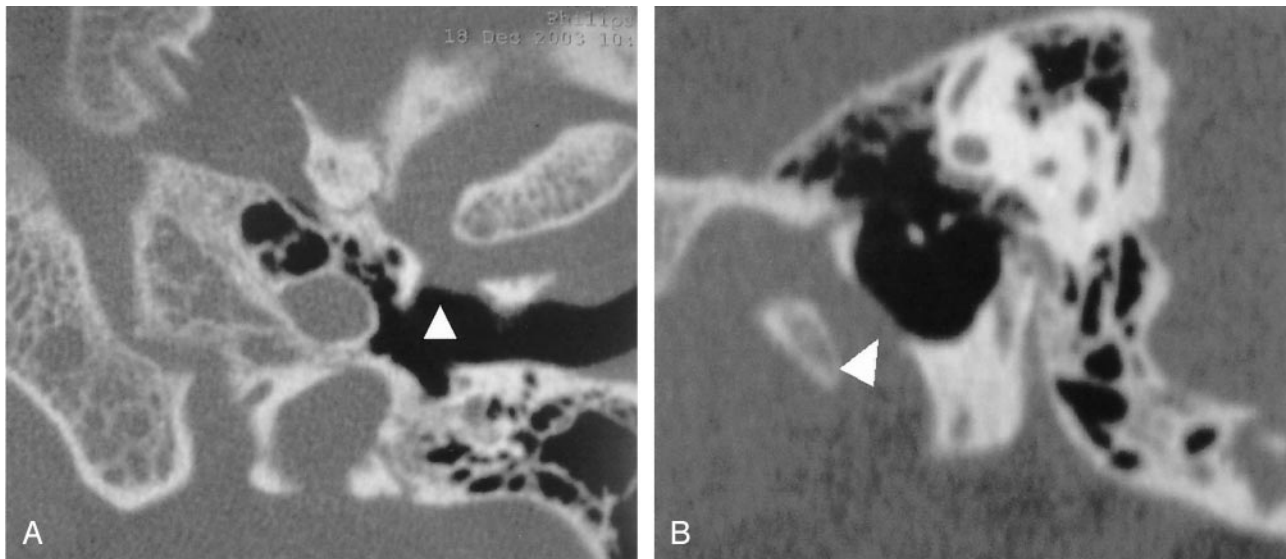

FIG 1. HRCT sections of the temporal bone through the inferior portion of the EAC. Images show the anteroinferior location of the foramen tympanicum, posterior to the TMJ (*arrowhead*).

A, Axial.  
B, Sagittal.

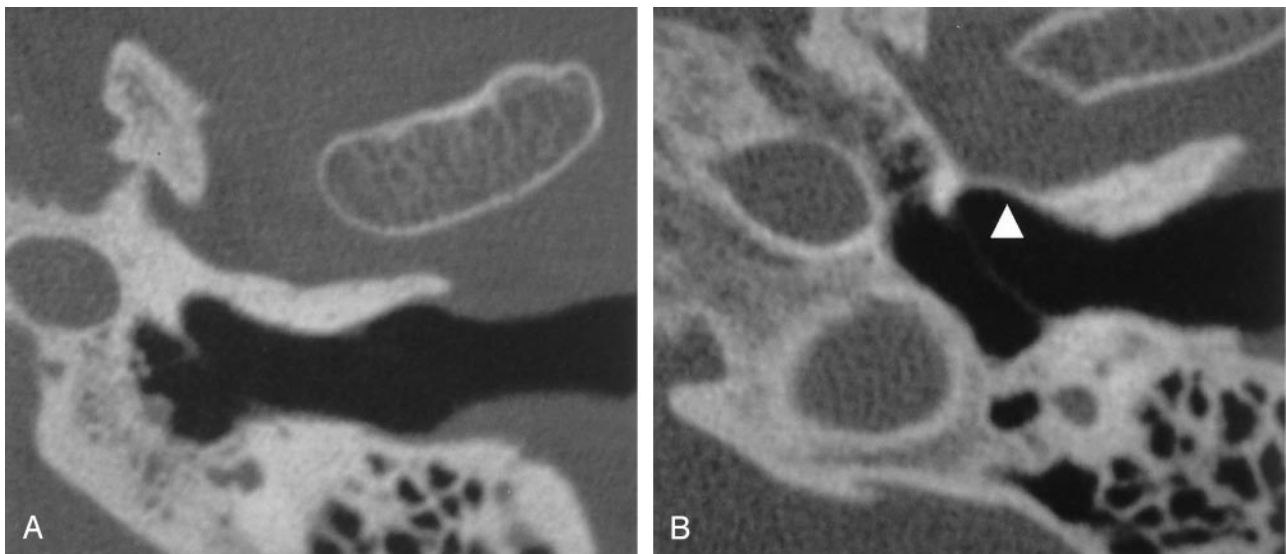

FIG 2. Axial HRCT sections of the temporal bone in two patients through the same level at the inferior portion of the EAC.

A, Normal tympanic bone.  
B, Focal anteroinferior reduction in tympanic bone thickness 2 mm lateral to the tympanic membrane (*arrowhead*).

tions). We identified the foramina on axial images and confirmed their existence on coronal and sagittal reformat images. For every patient, we noted the presence of a foramen, its size, and its location in relation to the tympanic membrane. We measured the size of the foramen in the axial plane, as well as on the reconstructed coronal and sagittal planes. We measured its distance to the anterior insertion of the tympanic membrane to determine its precise location.

We calculated the prevalence of the persistent foramen tympanicum. Patients in whom the tympanic bone was less than 1 mm thick were considered separately. An additional open-mouth HRCT of the temporal bone was performed in one patient in whom a foramen tympanicum was detected. This was done to demonstrate dynamic soft-tissue herniation through the foramen that might explain the patient's TMJ pain. We informed the patient of the clinical relevance and prospective nature of our study.

## Results

Thirty-seven of the 102 HRCT studies were excluded from further evaluation: 31 because of previous temporal bone surgery, five because of previous temporal-bone trauma, and one because the scans were technically suboptimal. Studies in the remaining 65 patients (130 temporal bones) formed the basis of our investigation. The patients included were 32 male patients (mean age, 42 years; range, 11–73) and 33 female patients (mean 49 years; range, 7–92 years) with an overall mean age of 45 years (range, 7–92 years). Indications for HRCT were hearing loss (36 patients), chronic otitis (17 patients), infections (four patients), tumors (five patients), and miscellaneous (three patients).

We identified six (4.6%) of 130 ears with a persistent foramen tympanicum. This was found in four (6%; three female, one male) of 65 patients (1 mol/L) and was unilateral in two patients (two female; 0 mol/L) and bilateral in two (one female, one male; 1 mol/L). The shape of the foramina was considered oval because their dimensions in two planes were slightly different. Their mean size was 4.2 mm in the axial plane (range, 2.8–4.8 mm) and 3.6 mm in the sagittal plane (range, 2.2–5.3 mm). The tympanic membrane was always identified on these images, near the persistent tympanic foramen with a mean distance of 1.0 mm (range, 0–2.2 mm). One tympanic foramen was continuous with the tympanic sulcus.

HRCT scans in the one patient with a persistent foramen tympanicum who underwent the additional study showed was no herniation of soft tissue through the foramen.

Forty-five (35%) of 130 tympanic bones had decreased thickness (<1.0 mm) at the anteroinferior portion. The 45 affected tympanic bones were found in 27 (42%) of our 65 patients. Eighteen patients (28%; 12 female, six male) of the 65 had bilateral involvement (6 mol/L), whereas nine (14%; four female, five male) had unilateral involvement (5 mol/L).

### Discussion

We previously observed two patients with pathologies related to a persistent foramen tympanicum who provided the impetus for our present investigation. The first was a 52-year-old woman who complained of clear discharge from her left EAC. Symptoms occurred only when she was eating; this suggested a salivary fistula. She had no history of trauma or tympanic bone surgery. High-resolution CT sialography of the left parotid gland was performed after catheterization of Stenson duct and the injection of 2 mL of iodinated contrast agent. HRCT scans of the temporal bone were obtained and reviewed in both bone and soft tissue windows. Submucosal and nodular enhancement in a large osseous defect of the tympanic bone was observed, suggesting ectopic salivary gland tissue (Fig 3). However, we detected no extravasation of contrast agent into the EAC during HRCT sialography. An open-mouth HRCT scan showed no change in the soft tissue swelling. The patient underwent successful surgical closure of the fistula.

The second patient was a 90-year-old woman who presented with right external otitis. She complained of a long history of chronic TMJ pain. Clinical examination revealed dome-shaped swelling on the right anteroinferior EAC wall. HRCT of the temporal bone demonstrated an anterior bony dehiscence of the right EAC, a soft-tissue mass extending from the TMJ into the EAC, and air pockets in the TMJ region (Fig 4A). Open-mouth HRCT showed anterior retraction of the mass into the TMJ region (Fig 4B). T1-weighted MR images (TE/TR, 500/15) obtained with and without gadolinium enhancement showed an

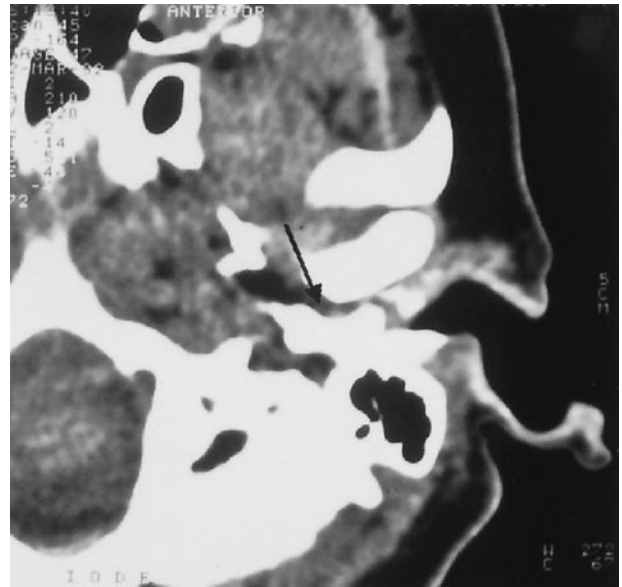

FIG 3. Axial HRCT sialograms (soft tissue window) of the left parotid gland through the inferior portion of the EAC show (arrow) submucosal nodular enhancement in the foramen tympanicum, suggesting ectopic salivary-gland tissue.

enhancing, periarticular soft-tissue mass herniating through a foramen tympanicum into the EAC (Fig 4C). No treatment was performed because of the patient's age.

The tympanic bone, which contributes to formation of the EAC and tympanic cavity, develops from a membranous ossification process (10, 11). Development of the tympanic bone explains the difference in orientation between infants and adults. The tympanic membrane is formed in utero by the connection of the first entoblastic and epiblastic pouches. At 9 weeks' gestational age, four ossification centers develop around the tympanic membrane, fusing to form a U-shaped bone (7). This bone fuses with the squamous portion of the temporal bone during the 35th week of gestational age. Therefore, at birth, the entire tympanic bone is incompletely developed and forms a U shape. Two prominences, one anterior and one posterior to the U-shaped bone, arise and grow toward each other. These two points of ossification fuse at the age of 1 year, the first step of EAC development. The foramen tympanicum persists medial to the point of fusion. In most children, the foramen tympanicum gradually becomes smaller and completely closes before the age of 5 years, but it occasionally persists (1, 10) (Fig 5). Therefore, tympanic bone dehiscence present at the precise point of fusion of the two prominences should be considered an anatomic variant only after the age of 5 years (12).

Many factors influence the ossification process of the tympanic bone after birth. Mechanical environment of the mandible against the tympanic bone is one factor to consider. The maxillofacial and tympanic bones grow after birth, primarily in response to pressure created by the actions of mastication, deglutition, and respiration (12, 13). Therefore, we can



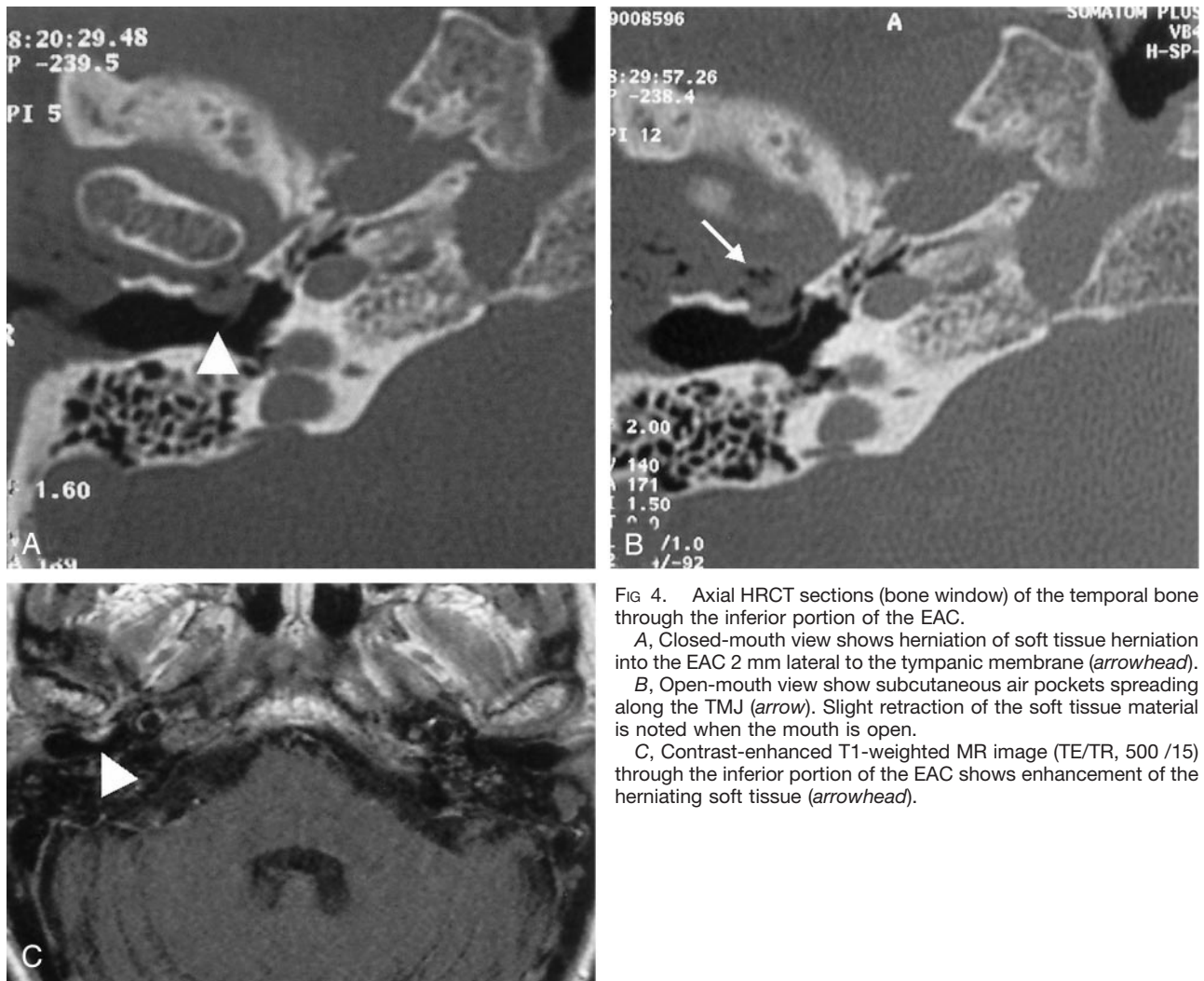

FIG 4. Axial HRCT sections (bone window) of the temporal bone through the inferior portion of the EAC.  
 A, Closed-mouth view shows herniation of soft tissue into the EAC 2 mm lateral to the tympanic membrane (arrowhead).  
 B, Open-mouth view show subcutaneous air pockets spreading along the TMJ (arrow). Slight retraction of the soft tissue material is noted when the mouth is open.  
 C, Contrast-enhanced T1-weighted MR image (TE/TR, 500 /15) through the inferior portion of the EAC shows enhancement of the herniating soft tissue (arrowhead).

FIG 5. Schema illustrates normal post-natal development of the tympanic bone (used with permission from Anson BJ, Donaldson JA. *Surgical Anatomy of the Temporal Bone*. 3rd ed. Philadelphia: W. B. Saunders; 1981:122).



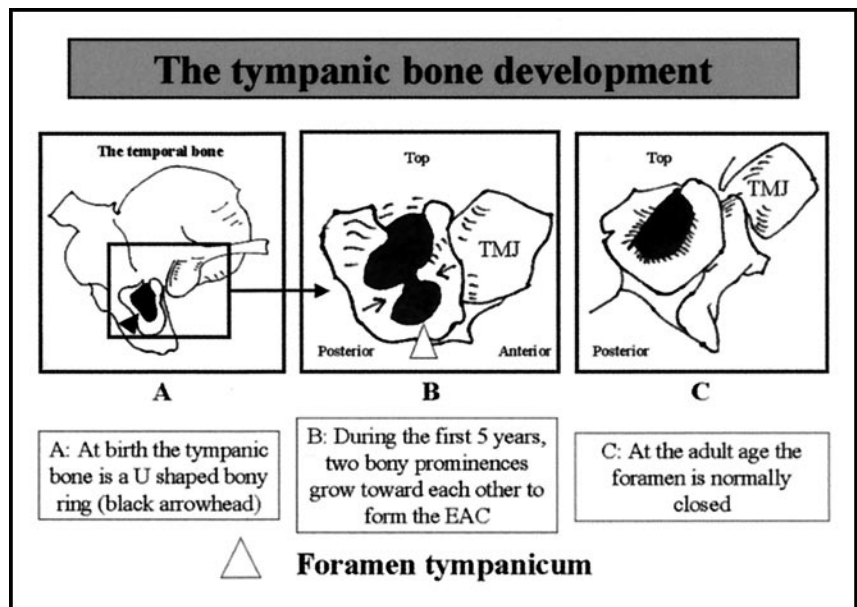

hypothesize that the tympanic foramen is an osseous developmental defect. The influence of the pressures

sustained by the tympanic bone on the development of the TMJ is probably great. We also hypothesized

## Foramen tympanicum reported in the literature

Patient Age (y)/Sex	Side and History	Physical Finding	Imaging Finding	Diagnosis
Heffez et al, 1989 <sup>3</sup>				
67/F	R, pain	Swelling/OMR	CT: bony defect, MRI: herniation	TMJ herniation
53/F	R, pain	Swelling/OMR	Polystomograms: tympanic plate defect	TMJ herniation
Weissman et al, 1991 <sup>4</sup>				
15/F	L	Swelling/OMR	NA	TMJ herniation
Sharma et al, 1984 <sup>5</sup>				
58/F	R, otorrhea	Anterior punctum, flow while sucking on a sweet	NA	Salivary fistula
Chilla, 2002 <sup>6</sup>				
62/F	L, otorrhea	Anterior polyp	NA	Salivary fistula
Dingle, 1992 <sup>7</sup>				
75/M	R, pain	Swelling/OMR	NA	EAC fistula
Tahir and Rubinstein 2000 <sup>17</sup>				
64/M	R, HL	Clear fluid on anterior wall	CT: bony defect	Arthritis
Hawke et al, 1987 <sup>18</sup>				
68/F	R/L, HL	Swelling/OMR	CT: anterior bony defect, soft tissue herniation/OM anterior retraction	Meniscus herniation
Cecire and Austin, 1991 <sup>19</sup>				
60/M	L, otorrhea	Polyp	CT: anterior defect, soft tissue herniation	Polyp
Hawke et al, 1988 <sup>20</sup>				
58/F	R, otorrhea	Swelling/OMR	CT: R/L dehiscence of anterior wall	EAC fistula
Our study				
52/F	L, otorrhea	Normal	Sialo-CT: subcutaneous nodular enhancement	Salivary fistula
90/F	R, pain	Swelling	CT: soft tissue herniation	TMJ herniation
Our series				
58/F	L	NA	CT: foramen tympanicum	NA
38/F	R/L	NA	CT: foramen tympanicum	NA
92/F	R	NA	CT: foramen tympanicum	NA
39/M	R/L	NA	CT: foramen tympanicum	NA

Note.—NA = not applicable, OMR = retraction upon opening of mouth, HL = hearing loss.

that dehiscence of the tympanic bone is linked to abnormal development of the first branchial arch. However, anomalies of the first branchial arch end at the inferior part of the EAC at a different place of a persistent foramen tympanicum (14). Furthermore, the tympanic ring could have a role in ossification of the tympanic bone, as congenital cholesteatoma has been linked to abnormal development of the tympanic ring, which cannot stop the migration of the EAC ectodermal tissue into the middle ear (15). Therefore, an anomaly of the tympanic ring during embryogenesis could lead to an abnormal ossification of the tympanic bone and to a persistent foramen tympanicum. We also suggest that persistence of the foramen tympanicum may be linked to genetic factors promoting a focal anomaly of ossification (13).

The foramen tympanicum is a variant of ossification that transmits no neural or vascular structures. It is an osseous defect closed by a membranous structure. The term *foramen* is defined by a structure traversing it (16). Therefore, the *foramen tympanicum* is not a true foramen; it may be more appropriately termed a *bony or osseous defect* or *dehiscence*.

Wang et al (1) found a rate of persistent foramen tympanicum of 7.2% in an osteologic study (377 skulls), with some differences between the popula-

tions studied: rates were 6.7% in the skulls from China and 9.1% in skulls from Toronto (1). However, this study may have had a high rate of false-positives because of the manipulation of fragile bones. The investigators found that the foramen is very near the tympanic membrane, in agreement with our findings, and they also reported the same mean dimension of 3 mm (range, 1–6 mm).

To our knowledge, the sex distribution of the foramen tympanicum has not been studied. Among our four patients with a foramen tympanicum, three were female, but this sample was not large enough for us to suggest a female preponderance for the foramen tympanicum. However, most patients with foramen tympanicum reported in the literature were female (Table). We also observed a female preponderance among our patients with focal reduction of tympanic-bone thickness ( $P = .003$ ). Therefore, the female distribution of abnormal ossification might have been due to differences in growth and development of the mandible between male and female individuals.

Pathology associated with a foramen tympanicum is occasionally reported (Table). A foramen tympanicum may permit spontaneous herniation of soft tissue from the TMJ into the EAC, which can cause TMJ pain and dysfunction (2, 3, 17–19). These herniations

are characteristic and fairly easy to identify because they usually retract out of the EAC with anterior translation of the TMJ that occurs during opening of the mouth (3, 4, 17–19). Therefore, soft-tissue protrusion into the EAC is usually visible only when the patient's mouth is closed, and it may completely disappear when the mouth is opened. The origin of this herniation is unclear (3, 4, 19), but it has been reported as a complication of external otitis (9) and TMJ arthritis (17). Herniation of the posterior and deep insertions of the TMJ meniscus through the foramen tympanicum into the EAC has also been reported (18).

A foramen tympanicum may also facilitate ear injury during TMJ arthroscopy performed with an endoscope of less than 3 mm in diameter, which may penetrate into the EAC by traversing the persistent foramen (7, 8). Reported otologic complications are tympanic membrane rupture, dislocation of the incus, injury to the tympanic segment of the facial nerve, labyrinthine disruption, and ear infection (7). Other associated pathologies are related to otorrhea without any evident otologic causes. Both salivary-gland fistulas (4, 17) and synovial TMJ fistulas are reported (20). However, biochemical analysis of EAC discharges is often difficult because of small samples. Otorrhea usually begins with TMJ movement during mastication and is not specific to either salivary or TMJ fistulas, as mastication causes salivary gland secretions and TMJ movements facilitate synovial discharge into the EAC. The parotid gland can extend to the glenoid fossa behind the TMJ and lie near the osseous portion of the EAC (5). CT sialography of the parotid gland can lend credence to the hypothesis of a salivary fistula by demonstrating submucosal nodular enhancement in the foramen tympanicum, which may correspond to salivary gland tissue. However, extravasation of contrast agent into the EAC has not been observed during parotid CT sialography (20). The reported fistula connecting the EAC and the TMJ was not histologically confirmed (20). Similarly, infectious complications of the TMJ associated with synovial fistulas have not been reported. Last, the foramen tympanicum is a zone of reduced mechanical resistance that may predispose the person to infectious or tumoral spread from the EAC into the infratemporal fossa, and vice versa (1, 6, 9).

Focal reduction of tympanic bone thickness at the same location as a foramen tympanicum may weaken the tympanic bone, and patients may present with some of the same complications as those associated with a foramen tympanicum (7). In addition, persistence of the foramen tympanicum creates an anatomic communication between the EAC and the infratemporal fossa, similar to other known anatomic communications (17). Post-traumatic or postsurgical defects are usually not located in the same location. The anterior cartilaginous wall of the EAC contains small defects filled with connective tissue called Santorini fissures (17). The EAC nerve, a branch of the auriculotemporal nerve, may also create a communication between

the EAC and the infratemporal fossa via a small millimetric canal located at the anteroinferior part of the tympanic bone.

## Conclusion

The foramen tympanicum is well-demonstrated on HRCT and not uncommon, occurring in 4.5% of the ears in our cohort. This osseous defect may be due to abnormal mechanical forces during postnatal facial development and/or ossification abnormalities due to genetic factors. Variations in the tympanic bone may be associated with certain pathologic conditions and should be systematically excluded on all HRCT examinations regardless of the patients' clinical symptoms. Because no neurovascular structures traverse the foramen tympanicum, it is not a true foramen, but rather, a defect of tympanic bone ossification. Therefore, according to modern concepts of anatomy, the foramen tympanicum, or the foramen of Huschke, seems to be a misnomer and should be called *tympanic bone dehiscence*.

## Acknowledgments

We thank Thor Bessier, Stanford University, and Dupuch Sonia, Philips, San Jose, CA, for their help and suggestions on this article. We also thank the Dr Chng Soke Miang for her help.

## References

1. Wang RG, Bingham B, Hawke M, Kwok P, Li JR. **Persistence of the foramen of Huschke in the adult: an osteological study.** *J Otolaryngol* 1991;20:251–254
2. Anson BJ, Donaldson JA. *Surgical Anatomy of the Temporal Bone.* 3rd ed. Philadelphia: W. B. Saunders; 1981:122–123
3. Heffez L, Anderson D, Mafee M. **Developmental defects of the tympanic plate: case reports and review of the literature.** *J Oral Maxillofac Surg* 1989;47:1336–1340
4. Weissman JL, Hirsh BE, Chan K, Tabor EK, Curtin HD. **Dehiscent temporomandibular joint.** *Radiology* 1991;180:211–213
5. Sharma PD, Dawkins RS. **Patent foramen of Huschke and spontaneous salivary fistula.** *J Laryngol Otol* 1984;98:83–85
6. Chilla R. **Otosialorrhoea: a rare case of a spontaneous salivary fistula of the external auditory canal.** *HNO* 2002;50:943–945
7. Applebaum EL, Berg LF, Kumar A. **Otologic complications following temporomandibular joint arthroscopy.** *Ann Otol Rhinol Laryngol* 1988;97:675–679
8. Herzog S, Fiese R. **Persistent foramen of Huschke: possible risk factor for otologic complications after arthroscopy of the temporomandibular joint.** *Oral Surg Oral Med Oral Pathol* 1989;68:267–270
9. Dingle A. **Fistula between the external auditory canal and the temporomandibular joint: a rare complication of otitis externa.** *J Laryngol Otol* 1992;994–995
10. Ars B. **Le foramen de Huschke.** *Acta Otorhinolaryngol Belg* 1988;42:654–658
11. *Stedman's Medical Dictionary.* 26th ed. Baltimore: Lippincott Williams & Wilkins; 1995:674
12. Sperber GH. **The temporomandibular joint.** In: Derrich DD, ed. *Craniofacial Embryology.* 2nd ed. Chicago: John Wright & Sons; 1975:121–149
13. Mao JJ, Nah HD. **Growth and development: hereditary and mechanical modulations.** *Am J Dentofacial Orthop* 2004;125:676–689
14. Work WP, Arbor A. **Newer concepts of first branchial cleft defects.** *Laryngoscope* 1972;82:1581–1593
15. Kenji A. **Role of the tympanic ring in the pathogenesis of congenital cholesteatoma.** *Laryngoscope* 1983;93:1140–1146
16. Lasjaunias P. *Principles of craniofacial and upper cervical arteries: functional, clinical and angiographic aspects.* Baltimore: Lippincott William & Wilkins; 1981:9

17. Tahir S, Rubinstein JT. **Rheumatoid arthritis of the temporomandibular joint with herniation into the external auditory canal.** *Ann Otol Rhinol Laryngol* 2000;109:177-179
18. Hawke M, Kwok P, Mehta M, Wang RG. **Bilateral spontaneous temporomandibular joint herniation into the external auditory canal.** *J Otolaryngol* 1987;16:387-389
19. Cecire AA, Austin BW. **Polyp of the external ear canal arising from the temporomandibular joint: a case report.** *J Otolaryngol* 1991;20:168-170
20. Hawke M, Kwok P, Shankar L, Wang RG. **Spontaneous temporomandibular joint fistula into the external auditory canal.** *J Otolaryngol* 1988;17:29-31