

Are your MRI contrast agents cost-effective?
Learn more about generic Gadolinium-Based Contrast Agents.



AJNR

This information is current as
of April 23, 2024.

Sensorimotor, Visual, and Auditory Cortical Atrophy in Unverricht-Lundborg Disease Mapped with Cortical Thickness Analysis

P. Koskenkorva, E. Niskanen, J. Hyppönen, M. Könönen, E. Mervaala, H. Soininen, R. Kälviäinen and R. Vanninen

AJNR Am J Neuroradiol 2012; 33 (5) 878-883

doi: <https://doi.org/10.3174/ajnr.A2882>

<http://www.ajnr.org/content/33/5/878>

**ORIGINAL
RESEARCH**

P. Koskenkorva
E. Niskanen
J. Hyppönen
M. Könönen
E. Mervaala
H. Soininen
R. Kälviäinen
R. Vanninen



Sensorimotor, Visual, and Auditory Cortical Atrophy in Unverricht-Lundborg Disease Mapped with Cortical Thickness Analysis

BACKGROUND AND PURPOSE: EPM1, caused by mutations in the *CSTB* gene, is the most common form of PME. The most incapacitating symptom of EPM1 is action-activated and stimulus-sensitive myoclonus. The clinical severity of the disease varies considerably among patients, but so far, no correlations have been observed between quantitative structural changes in the brain and clinical parameters such as duration of the disease, age at onset, or myoclonus severity. The aim of this study was to evaluate possible changes in CTH of patients with EPM1 compared with healthy controls and to correlate those changes with clinical parameters.

MATERIALS AND METHODS: Fifty-three genetically verified patients with EPM1 and 70 healthy volunteers matched for age and sex underwent 1.5T MR imaging. T1-weighted 3D images were analyzed with CTH analysis to detect alterations. The patients were clinically evaluated for myoclonus severity by using the UMRS. Higher UMRS scores indicate more severe myoclonus.

RESULTS: CTH analysis revealed significant thinning of the sensorimotor and visual and auditory cortices of patients with EPM1 compared with healthy controls. CTH was reduced with increasing age in both groups, but in patients, the changes were confined specifically to the aforementioned areas, while in controls, the changes were more diffuse. Duration of the disease and the severity of myoclonus correlated negatively with CTH.

CONCLUSIONS: Cortical thinning in the sensorimotor areas in EPM1 correlated significantly with the degree of the severity of the myoclonus and is most likely related to the widespread stimulus sensitivity in EPM1.

ABBREVIATIONS: *CSTB* = cystatin B gene; CTH = cortical thickness; EPM1 = Unverricht-Lundborg disease; FDR = false discovery rate; GM = gray matter; MEG = magnetoencephalography; PME = progressive myoclonus epilepsies; SII = secondary sensory cortex; UMRS = Unified Myoclonus Rating Scale; VBM = voxel-based morphometry

PME are a heterogeneous group of neurologic disorders characterized by myoclonus, epilepsy, and progressive neurologic deterioration.¹ The most common form of PME is EPM1 (Online Mendelian Inheritance in Man, 254800; <http://www.omim.org>), an autosomal recessively inherited disorder caused by mutations in the *CSTB* gene.² EPM1 occurs worldwide, but its prevalence is increased in certain populations (eg, in Finland), where its incidence is about 1:20,000 births per year,³ and in the western Mediterranean countries.⁴ The symptoms at onset are action-activated and stimulus-sensitive myoclonic jerks or tonic-clonic epileptic seizures, or both. Patients exhibit spontaneous myoclonus, and they are also usually sensitive to exogenous stimuli, especially to photic stimulation, but also to light touch, sounds, passive movements, or

initiation of motor activity. The age at onset is typically between 6 and 16 years. Cognitive decline is mild or absent.⁵

There are only a few previous imaging reports investigating EPM1.^{6–10} Loss of bulk in the pons and cerebellum⁶ and loss of GM volume in cortical motor areas and thalamus have been reported.¹⁰ These structural findings may explain the occurrence of devastating myoclonic symptoms in EPM1.

The myoclonic jerks are often provoked by a variety of exogenous stimuli⁵; however, morphologic changes in the sensory cortical areas of the brain have not been reported, to our knowledge. In addition, there is considerable variation in the severity of the disease among patients and even within the same family,⁵ but to the best of our knowledge, no correlations between quantitative structural changes in the brain and clinical parameters such as the duration of the disease, age at onset, or myoclonus severity have been investigated so far.

CTH analysis is a novel method that has been proposed as being a more sophisticated alternative to volumetric and VBM methods to measure regional brain atrophy.¹¹ This method has been shown to be reliable in detecting changes in cortical morphology both at the single subject and the group level, and it provides a direct quantitative measure of thickness of the cerebral cortex.¹² It has shown promise as a sensitive imaging biomarker in mild cognitive impairment as well as in Alzheimer disease, autism, and temporal lobe epilepsy,^{13–15} but it has not been used in EPM1.

The aim of this study was to investigate possible regional

Received May 2, 2011; accepted after revision August 8.

From the Departments of Clinical Radiology (P.K., E.N., M.K., R.V.), Clinical Neurophysiology (J.H., M.K., E.M.), Neurology (J.H., H.S., R.K.), and Applied Physics (E.N.), Kuopio University Hospital and University of Eastern Finland, Kuopio, Finland.

This work was supported by the Academy of Finland/the NEURO Research Programme, the Vaajasalo Foundation, UCB Pharma SA, the Finnish Cultural Society, EVO grant 5772751 from the Kuopio University Hospital and Strategic Funding for UEFBRAIN consortium from University of Eastern Finland.

Please address correspondence to Päivi Koskenkorva, MD, Department of Clinical Radiology, Kuopio University Hospital, Puijonlaaksontie 2, FIN-70210 Kuopio, Finland; e-mail: paiivi.koskenkorva@kuh.fi

Indicates open access to non-subscribers at www.ajnr.org

<http://dx.doi.org/10.3174/ajnr.A2882>

alterations in the CTH of patients with EPM1 compared with healthy controls and to correlate those changes with clinical symptoms suggesting both motor and sensory cortical hyperexcitability.

Materials and Methods

Subjects

Fifty-three genetically verified patients with EPM1 homozygous for the dodecamer repeat expansion mutation in the *CSTB* gene (29 men and 24 women; mean age, 35 years; range, 18–64 years) participating in an ongoing clinical and molecular genetics study conducted by Kuopio Epilepsy Center, Kuopio University Hospital, jointly with the Folkhälsan Institute of Genetics and Neuroscience Center, University of Helsinki, were evaluated in the Kuopio University Hospital. Seventy healthy volunteers matched for age and sex (34 men and 36 women; mean age, 33 years; range, 18–59 years) provided control values for the cortical thickness analysis. The ethics committee of Kuopio University Hospital approved the study protocol, and written informed consent was obtained from all participants.

Clinical Assessment of Patients with EPM1

Patients' medical histories were collected from medical records and by interviewing patients and their relatives. Their score on the UMRS test panel was evaluated as part of the clinical examination. UMRS is a quantitative 74-item clinical rating instrument comprising 8 sections.¹⁶ In the present study, 3 sections were used to evaluate the severity of myoclonus: "Stimulus Sensitivity" (maximum score 17), "Myoclonus with Actio" (maximum score 160), and "Functional Test" (maximum score 28). These sections were video-recorded and evaluated by using a standard protocol.¹⁶ Higher UMRS scores are indicative of more severe myoclonus.

MR Imaging Acquisition Protocol and Data Analysis

MR imaging was performed on a clinical 1.5T scanner (Avanto; Siemens, Erlangen, Germany). The imaging protocol included T1- and T2-weighted spin-echo sequences, a fluid attenuated inversion recovery sequence, and T1-weighted 3D images (magnetization-prepared rapid acquisition of gradient echo: TR, 1980 ms; TE, 3.09 ms; flip angle, 15°; matrix, 256 × 256; 176 sagittal sections with section thickness varying between 1.0 and 1.2 mm depending on the size of the head; and in-section resolution of 1.0 × 1.0 mm). A neuroradiologist (P.K.) assessed all conventional images visually for focal abnormalities.

CTH Analysis

CTH analysis was conducted by using the pipelining method developed at the McConnell Brain Imaging Centre, Montreal Neurologic Institute, McGill University, Montreal, Canada (<http://www2.bic.mni.mcgill.ca/>). All subjects' T1-weighted 3D images were registered to standard space by using the International Consortium for Brain Mapping 152 template¹⁷ and corrected for nonuniformity artifacts.¹⁸ The images were then segmented into WM, GM, and CSF by using the intensity-normalized stereotaxic environment for classification of tissues (INSECT) algorithm,¹⁹ and the magnitude of the partial volume effect was estimated.²⁰ The brains were then automatically divided into 2 separate hemispheres. By using the constrained Laplacian anatomic segmentation using proximity (CLASP) algorithm,^{21,22} the inner and outer surfaces of the cortex were extracted according to intersections between WM and GM (WM surface) as

Table 1: Basic clinical characteristics and demographics of 53 patients with EPM1 and 70 controls^a

	Patients with EPM1	Controls
Age (yr)	35 ± 11.5	33 ± 10.7
Sex (M/F)	29/24	34/36
Handedness (R/L/B/unknown)	35/6/1/11	62/4/3/1
Age at EPM1 onset (yr)	10.7 ± 2.9 (6–25)	
Duration of the disease (yr)	24.2 ± 10.4 (4–44)	
UMRS: stimulus sensitivity	1.92 ± 1.9 (0–8)	
UMRS: myoclonus with action	48.5 ± 28.4 (2–120)	
UMRS: functional tests	10.35 ± 7 (0–28)	

Note:—R indicates right; L, left; B, bilateral.

^a Data are presented as means unless otherwise indicated.

well as GM and CSF (GM surface), and the distance between the 2 surfaces was calculated at 40,962 nodes per hemisphere with the t-link metric.¹² The thickness calculations were performed on each subject's native space and were then transformed back to standard space for the group analysis. The data were then smoothed with a 20-mm surface-based diffusion-smoothing kernel before the statistical analysis.²³

The peak voxels of the significantly thinned cortical areas were defined by searching the highest *t* values and their coordinates in the images by using BrainView software (McConnell Brain Imaging Centre). The location of each peak voxel was then verified from an anatomic atlas.²⁴

Statistical Analysis

Statistical analyses of CTH were performed according to the general linear model with Matlab R2007b (MathWorks, Natick, Massachusetts). Significant between-group differences were tested by using a *t* test with a threshold of *P* < .0001, corrected for multiple comparisons with the FDR method.²⁵ Age, sex, and voxel size of the original image were used as nuisance variables. The correlations between clinical parameters and cortical thickness of patients with EPM1 were tested in every node by examining whether the variation in CTH correlated with the variation in clinical parameters. Sex and voxel size of the original image were used as nuisance variables.

Statistical analyses of demographic data were performed with the Statistical Package for the Social Sciences for Windows, Version 17 (SPSS, Chicago, Illinois).

Results

Demographic and clinical data of the patients are presented in Table 1. When assessed visually, no focal signal intensity abnormalities in the conventional images were found. Statistical differences in CTH between the patients with EPM1 and healthy controls at group level are presented in detail in Fig 1 and Table 2. The EPM1 group displayed widespread thinning of the cortex in both hemispheres. The effects were more extensive in the left hemisphere.

Group Analysis of CTH

The most significant alterations in the sensorimotor cortex were detected in the paracentral lobule bilaterally and in the depth of the central sulcus bilaterally. There was also thinning of the bilateral premotor and supplementary motor cortices and Broca area.

The most pronounced changes in the visual cortical areas were detected bilaterally in the primary visual cortices (peri-calcarine cortex). There was also thinning of the associative

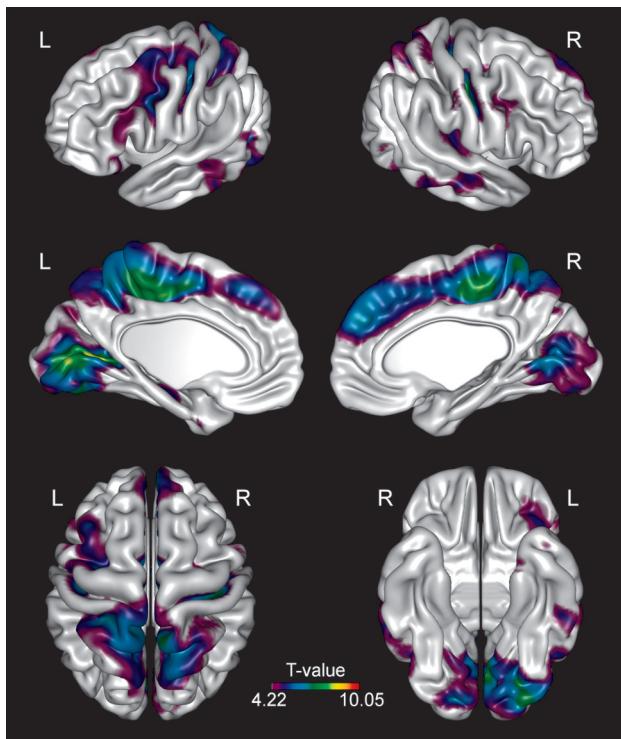

Fig 1. Group analysis of CTH. Brain regions demonstrate significantly ($P < .0001$, FDR corrected) reduced CTH in patients with EPM1 compared with healthy controls.

Table 2: Areas of significant difference in CTH between the EPM1 group and controls

Brain Region	Hemisphere	Maximum T Value	MNI Coordinates, (x, y, z) ^a
Central sulcus	Right	8.42	42, -16, 36
	Left	6.69	-39, -19, 46
Precentral sulcus	Left	6.05	-40, 7, 27
Paracentral lobule	Right	8.11	5, -27, 50
Postcentral gyrus	Right	7.32	6, -49, 65
Cingulate sulcus	Left	8.06	-10, -19, 46
Postcentral sulcus	Left	6.79	-24, -40, 60
Superior frontal gyrus	Right	6.48	7, 45, 29
Calcarine sulcus	Left	8.99	-20, -70, 6
Lingual gyrus	Right	6.52	5, -68, 3
	Left	8.20	-3, -76, 5
Superior temporal sulcus	Right	5.32	54, -16, -14
Transverse temporal gyrus	Right	5.33	43, -28, 10
Middle temporal gyrus	Left	5.98	-48, -66, 4
Inferior occipital gyrus	Left	7.39	-27, -89, -17

Note:—MNI indicates Montreal Neurological Institute.

^a MNI coordinates are based on a standard brain template defined by using multiple MR images of healthy controls.

visual areas in the occipital lobes and the parietal associative cortex, as well as bilaterally in the temporal association cortex.

Changes in the auditory areas were detected in the left primary auditory cortex. The parietal association cortex (precuneus) was bilaterally involved.

CTH Correlations to Clinical Parameters

Figure 2 illustrates the correlation between the mean CTH and age in both patients with EPM1 and controls. CTH was reduced with increasing age in both groups, but in patients, the alterations were confined to more limited areas of the senso-

rimotor, primary, and associative visual and primary auditory cortices ($P < .01$) (Fig 2A), whereas in controls, the age-related thinning was more diffuse throughout the hemispheres ($P < .01$) (Fig 2B). Furthermore, the cortex in the affected areas in patients with EPM1 was thinner than that in controls.

In a univariate analysis, there was a significant negative correlation between the duration of the disease and CTH in the same regions as the age effects in EPM1 ($P < .01$). When age was included in the analysis as a nuisance variable, the correlations did not survive the FDR correction.

There was also a significant negative correlation between the “Myoclonus with Action” score and CTH, especially in the pars opercularis and supramarginal gyrus bilaterally, but also in the superior and inferior parietal gyri (parietal association cortex), visual areas, and the premotor and prefrontal cortices bilaterally ($P < .05$) (Fig 3). When illness duration was included as a nuisance variable, the correlations did not survive the FDR correction.

The correlation analysis between CTH and the age at onset did not reveal any significant results.

Discussion

The aim of the present MR imaging study was to evaluate possible regional alterations in CTH between patients with EPM1 and healthy controls in a larger patient population by using CTH as a detailed quantitative measure. Furthermore, the correlations between the cortical changes and several clinical parameters such as the “Myoclonus with Action” score were explored to study whether the imaging biomarkers would be sensitive and specific for the disease and could possibly further elucidate the complex clinical picture of EPM1. In agreement with previous VBM findings,¹⁰ significant and progressive thinning of the cortical motor areas of patients with EPM1 was found in comparison with those of the healthy controls. This type of thinning of the motor cortex has not been reported previously, to our knowledge, and it may be related to the most disabling symptoms in EPM1 (ie, myoclonus). In previous MEG studies, the origin of cortical myoclonus has been localized to the sensorimotor cortex.^{26,27}

As a novel finding, we discovered extensive changes in the cortical sensory areas, the visual areas, and the auditory areas as well. Cortical thinning in the sensory areas extended well beyond the primary and secondary somatosensory, visual, and auditory cortices. For instance, the parietal association cortex was extensively affected. This area is involved in important cortical functions, (eg, visual localization of objects; elaboration of motor programs necessary to reach these objects; spatial perception; spatial memory in collaboration with the visual association cortex; and auditory functions, especially in the supramarginal gyrus in conjunction with the auditory association cortex).²⁸ The areas of regionally reduced cortical thickness were in parallel with the severity of the action myoclonic symptoms of EPM1. Alterations in the visual and auditory cortices thus seem to be congruent with the stimulus-sensitive nature of the symptoms. The myoclonus in EPM1 can be triggered by different kinds of sensory stimuli, such as photic stimuli, sudden or loud noises, or touching (eg, during a neurologic examination). These stimuli can provoke myoclonic jerks that can be severe enough to cause the subject to fall down. They may also generalize into a series of myoclonic

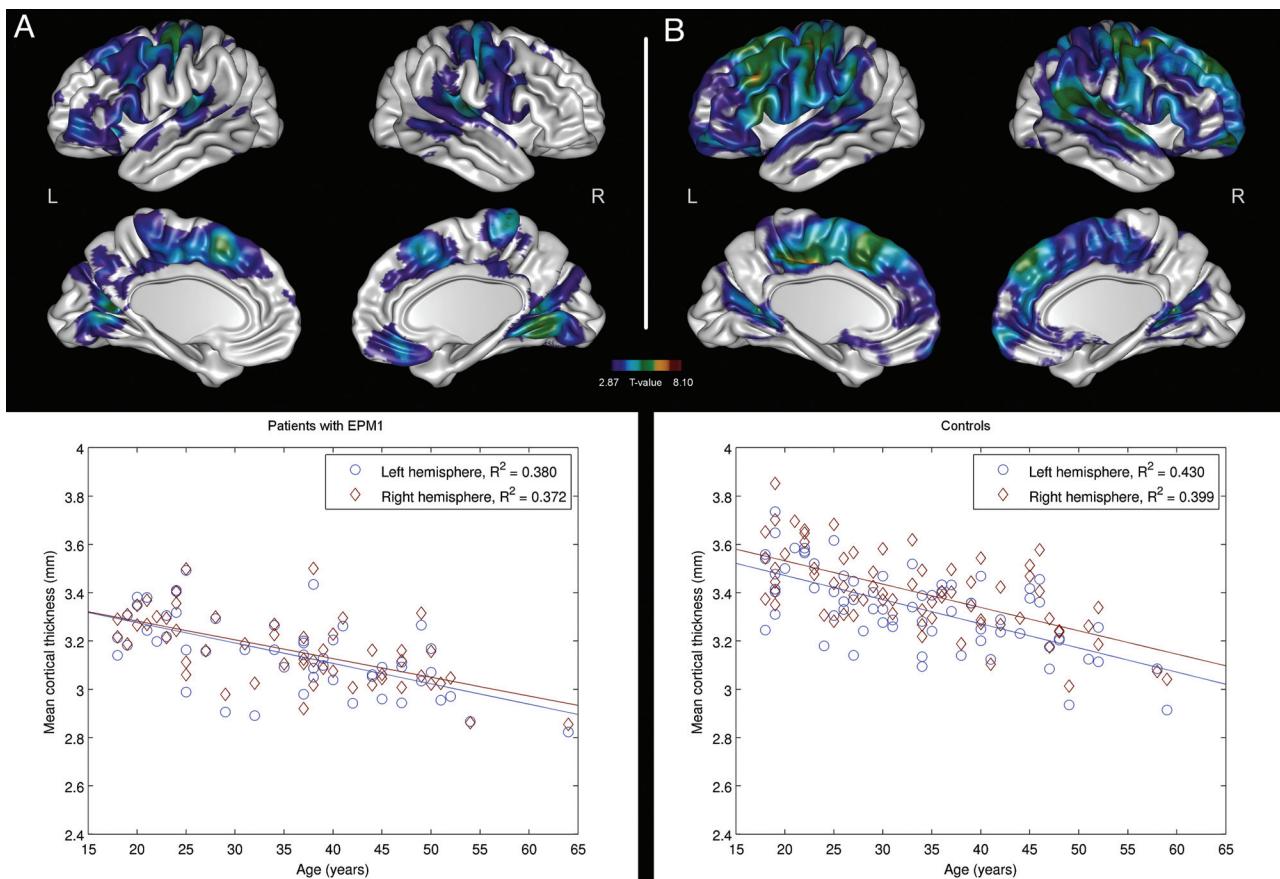

Fig 2. Brain regions with significant ($P < .01$, FDR-corrected) negative correlations between age and CTH in patients with EPM1 (A) and controls (B). Scatterplots indicate correlations between age and mean CTH in individual subjects. The individual mean thicknesses have been calculated on the basis of the regions surviving the statistical threshold.

seizures or even evoke status myoclonicus (continuous myoclonic jerks involving a semiloss of consciousness).⁵

The cellular mechanisms causing the cortical thinning in EPM1 remain unclear because the pathophysiology of the disease is still poorly understood. The limited histopathologic data of EPM1 have revealed a loss of cerebellar Purkinje and granular cells and degeneration and loss of neurons in the cerebral cortex, striatum, thalamus, and brain stem nuclei.²⁹⁻³²

Transcranial magnetic stimulation^{33,34} and MEG³⁵ studies have pointed to impaired sensorimotor cortical inhibition in EPM1. An absence of activation of the SII has been reported in patients who exhibited more severe motor symptoms,³⁶ and the authors speculated that deficient activation of the SII could account for the disturbed sensorimotor integration, contributing to impaired movement coordination. The same phenomenon may be reflected in our finding that the "Myoclonus with Action" score correlated negatively with CTH in the sensory areas, including the SII area. Patients with more severe myoclonus had thinner sensorimotor cortical areas than patients with milder symptoms.

On the basis of the results of the present study, one cannot be absolutely certain that the process of cortical thinning in EPM1 is progressive, though the duration of the disease correlated negatively with CTH in univariate analysis. Because all the clinical parameters we have evaluated seem to correlate with each other as well as with CTH, it is difficult to totally separate their effects. Age correlated negatively with CTH in both patients and controls, but in patients, the findings were

more limited. Thus the progression of cortical thinning cannot be explained by age alone. As can be seen in the scatterplots in Fig 2, the affected cortical areas seemed to be thinner in patients with EPM1 than in controls, even in young individuals. The onset of EPM1 is in early childhood or late adolescence, the peak being around 12–13 years³⁷; before the onset of symptoms, the disease process has probably already had an effect on the brain. This might explain the more limited age-related thinning of the cortex in patients with EPM1.

In the control group, the effects of aging were consistent with previous reports of age affecting the prefrontal and parietal cortices negatively, as well as the GM around the central sulcus, and the relative sparing of the temporal and parahippocampal cortices.^{38,39} Other investigations have also found that the occipital lobes, particularly the visual cortex, are negatively affected by age.^{38,40} In a study of normal aging with 883 participants, the results were fairly similar to those in our study.⁴¹ In the present study, the pericalcarine cortex was relatively spared in healthy controls, but most interesting, it was more extensively affected in patients with EPM1. The mean age of the control group in our study was 33 years, which is substantially younger than that in previous reports, and this might explain some of the differences in the results.

There was some variation (1–1.2 mm) in the section thickness of the MR images, which is a limitation in the present study. However, from 123 scans, in only 16 did the section thickness differ from 1 mm, and section thickness was also included as a nuisance variable in the statistical analyses.

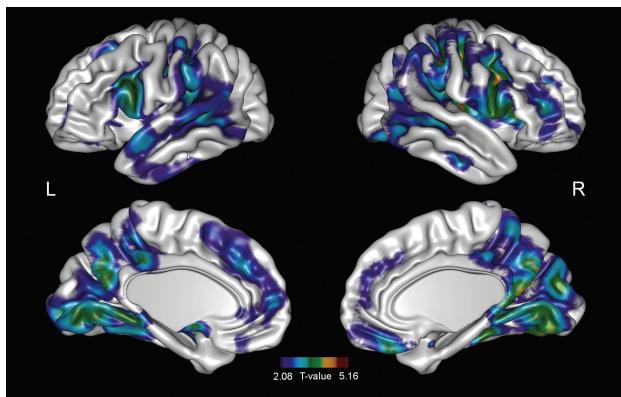

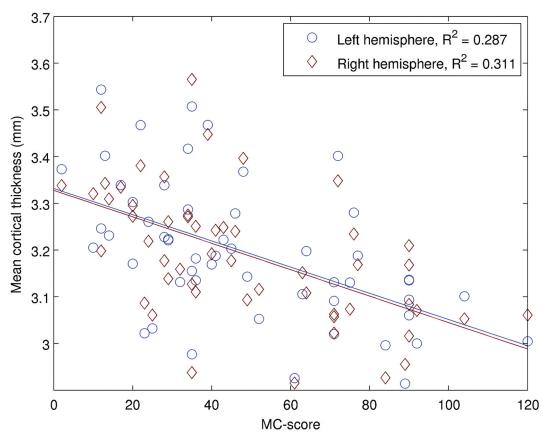

Fig 3. Brain regions with significant ($P < .05$, FDR-corrected) negative correlations between the “Myoclonus with Action” score and CTH in patients with EPM1. Scatterplots indicate correlations between the “Myoclonus with Action” score and mean CTH in individual subjects. The individual mean thicknesses have been calculated on the basis of the regions surviving the statistical threshold.

Therefore, it should not affect the results significantly. CTH analysis concentrates on the cerebral cortex and cannot be applied to deep GM, the cerebellum, or WM, which can be considered as another limitation of this study. In the future, it may be possible to gather more information on the subcortical pathways by using diffusion tensor imaging.

Conclusions

CTH analysis revealed extensive changes in the sensorimotor, visual, and auditory cortical areas of patients with EPM1. Regional thinning of those areas seemed to increase with the duration of the disease and correlated significantly with the degree of the complex clinical motor symptoms. Alterations in the visual and auditory cortices seem to be congruent with the stimulus-sensitive nature of the symptoms. With these results, we hope to advance our understanding of the functional foundation underpinning EPM1. Future MR imaging and neurophysiologic studies will be needed to investigate possible abnormalities in subcortical structures such as the WM tracts to gain more insight into the pathophysiology and causative mechanisms of EPM1.

Acknowledgments

We wish to thank all the participants for their cooperation in the present study.

Disclosures: Hilkka Soininen—UNRELATED: Board Membership: AC Immune, Comments: member of data monitoring committee, Consultancy: Orion, Grants/Grants Pending: Academy of Finland,* European Union.* Reetta Kälviäinen—UNRELATED: Grants/Grants Pending: EuroEPINOMICS: European Science Foundation, Payment for Lectures (including service on Speakers' Bureaus): Eisai, Pfizer, GlaxoSmithKline, UCB Pharma SA, Orion, Sanofi Aventis. * Money paid to institution.

References

- Shahwan A, Farrell M, Delanty N. Progressive myoclonic epilepsies: a review of genetic and therapeutic aspects. *Lancet Neurol* 2005;4:239–48
- Pennacchio LA, Lehesjoki AE, Stone NE, et al. Mutations in the gene encoding cystatin B in progressive myoclonus epilepsy (EPM1). *Science* 1996;271:1731–34
- Norio R, Koskinen M. Progressive myoclonus epilepsy: genetic and nosological aspects with special reference to 107 Finnish patients. *Clin Genet* 1979;15:382–98
- Genton P, Malafosse A, Moulard B, et al. Progressive myoclonus epilepsies. In: Roger J, Bureau M, Dravet C, et al, eds. *Epileptic Syndromes in Infancy, Childhood and Adolescence*. 4th ed. Montrouge, France; John Libbey Eurotext Ltd; 2005:441–65
- Kälviäinen R, Khyuppenen J, Koskenkorva P, et al. Clinical picture of EPM1-Unverricht-Lundborg disease. *Epilepsia* 2008;49:549–56
- Mascalchi M, Michelucci R, Cosottini M, et al. Brainstem involvement in Unverricht-Lundborg disease (EPM1): an MRI and 1H MRS study. *Neurology* 2002;58:1686–89
- Parmegiani A, Lehesjoki AE, Carelli V, et al. Familial Unverricht-Lundborg disease: a clinical, neurophysiologic, and genetic study. *Epilepsia* 1997;38:637–41
- Santoshkumar B, Turnbull J, Minassian BA. Unverricht-Lundborg progressive myoclonus epilepsy in Oman. *Pediatr Neurol* 2008;38:252–55
- Chew NK, Mir P, Edwards MJ, et al. The natural history of Unverricht-Lundborg disease: a report of eight genetically proven cases. *Mov Disord* 2008;23:107–13
- Koskenkorva P, Khyuppenen J, Niskanen E, et al. Motor cortex and thalamic atrophy in Unverricht-Lundborg disease: voxel-based morphometric study. *Neurology* 2009;73:606–11
- Lerch JP, Pruessner JC, Zijdenbos A, et al. Focal decline of cortical thickness in Alzheimer's disease identified by computational neuroanatomy. *Cereb Cortex* 2005;15:995–1001
- Lerch JP, Evans AC. Cortical thickness analysis examined through power analysis and a population simulation. *Neuroimage* 2005;24:163–73
- Julkunen V, Niskanen E, Muehlboeck S, et al. Cortical thickness analysis to detect progressive mild cognitive impairment: a reference to Alzheimer's disease. *Dement Geriatr Cogn Disord* 2009;28:404–12
- Hyde KL, Samson F, Evans AC, et al. Neuroanatomical differences in brain areas implicated in perceptual and other core features of autism revealed by cortical thickness analysis and voxel-based morphometry. *Hum Brain Mapp* 2010;31:556–66
- Bernhardt BC, Worsley KJ, Besson P, et al. Mapping limbic network organization in temporal lobe epilepsy using morphometric correlations: insights on the relation between mesiotemporal connectivity and cortical atrophy. *Neuroimage* 2008;42:515–24
- Frucht SJ, Leurgans SE, Hallett M, et al. The Unified Myoclonus Rating Scale. *Adv Neurol* 2002;89:361–76
- Mazziotta J, Toga A, Evans A, et al. A probabilistic atlas and reference system for the human brain: International Consortium for Brain Mapping (ICBM). *Philos Trans R Soc Lond B Biol Sci* 2001;356:1293–322
- Sled JG, Zijdenbos AP, Evans AC. A nonparametric method for automatic correction of intensity nonuniformity in MRI data. *IEEE Trans Med Imaging* 1998;17:87–97
- Zijdenbos AP, Forghani R, Evans AC. Automatic “pipeline” analysis of 3-D MRI data for clinical trials: application to multiple sclerosis. *IEEE Trans Med Imaging* 2002;21:1280–91
- Tohka J, Zijdenbos A, Evans A. Fast and robust parameter estimation for statistical partial volume models in brain MRI. *Neuroimage* 2004;23:84–97
- Kim JS, Singh V, Lee JK, et al. Automated 3-D extraction and evaluation of the inner and outer cortical surfaces using a Laplacian map and partial volume effect classification. *Neuroimage* 2005;27:210–21
- MacDonald D, Kabani N, Avis D, et al. Automated 3-D extraction of inner and outer surfaces of cerebral cortex from MRI. *Neuroimage* 2000;12:340–56
- Chung M, Taylor J. Diffusion smoothing on brain surface via finite element method. *Proc IEEE Int Symp Biomed Imaging* 2004;1:432–35
- Duvernoy HM. *The Human Brain: Surface, Three-Dimensional Sectional Anatomy with MRI, and Blood Supply*. New York: Springer-Verlag Wien; 1999
- Genovese CR, Lazar NA, Nichols T. Thresholding of statistical maps in functional neuroimaging using the false discovery rate. *Neuroimage* 2002;15:870–78
- Mima T, Nagamine T, Ikeda A, et al. Pathogenesis of cortical myoclonus studied by magnetoencephalography. *Ann Neurol* 1998;43:598–607

27. Mima T, Nagamine T, Nishitani N, et al. **Cortical myoclonus: sensorimotor hyperexcitability**. *Neurology* 1998;50:933–42
28. Mesulam MM. **From sensation to cognition**. *Brain* 1998;121(pt 6):1013–52
29. Koskinen M, Donner M, Majuri H, et al. **Progressive myoclonus epilepsy: a clinical and histopathological study**. *Acta Neurol Scand* 1974;50:307–32
30. Haltia M, Kristensson K, Sourander P. **Neuropathological studies in three Scandinavian cases of progressive myoclonus epilepsy**. *Acta Neurol Scand* 1969;45:63–77
31. Eldridge R, Iivanainen M, Stern R, et al. “Baltic” myoclonus epilepsy: hereditary disorder of childhood made worse by phenytoin. *Lancet* 1983;2:838–42
32. Cohen NR, Hammans SR, Macpherson J, et al. New neuropathological findings in Unverricht-Lundborg disease: neuronal intranuclear and cytoplasmic inclusions. *Acta Neuropathol* 2011;121:421–27
33. Danner N, Julkunen P, Khyuppenen J, et al. Altered cortical inhibition in Unverricht-Lundborg type progressive myoclonus epilepsy (EPM1). *Epilepsy Res* 2009;85:81–88
34. Canafoglia L, Ciano C, Panzica F, et al. **Sensorimotor cortex excitability in Unverricht-Lundborg disease and Lafora body disease**. *Neurology* 2004;63:2309–15
35. Silen T, Forss N, Jensen O, et al. Abnormal reactivity of the approximately 20-Hz motor cortex rhythm in Unverricht-Lundborg type progressive myoclonus epilepsy. *Neuroimage* 2000;12:707–12
36. Forss N, Silen T, Karjalainen T. Lack of activation of human secondary somatosensory cortex in Unverricht-Lundborg type of progressive myoclonus epilepsy. *Ann Neurol* 2001;49:90–97
37. Genton P. **Unverricht-Lundborg disease (EPM1)**. *Epilepsia* 2010;51(suppl 1):37–39
38. Salat DH, Buckner RL, Snyder AZ, et al. Thinning of the cerebral cortex in aging. *Cereb Cortex* 2004;14:721–30
39. Thambisetty M, Wan J, Carass A, et al. Longitudinal changes in cortical thickness associated with normal aging. *Neuroimage* 2010;52:1215–23
40. Gaetz W, Roberts TP, Singh KD, et al. Functional and structural correlates of the aging brain: relating visual cortex (V1) gamma band responses to age-related structural change. *Hum Brain Mapp* 2011 Jul 18. [Epub ahead of print]
41. Fjell AM, Westlye LT, Amlie L, et al. High consistency of regional cortical thinning in aging across multiple samples. *Cereb Cortex* 2009;19:2001–12