

Are your **MRI contrast agents** cost-effective?

Learn more about generic **Gadolinium-Based Contrast Agents**.



**FRESENIUS  
KABI**

caring for life

**AJNR**

**Discrimination between Glioblastoma and Solitary Brain Metastasis: Comparison of Inflow-Based Vascular-Space-Occupancy and Dynamic Susceptibility Contrast MR Imaging**

X. Li, D. Wang, S. Liao, L. Guo, X. Xiao, X. Liu, Y. Xu, J. Hua, J.J. Pillai and Y. Wu

This information is current as of April 18, 2024.

*AJNR Am J Neuroradiol* 2020, 41 (4) 583-590

doi: <https://doi.org/10.3174/ajnr.A6466>

<http://www.ajnr.org/content/41/4/583>

# Discrimination between Glioblastoma and Solitary Brain Metastasis: Comparison of Inflow-Based Vascular-Space-Occupancy and Dynamic Susceptibility Contrast MR Imaging

X. Li, D. Wang, S. Liao, L. Guo, X. Xiao, X. Liu, Y. Xu, J. Hua, J.J. Pillai, and Y. Wu



## ABSTRACT

**BACKGROUND AND PURPOSE:** Accurate differentiation between glioblastoma and solitary brain metastasis is of vital importance clinically. This study aimed to investigate the potential value of the inflow-based vascular-space-occupancy MR imaging technique, which has no need for an exogenous contrast agent, in differentiating glioblastoma and solitary brain metastasis and to compare it with DSC MR imaging.

**MATERIALS AND METHODS:** Twenty patients with glioblastoma and 22 patients with solitary brain metastasis underwent inflow-based vascular-space-occupancy and DSC MR imaging with a 3T clinical scanner. Two neuroradiologists independently measured the maximum inflow-based vascular-space-occupancy-derived arteriolar CBV and DSC-derived CBV values in intratumoral regions and peritumoral T2-hyperintense regions, which were normalized to the contralateral white matter (relative arteriolar CBV and relative CBV, inflow-based vascular-space-occupancy relative arteriolar CBV, and DSC-relative CBV). The intraclass correlation coefficient, Student *t* test, or Mann-Whitney *U* test and receiver operating characteristic analysis were performed.

**RESULTS:** All parameters of both regions had good or excellent interobserver reliability (0.74~0.89). In peritumoral T2-hyperintense regions, DSC-relative CBV ( $P < .001$ ), inflow-based vascular-space-occupancy arteriolar CBV ( $P = .001$ ), and relative arteriolar CBV ( $P = .005$ ) were significantly higher in glioblastoma than in solitary brain metastasis, with areas under the curve of 0.94, 0.83, and 0.72 for discrimination, respectively. In the intratumoral region, both inflow-based vascular-space-occupancy arteriolar CBV and relative arteriolar CBV were significantly higher in glioblastoma than in solitary brain metastasis (both  $P < .001$ ), with areas under the curve of 0.91 and 0.90, respectively. Intratumoral DSC-relative CBV showed no significant difference ( $P = .616$ ) between the 2 groups.

**CONCLUSIONS:** Inflow-based vascular-space-occupancy has the potential to discriminate glioblastoma from solitary brain metastasis, especially in the intratumoral region.

**ABBREVIATIONS:** AUC = area under the curve; CBVa = arteriolar CBV; GBM = glioblastoma; iVASO = inflow-based vascular-space-occupancy; rCBV = relative CBV; rCBVa = relative arteriolar CBV; PTH = peritumoral T2-hyperintensity region; SBM = solitary brain metastasis

**G**lioblastoma (GBM) accounts for 40%~50% of all primary malignant brain tumors in adults. Brain metastases are the most common complication of systemic cancer, and half of them

are solitary at diagnosis.<sup>1</sup> It is clinically important to distinguish GBM from solitary brain metastasis (SBM) because of the vast differences in these 2 entities with regard to tumor staging, treatment approach, and clinical outcomes.<sup>2-4</sup> Structural gadolinium-enhanced MR imaging is the preferred imaging examination for brain tumors, but with a limited capacity to differentiate GBM and SBM. They share similar imaging features, such as extensive

Received July 23, 2019; accepted after revision February 03, 2020.

From the Department of Medical Imaging (X. Li, S.L., L.G., X.X., X. Liu, Y.X., Y.W.), Nanfang Hospital, Southern Medical University, Guangzhou, P.R. China; School of Biomedical Engineering (D.W.), Shanghai Jiao Tong University, Shanghai, P.R. China; Division of CT and MR, Radiology Department (S.L.), First Affiliated Hospital of Gannan Medical University, Ganzhou, P.R. China; Neurosection, Division of MR Research (J.H.); Division of Neuroradiology (J.P.); Russell H. Morgan Department of Radiology and Radiological Science and Department of Neurosurgery (J.P.), Johns Hopkins University School of Medicine, Baltimore, Maryland; and F.M. Kirby Research Center for Functional Brain Imaging (J.H.), Kennedy Krieger Institute, Baltimore, Maryland.

Xiaodan Li and Danni Wang contributed equally to this study.

This study has received funding from the Natural Science Foundation of Guangdong Province, China (grant No. S201301005689), the Science and Technology Program of Guangzhou, China (grant No. 201707010003), and the Special Foundation of President of Nanfang Hospital, Southern Medical University (grant No. 2016B026).

Abstract previously presented orally at: Annual Meeting and Exhibition of the International Society for Magnetic Resonance in Medicine, May 11-16, 2019; Montreal, Quebec, Canada.

Please address correspondence to Yuankui Wu, MD, Department of Medical Imaging, Nanfang Hospital, Southern Medical University, No. 1838 Guangzhou Avenue North, Guangzhou, P.R. China; e-mail: ripleyor@126.com

Indicates open access to non-subscribers at [www.ajnr.org](http://www.ajnr.org)

Indicates article with supplemental on-line tables.

<http://dx.doi.org/10.3174/ajnr.A6466>

edema and ring-enhancement, which is a great challenge in clinical practice.<sup>5-7</sup>

Many studies have demonstrated that PWI is a promising technique to discriminate GBM from SBM, due to its capability to disclose the differences between them in angiogenesis and vascularity.<sup>8,9</sup> In particular, DSC MR imaging is the most robust perfusion technique to perform such a task.<sup>10,11</sup> However, most studies found that DSC-derived relative CBV (rCBV) in intratumoral regions does not permit reliable differentiation between high-grade gliomas and metastases,<sup>1,6,12-15</sup> which was thought to be related to contrast leakage from tumor vessels and, consequently, unreliable estimation of CBV.<sup>10,16,17</sup> rCBV measured in peritumoral regions may be effective in this regard, but this method inherently has some major disadvantages due to indefinite tumoral boundary and various definitions of the peritumoral area.<sup>15,18</sup> Besides, the administration of exogenous contrast agents required for DSC raises concerns about the adverse effects of gadolinium, especially the deposits in brain, even using macrocyclic gadolinium-based contrast agents.<sup>19-22</sup>

Inflow-based vascular-space-occupancy (iVASO) is a completely noninvasive perfusion method that does not involve administration of an exogenous contrast agent.<sup>23</sup> Instead, proton spins in the water molecules in blood are exploited as an endogenous contrast agent by applying spatially selective radiofrequency inversion pulses.<sup>24</sup> iVASO emphasizes the perfusion blood volume in arteries and arterioles. The absolute CBV of pial arteries and precapillary arterioles (arteriolar CBV [CBVa]) can be calculated from the different signals between a scan with arterial blood signal selectively zeroed out (nulled) and a control scan without blood nulling.<sup>24,25</sup> Notably, previous studies have demonstrated that pial arteries and arterioles are the most sensitive vessels to respond via adaptive hemodynamic adjustment to changes in cerebral metabolism status in the human body.<sup>26-28</sup> According to recent studies, CBVa measured with iVASO MR imaging (iVASO-CBVa) has proved sensitive in disclosing microvascular abnormalities in the early stage of some mental and cognitive disorders, such as Huntington disease, Alzheimer disease, and schizophrenia.<sup>29-31</sup> Furthermore, a previous study has demonstrated that iVASO-CBVa is strongly correlated with glioma grades and might be superior to DSC-derived rCBV.<sup>32</sup> Therefore, we hypothesized that iVASO can distinguish GBM from SBM. To validate this hypothesis, we performed iVASO MR imaging on patients with GBM or SBM on a clinical 3T MR imaging scanner.

## MATERIALS AND METHODS

### Study Participants

This retrospectively reviewed study was prospectively controlled and conducted between December 2015 and March 2017. All examinations were performed in accordance with institutional (Nanfang Hospital Southern Medical University) review board guidelines with an approved study protocol. Inclusion criteria were as follows: 1) patients with a single, solitary enhancing brain mass with a clinical question of SBM versus GBM; 2) pretreatment acquisition of a 3T MR imaging brain tumor protocol, including structural MR imaging, iVASO, and DSC; and 3) the mass pathologically confirmed by stereotactic biopsy or surgical sample within 2 weeks after MR imaging. Ten patients were

excluded (4 for obvious movement artifacts, 4 for susceptibility artifacts hampering ROI placement, 2 for small lesions greatly influenced by partial volume averaging effect). The remaining 20 patients with GBM and 22 with SBM were eventually included in the study.

### MR Imaging Acquisition

MR imaging examinations were implemented with a clinical 3T imaging unit (Achieva 3T; Philips Healthcare, Best, the Netherlands) equipped with an 8-channel head coil. DSC, iVASO, and structural MR imaging were performed for each subject in the same scan session.

The structural MR imaging protocol included an axial FLAIR scan (TR/TI/TE = 11,000/2200/125 ms, voxel =  $0.7 \times 0.7 \times 6$  mm<sup>3</sup>, 20 slices), T2WI (TR/TE = 3000/80 ms, voxel =  $0.5 \times 0.7 \times 6$  mm<sup>3</sup>, 20 slices), and T1WI (TR/TE = 2000/20 ms, voxel =  $0.5 \times 0.9 \times 6$  mm<sup>3</sup>, 20 slices) (detailed in On-line Table 1). Contrast-enhanced fat-suppressed T1WI (TR/TE = 297/4.6 ms, voxel =  $0.5 \times 0.7 \times 6$  mm<sup>3</sup>, 20 slices) was obtained after DSC.

3D iVASO was performed before contrast agent administration. Parameters for the iVASO pulse sequence were the following: TR/TI = 5000/1040, 3100/862, 2500/756, 2000/641, 1700/558, 1300/430 ms; 3D gradient spin-echo readout (TE = 10 ms; voxel =  $2.5 \times 2.5 \times 6$  mm<sup>3</sup>, 14 slices); parallel imaging acceleration (sensitivity encoding) =  $2 \times 2$ ; crusher gradients of  $b = 0.3$  s/mm<sup>2</sup> and Venc = 10 cm/s along the z-direction. A reference scan (TR = 20 seconds, other parameters identical) was obtained to determine the scaling factor M0 in iVASO images so that absolute CBVa values could be calculated. The total duration of all iVASO-related scans combined was 7 minutes for each patient.

DSC perfusion images were acquired immediately after contrast agent injection with fast-field echo, echo-planar imaging, TR/TE = 1700/40 ms, FOV =  $210 \times 210$  mm, pixel =  $2.3 \times 2.3$  mm, matrix =  $90 \times 90$ , thickness/gap = 6/0 mm, 20 slices, 60 dynamics, flip angle = 75°. Contrast agent (gadodiamide, Omniscan; GE Healthcare, Piscataway, New Jersey) was administered at a dose of 0.2 mmol/kg and a rate of 4.5 mL/s, using a power injector (Spectris Solaris EP; MedRad, Indianola, Pennsylvania) through the antecubital vein, followed by a 20-mL sterile saline flush at the same rate. The total acquisition time of DSC was 1 minute 42 seconds.

### MR Imaging Analysis

All iVASO data were preprocessed using the Statistical Parametric Mapping software package (Version 8; <http://www.fil.ion.ucl.ac.uk/spm/software/spm12>). The iVASO images were analyzed with in-house routines programmed in Matlab (MathWorks, Natick, Massachusetts), which were used for a previously published report.<sup>32</sup> DSC images were processed on an Advantage Workstation using FuncTool (Version 4.6; GE Healthcare) to obtain CBV maps.

Color-coded iVASO-CBVa and DSC-CBV maps were generated, respectively. The region of maximal abnormality of each parameter within the lesion volume (hotspot) was determined via visual inspection. This methodology was demonstrated to provide the most optimal interobserver and intraobserver reproducibility.<sup>33</sup> Four ROIs of about 20 pixels were carefully placed on the hotspots,



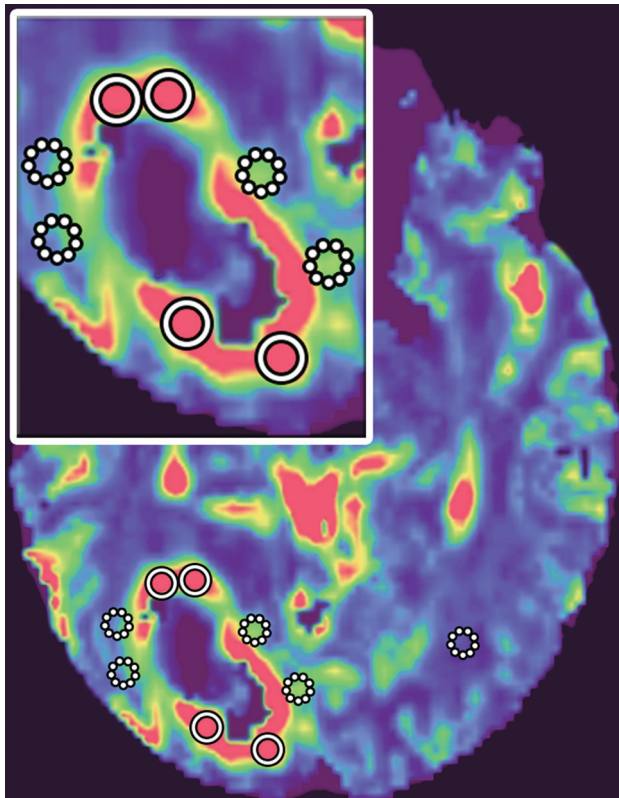

**FIG 1.** ROI placements. Four to six ROIs were drawn in both intratumoral (circle with solid line) and peritumoral (circle with dotted line) regions, and the maximum value was recorded. Also, an ROI in the contralateral white matter (circle with dotted line) was chosen as a reference. The insert is the magnification of lesion area.

respectively, in the intratumoral region and the peritumoral T2-hyperintense region (PTH), to obtain the maximum iVASO-CBVa and CBV of each region. The PTH was defined as the T2-hyperintense region within 1 cm around the enhancing tumor.<sup>13</sup> ROIs were drawn in the contralateral white matter as references for normalization (iVASO-rCBVa and DSC-rCBV) (Fig 1). All ROIs were placed independently by 2 blinded experienced neuroradiologists (X. Li and Y. Wu, with 5 and 12 years of experience, respectively). The measurement results of the 2 radiologists were used to assess the interobserver reliability. The average of the 2 measurement results was used for further statistical analysis.

### Statistical Analysis

Statistical analysis was performed using SPSS Statistics 22.0 (IBM, Armonk, New York). Interobserver reliability of the parameters between the 2 neuroradiologists was assessed by the intraclass correlation coefficient with 95% confidence intervals. Intraclass correlation coefficient values of  $\leq 0.40$ , between 0.41 and 0.60, between 0.61 and 0.80, and  $\geq 0.81$  were interpreted as poor, moderate, good, and excellent reliability, respectively. iVASO-CBVa, rCBVa, and DSC-rCBV in intratumoral and peritumoral regions were correlated with each other by calculating Pearson correlation coefficients. The Shapiro-Wilk test was used to assess the normality of data distribution. Comparisons between the GBM and SBM groups were performed using the Student *t* test or Mann-Whitney *U* test accordingly. Receiver operating

characteristic and area under the curve (AUC) were used to assess the diagnostic value of parameters for discrimination. An area under the receiver operating characteristic curve greater than 0.90 was considered excellent; 0.80–0.90 was considered good; 0.70–0.80 was considered fair; 0.60–0.70 was considered poor; and  $< 0.50$  was considered a failure. The cutoff value was established by maximizing the Youden index (Youden index = sensitivity + specificity – 1). A statistical significance of a *P* value  $< .05$  was used.

### RESULTS

Twenty GBMs (16 men and 4 women, with a mean age of 46.1 years; range, 18–62 years), which included 19 patients without the *isocitrate dehydrogenase 1 (IDH1)* mutation and 1 with the *IDH1* mutation, and 22 SBMs (13 men and 9 women, with a mean age of 56.6 years; range, 44–65 years), which included 18 patients with primary non-small cell lung adenocarcinoma, 2 with breast adenocarcinoma, 1 with prostate cancer, and 1 with hepatocellular carcinoma, finally met all of our inclusion and exclusion criteria. Among them, 2 patients with GBMs and 17 with SBMs were diagnosed on the basis of stereotactic biopsy samples, and the conditions of the others were confirmed by gross total resection.

The interobserver reliability was excellent for iVASO-CBVa in PTH (intraclass correlation coefficient = 0.82) and was good for DSC-rCBV (intraclass correlation coefficient = 0.80) and iVASO-rCBVa (intraclass correlation coefficient = 0.74). In the intratumoral region, all the parameters demonstrated excellent reliability (intraclass correlation coefficient = 0.86~0.89).

The results of correlation analysis are given in On-line Table 2. In the intratumoral region, no substantial correlation was observed between iVASO-CBVa or rCBVa and DSC-rCBV ( $P = .23$  and  $.18$ ), while in the peritumoral region, a mild correlation was observed between iVASO-CBVa or rCBVa and DSC-rCBV ( $P < .001$ ).

Perfusion values are plotted in Fig 2. In intratumoral regions, both iVASO-CBVa and rCBVa were significantly higher in patients with GBM than in those with SBM ( $P = .001$  and  $.005$ , respectively), while DSC-rCBV showed no significant difference between them ( $P = .616$ ). In PTH, DSC-rCBV, iVASO-CBVa, and rCBVa revealed higher values in GBM than in SBM ( $P < .001$ ). Representative cases including iVASO and DSC perfusion MR images are shown in Fig 3.

The results of receiver operating characteristic analysis of each parameter for differentiating GBM and SBM are listed in the Table and plotted in Fig 4. In intratumoral regions, both iVASO-CBVa and rCBVa showed excellent performance, with AUCs of 0.91 and 0.90, a sensitivity of 80% and 70%, and a specificity of 100% and 100%, respectively, which was comparable with that of DSC-rCBV in PTH (AUC, 0.94; sensitivity, 80%; specificity, 100%). In PTH, the AUCs of iVASO-CBVa and rCBVa were 0.83 and 0.72, respectively.

### DISCUSSION

Reliable differentiation between GBM and SBM is of vital clinical importance. Our preliminary study investigated the capacity of



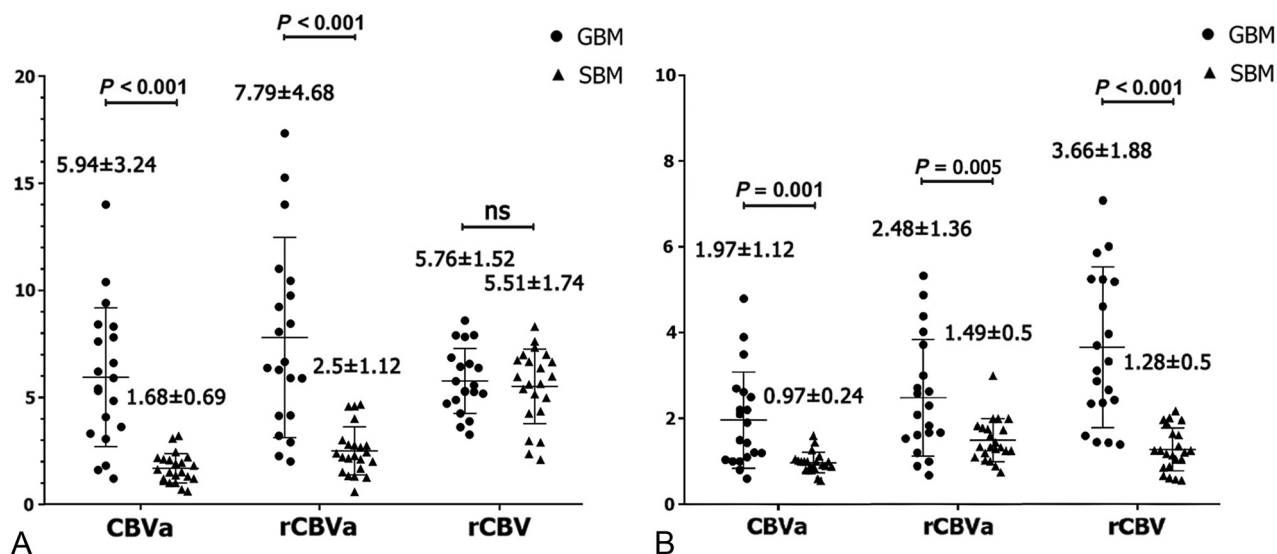

**FIG 2.** iVASO-CBVa, rCBVa, and DSC-rCBV in the intratumoral region (A) and in peritumoral T2-hyperintense region (B) of glioblastoma and single brain metastasis. Data are presented as mean value  $\pm$  SD. Ns indicates not significant.



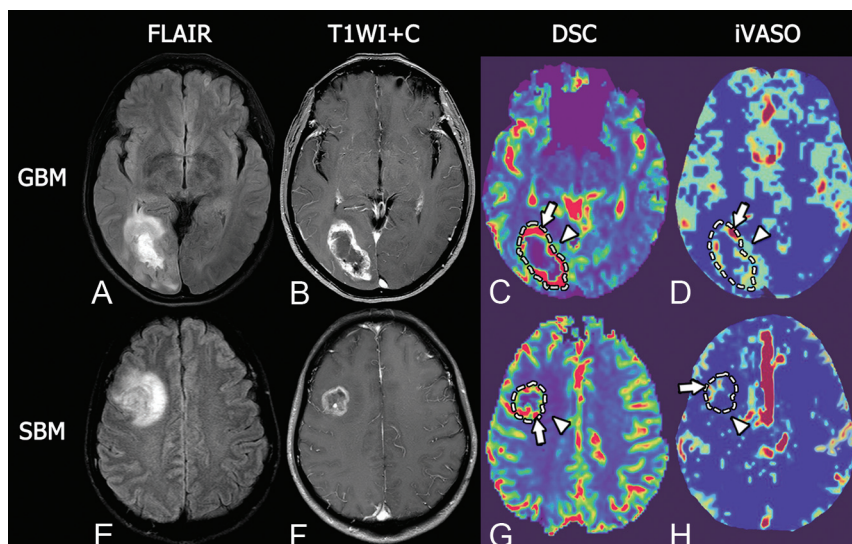

**FIG 3.** Representative MR images of glioblastoma and single brain metastasis. *Upper row*, A GBM in a 51-year-old woman. *Lower row*, SBM in a 46-year-old man. Both GBM and SBM present as hyperintense masses on T2 FLAIR with extensive peritumoral edema (A and E) and show a ring-enhancement pattern on fat-suppressed postcontrast T1WI with prominent necrosis in the tumor center (B and F). In intratumoral regions, GBM shows maximum DSC-rCBV similar to that of SBM (5.29 versus 4.98, arrows in C and G), but higher maximum iVASO-CBVa than SBM (5.90/100 mL versus 1.30/100 mL, arrows in D and H). In the peritumoral region, GBM shows prominently higher DSC-rCBV and iVASO-CBVa than SBM (DSC-rCBV, 3.11 versus 1.25, arrowheads in C and G; iVASO-CBVa, 1.20/100 mL versus 0.55/100 mL, arrowheads in D and H).

iVASO MR imaging to differentiate these 2 types of tumors. The results showed that iVASO-derived CBVa and rCBVa in both intratumoral and peritumoral PTH can accurately discriminate GBM and SBM and that DSC-rCBV was powerful for the discrimination between them only in PTH.

Within PTH, DSC-rCBV can accurately discriminate GBM from SBM according to our study, which was concordant with previous reports.<sup>5,14,15</sup> This finding may be explained by the

obviously different perfusion values in the PTH between these entities. Histopathologically, GBM tends to grow in an invasive manner and extends to the PTH beyond the contrast-enhancing margins.<sup>34-39</sup> On the contrary, SBM tends to grow in an expansile way, leading to no prominent infiltration of tumor cells in the PTH beyond the area of contrast enhancement.<sup>15,35,40</sup> However the definition of the tumor boundary is a common issue of controversy within this field. Researchers have defined the tumoral and peritumoral areas in various ways.<sup>1,13,15,41</sup> For gliomas, the so-called peritumoral regions pathologically consist of benign changes, such as vasogenic edema and inflammatory reaction, as well as infiltration by tumor cells. Besides, the peritumoral edema areas of GBM and metastasis are usually extensive and may include different lobes and even extend to the whole cerebral hemisphere and the contralateral hemisphere. This feature will make drawing the ROI relatively difficult and thus affect the interobserver reliability,<sup>42</sup> as shown

in our present study in which the interobserver reliability of the peritumoral region (0.74~0.82) was lower than that of the intratumoral region (0.86~0.89).

According to most previous studies, the intratumoral region is the mainstream region for measurement.<sup>43,44</sup> The intratumoral perfusion is closely related to tumor biologic characteristics, gene mutation status, therapeutic response, and prognosis.<sup>45-48</sup> Unfortunately, most of these studies have demonstrated that

intratumoral DSC-rCBV was not powerful for differentiating GBM from SBM,<sup>1,6,12-15</sup> as shown in our study. Of note, this finding does not mean that these 2 types of tumors share the same characteristics of microvasculature. Weber et al<sup>13</sup> observed significantly larger microvessel density in GBM than in brain adenocarcinoma metastases. According to the study of Jinnouchi et al,<sup>49</sup> the capillaries of brain metastasis resemble those from the site of the original systemic cancer and thus have no similarity to the normal brain capillaries and completely lack BBB components. On the other hand, GBM is primary brain tumor and has a blood-brain barrier, albeit a heterogeneous, disrupted one.<sup>8,50</sup> Lai et al<sup>51</sup> and Fu et al<sup>52</sup> reported that the degree of intralesional susceptibility signal was significantly higher in GBM than in SBM. Intralesional susceptibility signal reflects the conglomerates of tumor microvasculature, and the degree of intralesional susceptibility signal showed a significant correlation with the value of maximum DSC-rCBV in the same tumor segments.<sup>44,53,54</sup> Furthermore, a few investigators reported significant perfusion

differences between GBM and SBM, using parameters of peak height or percentage signal recovery<sup>35,55,56</sup> or histogram analysis of rCBV.<sup>57</sup>

In the present study, both iVASO-CBVa and rCBVa accurately differentiated GBM from SBM and outperformed DSC-rCBV without leakage correlation via assessment of the intratumoral regions. Interobserver reliability analysis demonstrated poor reliability between iVASO-derived parameters and DSC-rCBV in intratumoral regions. This may be mainly due to the different compartments assessed by iVASO and DSC. iVASO is designed to quantify the blood volume of the arterioles, while DSC quantifies the perfusion of the whole microvasculature.<sup>23,24</sup> Physiologically, arterioles and pial arteries are the most actively regulated blood vessels in the microvasculature.<sup>27,58,59</sup> They control the cerebral perfusion of the whole microvasculature unit through the contraction and relaxation of smooth-muscle and elastic lamina.<sup>60,61</sup> Also, there is evidence that generation of arterioles occurs before capillary growth in angiogenesis.<sup>62</sup> The predominant arterial origin of the iVASO signal was validated in a previous study by measuring the transverse relaxation times ( $T2^*/T2$ ) of iVASO difference signals, which are highly oxygenation-level dependent.<sup>63</sup> Besides, the iVASO signal changes during functional stimulation, such as somatosensory stimulus and forepaw stimulation, preceded the changes in total CBV,<sup>24</sup> which corresponded to animal studies showing earlier changes in arterioles upon neuronal activation.<sup>64,65</sup> Therefore, the ability to measure arteriolar CBV separately from the rest of the microvasculature (capillaries and venous vessels) may furnish information that is not obtainable from total CBV measures (ie, DSC-CBV) and may make the measurement more sensitive in reflecting hemodynamics changes.<sup>31</sup> Notably, the wall of the arterioles is not permeable to magnetically labeled spin protons. Hence, the CBVa value would not be affected by the disrupted blood-brain barrier. In contrast, the measurement of DSC-rCBV is

#### Results of receiver operating characteristic analysis of each parameter

Technique/Parameter	AUC	P Value	Cutoff	Se (%)	Sp (%)
Intratumoral region					
iVASO					
CBVa	0.91	<.001	3.25	80.0	100.0
rCBVa	0.90	<.001	5.28	70.0	100.0
DSC					
rCBV	0.51	.920	3.11	100.0	18.2
Peritumoral region					
iVASO					
CBVa	0.83	<.001	1.03	80.0	77.3
rCBVa	0.72	.014	2.04	55.0	95.5
DSC					
rCBV	0.94	<.001	2.26	80.0	100.0

Note: Se indicates sensitivity; Sp, specificity.



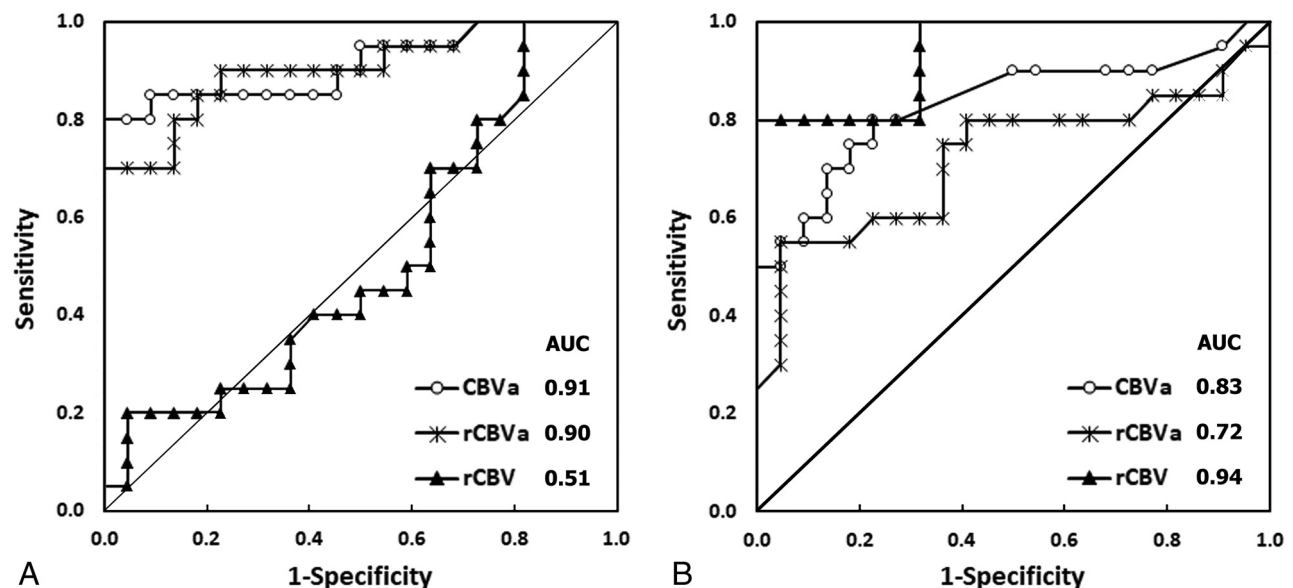

**FIG 4.** Receiver operating characteristic curves of parameters of iVASO and DSC MR imaging in differentiating glioblastoma and solitary brain metastasis. In the intratumoral region (A), both iVASO-CBVa (AUC = 0.91) and rCBVa (AUC = 0.90) show higher AUCs than DSC-rCBV (AUC = 0.51). In the PTH (B), the AUC of DSC-rCBV (0.94) is higher than that of iVASO-CBVa (0.83) or rCBVa (0.72).

remarkably confounded by the disrupted blood-brain barrier. Our results demonstrated significant differences in iVASO-CBVa between GBM and SBM. This finding indicates the difference in the arteriolar compartment between them, which is in line with the results revealed by previous studies.<sup>8,13,49-52</sup>

Most interesting, intratumoral iVASO-CBVa had a diagnostic value approximate to that of iVASO-rCBVa. This finding may suggest that the discrimination between GBM and SBM can be achieved by measuring the perfusion value within the intratumoral region alone, which will enhance the clinical applicability of iVASO, whereas iVASO-CBVa and rCBVa in the PTH showed lower capability than their intratumoral counterparts in distinguishing these 2 groups of tumors. This might be related to the heterogeneity and complexity of the microenvironment in the PTH. Also, according to the theory of iVASO, the measurement of iVASO-CBVa is based on the arterial transit time of gray matter, so it is sensitive to blood flow with a relatively high speed.<sup>23</sup> However, the arterial transit time in white matter is relatively long, which will reduce the sensitivity of iVASO in quantifying perfusion.<sup>24,66,67</sup> In contrast, DSC is designed to mainly quantify the capillary bed, so it will not be affected by the relatively slow blood flow in the white matter regions.<sup>32</sup>

DSC MR imaging, the most widely used perfusion MR imaging technique, was recommended as a routine protocol by the 2018 European Guidelines in brain tumor MR scanning.<sup>11</sup> However, the deposit of exogenous contrast agent of gadolinium is a major issue of public concern.<sup>19-22</sup> Also, logistically, the inconvenience of the bolus injection of contrast agent in children and elderly patients has limited the application of DSC scanning.<sup>32,67</sup> Besides, according to most studies,<sup>1,12</sup> DSC failed to discriminate GBM from SBM via analysis of the intratumoral region, just as shown in our present study. iVASO is a totally noninvasive perfusion technique without the need for exogenous contrast agents. Of note, the actual scan time of iVASO MR imaging is usually several minutes longer than DSC MR imaging. However, one important practical advantage of iVASO is that the perfusion data can be obtained in a flexible manner and can be integrated into a conventional MR imaging examination at any time as long as no contrast agent has been administered.<sup>32,67</sup>

Our study has several limitations. First, the sample size is relatively small. Therefore, a larger cohort study is needed to validate these results in the future. Also, metastases of other different cancer subtypes were not included in our study. Second, we did not use histogram analysis to study the tumor perfusion. Generally, histogram analysis reveals more objective results. However, the additional time-consuming postprocessing involved may lower its clinical practicability. Considering that the hotspot method showed good reliability, we believed that this would not essentially affect our main results. Moreover, we did not apply the leakage-correction analysis method or preload gadolinium-based contrast agent in our DSC protocol to reduce the variance of gadolinium rCBV estimates.<sup>68</sup> However, a recent DSC study applying preload of contrast agent failed to discriminate these 2 groups of tumors in the intratumoral region.<sup>12</sup> Moreover, the complexity of the operation and the consumption of more time, which greatly hinder patient compliance and cause motion artifacts, limit the use of leakage-correction and preload strategy in clinical

practice.<sup>69</sup> In addition, it would be better to perform imaging-pathology correlation analysis. However, because the section thickness (6 mm) of the current iVASO technique is inferior to the requirement for stereotactic biopsy, one-to-one correspondence between the biopsied regions and imaged regions is not possible.

## CONCLUSIONS

This preliminary study demonstrated that iVASO might be useful for discriminating GBM from SBM based on the analysis of either PTH or intratumoral region. Due to its completely noninvasive nature, iVASO might greatly benefit patients with brain tumor in daily clinical practice, especially for elderly populations and those with compromised renal function.

Disclosures: Jay Pillai—UNRELATED: Royalties: Springer Science & Business Media, Elsevier, Comments: royalties for books published.

## REFERENCES

1. Bauer AH, Erly W, Moser FG, et al. **Differentiation of solitary brain metastasis from glioblastoma multiforme: a predictive multiparametric approach using combined MR diffusion and perfusion.** *Neuroradiology* 2015;57:697-703 [CrossRef Medline](#)
2. Soffietti R, Abacioglu U, Baumert B, et al. **Diagnosis and treatment of brain metastases from solid tumors: guidelines from the European Association of Neuro-Oncology (EANO).** *Neuro Oncol* 2017;19:162-74 [CrossRef Medline](#)
3. Ahmed R, Oborski MJ, Hwang M, et al. **Malignant gliomas: current perspectives in diagnosis, treatment, and early response assessment using advanced quantitative imaging methods.** *Cancer Manag Res* 2014;6:149-70 [CrossRef Medline](#)
4. Giese A, Westphal M. **Treatment of malignant glioma: a problem beyond the margins of resection.** *J Cancer Res Clin Oncol* 2001; 127:217-25 [CrossRef Medline](#)
5. Lee EJ, Ahn KJ, Lee EK, et al. **Potential role of advanced MRI techniques for the peritumoral region in differentiating glioblastoma multiforme and solitary metastatic lesions.** *Clin Radiol* 2013;68: e689-97 [CrossRef Medline](#)
6. Server A, Orheim TE, Graff BA, et al. **Diagnostic examination performance by using microvascular leakage, cerebral blood volume, and blood flow derived from 3-T dynamic susceptibility-weighted contrast-enhanced perfusion MR imaging in the differentiation of glioblastoma multiforme and brain metastasis.** *Neuroradiology* 2011;53:319-30 [CrossRef Medline](#)
7. Maluf FC, DeAngelis LM, Raizer JJ, et al. **High-grade gliomas in patients with prior systemic malignancies.** *Cancer* 2002;94:3219-24 [CrossRef Medline](#)
8. Wesseling P, Ruiters DJ, Burger PC. **Angiogenesis in brain tumors; pathobiological and clinical aspects.** *J Neurooncol* 1997;32:253-65 [CrossRef Medline](#)
9. Long DM. **Capillary ultrastructure in human metastatic brain tumors.** *J Neurosurg* 1979;51:53-58 [CrossRef Medline](#)
10. Cha S, Knopp EA, Johnson G, et al. **Intracranial mass lesions: dynamic contrast-enhanced susceptibility-weighted echo-planar perfusion MR imaging.** *Radiology* 2002;223:11-29 [CrossRef Medline](#)
11. Thust SC, Heiland S, Falini A, et al. **Glioma imaging in Europe: a survey of 220 centres and recommendations for best clinical practice.** *Eur Radiol* 2018;28:3306-17 [CrossRef Medline](#)
12. Suh CH, Kim HS, Jung SC, et al. **Perfusion MRI as a diagnostic biomarker for differentiating glioma from brain metastasis: a systematic review and meta-analysis.** *Eur Radiol* 2018;28:3819-31 [CrossRef Medline](#)
13. Weber MA, Zoubaa S, Schlieter M, et al. **Diagnostic performance of spectroscopic and perfusion MRI for distinction of brain tumors.** *Neurology* 2006;66:1899-906 [CrossRef Medline](#)

14. Chiang IC, Kuo YT, Lu CY, et al. **Distinction between high-grade gliomas and solitary metastases using peritumoral 3-T magnetic resonance spectroscopy, diffusion, and perfusion imagings.** *Neuroradiology* 2004;46:619–27 [CrossRef Medline](#)
15. Law M, Cha S, Knopp EA, et al. **High-grade gliomas and solitary metastases: differentiation by using perfusion and proton spectroscopic MR imaging.** *Radiology* 2002;222:715–21 [CrossRef Medline](#)
16. Boxerman JL, Schmainda KM, Weisskoff RM. **Relative cerebral blood volume maps corrected for contrast agent extravasation significantly correlate with glioma tumor grade, whereas uncorrected maps do not.** *AJNR Am J Neuroradiol* 2006;27:859–67 [Medline](#)
17. Sunwoo L, Yun TJ, You SH, et al. **Differentiation of glioblastoma from brain metastasis: qualitative and quantitative analysis using arterial spin labeling MR imaging.** *PLoS One* 2016;11:e0166662 [CrossRef Medline](#)
18. Lemee JM, Clavreul A, Menei P. **Intratumoral heterogeneity in glioblastoma: don't forget the peritumoral brain zone.** *Neuro Oncol* 2015;17:1322–32 [CrossRef Medline](#)
19. Gulani V, Calamante F, Shellock FG, et al; International Society for Magnetic Resonance in Medicine. **Gadolinium deposition in the brain: summary of evidence and recommendations.** *Lancet Neurol* 2017;16:564–70 [CrossRef Medline](#)
20. Kuo PH, Kanal E, Abu-Alfa AK, et al. **Gadolinium-based MR contrast agents and nephrogenic systemic fibrosis.** *Radiology* 2007;242:647–49 [CrossRef Medline](#)
21. Schieda N, Blaichman JJ, Costa AF, et al. **Gadolinium-based contrast agents in kidney disease: a comprehensive review and clinical practice guideline issued by the Canadian Association of Radiologists.** *Can J Kidney Health Dis* 2018;5:2054358118778573 [CrossRef Medline](#)
22. Bjornerud A, Vatnehol SAS, Larsson C, et al. **Signal enhancement of the dentate nucleus at unenhanced MR imaging after very high cumulative doses of the macrocyclic gadolinium-based contrast agent gadobutrol: an observational study.** *Radiology* 2017;285:434–44 [CrossRef Medline](#)
23. Hua J, Liu P, Kim T, et al. **MRI techniques to measure arterial and venous cerebral blood volume.** *Neuroimage* 2019;187:17–31 [CrossRef Medline](#)
24. Hua J, Qin Q, Donahue MJ, et al. **Inflow-based vascular-space-occupancy (iVASO) MRI.** *Magn Reson Med* 2011;66:40–56 [CrossRef Medline](#)
25. Hua J, Qin Q, Pekar JJ, et al. **Measurement of absolute arterial cerebral blood volume in human brain without using a contrast agent.** *NMR Biomed* 2011;24:1313–25 [CrossRef Medline](#)
26. Huber L, Goense J, Kennerley AJ, et al. **Investigation of the neurovascular coupling in positive and negative BOLD responses in human brain at 7 T.** *Neuroimage* 2014;97:349–62 [CrossRef Medline](#)
27. Ito H, Ibaraki M, Kanno I, et al. **Changes in the arterial fraction of human cerebral blood volume during hypercapnia and hypocapnia measured by positron emission tomography.** *J Cereb Blood Flow Metab* 2005;25:852–57 [CrossRef Medline](#)
28. van Zijl PC, Eleff SM, Ulatowski JA, et al. **Quantitative assessment of blood flow, blood volume and blood oxygenation effects in functional magnetic resonance imaging.** *Nat Med* 1998;4:159–67 [CrossRef Medline](#)
29. Hua J, Unschuld PG, Margolis RL, et al. **Elevated arteriolar cerebral blood volume in prodromal Huntington's disease.** *Mov Disord* 2014;29:396–401 [CrossRef Medline](#)
30. Hua JL, Blair NIS. **Abnormal grey matter arteriolar cerebral blood volume and its association with the presence of E4 allele of the apolipoprotein E (APOE) gene in elderly subjects at risk for Alzheimer's disease.** In: *Proceedings of the Scientific Meeting and Exhibition of the International Society for Magnetic Resonance in Medicine*, May 7–13, 2016. Singapore; 4030
31. Hua J, Brandt AS, Lee S, et al. **Abnormal grey matter arteriolar cerebral blood volume in schizophrenia measured with 3D inflow-based vascular-space-occupancy MRI at 7T.** *Schizophr Bull* 2017;43:620–32 [CrossRef Medline](#)
32. Wu Y, Agarwal S, Jones CK, et al. **Measurement of arteriolar blood volume in brain tumors using MRI without exogenous contrast agent administration at 7T.** *J Magn Reson Imaging* 2016;44:1244–55 [CrossRef Medline](#)
33. Wetzel SG, Cha S, Johnson G, et al. **Relative cerebral blood volume measurements in intracranial mass lesions: interobserver and intraobserver reproducibility study.** *Radiology* 2002;224:797–803 [CrossRef Medline](#)
34. Ricci R, Bacci A, Tugnoli V, et al. **Metabolic findings on 3T 1H-MR spectroscopy in peritumoral brain edema.** *AJNR Am J Neuroradiol* 2007;28:1287–91 [CrossRef Medline](#)
35. Cha S, Lupo JM, Chen MH, et al. **Differentiation of glioblastoma multiforme and single brain metastasis by peak height and percentage of signal intensity recovery derived from dynamic susceptibility-weighted contrast-enhanced perfusion MR imaging.** *AJNR Am J Neuroradiol* 2007;28:1078–84 [CrossRef Medline](#)
36. Cha S. **Perfusion MR imaging of brain tumors.** *Top Magn Reson Imaging* 2004;15:279–89 [CrossRef Medline](#)
37. Bertossi M, Virgintino D, Maiorano E, et al. **Ultrastructural and morphometric investigation of human brain capillaries in normal and peritumoral tissues.** *Ultrastruct Pathol* 1997;21:41–49 [CrossRef Medline](#)
38. Kelly PJ, Dumas-Duport C, Scheithauer BW, et al. **Stereotactic histologic correlations of computed tomography- and magnetic resonance imaging-defined abnormalities in patients with glial neoplasms.** *Mayo Clin Proc* 1987;62:450–59 [CrossRef Medline](#)
39. Dumas-Duport C, Monsaigneon V, Blond S, et al. **Serial stereotactic biopsies and CT scan in gliomas: correlative study in 100 astrocytomas, oligo-astrocytomas and oligodendrocytomas.** *J Neurooncol* 1987;4:317–28 [CrossRef Medline](#)
40. Server A, Josefsen R, Kulle B, et al. **Proton magnetic resonance spectroscopy in the distinction of high-grade cerebral gliomas from single metastatic brain tumors.** *Acta Radiol* 2010;51:316–25 [CrossRef Medline](#)
41. Halshtok NO, Sadetzki S, Chetrit A, et al. **Perfusion-weighted imaging of peritumoral edema can aid in the differential diagnosis of glioblastoma multiforme versus brain metastasis.** *Isr Med Assoc J* 2013;15:103–05 [Medline](#)
42. Oei MTH, Meijer FJA, Mordang JJ, et al. **Observer variability of reference tissue selection for relative cerebral blood volume measurements in glioma patients.** *Eur Radiol* 2018;28:3902–11 [CrossRef Medline](#)
43. Usinskiene J, Ulyte A, Bjornerud A, et al. **Optimal differentiation of high- and low-grade glioma and metastasis: a meta-analysis of perfusion, diffusion, and spectroscopy metrics.** *Neuroradiology* 2016;58:339–50 [CrossRef Medline](#)
44. Park MJ, Kim HS, Jahng GH, et al. **Semiquantitative assessment of intratumoral susceptibility signals using non-contrast-enhanced high-field high-resolution susceptibility-weighted imaging in patients with gliomas: comparison with MR perfusion imaging.** *AJNR Am J Neuroradiol* 2009;30:1402–08 [CrossRef Medline](#)
45. Hu LS, Ning S, Eschbacher JM, et al. **Radiogenomics to characterize regional genetic heterogeneity in glioblastoma.** *Neuro Oncol* 2017;19:128–37 [CrossRef Medline](#)
46. Nguyen TB, Cron GO, Bezzina K, et al. **Correlation of tumor immunohistochemistry with dynamic contrast-enhanced and DSC-MRI parameters in patients with gliomas.** *AJNR Am J Neuroradiol* 2016;37:2217–23 [CrossRef Medline](#)
47. Meyer M, Reimand J, Lan X, et al. **Single cell-derived clonal analysis of human glioblastoma links functional and genomic heterogeneity.** *Proc Natl Acad Sci USA* 2015;112:851–56 [CrossRef Medline](#)
48. Stieber D, Golebiewska A, Evers L, et al. **Glioblastomas are composed of genetically divergent clones with distinct tumorigenic potential and variable stem cell-associated phenotypes.** *Acta Neuropathol* 2014;127:203–19 [CrossRef Medline](#)
49. Jinnouchi T, Shibata S, Fukushima M, et al. **Ultrastructure of capillary permeability in human brain tumor, Part 6: metastatic brain**



- tumor with brain edema [in Japanese]. *No Shinkei Geka* 1988;16(5 Suppl):563–68 [Medline](#)
50. Sarkaria JN, Hu LS, Parney IF, et al. **Is the blood-brain barrier really disrupted in all glioblastomas? A critical assessment of existing clinical data.** *Neuro Oncol* 2018;20:184–91 [CrossRef Medline](#)
  51. Lai PH, Chung HW, Chang HC, et al. **Susceptibility-weighted imaging provides complementary value to diffusion-weighted imaging in the differentiation between pyogenic brain abscesses, necrotic glioblastomas, and necrotic metastatic brain tumors.** *Eur J Radiol* 2019;117:56–61 [CrossRef Medline](#)
  52. Fu JH, Chuang TC, Chung HW, et al. **Discriminating pyogenic brain abscesses, necrotic glioblastomas, and necrotic metastatic brain tumors by means of susceptibility-weighted imaging.** *Eur Radiol* 2015;25:1413–20 [CrossRef Medline](#)
  53. Pinker K, Noebauer-Huhmann IM, Stavrou I, et al. **High-resolution contrast-enhanced, susceptibility-weighted MR imaging at 3T in patients with brain tumors: correlation with positron-emission tomography and histopathologic findings.** *AJNR Am J Neuroradiol* 2007;28:1280–86 [CrossRef Medline](#)
  54. Park SM, Kim HS, Jahng GH, et al. **Combination of high-resolution susceptibility-weighted imaging and the apparent diffusion coefficient: added value to brain tumour imaging and clinical feasibility of non-contrast MRI at 3 T.** *Br J Radiol* 2010;83:466–75 [CrossRef Medline](#)
  55. Mouthuy N, Cosnard G, Abarca-Quinones J, et al. **Multiparametric magnetic resonance imaging to differentiate high-grade gliomas and brain metastases.** *J Neuroradiol* 2012;39:301–07 [CrossRef Medline](#)
  56. Vallée A, Guillevin C, Wager M, et al. **Added value of spectroscopy to perfusion MRI in the differential diagnostic performance of common malignant brain tumors.** *AJNR Am J Neuroradiol* 2018;39:1423–31 [CrossRef Medline](#)
  57. Ma JH, Kim HS, Rim NJ, et al. **Differentiation among glioblastoma multiforme, solitary metastatic tumor, and lymphoma using whole-tumor histogram analysis of the normalized cerebral blood volume in enhancing and perienhancing lesions.** *AJNR Am J Neuroradiol* 2010;31:1699–706 [CrossRef Medline](#)
  58. Iadecola C, Nedergaard M. **Glial regulation of the cerebral microvasculature.** *Nat Neurosci* 2007;10:1369–76 [CrossRef Medline](#)
  59. Kim T, Hendrich KS, Masamoto K, et al. **Arterial versus total blood volume changes during neural activity-induced cerebral blood flow change: implication for BOLD fMRI.** *J Cereb Blood Flow Metab* 2007;27:1235–47 [CrossRef Medline](#)
  60. Gitiaux C, Kostallari E, Lafuste P, et al. **Whole microvascular unit deletions in dermatomyositis.** *Ann Rheum Dis* 2013;72:445–52 [CrossRef Medline](#)
  61. Shen Z, Lu Z, Chhatbar PY, et al. **An artery-specific fluorescent dye for studying neurovascular coupling.** *Nat Methods* 2012;9:273–76 [CrossRef Medline](#)
  62. Hansen-Smith F, Egginton S, Zhou AL, et al. **Growth of arterioles precedes that of capillaries in stretch-induced angiogenesis in skeletal muscle.** *Microvasc Res* 2001;62:1–14 [CrossRef Medline](#)
  63. Zhao JM, Clingman CS, Narvainen MJ, et al. **Oxygenation and hematocrit dependence of transverse relaxation rates of blood at 3T.** *Magn Reson Med* 2007;58:592–97 [CrossRef Medline](#)
  64. Vanzetta I, Hildesheim R, Grinvald A. **Compartment-resolved imaging of activity-dependent dynamics of cortical blood volume and oximetry.** *J Neurosci* 2005;25:2233–44 [CrossRef](#)
  65. Hillman EM, Devor A, Bouchard MB, et al. **Depth-resolved optical imaging and microscopy of vascular compartment dynamics during somatosensory stimulation.** *Neuroimage* 2007;35:89–104 [CrossRef Medline](#)
  66. Gunther M, Bock M, Schad LR. **Arterial spin-labeling in combination with a look-locker sampling strategy: inflow turbo-sampling EPI-FAIR (ITS-FAIR).** *Magn Reson Med* 2001;46:974–84 [CrossRef Medline](#)
  67. Warmuth C, Gunther M, Zimmer C. **Quantification of blood flow in brain tumors: comparison of arterial spin labeling and dynamic susceptibility-weighted contrast-enhanced MR imaging.** *Radiology* 2003;228:523–32 [CrossRef Medline](#)
  68. Boxerman JL, Prah DE, Paulson ES, et al. **The role of preload and leakage correction in gadolinium-based cerebral blood volume estimation determined by comparison with MION as a criterion standard.** *AJNR Am J Neuroradiol* 2012;33:1081–87 [CrossRef Medline](#)
  69. Welker K, Boxerman J, Kalnin A, et al; American Society of Functional Neuroradiology MR Perfusion Standards and Practice Subcommittee of the ASFNRClinical Practice Committee. **ASFNRC recommendations for clinical performance of MR dynamic susceptibility contrast perfusion imaging of the brain.** *AJNR Am J Neuroradiol* 2015;36:E41–51 [CrossRef Medline](#)