

Are your **MRI contrast agents** cost-effective?

Learn more about generic **Gadolinium-Based Contrast Agents**.



**FRESENIUS  
KABI**

caring for life

# AJNR

## **More on Exploiting the T1 Shinythrough and T2\* Effects Using Multiecho Susceptibility-Weighted Imaging**

C.C.-T. Hsu, L. Du, D. Luong, S. Suthiphosuwon, A. Bharatha, T. Krings, E.M Haacke and A.G Osborn

This information is current as of April 19, 2024.

*AJNR Am J Neuroradiol* 2021, 42 (9) E62-E63

doi: <https://doi.org/10.3174/ajnr.A7175>

<http://www.ajnr.org/content/42/9/E62>

## More on Exploiting the T1 Shinethrough and T2\* Effects Using Multiecho Susceptibility-Weighted Imaging

We appreciated the response by Fonseca et al<sup>1</sup> to our article “Tumefactive Primary Central Nervous System Vasculitis: Imaging Findings of a Rare and Underrecognized Neuroinflammatory Disease”<sup>2</sup> on the importance of the “T1 shinethrough effect” on gadolinium-enhanced SWI (Gd-SWI).<sup>3</sup> Gd-SWI has been adopted in neuroimaging protocols for imaging of various CNS pathologies, such as primary brain tumor, brain metastasis, and demyelination.<sup>3</sup> Although SWI is extremely sensitive to paramagnetic substances such as venous blood, microbleeds, and brain iron, its signal intensity is not only dependent on the T2\* susceptibility effect but also the T1-relaxivity effect. When this predominates through the T2\* and phase effects, the “T1 shinethrough” phenomenon occurs.<sup>3</sup> Fonseca et al<sup>1</sup> emphasized acquiring Gd-SWI to exploit the T1-shinethrough effect, producing comparable imaging quality to post-gadolinium-enhanced T1WI (Gd-T1WI), which can show small enhancing intraparenchymal vessels in tumefactive primary CNS vasculitis.

We have been adopting the use of multiecho SWI sequences at our institution (Gold Coast University Hospital, Queensland, Australia) to further enhance the “T1 shinethrough” phenomenon by altering the scanning parameters. SWI data can be acquired as multiecho sequences.<sup>4,5</sup> Fine-tuning the TE can modify the image contrast weighting. Recently, multiecho SWI has been studied to provide multiple contrasts for imaging of both arteries and veins from the first and second echoes, respectively.<sup>4,5</sup> The first echo provides a time-of-flight inflow effect and some mild T1 weighting, even for intermediate flip angles near the Ernst angle of gray and white matter.<sup>4,5</sup> Therefore, a shorter TE of 10 ms can favor T1 shinethrough while a longer TE of 20 ms produces a stronger T2\* effect, as used in a conventional single-echo SWI (Figure). Dual-echo SWI does not require an increase in scan time as both echoes are acquired simultaneously, which eliminates motion artifacts or misregistration between different TE images.<sup>4,5</sup> Multiple articles have promoted the use of fully flow-compensated dual-echo SWI in a rapid, multicontrast approach that can also be used to quantify spin density and T1, which also has the potential to evaluate local changes in T1 as the source of contrast.<sup>4,5</sup>



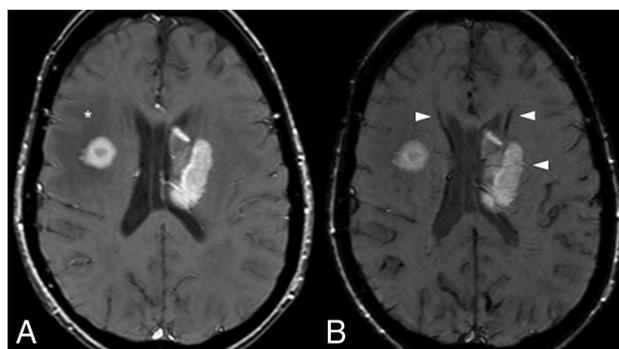

**FIGURE.** Dual-echo Gd-SWI of a 71-year-old man with primary CNS lymphoma showing periventricular enhancing masses. The shorter echo Gd-SWI (A) produced an image with greater T1-weighting demonstrating homogenous enhancement of the periventricular masses. The enhancing area has a signal-to-noise ratio of 108:1. Perilesional brain edema in the right centrum semiovale is also clearly depicted (*asterisks*). Conversely, the longer echo Gd-SWI (B) also highlights the periventricular enhancing masses, but with a lower signal-to-noise ratio of 53:1, compared with the shorter echo SWI. However, the longer echo Gd-SWI (B) has greater T2\* weighting and reveals the draining medullary veins (*arrowheads*). Note that the area of brain vasogenic edema (*asterisks*) seen on shorter echo Gd-SWI (A) is not visible in the longer echo Gd-SWI (B) because the background brain tissue loses the signal faster than the tissue with edema, so it appears isointense. Dual-echo Gd-SWI parameters were: TE 1 = 10 ms and TE 2 = 22 ms, TR = 29 ms, flip angle = 15°, in-plane resolution = 0.9 × 0.9 mm, and a section thickness of 2.5 mm. The data were collected from a 3T MR imaging scanner (Siemens 3.0T Skyra, Erlangen, Germany).

In summary, multiecho Gd-SWI can produce images with different contrast weighting through a single image sequence acquisition, which can be advantageous in the characterization of various CNS pathologies.

### REFERENCES

1. Fonseca AP, do Carmo RL, Pacheco FT, et al. Primary angitis of the CNS with unremarkable vessel wall MR imaging: how the “T1 shinethrough” effect on SWI adds to the detection of gadolinium enhancement of small intraparenchymal brain vessels. *AJNR Am J Neuroradiol* 2021;42:E24–26 CrossRef Medline

<http://dx.doi.org/10.3174/ajnr.A7175>

2. Suthiphosuwana S, Bharatha A, Hsu CC, et al. **Tumefactive primary central nervous system vasculitis: imaging findings of a rare and under-recognized neuroinflammatory disease.** *AJNR Am J Neuroradiol* 2020;41:2075–81 CrossRef Medline
3. Hsu CC, Haacke EM, Heyn CC, et al. **The T1 shine through effect on susceptibility weighted imaging: an under recognized phenomenon.** *Neuroradiology* 2018;60:235–37 CrossRef Medline
4. Wu D, Liu S, Buch S, et al. **A fully flow-compensated multiecho susceptibility-weighted imaging sequence: The effects of acceleration and background field on flow compensation.** *Magn Reson Med* 2016;76:478–89 CrossRef Medline
5. Chen Y, Liu S, Wang Y, et al. **Strategically acquired gradient echo (STAGE) imaging, Part I: creating enhanced T1 contrast and standardized susceptibility weighted imaging and quantitative susceptibility mapping.** *Magn Reson Imaging* 2018;46:130–39 CrossRef Medline

  **C.C.-T. Hsu**

  **L. Du**

  **D. Luong**

Division of Neuroradiology, Department of Medical Imaging  
Gold Coast University Hospital  
Southport, Queensland, Australia

  **S. Suthiphosuwana**

Division of Neuroradiology, Department of Medical Imaging  
St Michael's Hospital  
Toronto, Ontario, Canada

  **A. Bharatha**

Division of Neuroradiology, Department of Medical Imaging and Division  
Neurosurgery, Department of Surgery  
St. Michael's Hospital  
Toronto, Ontario, Canada

  **T. Krings**

Division of Neuroradiology, Department of Medical Imaging  
Toronto Western Hospital  
Toronto, Ontario, Canada

  **E.M Haacke**

Department of Radiology  
Wayne State University  
Detroit, Michigan

  **A.G Osborn**

Departments of Pathology and Radiology and Imaging Sciences  
University of Utah  
Salt Lake City, Utah