Are your MRI contrast agents cost-effective? Learn more about generic Gadolinium-Based Contrast Agents.





Lateral Pterygoid Muscle Rhabdomyolysis

V. Jain, A.N. Ellingson and W.R.K. Smoker

AJNR Am J Neuroradiol published online 26 September 2007

http://www.ajnr.org/content/early/2007/09/26/ajnr.A0730.cit ation

This information is current as of April 19, 2024.

CASE REPORT

Lateral Pterygoid Muscle Rhabdomyolysis

V. Jain A.N. Ellingson W.R.K. Smoker

SUMMARY: We report a case of rhabdomyolysis due to acetaminophen overdose involving the lateral pterygoid muscles bilaterally, in addition to the other muscles of the abdomen and pelvis. To the best of our knowledge, involvement of the head and neck muscles by rhabdomyolysis has not been reported previously. The isolated involvement of the lateral pterygoid muscles may be due to the presence of the surrounding pterygoid venous plexus. It is important to be aware of the imaging characteristics of rhabdomyolysis and to consider the possibility of involvement of head and neck muscles to aid in early diagnosis and avoid misinterpretation of the imaging findings.

habdomyolysis is defined as disintegration of skeletal muscles that causes myoglobinuria, raised creatine kinase (CK), and renal failure in severe cases. CT scans initially show rhabdomyolysis as areas of low attenuation within affected muscles, which may become hyperattenuated in later stages and ultimately normalize, with or without subsequent atrophy.^{2,3} MR imaging shows hyperintensity on T2-weighted images with avid contrast enhancement on postgadolinium T1-weighted images and may demonstrate T1 hyperintensity later in the course of the disease in some patients.⁴ An extensive search of the literature revealed the findings of rhabdomyolysis described in relation to the pelvic and lower extremity muscles but, to the best of our knowledge, this is the first reported case of rhabdomyolysis affecting the head and neck muscles. The lateral pterygoid muscles were selectively involved among the muscles of mastication. We propose that the intimate association of the lateral pterygoid muscles to the pterygoid venous plexus may be the cause of isolated involvement of these muscles.

Case Report

A 28-year-old man with long-standing psychiatric problems and suicidal ideation presented to the emergency department after a suicide attempt by ingestion of a large dose of acetaminophen. Initial clinical and laboratory examination were significant for fulminant hepatic failure, acute renal failure, hypotension, respiratory distress, raised CK, metabolic acidosis, hyperkalemia, hypocalcemia, and coagulopathy. His acetaminophen level on admission was 303 μ g/mL (critical value, >40 μ g/mL). The CK increased from 20-306 U/L (reference, 40-200 U/L) on hospital day 1 to 245-595 U/L on day 2. The renal failure was managed by hemodialysis, and liver transplant was performed on hospital day 3.

A noncontrast CT scan of the brain was performed on hospital day 2 to rule out cerebral edema. The brain was normal but, in retrospect, the study showed lateral pterygoid muscle hypoattenuation bilaterally (Fig 1A). An MR examination of brain was performed on hospital day 16 for suspected stroke. The study was negative for stroke but showed T2 prolongation and homogenous contrast enhancement in the lateral pterygoid muscles bilaterally (Fig 1B-D). Another MR to rule out stroke on day 26 revealed similar findings, though the lateral pterygoid muscles, which were previously isointense, now demonstrated hyperintensity on precontrast T1-weighted images (Fig 2A, -B).

A CT scan of abdomen and pelvis was performed on day 18 to evaluate for a postoperative fluid collection. The study revealed an

Received May 16, 2007; accepted May 24.

From the Department of Radiology, University of Iowa Hospitals and Clinics, Iowa City, Ia. Please address correspondence to Wendy R.K. Smoker, Department of Radiology, Division of Neuroradiology, University of Iowa Hospitals and Clinics, 0453-G-JCP, 200 Hawkins Dr, Iowa City, IA 52242; e-mail wendy-smoker@uiowa.edu

DOI 10.3174/ajnr.A0730

intra-abdominal fluid collection and subtle hyperattenuation in bilateral intercostal, gluteus, and ilio-psoas, as well as other muscles of the abdomen and pelvis. A CT scan on day 26 revealed more prominent hyperattenuation in the affected muscles (Fig 3A). This hyperattenuation in various muscle groups gradually diminished and finally resolved without any significant muscle atrophy on a follow-up CT scan done on hospital day 44 (Fig 3B).

Discussion

Rhabdomyolysis is defined as disintegration of striated muscles, which results in the release of muscle cell constituents into the extracellular fluid and the circulation. It causes myoglobinuria, raised serum CK, lactate dehydrogenase, and other metabolic derangements. Rhabdomyolysis is a common disorder. Its causes can be divided into physical (trauma and compression, strenuous exercise of muscles, and hyperthermia) and nonphysical (metabolic myopathies, drugs, toxins, infections, electrolyte abnormalities, endocrine disorders, polymyositis, and dermatomyositis) categories.¹

Patients with rhabdomyolysis may be relatively asymptomatic with mild elevation in CK levels, or the condition can be life threatening, associated with extreme elevation in CK, electrolyte imbalance, acute renal failure, and disseminated intravascular coagulation.⁵ The most sensitive laboratory finding is an elevated CK level. In the absence of myocardial or brain infarction, CK more than 5000 U/L indicates serious muscle injury. Approximately 10%-50% of patients with rhabdomyolysis develop acute renal failure.¹

On CT, rhabdomyolysis initially manifests as low-attenuation areas within muscles, due to edema. The literature suggests that, in some patients, intramuscular calcium deposition occurs in later stages, observed as high attenuation within muscles.² Russ and Dillingham² reported that CT showed high-attenuation areas in affected muscles at some point in time in 4 of 8 patients. The affected muscles were initially swollen, then calcified, and finally shrank, whereas calcification disappeared. Our patient showed similar findings with hypoattenuation in the lateral pterygoid muscles bilaterally on a CT scan performed on day 2. CT scans of the abdomen and pelvis performed on days 18 and 26 showed hyperattenuation in the intercostal, gluteus, ilio-psoas, and other pelvic muscles bilaterally that eventually resolved on the follow-up CT scan performed on day 44. Nakahara et al³ also published a case of rhabdomyolysis involving abdominal and pelvic muscles that displayed a similar sequence of CT findings.

MR imaging has also been reported to be useful in the diagnosis of rhabdomyolysis. Zagoria et al⁶ reported hyperintensity in the affected muscles on T2-weighted images in 2 cases of rhabdomyolysis. Shintani and Shiigai⁷ also described T2 prolongation in affected muscles in 4 patients with rhabdomyolysis of various

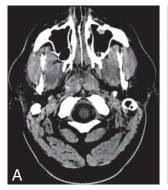

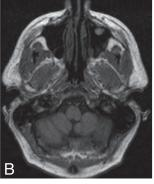

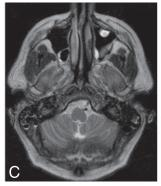

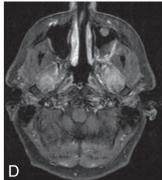

Fig 1. CT (day 1) and MR (day 16) of the brain. A, CT shows enlargement and hypoattenuation in the lateral pterygoid muscles bilaterally. B-D, MR images show that the muscles are isointense on the T1-weighted image (B), hyperintense on the T2-weighted image (C), and enhanced on the postcontrast fat-suppressed T1-weighted image (D).

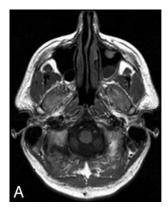

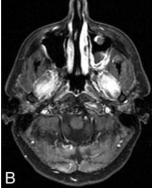

Fig 2. MR study performed on day 26 shows hyperintensity on the T1-weighted image (*A*) and homogenous contrast enhancement on the postcontrast fat-suppressed T1-weighted image (*B*). T2 prolongation was also noted (data not shown).

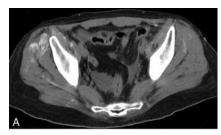

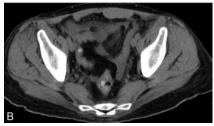

Fig 3. CT image of the pelvis done on day 26 (A) shows hyperattenuation in multiple muscles, which eventually resolved on the CT scan done on day 44 (B).

etiologies. The hyperintense signal intensity disappeared by 17–46 days. Kakuda et al⁴ described contrast enhancement in muscles showing abnormal increased signal intensity on T2-weighted images in a case of rhabdomyolysis. Similar findings were seen in our patient. However, T1 signal hyperintensity was also seen in the later stage of the disease. The lateral pterygoid muscles appeared bright on unenhanced T1-weighted images on the second MR study performed on day 26, though they were isointense on the first MR examination on day 16. This has not

been described previously and may be due to calcium deposition or coagulative necrosis. The selective involvement of the lateral pterygoid muscles among the muscles of mastication may be due to the prominent pterygoid venous plexus that surrounds each muscle. It is interesting to note the affected abdominal and pelvic muscles in our patient showed changes from subtle to prominent hyperattenuation on CT scans in a similar time course. This finding has been reported on CT in many cases and has been postulated secondary to calcium deposition. ^{2,3}

CT and MR findings of rhabdomyolysis are nonspecific and may be secondary to edema and/or inflammation. Similar findings have been reported in polymyositis, dermatomyositis, mild injuries, infections, myositis, radiation therapy, acute denervation, compartment syndrome, early myositis ossificans, and sickle cell crisis.^{2,3,8}

In general, it may be reasonable to consider that patients with acute rhabdomyolysis undergo imaging studies if they have symptoms suggesting a compartment syndrome or if their disease is sufficiently extensive as to cause devastating renal damage. Later, in the chronic stage, imaging studies are useful for supporting the diagnosis, evaluating the extent of the pathology, and guiding muscle biopsies. It is suggested that CT or MR studies should be performed in patients with acute renal failure of unknown etiology.

It is important that radiologists be familiar with the imaging findings of the various stages of rhabdomyolysis. Although it is more common to involve muscles of the pelvis and lower extremities, rhabdomyolysis may potentially affect any muscles, including those of the head and neck, as reported here.

References

- Huerta-Alardin AL, Varon J, Marik PE. Bench-to-bedside review: rhabdomyolysis—an overview for clinicians. Critical Care 2005:9:158–69
- Russ PD, Dillingham M. Demonstration of CT hyperdensity in patients with acute renal failure associated with rhabdomyolysis. J Comput Assist Tomogr 1991;15:458–63
- 3. Nakahara K, Tanaka H, Masutani K, et al. The value of computed tomography and magnetic resonance imaging to diagnose rhabdomyolysis in acute renal failure. Nephrol Dial Transplant 1999;14:1564–67
- Kakuda W, Naritomi H, Miyashita K, et al. Rhabdomyolysis lesions showing magnetic resonance contrast enhancement. J Neuroimaging 1999;9:182–84
- Singh D, Chander V, Chopra K. Rhabdomyolysis. Methods Find Exp Clin Pharmacol 2005;27:39–48
- Zagoria RJ, Karstaedt N, Koubek TD. MR imaging of rhabdomyolysis. J Comput Assist Tomogr 1986;10:268–70
- Shintani S, Shiigai T. Repeat MRI in acute rhabdomyolysis correlation with clinicopathological findings. J Comput Assist Tomogr 1993;17:786–91
- May DA, Disler DG, Jones EA, et al. Abnormal signal intensity in skeletal muscles at MR imaging: patterns, pearls, and pitfalls. RadioGraphics 2000;20: \$295-\$315