

Are your **MRI contrast agents** cost-effective?

Learn more about generic **Gadolinium-Based Contrast Agents**.



AJNR

Apparent Diffusion Coefficient Values of Middle Ear Cholesteatoma Differ from Abscess and Cholesteatoma Admixed Infection

S. Thariat, S. Riehm, S. Kremer, E. Martin and F. Veillon

This information is current as of April 19, 2024.

AJNR Am J Neuroradiol published online 26 February 2009
<http://www.ajnr.org/content/early/2009/02/26/ajnr.A1473.citation>

Apparent Diffusion Coefficient Values of Middle Ear Cholesteatoma Differ from Abscess and Cholesteatoma Admixed Infection

TECHNICAL NOTE

S. Thiriat
S. Riehm
S. Kremer
E. Martin
F. Veillon

SUMMARY: A retrospective study was conducted on a cohort of 15 patients who underwent surgery because cholesteatoma or abscess was suspected. All patients had MR imaging prior to surgery with diffusion-weighted images (DWI) from which the apparent diffusion coefficient (ADC) value was calculated. Using this technique, we were able to determine 3 distinct ADC value ranges corresponding to the 3 groups of lesions found at surgery (pure cholesteatoma, cholesteatoma with infection, and abscess or infection). This needs to be confirmed by further studies with a wider range of patients.

Cholesteatoma is a locally aggressive middle ear lesion consisting of squamous cells with desquamated debris that requires surgical treatment. Some may be superinfected. These processes may be difficult to distinguish from pure abscess on conventional imaging.

Currently, the most effective method for imaging cholesteatoma is CT, with MR imaging reserved for difficult cases such as the detection of recurrence. The MR examination should include T1-weighted, T1 postgadolinium contrast, T2-weighted, and diffusion-weighted/apparent diffusion coefficient (ADC) sequences. Cholesteatoma typically shows intermediate T1 signal intensity without significant enhancement after 30 to 45 minutes and hyperintense signal intensity on T2-weighted and diffusion-weighted (DW) images.¹⁻⁵

Cholesteatoma shows increased DW signal intensity for the same reason as a brain epidermoid cyst, another lesion containing epidermoid cells, as previously reported in the literature.⁵ Although restricted diffusion does contribute to increased DW signal intensity, the increased signal intensity predominantly results from the effects of T2 shingthrough.⁶⁻⁹ Annet et al⁷ found that the mean ADC value was approximately 1.070×10^{-3} mm²/s (range, $1.280-0.807 \times 10^{-3}$ mm²/s).⁷

A brain abscess also shows increased DW signal intensity; however, this is primarily caused by restricted diffusion from the increased viscosity of the fluid inside.¹⁰⁻¹¹ Chang et al¹¹ demonstrated that the mean ADC value in an abscess was 0.650×10^{-6} mm²/s.

From these differences, it can be inferred that the ADC value could be used to help differentiate epidermoid lesions from abscess. The aim of our study was to evaluate whether ADC values could be measured to show a pattern that could differentiate cholesteatoma from abscess and cholesteatoma with infection.

Materials and Methods

Patients

We conducted a retrospective cohort study on 15 patients (7 male and 8 female; age range, 6-72 years; mean, 36.7 years), who underwent MR imaging showing findings of either cholesteatoma or abscess before surgery from January 2007 to August 2008.

We divided this cohort into 3 different groups corresponding to the surgical findings: the first group had pure cholesteatoma, the second had a mixed-pattern lesion of cholesteatoma associated with infection, and a third group showed abscess and infection.

For each surgical group, we retrospectively measured the ADC value as found on the MR imaging study performed before surgery (Table 1).

Imaging Technique

We performed the MR imaging study on a 1.5T MR unit (1.5T Avanto; Siemens, Erlangen, Germany). All patients were evaluated with the following protocol:

T1 axial spin-echo fat saturated (17 slides; matrix, 384×384 ; voxel size, $0.6 \times 0.6 \times 1.5$ mm; TR, 719 ms; TE, 13 ms; 2 averages).

T2 axial spin-echo (25 slides; matrix, 256×256 ; voxel size, $0.9 \times 0.9 \times 4$ mm; TR, 4490 ms; TE, 100 ms; 1 average).

High-resolution T2 axial (gradient-echo, 64 slides; matrix, 320×384 ; voxel size, $0.5 \times 0.5 \times 0.4$ mm; TR, 11.6 ms; TE, 5.8 ms).

DW acquisition axial and coronal (20 slides; TR, 4000 ms; TE, 107 ms; matrix, 128×128 ; voxel size, $1.5 \times 1.5 \times 3$ mm; $b = 0$ and $b = 1000$ s/mm²; 5 averages). ADC cartography was systematically done with use of these acquisition parameters.

Half-Fourier acquired single-shot turbo spin-echo diffusion-weighted acquisition axial and coronal (15 slides; TR, 2000 ms; TE, 132 ms; matrix, 128×64 ; voxel size, $2.5 \times 1.2 \times 3$ mm; $b = 1000$ s/mm²; 5 averages).

T1 axial spin-echo fat saturated, 45 minutes after gadolinium chelate injection (17 slides; matrix, 384×384 ; voxel size, $0.6 \times 0.6 \times 1.5$ mm; TR, 719 ms; TE, 13 ms; 2 averages).

All examinations were reviewed by a radiologist who had 15 years' experience in middle ear imaging. For each patient, this radiologist calculated the ADC value in a selected region of interest on the cartography on the Avanto workstation (Siemens) (Fig 1). These regions of interest were placed in an area matching the suspected cholesteatoma or abscess of the middle ear according to the usual sequences and were approximately 11 mm² in volume.

To test the reliability of the measurements, all were repeated twice (2 months apart) by the same radiologist experienced in otolaryngologic imaging. The second measurement was taken without checking

Received September 10, 2008; accepted after revision November 21.

From the Department of Radiology (S.T.), Haute-pierre Strasbourg, Strasbourg, France; and Departments of Radiology (S.R., S.K., F.W.) and Otolaryngology (E.M.), Haute-pierre Strasbourg, Hôpital de Haute-pierre, Cedex, France.

Please address correspondence to Sébastien Thiriat, CHU, Radiology, Molière St, Strasbourg, 67098, France; e-mail: sebastienthiriat@voila.fr

DOI 10.3174/ajnr.A1473

Patient No.	ADC Value ($\times 10^{-3}$ mm ² /s)		
	Group 1	Group 2	Group 3
1	0.847	0.628	0.571
2	1.054	0.774	0.568
3	1.046	0.630	0.107
4	0.917		
5	1.047		
6	0.790		
7	0.871		
8	0.698		
9	0.863		

Note:—ADC indicates apparent diffusion coefficient.

Patient No./Surgical Group	ADC Value ($\times 10^{-3}$ mm ² /s)	ADC Value ($\times 10^{-3}$ mm ² /s)
	First Calculation	Second Calculation
1/g1	0.847	0.866
2/g1	1.054	1.015
3/g1	1.046	1.026
4/g1	0.917	0.805
5/g1	1.047	1.054
6/g1	0.790	0.857
7/g1	0.871	0.832
8/g1	0.698	0.696
9/g1	0.863	0.824
1/g2	0.628	0.668
2/g2	0.774	0.670
3/g2	0.630	0.621
1/g3	0.571	0.531
2/g3	0.568	0.576
3/g3	0.107	0.075

Note:—g1 indicates group 1; g2, group 2; g3, group 3.

the first results. The results are listed in Table 2. These results were subjected to the correlation test as detailed in Portney and Watkins.¹²

The size of each middle ear signal intensity abnormality was evaluated and an average for the cohort calculated. Finally, we retrospectively compared the diagnosis made by DWI only with the diagnosis inferred by using DWI and ADC values compared with the surgical results (Table 3).

Results

The surgical results of the 15 patients included in the study showed that 9 had pure cholesteatoma (group 1), 3 had cho-

Patient No./Surgical Group	Diagnosis Made by DWI Alone	Diagnosis Inferred by DWI with Calculated ADC Values
1/g1	G1	G1
2/g1	G1	G1
3/g1	G1	G1
4/g1	G1	G1
5/g1	G1	G1
6/g1	G1	G1 or 2
7/g1	G1	G1
8/g1	G1	G2
9/g1	G1	G1
1/g2	G1	G2
2/g2	G1	G1 or 2
3/g2	G1 or 2	G2
1/g3	G2	G3
2/g3	G1 or 2	G3
3/g3	G3	G3

Note:—DWI indicates diffusion-weighted imaging; G1, diagnosed as a group 1 patient; G2, diagnosed as a group 2 patient; G3, diagnosed as a group 3 patient.

lesteatoma with superinfection (group 2), and 3 had abscess or pure infection with no evidence of cholesteatoma (group 3). The calculated ADC values of these 3 groups are listed in Table 1.

In summary, the group 1 patients had an ADC value up to 0.698×10^{-3} mm²/s, the group 2 patients showed a lower ADC value (0.628 and 0.774×10^{-3} mm²/s), and the group 3 patients, containing abscess or pure infection without cholesteatoma, showed a ADC value under 0.571×10^{-3} mm²/s (taking into account the first measurement).

The range of signal intensity abnormality on which we performed the measurements was from 16 mm² to 266 mm². The calculated average is approximately 84 mm².

All of the values were calculated twice and are listed in Table 2. We calculated the interclass correlation coefficient (ICC) using the method detailed in Portney and Watkins.¹² The calculated ICC is 0.98, substantiating the reliability of the measurements. Table 3 shows 4 misdiagnoses with use of the DWI alone, whereas 1 diagnosis for the DWI combined with the ADC values (the latest were made retrospectively).

Discussion

To date, no study has attempted to use ADC values to differentiate cholesteatoma from abscess or mixed-pattern lesions. Considering the findings reported in the literature, we ex-

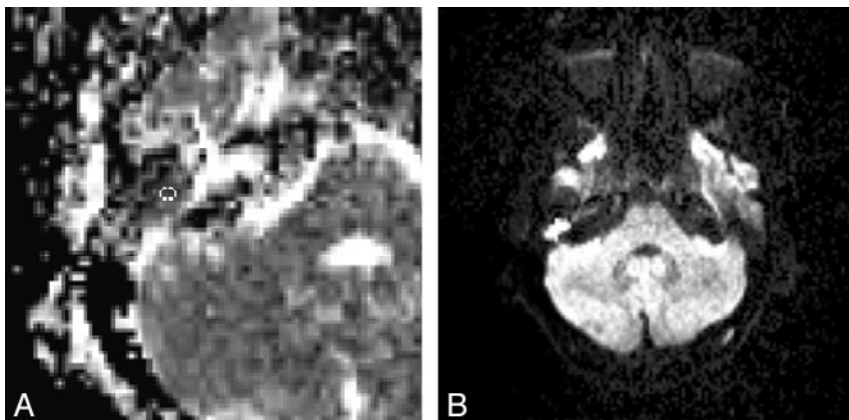

Fig 1. B, DW image. A, ADC value cartography and region of interest to calculate ADC value.

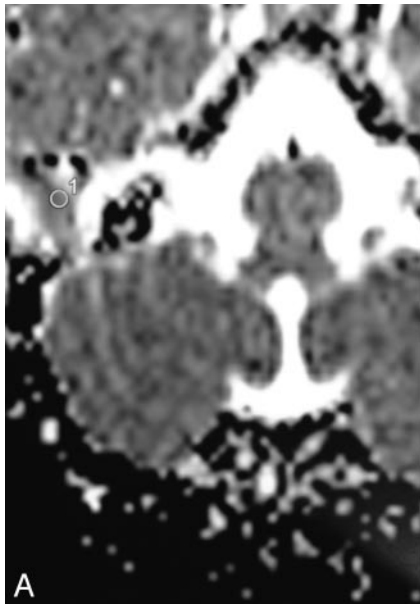

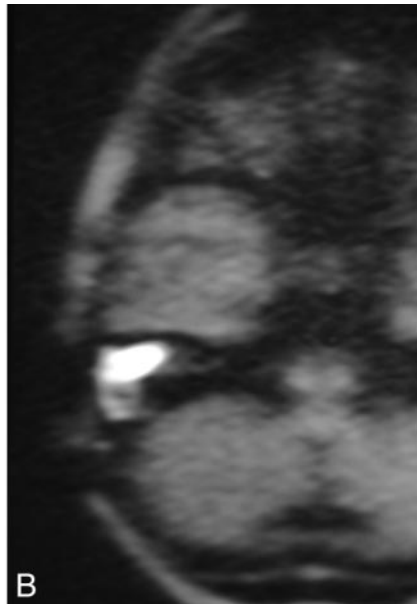

Fig 2. B, DW image of a group 1 patient. A, Corresponding calculated ADC value on ADC cartography ($0.917 \times 10^{-3} \text{ mm}^2/\text{s}$).

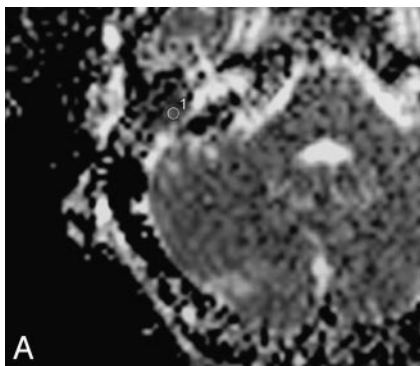

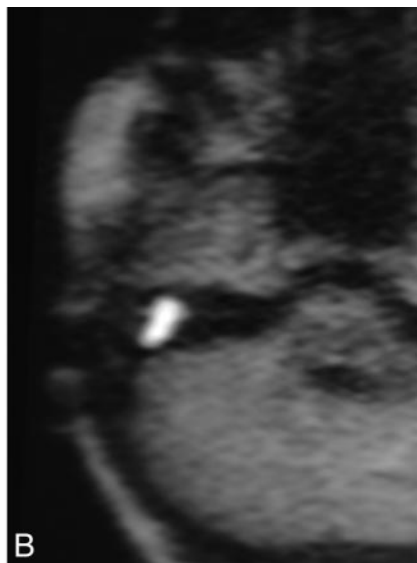

Fig 3. B, DW image of a group 2 patient. A, corresponding calculated ADC value on ADC cartography ($0.774 \times 10^{-3} \text{ mm}^2/\text{s}$).

pected a high ADC value for the pure cholesteatoma with a mean ADC value of approximately $1 \times 10^{-3} \text{ mm}^2/\text{s}$. The cohort of 9 patients with surgically proved pure cholesteatoma had a mean ADC value of $0.903 \times 10^{-3} \text{ mm}^2/\text{s}$ (calculated with the ADC values from Table 1). This result is consistent with what was expected.

Previous articles evaluating brain abscess ADC values showed relatively low values, including the article by Chang et al¹¹ that found an average of approximately $0.650 \times 10^{-3} \text{ mm}^2/\text{s}$ (calculated with the ADC values from Table 1). In our cohort of 3 patients, we obtained a mean ADC value of $0.415 \times 10^{-3} \text{ mm}^2/\text{s}$, which is somewhat lower than what was expected.

As expected, the mixed-pattern lesions showed intermediate ADC values, likely the result of the combination of both tissue ADC ranges. Our results showed a mean ADC value of $0.677 \times 10^{-3} \text{ mm}^2/\text{s}$ (calculated with the ADC values from Table 1), that is, between 0.415 and $0.903 \times 10^{-3} \text{ mm}^2/\text{s}$.

The concordance between the surgical findings and the calculated ADC value suggests that ADC values could be used to

allow greater specificity to differentiate cholesteatoma from middle ear abscess or mixed-pattern lesions. Indeed, the comparison between the 2 methods (DWI alone vs DWI and calculated ADC values) shows that calculating the ADC value can improve the precision of the diagnosis (1 mistake with use of this method vs 4 mistakes otherwise).

In our study, the mean size of the middle ear abnormalities in DW images was 84 mm^2 (range, $16\text{--}266 \text{ mm}^2$). Compared with the study reported by De Foer et al,¹³ the lesion values are substantially higher, resulting mainly from the measurement technique. Indeed, as shown in Fig 1, the region of interest is placed on the center of the lesion. With a very small lesion, it is much more difficult, even impossible, to draw the region of interest without taking in the surrounding tissue, which would lead to false results. This is a limitation in the technique reported herein. To illustrate this, we show an example of a measurement for each group (Figs 2–4).

Given the small sample size in this study, a larger study with a wider range of patients is recommended to confirm the results before drawing a definitive conclusion on the importance

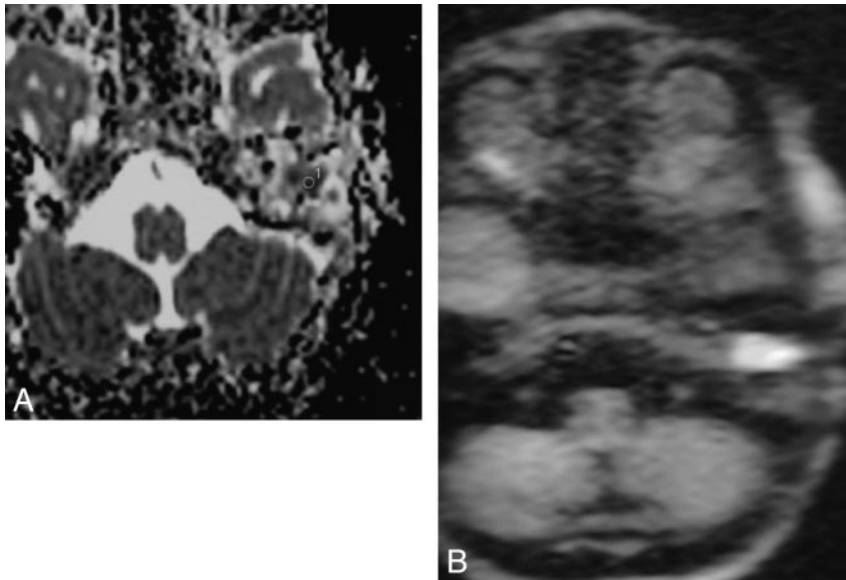

Fig 4. B, DW image of a group 3 patient. A, corresponding calculated ADC value on ADC cartography (0.570×10^{-3} mm²/s).

of ADC values to differentiate middle ear pathologic conditions.

Conclusions

In MR imaging of the middle ear, there is typically no reliable way to differentiate between abscess and cholesteatoma. Calculating the ADC value of a region of interest placed on the lesion, we were able to determine 3 distinct ADC value ranges corresponding to the 3 groups of lesions found at surgery (pure cholesteatoma, cholesteatoma with infection, and abscess or infection). One limitation seemed to be the size of the lesion because it is likely that the measurement cannot be adequately taken on very small lesions. These results need to be confirmed by additional studies with a larger sample size and a wider range of patients.

References

1. Kimitsuki T, Suda Y, Kawano H, et al. **Correlation between MRI findings and second-look operation in cholesteatoma surgery.** *ORL J Otorhinolaryngol Relat Spec* 2001;63:291–93
2. Heran F, Williams M. **MRI of the ear.** *J Neuroradiol* 2003;30:131–45
3. Kosling S, Bootz F. **CT and MR imaging after middle ear surgery.** *Eur J Radiol* 2001;40:113–18
4. Vanden Abeele D, Coen E, Parizel PM, et al. **Can MRI replace a second look operation in cholesteatoma surgery?** *Acta Otolaryngol* 1999;119:555–61
5. Dubrulle F, Souillard R, Chechin D, et al. **Diffusion-weighted MR imaging sequence in the detection of postoperative recurrent cholesteatoma.** *Radiology* 2006;238:604–10
6. Schaefer PW, Grant PE, Gonzalez RG. **Diffusion-weighted MR imaging of the brain.** *Radiology* 2000;217:331–45
7. Annet L, Duprez T, Grandin C, et al. **Apparent diffusion coefficient measurements within intracranial epidermoid cysts in six patients.** *Neuroradiology* 2002;44:326–28
8. Hakyemez B, Aksoy U, Yildiz H, et al. **Intracranial epidermoid cysts: diffusion-weighted, FLAIR and conventional MR findings.** *Eur J Radiol* 2005;54:214–20
9. Chen S, Ikawa F, Kurisu K, et al. **Quantitative MR evaluation of intracranial epidermoid tumors by fast fluid-attenuated inversion recovery imaging and echo-planar diffusion-weighted imaging.** *AJNR Am J Neuroradiol* 2001;22:1089–96
10. Leuthardt EC, Wippold FJ, Oswood MC, et al. **Diffusion weighted MR imaging in the preoperative assessment of brain abscesses.** *Surg Neurol* 2002;58:395–402
11. Chang SC, Lai PH, Chen WL, et al. **Diffusion-weighted MRI features of brain abscess and cystic or necrotic brain tumors: comparison with conventional MRI.** *Clin Imaging* 2002;26:227–36
12. Portney LG, Watkins MP. *Foundation of Clinical Research. Applications and Practice.* Norwalk, Conn: Appleton and Lange; 1993:509–16
13. De Foer B, Vercruyse JP, Bernaerts A, et al. **The value of single-shot turbo spin-echo diffusion-weighted MR imaging in the detection of middle ear cholesteatoma.** *Neuroradiology* 2007;49:841–48