

Are your **MRI contrast agents** cost-effective?

Learn more about generic **Gadolinium-Based Contrast Agents**.



**FRESENIUS
KABI**

caring for life

AJNR

Craniofacial Abnormalities in Hutchinson-Gilford Progeria Syndrome

N.J. Ullrich, V.M. Silvera, S.E. Campbell and L.B. Gordon

AJNR Am J Neuroradiol published online 29 March 2012
<http://www.ajnr.org/content/early/2012/03/29/ajnr.A3088>

This information is current as
of April 16, 2024.

CLINICAL REPORT

N.J. Ullrich
V.M. Silvera
S.E. Campbell
L.B. Gordon

Craniofacial Abnormalities in Hutchinson-Gilford Progeria Syndrome

SUMMARY: HGPS is a rare syndrome of segmental premature aging. Our goal was to expand the scope of structural bone and soft-tissue craniofacial abnormalities in HGPS through CT or MR imaging. Using The Progeria Research Foundation Medical and Research Database, 98 imaging studies on 25 patients, birth to 14.1 years of age, were comprehensively reviewed. Eight newly identified abnormalities involving the calvaria, skull base, and soft tissues of the face and orbits were present with prevalences between 43% and 100%. These included J-shaped sellas, a mottled appearance and increased vascular markings of the calvaria, abnormally configured mandibular condyles, hypoplastic articular eminences, small zygomatic arches, prominent parotid glands, and optic nerve kinking. This expanded craniofacial characterization helps link disease features and improves our ability to evaluate how underlying genetic and cellular abnormalities culminate in a disease phenotype.

ABBREVIATIONS: CDC = Centers for Disease Control and Prevention; HGPS = Hutchinson-Gilford progeria syndrome; OFC = occipitofrontal circumference; TMJ = temporomandibular joint; WHO = World Health Organization

HGPS is a rare syndrome of segmental premature aging.¹ HGPS results from a sporadic autosomal dominant mutation of the *LMNA* gene, which encodes for the inner nuclear membrane protein lamin A.^{2,3} Progerin, the disease-causing aberrant lamin A protein, causes alterations in the nuclear structure,⁴ cellular life span,⁵ and transcription.⁶ Progerin is expressed in all differentiated cells, supporting a multisystem disease phenotype in HGPS.⁷

Children with HGPS typically appear healthy at birth and within the first year of life develop severe failure to thrive with sclerodermatous skin changes.^{8,9} Classic craniofacial features develop with age and underlying disease culminates in death from myocardial infarction or stroke at an average age of 13 years.^{8,10}

Close examination of common and disparate findings in HGPS and aging may inform both fields of study. Clinical features that resemble premature aging include alopecia, joint contractures, progressive mandibular resorption, low bone density, lipoatrophy with limb wasting, and global atherosclerosis.^{8,11} Age-related conditions such as Alzheimer disease, dementia, osteoarthritis, and cancer are absent. Cognitive function and motor development are normal. In addition, there is growth failure, skeletal dysplasia, and lack of pubertal development.¹²

Prior reports of craniofacial features are based on plain film findings and autopsy results.^{10,13,14} In this study of a large cohort of patients with HGPS, we reviewed CT, MR imaging, and radiographs to quantify previously noted and new cranio-

facial imaging features to expand our understanding of the natural history of the disease.

Materials and Methods

Patients and Data

Patients were identified from The Progeria Research Foundation Medical and Research Database (Brown University Center for Gerontology and Healthcare Research, Providence, Rhode Island). Eligible individuals had a genetic and/or clinical diagnosis of HGPS and at least 1 MR or CT of the head or neck available for review. The diagnosis of HGPS was genetically determined by either the classic exon 11 (*c. 1824 C>T*) or a nonclassic progerin-producing *LMNA* mutation within exon 11 or the exon/intron border, plus the typical clinical phenotype.¹⁵

Data abstraction included indications for neuroimaging studies, OFC, and medications. Height-age was determined by using the CDC and WHO child growth standards for boys and girls.^{16,17} Abstracted OFC measurements from patient charts were expressed as percentiles by height-age.

Neuroimaging Studies

A neuroradiologist (V.M.S.) and a neurologist (N.J.U.) interpreted all neuroimaging studies, including MR; CT; and radiographs of the face, neck, and skull, together in consensus-reading sessions. All imaging studies were reviewed twice. The purpose of the first review was to catalog known and novel bony and soft-tissue craniofacial features by using visual/subjective assessment. The purpose of the second review was to establish the presence or absence of each individual imaging feature. Only the second review was used to determine prevalence.

This retrospective Health Insurance Portability and Accountability Act–compliant study was approved by the institutional review boards of Brown University and Rhode Island Hospital with informed consent from parents or legal guardians.

Received September 30, 2011; accepted after revision November 18.

From the Departments of Neurology (N.J.U.), Radiology (V.M.S.), and Anesthesia (L.B.G.), Children's Hospital Boston, Harvard Medical School, Boston, Massachusetts; Center for Gerontology and Healthcare Research (S.E.C., L.B.G.), Brown University, Providence, Rhode Island; and Department of Pediatrics (L.B.G.), Hasbro Children's Hospital and Warren Alpert Medical School of Brown University, Providence, Rhode Island.

Please address correspondence to Nicole Ullrich, MD, PhD, Department of Neurology, Children's Hospital Boston, 300 Longwood Ave, Boston, MA 02115; e-mail: nicole.ullrich@childrens.harvard.edu; or Leslie B. Gordon, MD, PhD, Department of Pediatrics, Hasbro Children's Hospital, 593 Eddy St, Providence, RI, 02903; e-mail: leslie_gordon@brown.edu
<http://dx.doi.org/10.3174/ajnr.A3088>

Characteristics	
Total (No.)	25
Female	11
Male	14
HGPS mutation types	
Classic by phenotype and genotype	18
Classic by phenotype only	4
Nonclassic by phenotype and genotype	3 ^a
Total No. of scans	98
Mean age at time of scan	6.5 years (range, birth–14.1 yr)
Anthropomorphic data ^b	
Height-age	<3rd percentile
Height-age/chronologic age (mean)	0.5
Head circumference (mean)	56th percentile
Types of neuroimaging (No.)	98
CT head	43
MR imaging head	51
Skull radiographs	4

^a Nonclassic progerin-producing mutations included: exon 11 and intron/exon 11 border.
^b Based on CDC/WHO criteria, total observations $N = 254$ time points.

Results

Demographic Features

Patient characteristics and types of neuroimaging studies assessed are presented in Table 1. Twenty-five children provided a total of 98 neuroimaging studies from birth to 14.1 years of age (mean, 6.5 years). There were 11 females and 14 males. Eighteen children were diagnosed with classic HGPS, 3 patients had the nonclassic phenotype and nonclassic progerin-producing mutations based on confirmed *LMNA* mutational analysis, and 4 patients were diagnosed on the basis of phenotypic disease expression.

Neuroimaging Results

The most frequent indications for imaging were evaluation of acute neurologic symptoms and/or diagnostic evaluation or follow-up of a prior imaging finding (Table 2). Twenty disease-related abnormalities were detected, including previously described craniofacial features (Fig 1) and 8 newly identified features. Disease-related features were categorized into abnormalities of the scalp, calvaria and skull base, facial bone, soft tissue, and orbits (Table 3). Frequency is expressed as the number of patients with a positive finding relative to the number of patients in whom imaging allowed adequate assessment.

Scalp, Calvarial, and Skull Base Features

Thinning of the calvarium was seen in 20/21 (95%) individuals and was accompanied by a paucity of scalp fat in 21/23 (91%) (Fig 2). A mottled appearance of the skull was seen in 10/17 (59%) patients (Fig 3), most commonly in the frontal, parietal, and sphenoid regions. No overt bony destruction or osteolysis of the calvaria was seen. Two individuals had skull fractures. Prominent vascular markings of the bony calvaria were observed in 9/10 (90%) (mean age, 6.8 years; range, 0–13.1 years) (Fig 3), including 3 children younger than 1 year of age.

In 96% of normally developing children, closure of the anterior and posterior fontanels occurs by 2 years and 2 months of age, respectively.^{18,19} If one excludes children younger than 2 years of age, the anterior fontanel remained

Clinical Indication	Frequency (No.) ^a
Acute neurologic symptoms (suspicion for TIA/stroke)	36
Screening/diagnostic	21
Follow-up of prior imaging	19
Seizure	9
Headaches	5
Hemorrhage	3
Trauma	3
Papilledema	2
Other ^b	5
Unknown	6
Total number scans	98

^a Some patients may have >1 indication for imaging.

^b Eye pain, stent placement, cyst evaluation, and growth hormone initiation.

patent in 9/16 (56%) (range, 2.1–12.1 years; mean, 7.4 years) (Fig 2). Adequate visualization of the posterior fontanels was limited but was clearly open in 3 children, 2.1, 3.5, and 9.4 years of age. Widened sagittal, squamous, and lambdoid sutures were observed in 7/17 (41%) children (Fig 4).

A large cranium relative to the facial size was seen in 23/25 (92%) (Fig 1). Average patient length/height for age was well below the third percentile, and average patient length/height for age was 50% of chronologic age. By contrast, the mean head circumference normalized to height-age was at the 56th percentile ($n = 254$ observations from all 25 children, range fifth to 97th percentile).

A J-shaped sella was observed in 17/19 (89%) children (Fig 5).

Oral Maxillary, Zygomatic Arch, and Parotid Gland Features

A short mandibular ramus was seen in 15/18 (83%) patients, with a gracile thin zygomatic arch in 6/12 (50%) (Fig 6). A shallow glenoid fossa with a hypoplastic or absent articular eminence and flattening of the mandibular condyle were seen in 6/14 (43%) (Fig 7). A V-shaped palate was seen in 9/20 (45%) children, and a disorganized dentition was seen in 10/20 (50%) (Fig 8).

Prominence of the parotid glands was seen in 13/13 (100%) children (Fig 8). No intrinsic abnormality of the parotid gland was observed.

Orbital Features

Hypotelorism was noted in 19/22 (86%) children (Fig 9). Kinking of the optic nerves was seen in 17/19 (89%) (Fig 10). We did not detect any patients with exophthalmos, exorbitism, or overabundance of retrobulbar fat on imaging. No abnormality was seen in the extraocular muscles or globes.

Discussion

We established a prevalence for 20 different disease-related head and neck abnormalities in this cohort; of these, 8 have not been previously reported, to our knowledge. The morphologic spectrum of craniofacial features in HGPS is considerably expanded. Both new and previously identified features occurred with high frequency (41%–100%), which reinforces the consistency of pathobiology among patients.

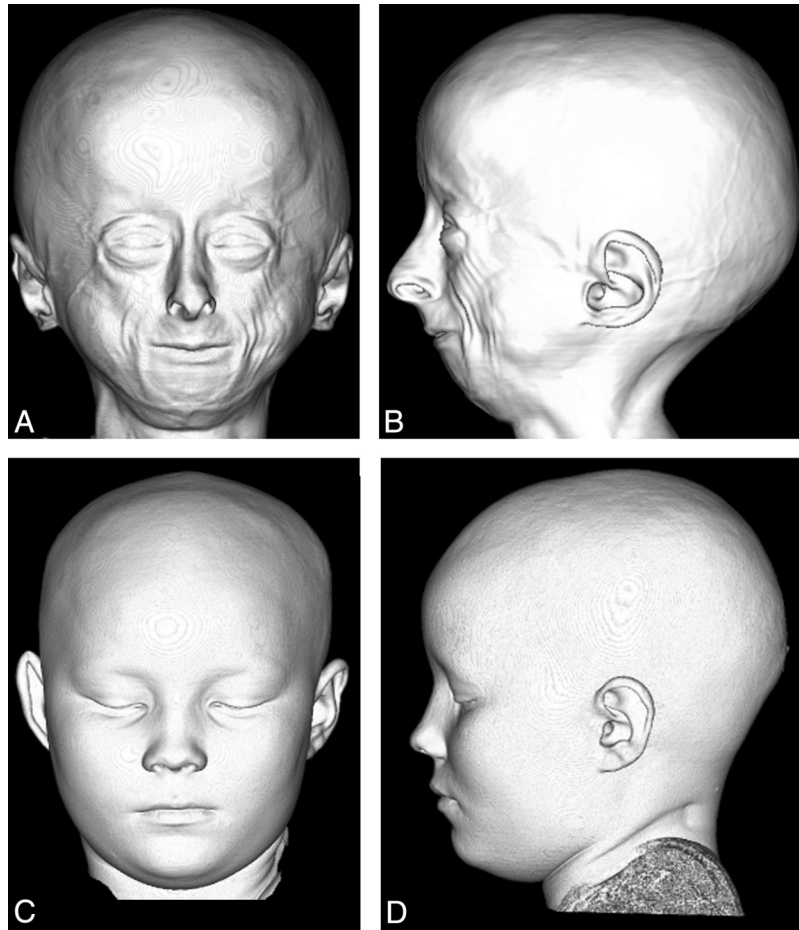

Fig 1. Anterior (A) and lateral (B) projection of a 3D CT shaded-surface display of the head demonstrates craniofacial disproportion, prominent eyes, hypotelorism, narrow nasal bridge with broad tipped nose, small face and mandible, lack of facial fat, and prominent veins in a 9-year-old child with HGPS compared with an age-matched control (C and D).

Table 3: Anatomic abnormalities of head and neck in HGPS

	Present (No.) (% of visualized)	Absent (No.)	N/V (No.)
Scalp, calvarium, and skull base features			
Craniofacial disproportion	23 (92)	2	0
Thinned calvarium	20 (95)	1	4
Mottled bone appearance ^a	10 (59)	7	8
Prominent vascular markings ^a	9 (90)	1	15
Skull fractures	2 (8)	22	1
Delayed closure of the anterior fontanel ^b	9 (56)	7	5
Widened sutures	7 (41)	10	1
J-shaped sella ^a	17 (89)	2	6
Lack of scalp fat	21 (91)	2	2
Oral maxillary and parotid gland features			
Shortened ramus/mandibular hypoplasia	15 (83)	3	7
Flattened mandibular condyle ^a	6 (43)	8	11
Hypoplastic articular eminence and shallow glenoid fossa ^a	6 (43)	8	11
Thin zygomatic arch ^a	6 (50)	6	13
V-shaped palate	9 (45)	11	5
Disorganized dentition	10 (50)	10	5
Prominent parotid gland ^a	13 (100)	0	12
Orbital/facial features			
Narrow nasal bridge with pointed tip	14 (61)	9	2
Hypotelorism	19 (86)	3	3
Optic nerve kinking ^a	17 (89)	2	6

Note:—N/V indicates feature not well-visualized.

^a Newly identified features.

^b Includes only those children with open fontanels older than 2 years of age.

Calvarial and Skull Base Changes

We observed bony abnormalities of the calvarium and skull base, including thinning and mottling of the calvarium, prominent vascular markings, delayed closure of the anterior and posterior fontanels, widening of calvarial sutures, and a J-shaped sella.

We did not observe bony destruction of either the calvaria or skull base to suggest the presence of osteolysis, a feature frequently observed in the clavicle, digits, and ribs. However, we noted mottling of the flat bones of the skull and postulate that this finding may represent bony demineralization, similar to the juxta-articular demineralization seen on radiographs.^{10,14} The osteopenia of long bones is accompanied by abnormalities in structural rigidity and is thought to represent a skeletal dysplasia, rather than the typical osteoporosis of aging.^{12,20,21}

Delayed closure of the anterior and posterior fontanels and widening of the calvarial sutures in HGPS have been reported.⁸ In our cohort, patients as old as 9 years exhibited persistently patent anterior and posterior fontanels. Widened calvarial sutures were also common. Bone growth at the calvarial sutures and fontanels occurs via intramembranous bone deposition at suture edges.²² Widened sutures and patent fontanels reflect a disturbance in the synchronized process of osteoblastic bone apposition and osteoclastic bone resorption in coordination with the growth of the underlying brain.²³

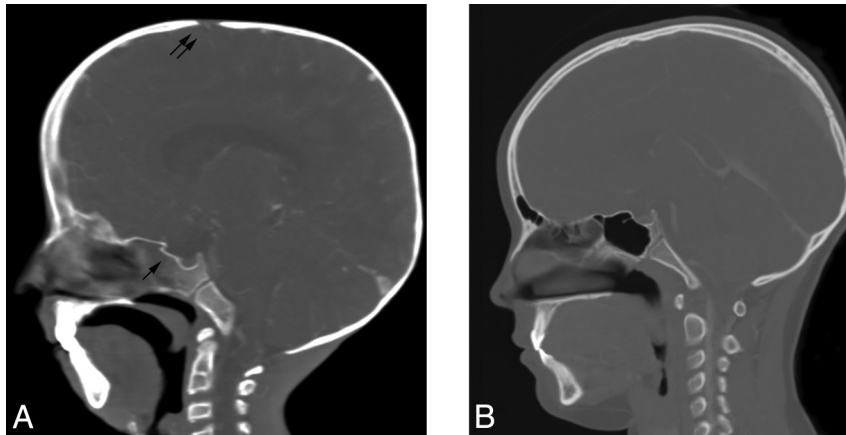

Fig 2. Sagittal CT reformatted image of a 9-year-old child with HGPS (A) demonstrates a thin calvarium, paucity of scalp fat, a J-shaped sella (*single arrow*), and a patent anterior fontanel (*double arrow*) compared with the control (B).

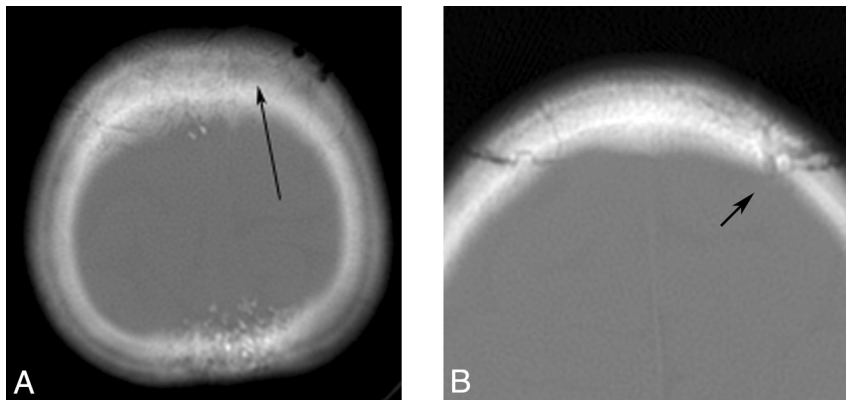

Fig 3. A 10-year-old child with HGPS. Axial CT image reveals a mottled appearance of the calvarium (A) and prominent vascular markings (*arrow*, B).

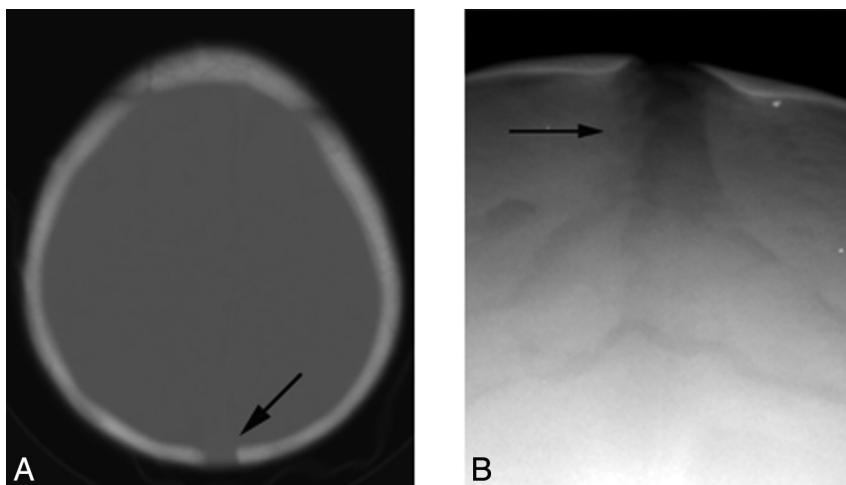

Fig 4. A 2-year-old child with a persistent patent posterior fontanel (*arrow*, A) on axial CT and a widened sagittal suture (*arrow*, B) on the anteroposterior radiograph of the skull.

We frequently observed a thin calvarium, which has been noted on autopsy specimens.^{9,10} The thinness of the skull bone may reflect delayed evolution of the normal bony remodeling of the skull to its mature organization, similar to stunted linear skeletal growth observed elsewhere. The normal infant skull thickens with age, transitioning from a unilaminar to a trilaminar composition. In the developing calvarium, appositional bone growth increases bone thickness.²³ Disturbed appositional bone growth in HGPS has been suggested by the obser-

vation of laminations beneath the periosteum of long bones on radiographs.¹³

A predisposition toward skull fractures has been reported in HGPS.⁸ In our series, 2 children with skull fractures following trauma were noted. Fracture may result from the relative thinness of the calvarial bone in combination with osteopenia.

Prominent vascular markings of the calvaria were frequently observed, even in very young children. Generally, diploic veins are not visible before the third year of life and are

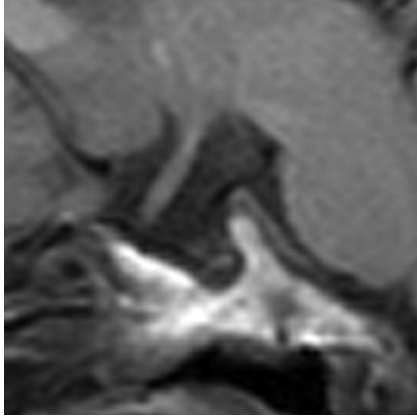

Fig 5. Sagittal T1-weighted MR image shows a J-shaped sella.

not fully developed until 15 years of age. Meningeal vascular grooves along the inner table are not typically visualized until 12 years.²⁴ The appearance of prominent vascular markings reflects either enlargement of nutrient canals within the diploic space or increased prominence of the vascular grooves along the inner table or both. Prominent diploic veins of the skull are frequently seen in the elderly. When decalcification or osteoporosis of the calvarium occurs, the vascular markings of the diploe stand out more prominently and the vascular grooves along the inner table appear more distinct.²⁵ Therefore, calvarial demineralization may contribute to the afore-

mentioned appearance as well. The prominent scalp veins seen clinically do not account for the bony remodeling because they are not pulsatile and are not bound by the periosteum along the outer table.

We frequently observed a J-shaped sella, which is an abnormal configuration of the sella turcica due to an exaggeration of the normal chiasmatic sulcus. This finding can be seen in genetic disorders, as an anatomic variant,²⁶ and secondary to pathologic states such as chronic hydrocephalus. Most interesting, the only 2 patients in our series who did not have J-shaped sellas were also the only patients treated with recombinant growth hormone.

The appearance of macrocrania and craniofacial disproportion is a common clinical feature in HGPS. In our cohort, OFC measurements adjusted by height-age were normal; thus, it is likely due to the progressive remodeling of the facial bones rather than the presence of true macrocephaly.

Orbits

Clinically, children with HGPS have prominent eyes. Exophthalmos is not observed clinically and was not seen on imaging. We frequently observed optic nerve kinking and hypotelorism. Remodeling of the facial bones may result in a progressive foreshortening of the distance between the optic chiasm and the bony orbit, leading to optic nerve redundancy, further compounded by hypotelorism.

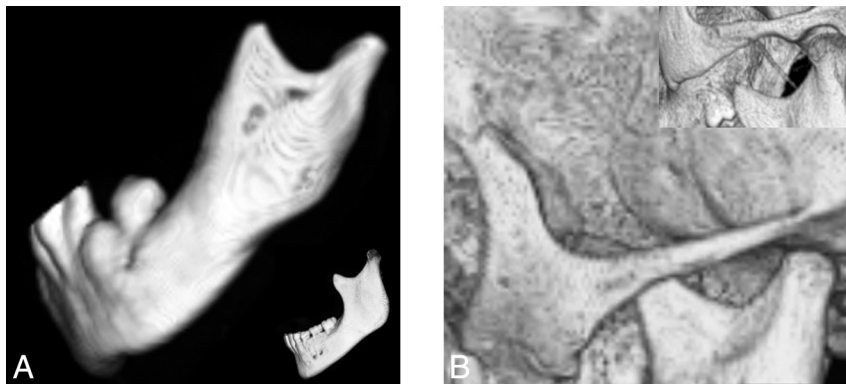

Fig 6. Lateral projection of a 3D CT shaded-surface display reveals a short mandibular ramus, a steep mandibular angle with disorganized dentition (A), and a thin gracile zygomatic arch in a child with HGPS (B) compared with a healthy age-matched control (insets).

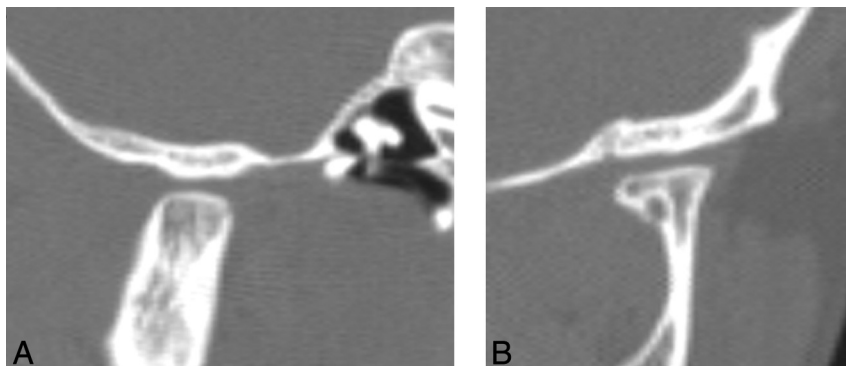

Fig 7. A, Lateral CT reformatted image demonstrates flattening of the condylar head, a shallow glenoid fossa, and a hypoplastic articular eminence. B, Coronal CT reformatted image of a child with HGPS shows a flattened condylar head and a shallow glenoid fossa.

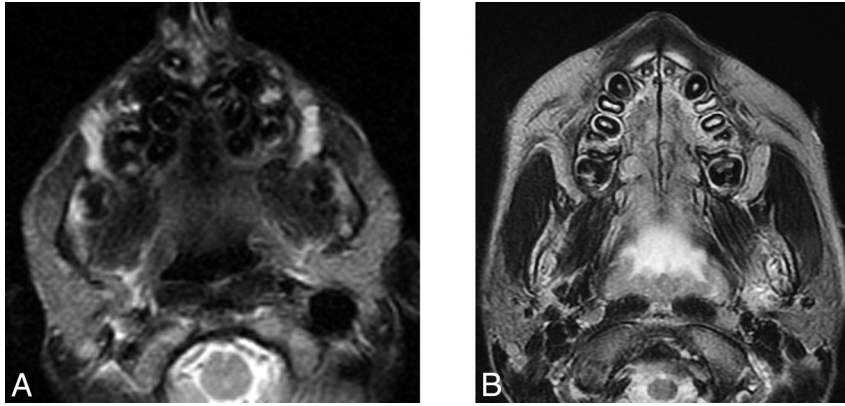

Fig 8. Axial T2-weighted MR imaging demonstrates a V-shaped palate, disorganized dentition, and prominent parotid glands in child with HGPS (A) compared with the control (B).

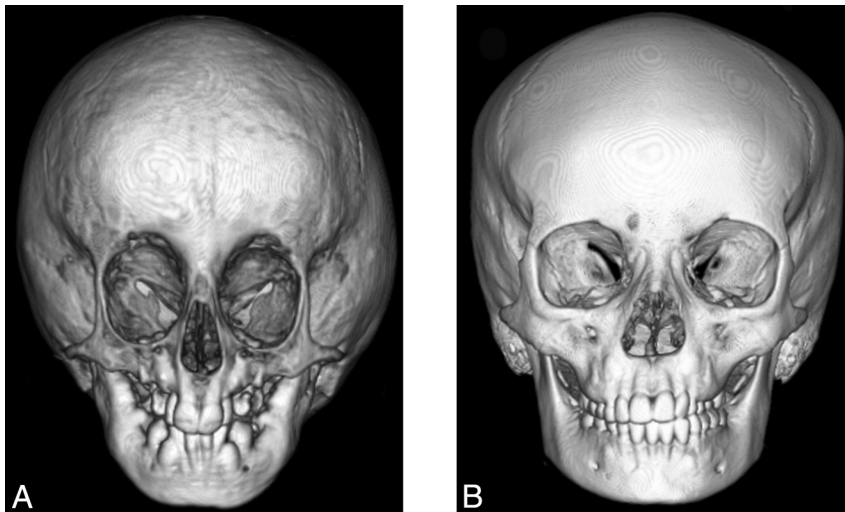

Fig 9. Anterior projection of a 3D CT shaded surface display of the head in a child with HGPS (A) shows hypotelorism, small mid- and lower face, and a disorganized dentition compared with the control (B).

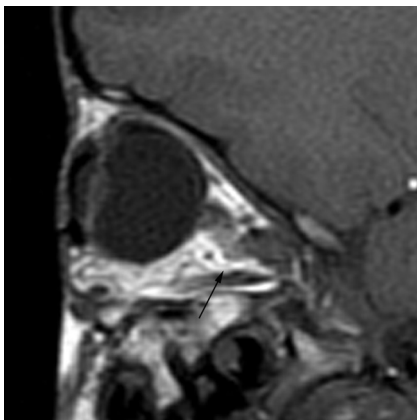

Fig 10. Sagittal T1-weighted MR image demonstrates kinking of the optic nerve (arrow).

Mandible, Maxilla, TMJ, Zygomatic Arches, and Parotid Glands

Our findings confirm and expand on the factors affecting oral maxillary function.^{11,27} We observed temporomandibular abnormalities and thin gracile zygomatic arches, which have not been previously reported. A mixed dentition of the teeth of the mandible and maxilla has been described, giving rise to a

“double row” appearance¹² and reflects our common observation of a V-shaped palate and a disorganized dentition.

A small mandible-to-maxilla ratio with hypognathia was observed. Hypoplastic mandibles have been described, more prominently affecting the mandibular rami, steep mandibular angles, aberrantly positioned condylar processes, and loss of basal bone height.²⁷ We identified short mandibular rami in combination with flattened mandibular condyles, shallow glenoid fossae, and hypoplastic or absent articular eminences. The flattened appearance of the condylar head bears a similarity to the abnormal remodeled metaphyses seen elsewhere in the appendicular skeleton in HGPS.^{9,12} Avascular necrosis, which is commonly observed in the femoral head in these children, could result in a flattened appearance of the mandibular condyle; however, the absence of jaw pain clinically makes this possibility less likely.

Most children with HGPS have a limited oral opening on clinical examination, and the aforementioned findings introduce possible etiologies. The limited oral opening may be due to a limited range of motion of the TMJ secondary to the abnormally configured mandibular condyle, glenoid fossa, and articular eminence. Periarticular fibrosis may be present, similar to the periarticular fibrosis seen elsewhere within the skeleton.^{11,28} Mandibular ankylosis is often noted in other

syndromes associated with congenital and nonsyndromic mandibular hypoplasia.²⁹ A foreshortened mandibular ramus will produce a smaller oral opening for any degree of rotation of the mandibular condyle within the glenoid fossa due to a smaller rotational arc. These factors may also contribute to the maintenance of vertical chewing seen in children with HGPS, who do not evolve to rotatory chewing, typical of normally developing children.¹¹ Dedicated TMJ imaging could help elucidate these issues.

A “jowly” appearance of the face is often noted in HGPS. This is thought to be due to a relative loss of facial fat out of proportion to loss of buccal fat. Buccal fat, along with pubic fat, disappears relatively late in the course of the disease.⁸ We frequently observed prominent parotid glands, which could also account for the “jowly” appearance. It is unclear whether the prominence of the parotid glands is a result of true glandular hypertrophy or results from the progressively smaller relative dimensions of the facial bones along with decreasing facial fat.

Conclusions

This study constitutes the largest imaging review of craniofacial features in patients with HGPS, to our knowledge. We quantified many previously recognized craniofacial findings of HGPS and identified 8 new common features. We expanded the knowledge of the spectrum and prevalence of craniofacial features in HGPS and suggested potential etiologies and anatomic explanations for clinical issues of the head and neck. Slowing or arrest of these changes may provide new clinical-outcome parameters to follow progression, improvement, or delayed onset of findings with treatment interventions.

Acknowledgments

We thank Nalton Ferraro, MD, DMD, for his input on oral maxillofacial and mandibular function.

Disclosures: Leslie B. Gordon—RELATED: Grants: Rhode Island Hospital,* Brown University,* Support for Travel to Meetings for the Study or Other Purposes: The Progeria Research Foundation;* UNRELATED: Provision of Writing Assistance, Medicines, Equipment, or Administrative Support: Merck/Schering Plough Research Institute,* Comments: provide pharmacokinetics and trial medications at no cost. Patents: 2 patents pertaining to progeria (neither are paying entities), Travel/Accommodations/Meeting Expenses Unrelated to Activities Listed: The Progeria Research Foundation,* Other: volunteer medical director for the funding agency,* OTHER RELATIONSHIPS: Parent of a child with progeria. *Money paid to the institution.

References

1. Kieran MW, Gordon L, Kleinman M. **New approaches to progeria.** *Pediatrics* 2007;120:834–41
2. De Sandre-Giovannoli A, Bernard R, Cau P, et al. **Lamin a truncation in Hutchinson-Gilford progeria.** *Science* 2003;300:2055

3. Eriksson M, Brown WT, Gordon LB, et al. **Recurrent de novo point mutations in lamin A cause Hutchinson-Gilford progeria syndrome.** *Nature* 2003;423:293–98
4. Goldman RD, Shumaker DK, Erdos MR, et al. **Accumulation of mutant lamin A causes progressive changes in nuclear architecture in Hutchinson-Gilford progeria syndrome.** *Proc Natl Acad Sci U S A* 2004;101:8963–68
5. Bridger JM, Kill IR. **Aging of Hutchinson-Gilford progeria syndrome fibroblasts is characterised by hyperproliferation and increased apoptosis.** *Exp Gerontol* 2004;39:717–24
6. Csoka AB, English SB, Simkevich CP, et al. **Genome-scale expression profiling of Hutchinson-Gilford progeria syndrome reveals widespread transcriptional misregulation leading to mesodermal/mesenchymal defects and accelerated atherosclerosis.** *Aging Cell* 2004;3:235–43
7. Gruenbaum Y, Goldman RD, Meyuhas R, et al. **The nuclear lamina and its functions in the nucleus.** *Int Rev Cytol* 2003;226:1–62
8. Hennekam RC. **Hutchinson-Gilford progeria syndrome: review of the phenotype.** *Am J Med Genet* 2006;140:2603–24
9. DeBusk FL. **The Hutchinson-Gilford progeria syndrome. Report of 4 cases and review of the literature.** *J Pediatr* 1972;80:697–724
10. Gabr M, Hashem N, Hashem M, et al. **Progeria, a pathologic study.** *J Pediatr* 1960;57:70–77
11. Merideth MA, Gordon LB, Clauss S, et al. **Phenotype and course of Hutchinson-Gilford progeria syndrome.** *N Engl J Med* 2008;358:592–604
12. Gordon LB, McCarten KM, Giobbie-Hurder A, et al. **Disease progression in Hutchinson-Gilford progeria syndrome: impact on growth and development.** *Pediatrics* 2007;120:824–33
13. Reichel W, Bailey JA 2nd, Zigel S, et al. **Radiological findings in progeria.** *J Am Geriatr Soc* 1971;19:657–74
14. Shozawa T, Sageshima M, Okada E. **Progeria with cardiac hypertrophy and review of 12 autopsy cases in the literature.** *Acta Pathol Jpn* 1984;34:797–811
15. Gordon LB, Brown WT, Collins FS. **Hutchinson-Gilford progeria syndrome.** *GeneReviews [Internet].* Seattle: University of Washington, Seattle; 1993–2003 Dec 12 [updated 2011 Jan 06]
16. Kuczumski RJ, Oden CL, Grummer-Strawn LM, et al. **CDC growth charts: United States.** *Adv Data* 2000:1–27
17. WHO Multicentre Growth Reference Study Group. **WHO Child Growth Standards based on length/height, weight and age.** *Acta Paediatr Suppl* 2006;450:76–85
18. Kiesler J, Ricer R. **The abnormal fontanel.** *Am Fam Physician* 2003;67:2547–52
19. Haslam R. **Neurologic evaluation.** In: Behrman RE, Kliegman RM, Arvin AM, Nelson WE, eds. *Nelson Essentials of Pediatrics.* 15th ed. Philadelphia: Saunders; 1996:1667–77
20. Gordon CM, Gordon LB, Snyder BD, et al. **Hutchinson-Gilford progeria is a skeletal dysplasia.** *J Bone Miner Res* 2011;26:1670–79
21. Parfitt AM. **Age-related structural changes in trabecular and cortical bone: cellular mechanisms and biomechanical consequences.** *Calcif Tissue Int* 1984;36(suppl 1):S123–28
22. Opperman LA. **Cranial sutures as intramembranous bone growth sites.** *Dev Dyn* 2000;219:472–85
23. Rice DP. **Developmental anatomy of craniofacial sutures.** *Front Oral Biol* 2008;12:1–21
24. Kirks DR, Griscom NT. **Practical pediatric imaging: diagnostic radiology of infants and children.** Philadelphia: Lippincott-Raven; 1998;77
25. Schmidt H, Köhler A, Zimmer EA, et al. **Borderlands of normal and early pathologic findings in skeletal radiography.** New York: Thieme Medical Publishers; 2003;376
26. Wren MW. **Significance of the so-called J-shaped sella in the diagnosis of intracranial aneurysm.** *Br J Ophthalmol* 1969;53:307–09
27. Domingo DL, Trujillo MI, Council SE, et al. **Hutchinson-Gilford progeria syndrome: oral and craniofacial phenotypes.** *Oral Dis* 2009;15:187–95
28. Bronstein IP, Dallenbach FD, Pruzansky S, et al. **Progeria; report of a case with cephalometric roentgenograms and abnormally high concentrations of lipoproteins in the serum.** *Pediatrics* 1956;18:565–77
29. Singh DJ, Bartlett SP. **Congenital mandibular hypoplasia: analysis and classification.** *J Craniofac Surg* 2005;16:291–300