

**Are your MRI contrast agents cost-effective?**

Learn more about generic Gadolinium-Based Contrast Agents.



**FRESENIUS  
KABI**

caring for life

**AJNR**

**Foramen magnum neurenteric cyst causing  
mollaret meningitis: MR findings.**

M A Weiss, S S Gebarski and P E McKeever

*AJNR Am J Neuroradiol* 1996, 17 (2) 386-388

<http://www.ajnr.org/content/17/2/386>

This information is current as  
of April 27, 2024.

---

# Foramen Magnum Neurenteric Cyst Causing Mollaret Meningitis: MR Findings

Melissa A. Weiss, Stephen S. Gebarski, and Paul E. McKeever

**Summary:** MR showed a neurenteric cyst posterior to the cervicomedullary junction in a man with chronic recurrent aseptic meningitis. On T1-weighted MR, the cyst was of high intensity in relation to the brain, and on T2-weighted MR it was of less intensity than cerebrospinal fluid.

**Index terms:** Brain, cysts; Meningitis; Foramina, magnum

Chronic, recurrent, aseptic meningitis with polymorphonuclear pleocytosis and negative cerebrospinal fluid (CSF) cultures (Mollaret meningitis) has been reported secondary to subarachnoid leakage of fluid, usually from epidermoid cysts (1, 2). We report a case of Mollaret's meningitis caused by leakage from a foramen magnum neurenteric cyst.

## Case Report

A 32-year-old man presented with fever, headache, nausea, vomiting, photophobia, a "sore neck," and a 6-month history of intermittent dull headache. Physical examination revealed fever, moderate meningismus, and positive Kernig's and Brudzinski's signs. Lumbar puncture revealed pleocytosis (white blood cell count, 4400/mm<sup>3</sup>, 100% polymorphonuclear), elevated protein (123 mg/dL), and low glucose (8 mg/dL). He was admitted to his local hospital, and ceftriaxone and vancomycin were given for presumed bacterial meningitis. However, CSF and blood cultures were negative, and he did not improve after 3 days of treatment.

Brain computed tomography without contrast was interpreted as normal but did not include the entire foramen magnum. Subsequent lumbar punctures showed variable amounts of polymorphonuclear cells and monocytes, the latter of which were often atypical. No microorganisms were seen, and subsequent blood and CSF cultures, including studies for fungi and acid-fast bacilli, were negative. The patient was empirically given fluconazole for putative *Candida* meningitis. He gradually improved, and subsequent lumbar puncture demonstrated a significantly

reduced white blood cell count. He was discharged and received oral fluconazole.

Four weeks later he returned with recurrent symptoms. CSF culture revealed a white blood cell count of 1930/mm<sup>3</sup>, 97% polymorphonuclear cells and 3% monocytes. He was transferred to our institution for further evaluation.

Brain and whole-spine magnetic resonance (MR) demonstrated a lobulated, nearly homogeneous-intensity mass in the posterior aspect of the foramen magnum extending within the cervical subarachnoid space down to the C-1 level (Fig 1A-C). Compared with CSF and the cord, it was of markedly increased signal intensity on noncontrast T1-weighted (566/11/2 [repetition time/echo time/excitations]) images. On T2-weighted (4000/90/1) images, the lesion was hypointense compared with CSF and slightly hyperintense compared with cord. There was mild distortion of the cerebellum and cervicomedullary junction. The posterior basiocciput appeared to be slightly remodeled by the mass, but there was no bone invasion. There was minimal contrast enhancement of the outer layer of the mass.

Suboccipital craniectomy and cervical laminectomy were performed with removal, and fixation, of the intact cyst. The resected cyst had a white, firm wall with an inner epithelial lining, which surrounded brown, nearly solid, material. Microscopically, the cyst contained macrophages, degenerating epithelial cells, and keratin. The majority of the epithelium was columnar and cuboidal (Fig 1D). The epithelium was one to two cell layers thick, the basal layer being predominantly cuboidal. The epithelial surfaces varied from ciliated, to microvillous, to flat. There were a few regions of simple squamous epithelium (Fig 1E). The epithelium lined a wall of highly fibrillar collagen. Portions of the mass were infiltrated with macrophages filled with blue-gray granular material that resembled the dead cellular debris and keratin contained within the cyst (Fig 1D). Some portions of the cyst wall were thinned and chronically inflamed, with macrophages outside of the cyst wall, suggesting prior leakage.

The patient has been followed for 2 years since this resection with no further episodes of meningitis.

---

Received January 27, 1995; accepted after revision April 12.

From the Departments of Radiology (S.S.G.) and Pathology (P.E.M.), University of Michigan Medical School (M.A.W.), Ann Arbor.

Address reprint requests to Dr Stephen S. Gebarski, Department of Radiology, University Hospital, B1D530G, Ann Arbor, MI 48109-0030.

AJNR 17:386-388, Feb 1996 0195-6108/96/1702-0386 © American Society of Neuroradiology

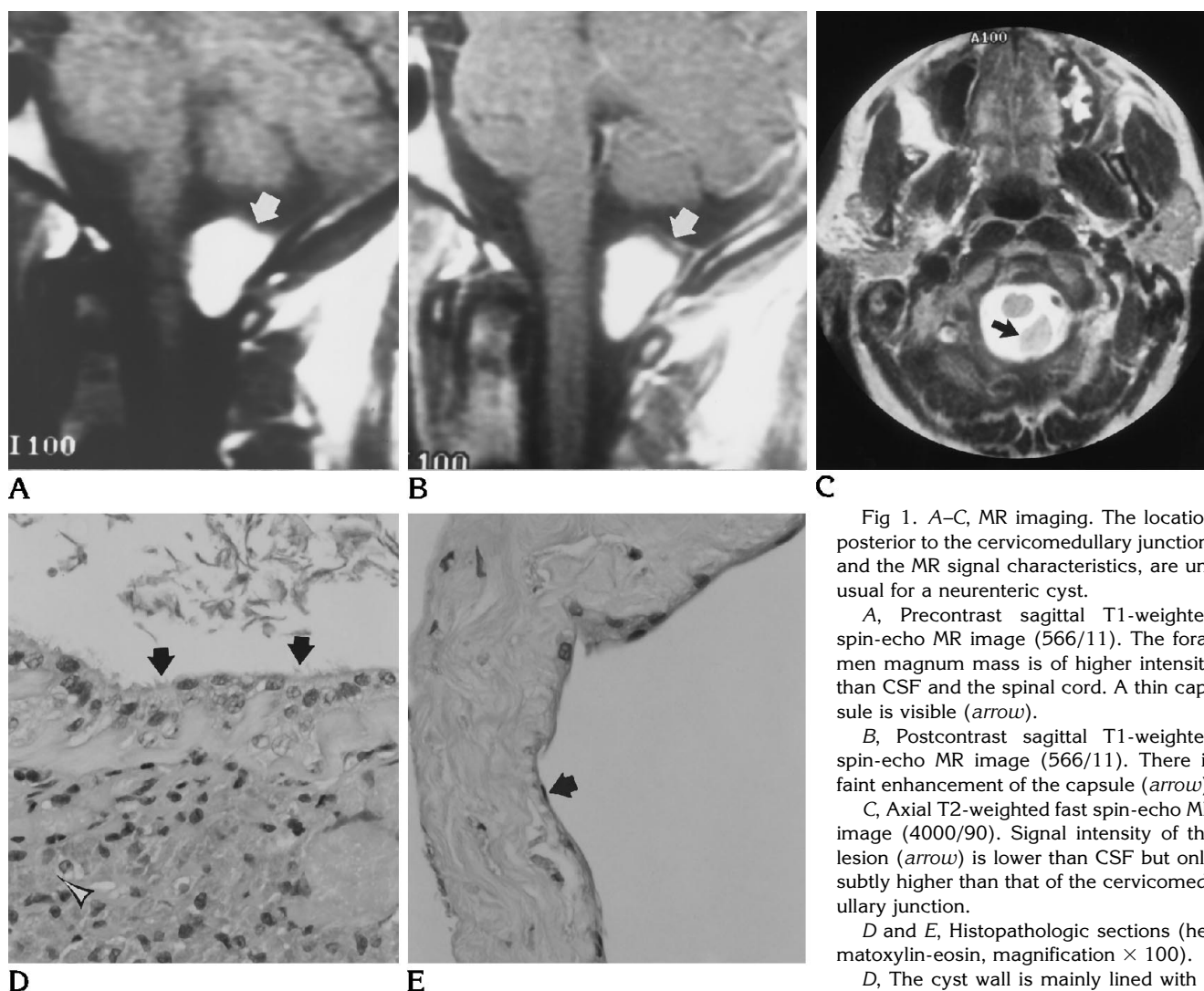

Fig 1. A–C, MR imaging. The location posterior to the cervicomedullary junction, and the MR signal characteristics, are unusual for a neurenteric cyst.

A, Precontrast sagittal T1-weighted spin-echo MR image (566/11). The foramen magnum mass is of higher intensity than CSF and the spinal cord. A thin capsule is visible (arrow).

B, Postcontrast sagittal T1-weighted spin-echo MR image (566/11). There is faint enhancement of the capsule (arrow).

C, Axial T2-weighted fast spin-echo MR image (4000/90). Signal intensity of the lesion (arrow) is lower than CSF but only subtly higher than that of the cervicomedullary junction.

D and E, Histopathologic sections (hematoxylin-eosin, magnification  $\times 100$ ).

D, The cyst wall is mainly lined with a ciliated and microvillous columnar and

cuboidal epithelium (arrows), favoring an endodermal origin. Macrophages (arrowhead) infiltrating the wall contain amorphous phagocytosed material that resembles the keratin and dead cellular debris that fill the cyst lumen.

E, A few portions of the cyst wall are lined with a simple squamous epithelium (arrow). Chronic pressure effects can induce the columnar and cuboidal epithelium to resemble a squamous epithelium.

## Discussion

Mollaret meningitis is a recurrent aseptic meningitis associated with polymorphonuclear-dominant CSF pleocytosis. Usually, there is also monocytosis with variably atypical cells. If they are markedly atypical, they are known as Mollaret cells (1–3). Although the cause of Mollaret meningitis is believed to be viral, two reports of epidermoid cysts causing Mollaret meningitis suggested that leakage from the cyst results in chemical meningitis (1, 2). Although Mollaret cells were not identified in our case, the dominant polymorphonuclear pleocytosis, the variable, atypical, monocytosis, and negative

CSF cultures are all consistent with Mollaret meningitis.

The unusual location and mixture of epithelial elements in our cyst somewhat confounds precise pathologic classification. However, the predominance of a ciliated and microvillous pseudostratified columnar and cuboidal epithelium argues for an endodermal origin (4). Neurenteric cysts have been reported in the posterior fossa, including the foramen magnum (5–8). However, such cysts are more common in the cervical and upper thoracic meninges (9), where they are usually anterior to the cord, associated with vertebral defects, and present with

spinal cord compression (10). Similar cysts can also occur in the lumbar spine (11).

The cytogenesis of the simple squamous epithelium in our cyst is uncertain. Cysts with mixed epithelium suggest either transition from arachnoidal cells to respiratory epithelium, or flattening of the epithelial cells from expansion of the cyst (12). We believe that it is most likely that the squamous epithelium in our case resulted from pressure caused by the cyst contents. Local regions of squamous cell metaplasia probably provided the keratin within the cyst contents. There was local wall thinning and inflammation, consistent with prior leakage. Macrophages found outside the wall of the cyst contained phagocytosed debris resembling cyst contents, further supporting prior leakage.

Epidermoid cysts causing Mollaret meningitis have been reported (1–3); leakage from neurenteric cysts is a rare cause of aseptic meningitis (11, 13). A review of MR imaging of neurenteric cysts has described their T1-weighted signal intensity as usually lower than that of the cord and equal to, or slightly higher than, that of CSF (8). The T2-weighted signal was reported usually to be higher than that of the cord but equal to, or slightly higher than, that of CSF. Although our pattern of signal changes is, therefore, unusual for neurenteric cysts, embryonic cysts can have many variations in protein content, hemorrhage, cholesterol content, and other materials (8). This would be especially true of lesions with mixed histology, such as ours. Portions of our lesion, if viewed without knowledge of the appearance of the other portions, could have been classified as coming from an epidermoid cyst. The location of our lesion posterior to the cervicomedullary junction, and the lack of neuraxis anomalies, are more commonly seen in epidermoid cysts but have been reported in neurenteric cysts (8).

Thorough imaging of the neuraxis is required in patients with clinical findings suggesting Mollaret meningitis. If the intracranial contents show no lesion, the spinal neuraxis needs to be searched.

## References

1. Achard JM, Lallement PY, Veyssier P. Recurrent aseptic meningitis secondary to intracranial epidermoid cyst and Mollaret's meningitis: two distinct entities or a single disease? A case report and a nosologic discussion. *Am J Med* 1990;89:807–810
2. Crossley GH, Dismukes WE. Central nervous system epidermoid cyst: a probable etiology of Mollaret's meningitis. *Am J Med* 1990;89:805–806
3. Mollaret P. La meningite endothelio-leucocytaire multirecurrente benigne: syndrome nouveau ou maladie nouvelle? Presentation de deux malades. *Bull Soc Med Hop Paris* 1944;60:121–122
4. Ghatak NR, Kasoff I, Alexander E. Further observations on the fine structure of a colloid cyst of the third ventricle. *Acta Neuropathol (Berl)* 1977;39:101–107
5. Afshar F, Schatz CL. Neurenteric cyst of the fourth ventricle. *J Neurosurg* 1981;54:836–838
6. Fabinyi GCA, Adams JE. High cervical spinal cord compression by a neurenteric cyst. *J Neurosurg* 1979;51:556–559
7. Walls TJ, Purohit DP, Aji WS, Schofield IS, Barwick DD. Multiple intracranial neurenteric cysts. *J Neurol Neurosurg Psychiatry* 1986;49:438–441
8. Brooks BS, Duvall ER, El Gammal T, Garcia JH, Gupta KL, Kapila A. Neuroimaging features of neurenteric cysts: analysis of nine cases and review of the literature. *AJNR Am J Neuroradiol* 1993;14:735–746
9. Burger PC, Scheithauer BW, Vogel FS. *Surgical Pathology of the Nervous System and Its Coverings*. 3rd ed. New York: Churchill Livingstone, 1991:617
10. Osenbach RK, Godersky JC, Traynelis VC, Schelper RD. Intracranial extramedullary cysts of the spinal canal: clinical presentation, radiographic diagnosis, and surgical management. *Neurosurgery* 1992;30:35–42
11. Larbrisseau A, Renevey F, Brochu P, Decarie M, Mathieu J. Recurrent chemical meningitis due to an intraspinal cystic teratoma. *J Neurosurg* 1980;52:715–717
12. Schelper RL. Brainstem subarachnoid respiratory epithelial cysts: report of two cases and review of the literature. *Hum Pathol* 1986;17:417–422
13. Naidich TP, McLone DG, Harwood-Nash DC. Spinal dysraphisms. In: Newton TH, Potts DG, eds. *Computed Tomography of the Spine and Spinal Cord*. San Anselmo, Calif: Clavadel Press, 1983: 326–328