

Generic Contrast Agents

Our portfolio is growing to serve you better. Now you have a *choice*.



[VIEW CATALOG](#)

AJNR

This information is current as of May 8, 2025.

MR Volumetric Analysis of The Piriform Cortex and Cortical Amygdala in Drug-Refractory Temporal Lobe Epilepsy

Pedro M. Gonçalves Pereira, Ricardo Insausti, Emilio Artacho-Pérula, Tuuli Salmenperä, Reetta Kälviäinen and Asla Pitkänen

AJNR Am J Neuroradiol 2005, 26 (2) 319-332
<http://www.ajnr.org/content/26/2/319>

MR Volumetric Analysis of The Piriform Cortex and Cortical Amygdala in Drug-Refractory Temporal Lobe Epilepsy

Pedro M. Gonçalves Pereira, Ricardo Insausti, Emilio Artacho-Pérula, Tuuli Salmenperä, Reetta Kälviäinen, and Asla Pitkänen

BACKGROUND AND PURPOSE: The assessment of patients with temporal lobe epilepsy (TLE) traditionally focuses on the hippocampal formation. These patients, however, may present structural abnormalities in other brain areas. Our purpose was to develop a method to measure the combined volume of the human piriform cortex and cortical amygdala (PCA) by using MR imaging and to investigate PCA atrophy.

METHODS: The definition of anatomic landmarks on MR images was based on histologic analysis of 23 autopsy control subjects. Thirty-nine adults with chronic TLE and 23 age-matched control subjects were studied. All underwent high-spatial-resolution MR imaging at 1.5T, including a tilted T1-weighted 3D dataset. The PCA volumes were compared with the control values and further correlated with hippocampal, amygdale, and entorhinal cortex volumes.

RESULTS: The normal volume was $530 \pm 59 \text{ mm}^3$ (422–644) [mean \pm 1 SD (range)] on the right and $512 \pm 60 \text{ mm}^3$ (406–610) on the left PCA (no asymmetry, and no age or sex effect). The intraobserver and interobserver variability were 6% and 8%, respectively. In right TLE patients, the mean right PCA volume was 18% smaller than in control subjects ($P < .001$) and 15% smaller than in left TLE ($P < .001$). In left TLE, the mean left PCA volume was 16% smaller than in control subjects ($P < .001$) and 19% smaller than in right TLE ($P < .001$). Overall, 46% (18/39) of the patients had a greater than 20% volume reduction in the ipsilateral PCA. There was bilateral atrophy in 18% (7/39). Patients with hippocampal volumes of at least 2 SDs below the control mean had an 18% reduction in the mean PCA volume compared with patients without hippocampal atrophy ($P < .001$). Ipsilaterally, hippocampal ($r = 0.756, P < .01$), amygdaloid ($r = 0.548, P < .01$), and entorhinal ($r = 0.500, P < .01$) volumes correlated with the PCA volumes.

CONCLUSION: The quantification of PCA volume with MR imaging showed that the PCA is extensively damaged in chronic TLE patients, particularly in those with hippocampal atrophy.

Temporal lobe epilepsy (TLE) is a localization-related epilepsy with typical clinical and electroen-

cephalographic characteristics (1, 2). Complex partial seizures originating from the temporal lobe are the single most common type of focal-onset seizure encountered in the adult population (3, 4).

One of the histopathologic landmarks of TLE (5) is hippocampal sclerosis (HS), present in up to 90% of surgically treated drug-refractory patients (6). Tissue damage to temporal lobe structures other than the hippocampus, including the amygdaloid complex and the adjacent entorhinal, perirhinal, and parahippocampal cortices, contributes to a lowered seizure

Received February 26, 2004; accepted after revision July 6.

From the Department of Neuroradiology (P.M.G.P.), Pedro Hispano Hospital, Matosinhos, Portugal; the Department of Medical Science (P.M.G.P.), Medical School, University of Beira Interior, Covilhã, Portugal; the Institute of Electronics Engineering and Telematics of Aveiro (P.M.G.P.), University of Aveiro, Aveiro, Portugal; the Department of Health Sciences and Regional Center for Medical Investigations (R.I., E.A.-P.), Human Neuroanatomy Laboratory, School of Medicine, University of Castilla-La Mancha, Albacete, Spain; the Department of Neurology (T.S., R.K.), Kuopio University Hospital, Kuopio, Finland; and the Epilepsy Research Laboratory (A.P.), A. I. Virtanen Institute for Molecular Sciences, University of Kuopio, Kuopio, Finland.

Sponsored by Grant BD 18498/98 for P.M.G.P. (The Science and Technology Foundation), the Grünenthal Foundation and the Gulbenkian Foundation, Portugal, Grant FIS 00/468 (Ministry of Health), and Grants PAI 02–022 and GC 02–022 (Department of Science and Technology, Government of Castilla-La Mancha), Spain, and the Academy of Finland, The Sigrid Juselius Founda-

tion, the Kuopio University Hospital Research Fund, the University of Kuopio, and the Vaajasalo Foundation, Finland.

Address reprint requests to Asla Pitkänen, MD, PhD, Epilepsy Research Laboratory, A.I. Virtanen Institute for Molecular Sciences, University of Kuopio, P. O. Box 1627, FIN-70 211 Kuopio, Finland, E-mail: asla.pitkanen@uku.fi.

© American Society of Neuroradiology

threshold, seizure spread, and cognitive decline in TLE (7–14).

An additional mesio-temporal region that may be involved in the physiopathologic findings of TLE comprises the piriform and periamygdaloid cortices. These structures share with the hippocampus an allocortical organization (15) and are core elements of the limbic system.

The piriform cortex (PC) is an olfactory-related, small region located rostromedial to the amygdala, overlying the fundus of the endorhinal sulcus. It receives primary olfactory projections from the olfactory bulb, as well as from other olfactory structures such as the anterior olfactory nucleus, sends projections to different limbic structures such as the entorhinal cortex (16–18), and is a major recipient of sensory afferents, but additional targets also comprise the periamygdaloid and the entorhinal areas. The efferent circuitry from the PC terminates mainly in the neighboring periamygdaloid cortex (PAC) and in the anterior and posterior cortical amygdala nuclei (19). Additionally, the PC, PAC and cortical amygdala nuclei share a similar functional processing of sensory-evoked activity (20) and therefore can be grouped as a PC-cortical amygdala area.

The PC has received little attention in human epilepsy studies (21), although it has a critical role in the generation of epileptogenic and ictogenic networks in experimental TLE (22, 23).

A number of studies carried out in animal models of TLE demonstrated that the PC is activated early during focal seizure activity. For example, studies by using c-Fos immunohistochemistry (24, 25) or deoxyglucose autoradiography (26) indicate that the PC becomes activated and damaged during the first hour after the initiation of prolonged seizure activity (24, 27). If status epilepticus is not stopped, neuronal loss becomes more severe and extensive (28–30). Consistent with histologic observations, MR imaging studies of rat tissue *ex vivo* after SE demonstrate that the PC is one of the most sensitive areas to damage caused by prolonged focal seizure activity (31, 32). Moreover, PC damage is associated with the development of spontaneous focal-onset seizures after SE (33).

The PC is also prone to activity-dependent plasticity. In studies of the kindling model of TLE, the PC is easier to kindle than the amygdala, hippocampus, or adjacent cortex (34–36). Further, the PC is a critical generator of seizure activity within the temporal lobe as spontaneous interictal discharges first appear in the PC in the kindled brain (37) before they spread to other brain areas (35, 38). In particular, the area tempestas (39), which is a small region located in the piriform cortex, is proposed to have a pivotal role in seizure spread in rodents (40, 41) and in nonhuman primates (42). Finally, the PC and PAC plus the adjacent cortical amygdaloid nuclei are key areas for processing olfactory information (18, 43).

Based on previous studies, olfactory sensations are not uncommon as an early sign of seizure onset in patients with TLE, particularly if the primary focus is in the amygdala (44), which is probably related to the

heavy interconnections between the cortical amygdaloid nuclei and the PC (rodents: [45, 46]; primates: [47]). Together, these data suggest a role for the PC in ictogenesis as well as in the symptomatology of TLE. To date, however, there have been no attempts to investigate the contribution of piriform and cortical amygdala (PCA) atrophy to the human TLE syndrome.

We hypothesized that the piriform and cortical amygdala is damaged in a subpopulation of patients and, further, it is most damaged in patients with lesions in other temporal lobe structures (e.g., amygdala, hippocampus, entorhinal cortex). Therefore, we first defined the anatomic landmarks of the PCA in histologic sections of control brains as a guide for identification of the PCA in coronal MR images. We then investigated the occurrence of PCA damage by quantifying the degree of atrophy as well as its association with the volumes of hippocampus, amygdala, and entorhinal cortex in patients with chronic TLE. Part of this work was published in abstract form (48).

Methods

Subjects and Tissue Preparation for Histologic Examination

Twenty-three temporal lobes from 21 cases (two cases had both hemispheres studied) from a series of 44 autopsies were analyzed (12 men, nine women; mean age, 41 ± 14 years; range, 16–65 years). All the subjects were reported as clinically neurologically normal at the time of death. All cases had coronal sections cut perpendicular to the line between the anterior and posterior commissures and covered the entire PCA area. The right hemisphere was available for study in 14 cases and the left in nine cases. No differences were observed in the lamination, subfields, or topographic relation between the piriform and adjacent perirhinal and periamygdaloid cortices and amygdalo-hippocampal transitional area between the left and right hemispheres. All cases were determined neuropathologically normal, thus excluding abnormalities of the central nervous system that could impair the identification of the cytoarchitectonic boundaries.

Protocols for fixation, cryoprotection, cutting, and storage of human brain were performed as described previously (49) and the cytoarchitectonic analysis followed the methodology of Insausti et al (50). Sections were spaced 250 μm , and every eighth section was analyzed, that is, with an interval of one-half mm.

The piriform and periamygdaloid cortices areas were grouped together (PCA) first because they are closely related both anatomically and functionally (15, 18–20, 43). The periamygdaloid cortex (PAC) is located underneath the PC in the rostral medial temporal lobe and is made up of five subfields (PAC₀, PAC₁, PAC₂, PAC₃, PAC₅). The PC originates a great number of associational projections to other olfactory and cortical structures. Furthermore, the PC and PAC grouped together offered a more sizeable amount of tissue to be determined volumetrically.

A volume was estimated by using the Cavalieri method, an unbiased stereological procedure that allows an efficient and precise estimation of the volume of a structure of arbitrary size and shape through a series of parallel planes of the structure spaced at a constant distance (51, 52). Applying a test point graticule on the PCA regions and counting those test points hitting the PCA region, we obtained the unbiased estimate of volume of the PCA [$\text{est}V(\text{PCA})$] according to the following equation,

$$\text{est}V_{(\text{PCA})} = t \cdot (a/p) \cdot (P_1 + P_2 + \dots + P_n)$$

TABLE 1: Normalized volumes and asymmetry ratios of the right and left hippocampus, amygdala complex and entorhinal cortex

Group	Hippocampus	Δ HC	Amygdala	Δ AMY	Entorhinal Cortex	Δ EC
Controls (n = 23)						
Right	3623 \pm 468 (2825–4579)		2333 \pm 263 (1983–2882)		1400 \pm 279 (965–2088)	
Left	3412 \pm 347 (2898–4186)	8.1 \pm 6.2	2484 \pm 400 (2041–3372)	9.0 \pm 7.4	1399 \pm 210 (1038–1809)	9.3 \pm 7.3
Right TLE (n = 18)						
Right	3131 \pm 1082 (1288–4404)		2336 \pm 404 (1501–3303)		1272 \pm 240 (999–1904)	
Left	3434 \pm 539 (2507–4474)	25.4 \pm 21.4	2459 \pm 244 (2149–3027)	11.2 \pm 11.0	1230 \pm 176 (942–1580)	13.3 \pm 9.8
Left TLE (n = 21)						
Right	3488 \pm 591 (2360–4189)		2351 \pm 352 (1774–3286)		1370 \pm 272 (839–1929)	
Left	2851 \pm 912 (1237–3840)	26.2 \pm 24.5	2355 \pm 395 (1657–2909)	10.1 \pm 10.7	1248 \pm 220 (934–1782)	12.8 \pm 10.3

All volumes are presented as mean \pm one standard deviation of the mean (range) and given in mm³. Asymmetry ratios (Δ) are presented as mean \pm one standard deviation of the mean and given in percentages. HC indicates hippocampus; AMY, amygdala; EC, entorhinal cortex; TLE, temporal lobe epilepsy.

where P_1, P_2, \dots, P_n denote the number of test points hitting PCA on each consecutive section, t is the sectioning interval for the n consecutive sections, and a/p is the area associated with each test point (in our study, $t = 0.5$ mm. and $a/p = .49$ mm²). We estimated that about 6% of the PCA sections were lost (damage, interval between blocks, etc.), and the quantification could not be made by interpolation of previous and following sections.

The precision of the volume estimates when using the Cavalieri method and the point counting method was assessed by the equation (53),

$$CE(estV) = \left(\sum_{i=1}^n P_i \right)^{-1} \cdot \left(\frac{1}{12} \left(3 \sum_{i=1}^n P_i^2 + \sum_{i=1}^{n-2} P_i P_{i+2} - 4 \sum_{i=1}^{n-1} P_i P_{i+1} \right) + 0.0543 \left(\frac{\bar{B}}{\sqrt{\bar{A}}} \right) \left(n \sum_{i=1}^n P_i \right)^{1/2} \right)^{1/2}$$

where \bar{A} and \bar{B} denote the mean transect area and boundary length respectively. The estimation of the $\bar{B}/\sqrt{\bar{A}}$ is a shape coefficient that measures the shape of the PCA profiles through the sections. Shape coefficient was measured in all cases despite the great stability of it. The range of values between different samples was 4.8–5.4 with a mean of 5.1.

The contribution of the point counting to overall estimation of the CE (estV) is, in general, negligible compared with the contribution of differences between sections. The study includes the estimation of the contribution of the point counting to the precision of the Cavalieri estimate of volume of the PCA according to the following equation,

$$estCE \left(\sum_{i=1}^n P_i \right) = \left[0.0724 \cdot \frac{\bar{B}}{\sqrt{\bar{A}}} \cdot \frac{\sqrt{n}}{\left(\sum_{i=1}^n P_i \right)^{3/2}} \right]^{1/2}$$

Thus, the contribution to the overall CE due to the variation between section areas of the PCA can be predicted from the equation,

$$CE^2(estV)_s = CE^2(estV)_t - CE^2 \left(\sum P \right)$$

where subscript s and t means section and total respectively.

MR Imaging

Subjects for MR Imaging. The control group included 23 healthy individuals (11 men, 12 women), with a mean age of 32 ± 10 years (mean \pm 1 SD; range: 21–52 years) who were interviewed to exclude any neurologic or psychiatric diseases.

The patient group included 39 adults (17 men, 22 women) with chronic TLE, evaluated at the Department of Neurology at the Kuopio University Hospital in Finland. Only patients that did not have any identified etiology underlying their epileptic disorder were chosen to minimize the contribution of various etiologic factors to the cortical atrophy. Diagnosis of TLE was established on the basis of medical history, neurologic examination, electroencephalography (EEG), and qualitative MR imaging, including high-resolution T1- and T2-weighted, proton attenuation, inversion-recovery, and fluid-attenuation inversion recovery scans. Seizure symptomatology and noninvasive EEG data were used to determine the laterality of TLE. On the basis of EEG recordings, 18 patients had TLE with a unilateral seizure focus on the right and 21 patients had a seizure focus on the left. At the time of the MR image, the mean age of the patient group was 34 ± 9 years (range: 16–53 years). Total lifetime seizure number was calculated as described previously (54).

MR Image Acquisition. Patients and control individuals underwent imaging on a 1.5T Magnetom (Siemens, Erlangen, Germany) by using a standard head coil and a tilted coronal 3D magnetization-prepared rapid acquisition gradient-echo sequence with the following parameters: (TR/TE/NEX), 10/4/1; inversion time, 250 ms; flip angle, 12°; FOV, 250 mm; matrix, 256×192 . This resulted in 124–128 contiguous T1-weighted images with a 1.5- to 2.0-mm section thickness oriented perpendicular to the long hippocampal axis, which were further reconstructed to 2.0-mm-thick contiguous sections oriented perpendicular to the line drawn between the anterior and posterior commissures at the individual midsagittal level (similar to the histologic plane of section). Consequently, the reconstructed MR images and the histologic sections had an identical in-plane orientation and spacing, which facilitated the identification of the anatomic boundaries. Using a different in-plane orientation on MR imaging would make the histologic boundaries difficult to reproduce and another MR imaging section thickness would impair the definition and contrast of the images (if less than 2.0-mm-thick) or enhance the partial volume effects (if larger than 2.0-mm-thick). According to the histologically defined landmarks, the boundaries of the PCA were drawn manually by using a trackball-driven cursor.

To minimize the effect of a possible bias, the cases were analyzed in random order without knowledge of the side of the epileptic focus.

The volumetric analysis of the hippocampus (55), amygdala (7) and entorhinal cortex (54), from these cases was previously reported (see Table 1 for a brief description of the results).

Definition of the PC and Cortical Amygdala Borders in Histologic Sections

The histologic appearance and location of the PC (area 51 of Brodmann [56]), the cortical amygdaloid nuclei including the

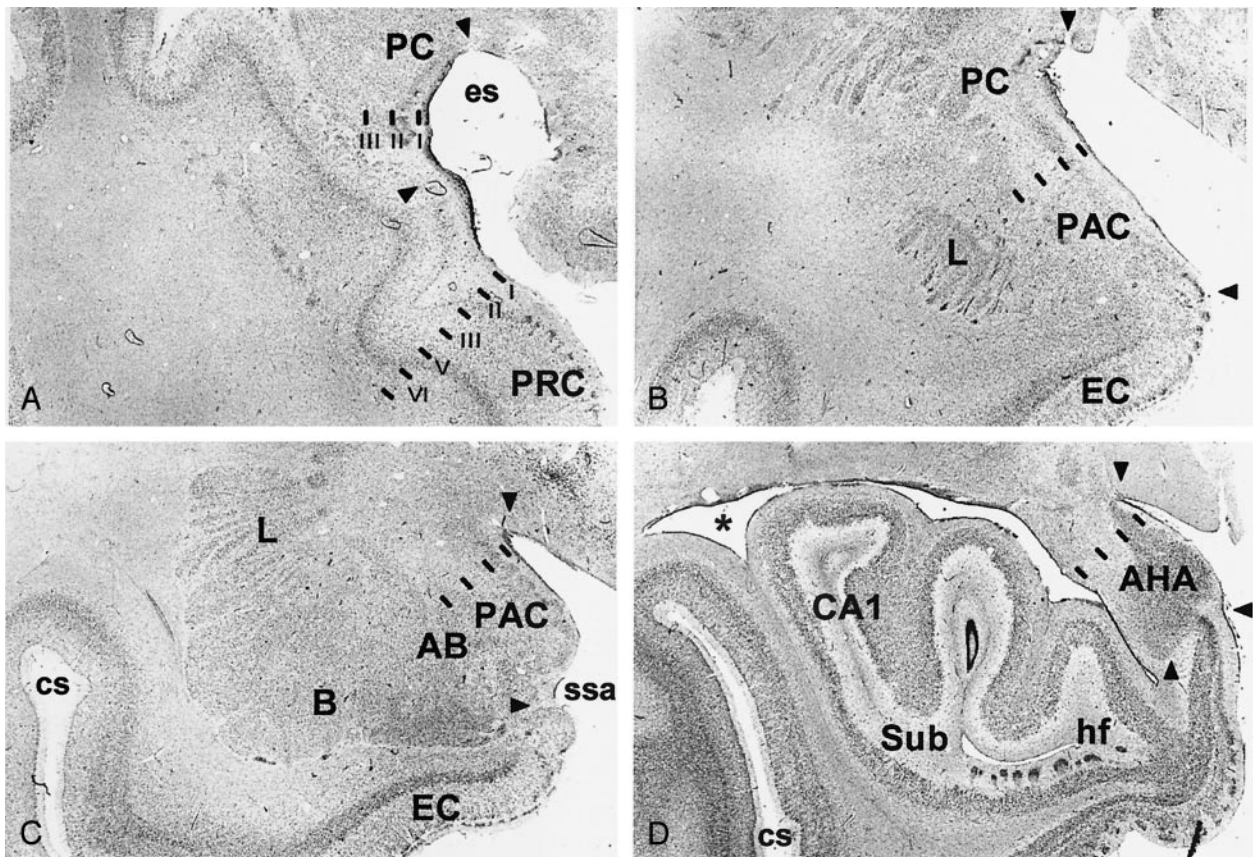

FIG 1. Brightfield photomicrographs of thionin-stained sections on the coronal plane show cytoarchitectonic borders (arrowheads) of the different components of the piriform cortex-cortical amygdala (PCA) region as defined in the present study. A is the most rostral (at the level of the *limen insulae*) and D is the most caudal (hippocampal head). PC indicates piriform cortex; PRC, perirhinal cortex; es, endorhinal sulcus; PAC, periamygdaloid cortex; L, amygdala lateral nucleus; EC, entorhinal cortex; AB, amygdala accessory basal nucleus; B, amygdala basal nucleus; ssa, *sulcus semiannularis*; cs, *colateral sulcus*; AHA, amygdalo-hippocampal area; CA1, hippocampal field 1; Sub, subiculum; hf, hippocampal fissure; asterisk, lateral ventricle. Scale bar equals 2 mm.

anterior cortical nucleus, medial nucleus, and periamygdaloid cortex, as well as the amygdalo-hippocampal area are shown in Figure 1 (for nomenclature of the human amygdala, see [57]). Together they form a ribbon located around the *limen insulae* and share a common trilaminated structure (58–61) that defines the paleocortex. Next, we describe the major anatomic landmarks used to identify each of these cortical regions in a rostral to caudal direction (Fig 2).

Piriform Cortex. The most rostral aspect of the PC is located in the caudolateral portion of the orbitofrontal cortex where it is situated lateral and ventral to the lateral olfactory tract. From there, it extends to the dorsal medial temporal lobe where its major portion is located, and terminates in the periamygdaloid region where it fuses with the cortical amygdala. In Nissl preparations, the PC has a characteristic prominent S-shape, due to a cell-sparse layer I and densely packed layer II that is composed of large pyramidal cells. Deep to layer II lies a thicker and less-densely packed layer III of slightly larger pyramidal cells (Fig 1A).

Although the boundaries of the PC can be easily identified from the adjacent cortices in Nissl-stained histologic sections, there are no clues to outline its borders on correspondent MR images, particularly in the frontal lobe. Therefore, to obtain a more reliable estimate of the PC volume, we focused on the temporal extension of the PC. Based on histologic assessment, the frontal aspect of the PC forms a fairly minor portion of the PC (10–15% of the total PC volume) (47). There are also no landmarks for placing the border between the PC and the cortical amygdaloid nuclei (the anterior cortical nucleus). Therefore, the neighboring cortical amygdala and the amygdalo-hippocampal area were included in the analysis.

The region of volume measurement was the PCA and includes the PC located in the temporal lobe, anterior cortical nucleus of the amygdala, medial nucleus of the amygdala, nucleus of the lateral olfactory tract, periamygdaloid cortex (PAC₀, PAC₁, PAC₂, PAC₃ and PAC₅ subfields), posterior cortical nucleus of the amygdala, and the amygdalo-hippocampal area (Fig 1).

Histologic analysis of 23 hemispheres demonstrated that the PC in the temporal lobe begins at the level of the *limen insulae* (LI, or frontotemporal junction, formed at the junction between the frontal and temporal lobes) in 21 of 23 cases (Figs 3 and 4A). In two cases, the rostral border of the PC was approximately 1 mm rostral to the LI. Therefore, the coronal MR imaging section containing the LI was demarcated as the section containing the most rostral portion of the PC (Fig 5). At this level, the dorsal border of the PC was drawn at the fundus of the endorhinal sulcus (Figs 1A and 5). In histologic sections, the mediolateral extent of the PC occupies approximately 30% of the distance from the convexity of the rostral-most portion of the *gyrus semilunaris* (the most medial prominence of the medial temporal lobe) (Fig 5) to the fundus of the endorhinal sulcus (Fig 5). From this level caudally, and as far as the rostral limit of the amygdala, the PC occupied progressively a larger proportion of the gray matter on the medial aspect of the medial temporal lobe, up to 80% on the section immediately anterior to the beginning of the amygdala (Fig 5). The most caudal section where the PC is present is located approximately 6 mm caudal to the LI (Fig 5). At this level, its mediolateral extent is highly variable and no larger than 20% of the total distance between the fundus and the *gyrus semilunaris*. Here,

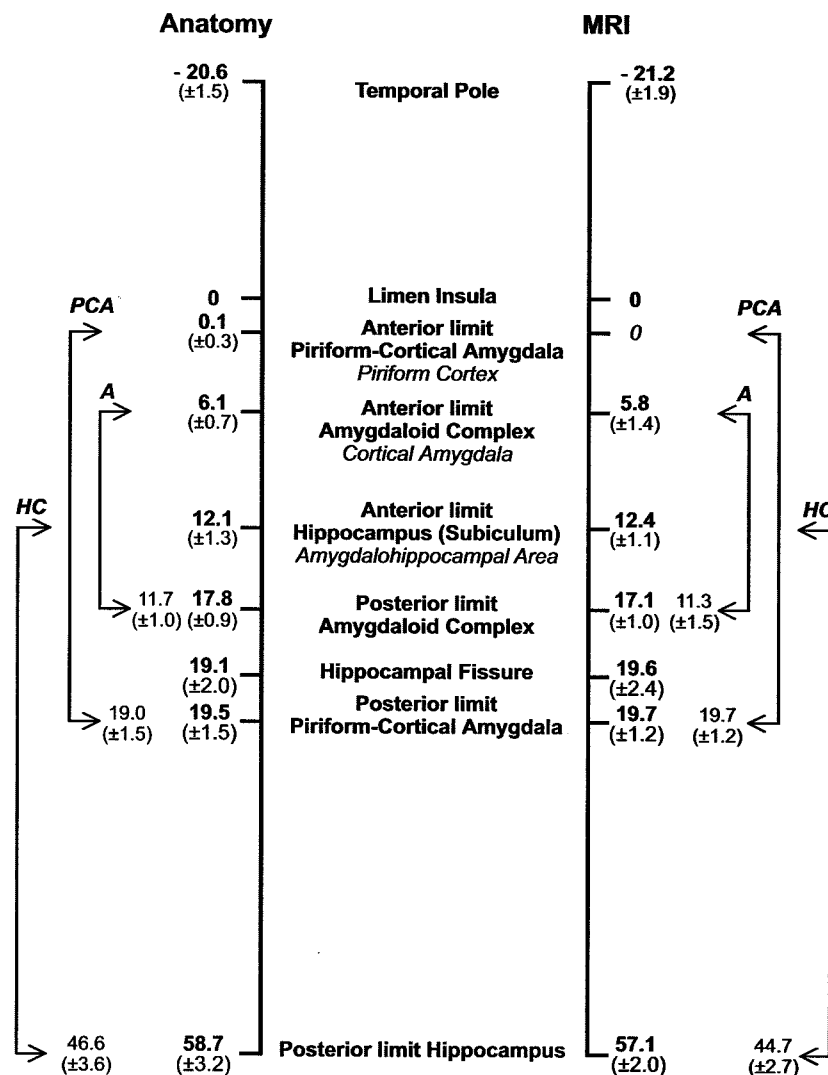

FIG 2. Schematic representation of the rostrocaudal location and extent of the major landmarks relative to the *limen insula* (set at 0) used to define the PCA. Numbers on the left (mean distance in millimeters \pm SD) were calculated from control histologic cases (23 temporal lobes) and on the right from the MR imaging control group (46 temporal lobes). The values between arrows depict the mean (\pm 1 SD) distances between the rostro-caudal limits of the PCA, the amygdaloid complex (A), and the hippocampus (HC).

the cortical amygdala occupies most of the dorsal surface of the medial temporal lobe. In histologic sections, the thickness of the PC reaches 1 mm throughout its full rostro-caudal extent. Because the thickness of the adjacent perirhinal cortex is 4 mm, the thickness of the PC can be estimated to be one-fourth (25%) that of the perirhinal cortex in coronal MR images.

Cortical Amygdala. The cortical amygdala is the most caudal segment of the olfactory allocortex, located on the medial surface of the human temporal lobe (62). It is composed of several superficial amygdaloid nuclei with defined cytoarchitectonic, chemoarchitectonic, and connectional characteristics (for nomenclature, see [57]). The present volumetric analysis included the cortical nuclei of the amygdala (cortical amygdala, for short, composed of the anterior cortical nucleus, the medial nucleus, the nucleus of the lateral olfactory tract, olfactory amygdala [63]), the periamygdaloid cortex (PAC₀, PAC₁, PAC₂, PAC₃, and PAC₅ subfields), and the posterior cortical nucleus (Fig 1). Rostrally, the cortical amygdala is located caudal and ventral to the PC (Fig 1B) and caudal to the perirhinal cortex (PRC) (Fig 1A). It extends down to the ventral bank of the *sulcus semiannularis* (ssa) where it borders the entorhinal cortex (Fig 1B-C). At caudal levels it becomes continuous with the amygdalo-hippocampal transitional area (Fig 1D).

Rostrally, the cortical amygdala (including the PAC₀) appears at the level of the beginning of the amygdala approximately 6 mm caudal to the LI (64) (Figs 1B and 5). At this level,

the cortical amygdala occupies approximately 80% of the mediolateral extent of the cortex in the dorsal aspect of the medial temporal lobe (see above). One section caudally, where the amygdaloid complex is larger (Fig 5) and often the temporal horn of the lateral ventricle is present, the cortical amygdala (including the anterior cortical nucleus, nucleus of the lateral olfactory tract, PAC₃, and PAC₅) extends as far as the border with the rostromedial portion of the entorhinal cortex at the fundus of the *sulcus semiannularis* (49). In cases, where the *sulcus semiannularis* is not apparent, the border defined by the line extending medially from the white matter to the surface of the brain was used as the ventral border of the cortical amygdala (Fig 5) (50). At the beginning of the subiculum at the head of the hippocampus (64), the cortical amygdala (medial nucleus, posterior cortical nucleus, PACs) becomes continuous with the amygdalo-hippocampal transitional area (AHA) (Fig 1D).

Amygdalo-hippocampal Transitional Area. This transitional area between the hippocampus and the amygdala (65) continues caudally the *gyrus semilunaris*, approximately at the level of the *diverticulum unci* (66). The caudal end of the cortical amygdala comes into close contact with the amygdalo-hippocampal transitional area (AHA), which establishes the link between the rostral extremity of the uncus hippocampal allocortex and the caudal end of the olfactory amygdala. Due to the lack of any apparent landmarks to separate the AHA from the cortical amygdala, it was included in the volumetric measurement.

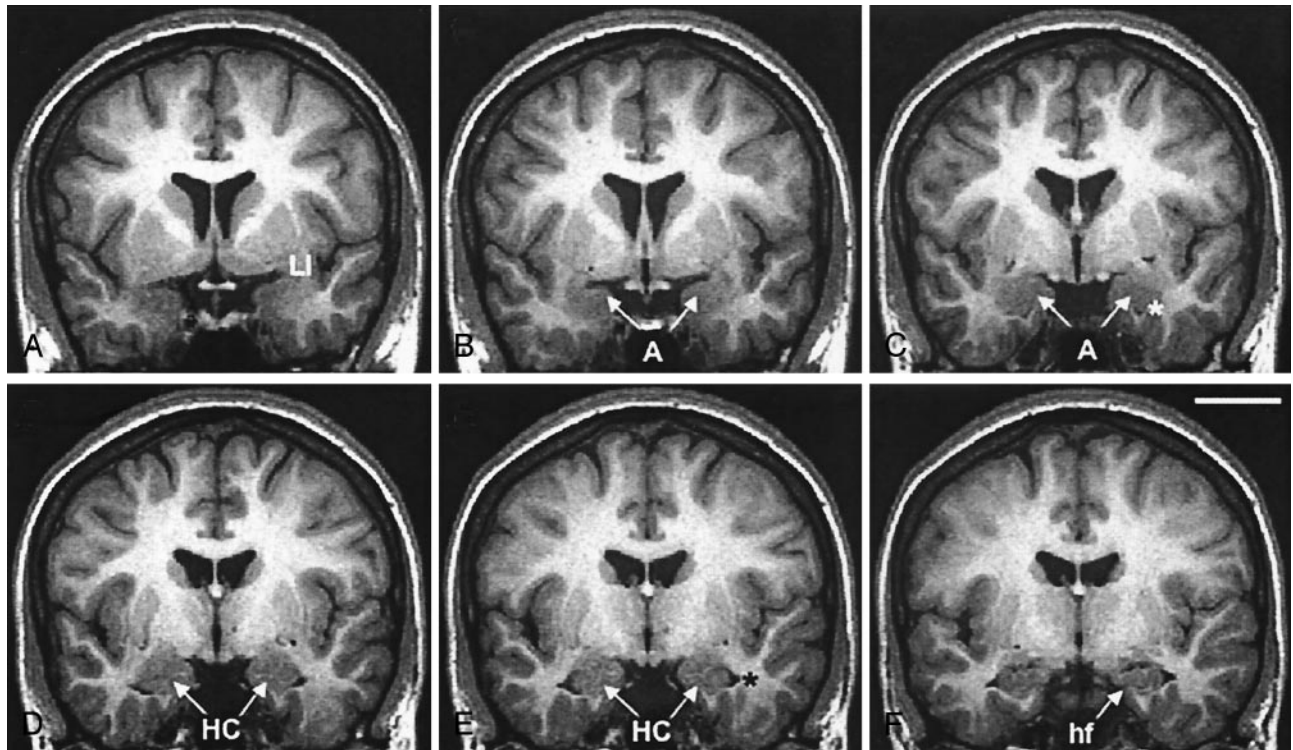

FIG 3. Successive 2-mm coronal MR images demonstrate the location of the PCA. A is the most rostral and F is the most caudal. A, Shows the limen insulae (LI); B, first section where the characteristic ovoid shape of the amygdala (A) can be recognized; C, full extent of the amygdala (A) with lateral ventricle appearing underneath (asterisk); D, appearance of the rostral hippocampus (HC); E, rostral hippocampus at the level of the hippocampal head and lateral ventricle (asterisk); and F, hippocampal fissure (hf; arrow). Scale bar equals 20 mm (applies to all panels).

The amygdalo-hippocampal area becomes apparent at the caudal part of the *gyrus uncinatus*, rostral to the hippocampal fissure (Fig 1D). The caudal limit of the AHA was coincident with the beginning of the hippocampal fissure in most of the cases.

Definition of the PCA Borders on Coronal MR Images

The PCA was outlined from the rostral to caudal direction, according to the MR imaging step-by-step protocol defined below. Before PCA measurements in TLE patients, ten randomly assigned control subjects were selected for intra- and interobserver tests to assure the reproducibility of the protocol. Measurements of TLE subjects were performed by a single investigator (P.M.G.P.) who was blind to the patient's clinical and electroencephalographic characteristics. In cases where the cortical boundaries were not clear, a second opinion (T.S.) was obtained.

The localization of the PCA region in the medial temporal lobe is presented in coronal MR images in Figures 3 and 4 and schematically in corresponding line-drawings in Figure 5.

Step 1

The coronal MR image containing the LI was selected (Figs 3A, 4A and 5). At this level, the PCA is composed of the PC, which was not identifiable in terms of different contrast. Therefore, based on histologic analysis, the PCA outline was drawn to include 30% (approximately one-third) of the distance from the *endorhinal sulcus* to the most convex point of the medial temporal lobe. Its thickness was determined to be one-fourth (25%) of the thickness of the adjacent perirhinal cortex (PRC), as indicated on Figure 4A.

Step 2

In the next section (Figs 4B and 5), the PCA occupies one-half (50%) of the distance from the *endorhinal sulcus* to the *gyrus semilunaris* (most medial bump of the medial temporal cortex). Caudal to this level, the PCA included three-fourths (75%) of that distance (Figs 4C and 5) up to the appearance of the amygdala. Its thickness was drawn as 25% of that of the PRC, as in step 1, and as indicated on Figure 4B.

Step 3

Next, the characteristic ovoid shape of the amygdala became visible on MR images (Figs 3B, 4D and 5). At this level, the entire cortex from the fundus of the *endorhinal sulcus* to the most medial point of the *gyrus semilunaris* on the medial temporal cortex was included into the PCA. If the *sulcus semiannularis* was already present, the fundus of the sulcus was considered to be the ventral limit of the PCA. The entire thickness of the cortex was included in the PCA.

Step 4

On the next 2.0-mm MR image (Figs 4E-F and 5), the cortex extending from the *endorhinal sulcus* to the fundus of the *sulcus semiannularis* was included in the PCA. The entire thickness of the cortex was included in the PCA.

Step 5

Starting approximately 12 mm from the LI, the amygdala is at its largest and the temporal horn of the lateral ventricle appears ventrolateral to the amygdala (Figs 3C, 4G and 5). At this level, the *sulcus semiannularis* is near its end, and it may be either absent or show a shallow appearance on MR images. If

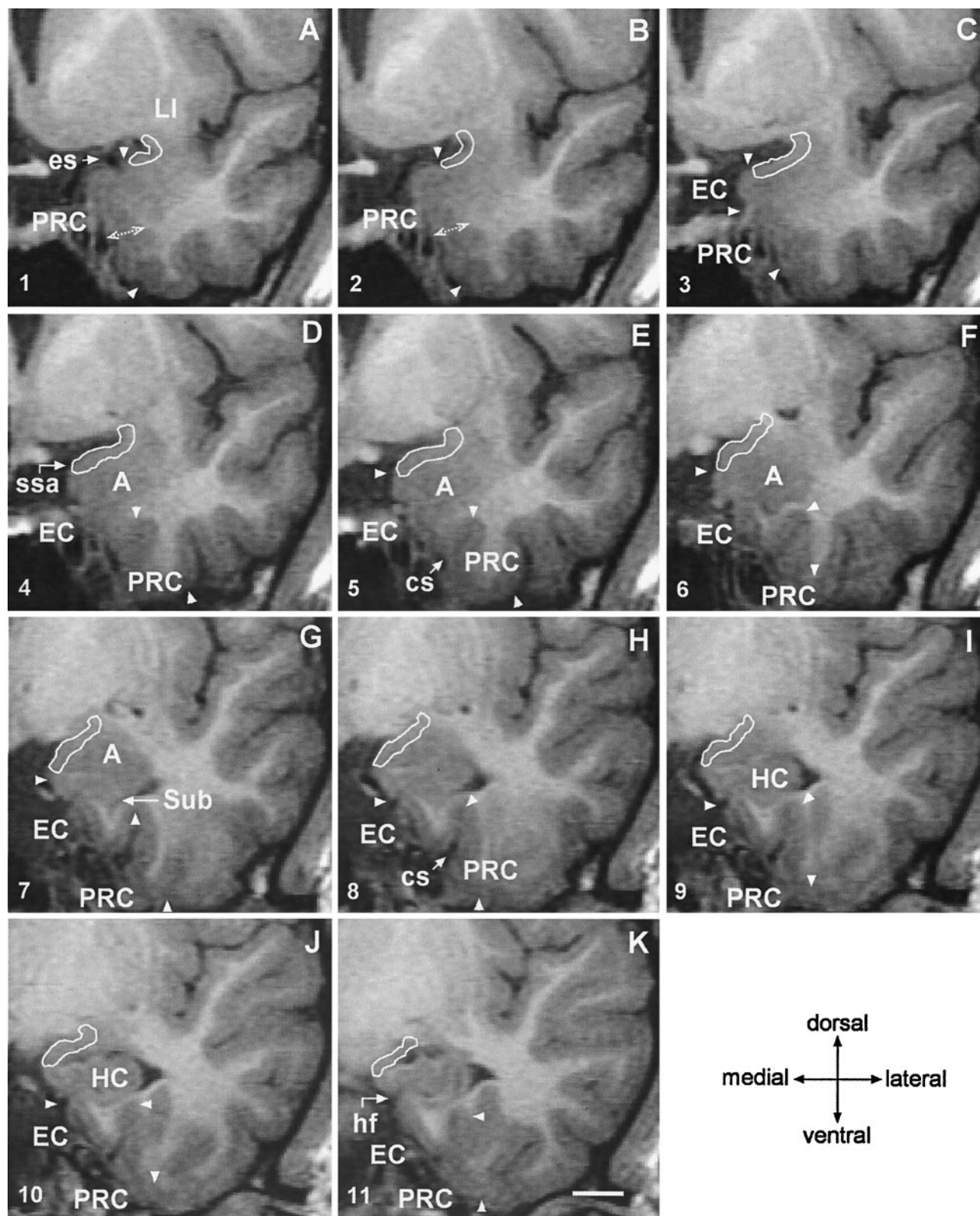

FIG 4. Coronal 2-mm-thick MR images from a control subject demonstrate the outline of the PCA at different rostrocaudal levels. Line drawings of the same MR imaging sections demonstrating more anatomic details are shown in Figure 5 (numbers in the lower left corner correspond to the levels of the line-drawings). A is the most rostral and K is the most caudal. In panels A and B, the thickness of the perirhinal cortex, which serves as reference for the thickness of the PCA is indicated. Panel C marks the anterior-most limit of the entorhinal cortex. In panels D, E and F, the characteristic ovoid shape of the amygdala can be recognized. Panel G shows the appearance of the subiculum. Panels H–K show the hippocampal head. EC indicates entorhinal cortex; cs, *colateral sulcus* (arrow); A, amygdala; es, *endorhinal sulcus* (arrow); HC, hippocampus; hf, *hippocampal fissure* (arrow); LI, *limen insulae*; PRC, perirhinal cortex; ssa, *sulcus semiannularis* (arrow); Sub, subiculum; and arrowheads, boundaries of the entorhinal and perirhinal cortices. Scale bar equals 10 mm (applies to all panels).

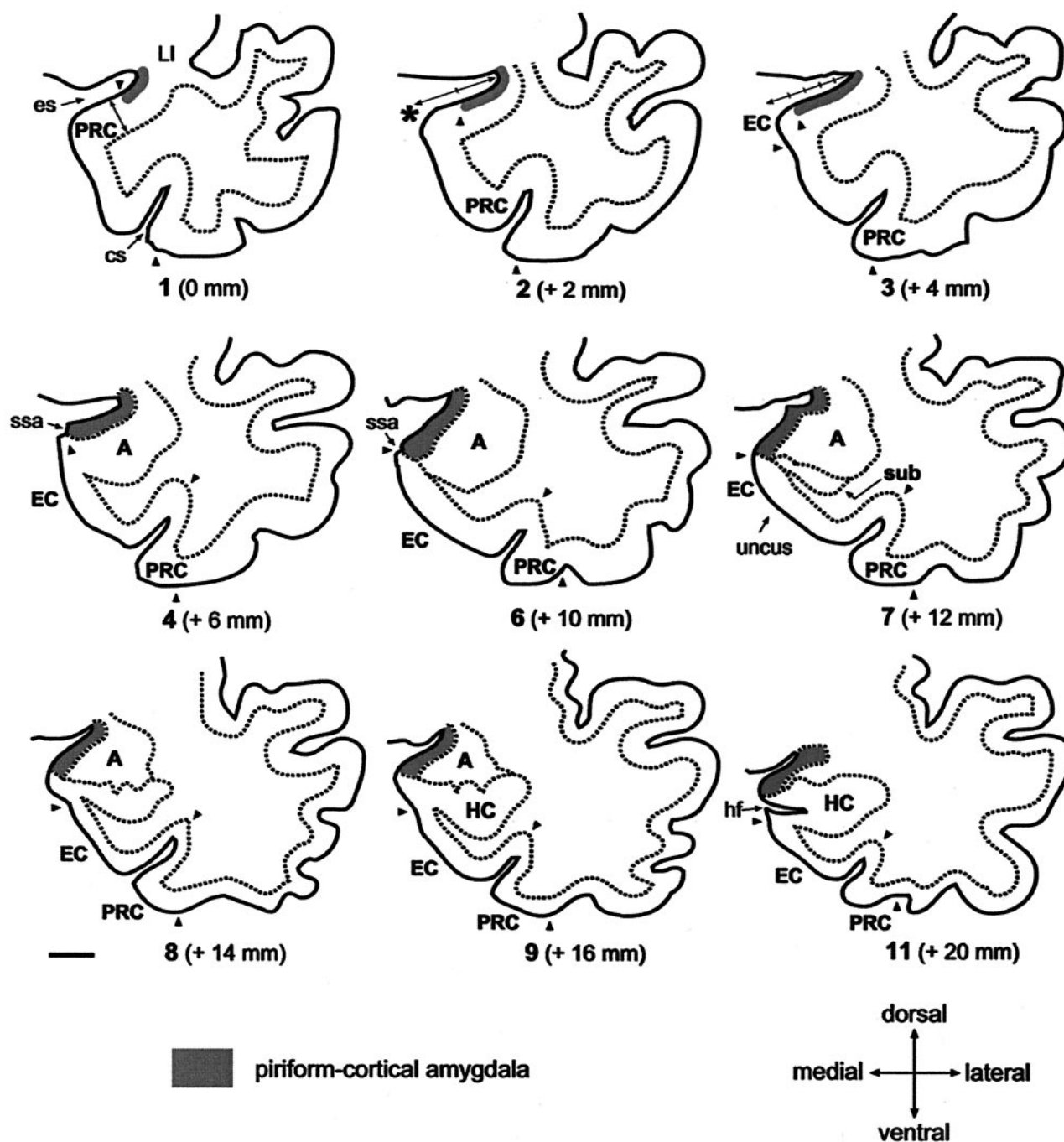

FIG 5. Line-drawings corresponding to MR images in Figure 4 summarize the anatomic landmarks used to draw the outlines of the PCA. Only the images displaying critical landmarks are shown. In section #1 (Fig 4A), the appearance of the *limen insulae* (LI) marks the reference level for outlining the PCA. At this level, the PCA extends 30% of the distance between the *endorhinal sulcus* (es) to the most convex point of the medial temporal cortex (asterisk). Its thickness reaches 25% that of the adjacent perirhinal cortex (PRC). In section #2 (Fig 4B), the PCA occupies 50% of the distance of the *endorhinal sulcus*-medial temporal lobe convexity (arrow). Its thickness is 25% of that of the adjacent PRC. In section #2 (Fig 4C), the PCA extends down as far as the continuation of the limit of the white matter at its crossing with the pial surface (alternatively, if it were absent, the limit is given by the visualization of the sulcus semiannularis). This distance represents up to 80% of the distance of the es-medial temporal lobe convexity. The PCA borders ventrally the most medial aspect of the entorhinal cortex (EO subfield) (49). Its thickness is 25% that of the adjacent PRC. Section #4 (Fig 4D) is at the level of the rostralmost portion of the amygdala. At this level, the PCA extends from the *endorhinal sulcus* down to the *sulcus semiannularis* (ssa), or in its absence, as in the previous level. Its thickness encompasses the entire cortical gray matter. In section #6 (Fig 4F), the amygdala is larger. The PCA occupies the entire medial temporal cortex down from the *endorhinal sulcus* to the *sulcus semiannularis*. Its thickness encompasses the entire cortical gray matter. In sections 7–9 (Fig 4G–I), the rostral hippocampus appears. The PCA is defined as in level #6. In section #11, the opening of the hippocampal fissure (hf) marks the last image to be quantified. HC indicates hippocampus; cs, *colateral sulcus*; Sub, *subiculum*. Scale bar equals 10 mm (all panels).

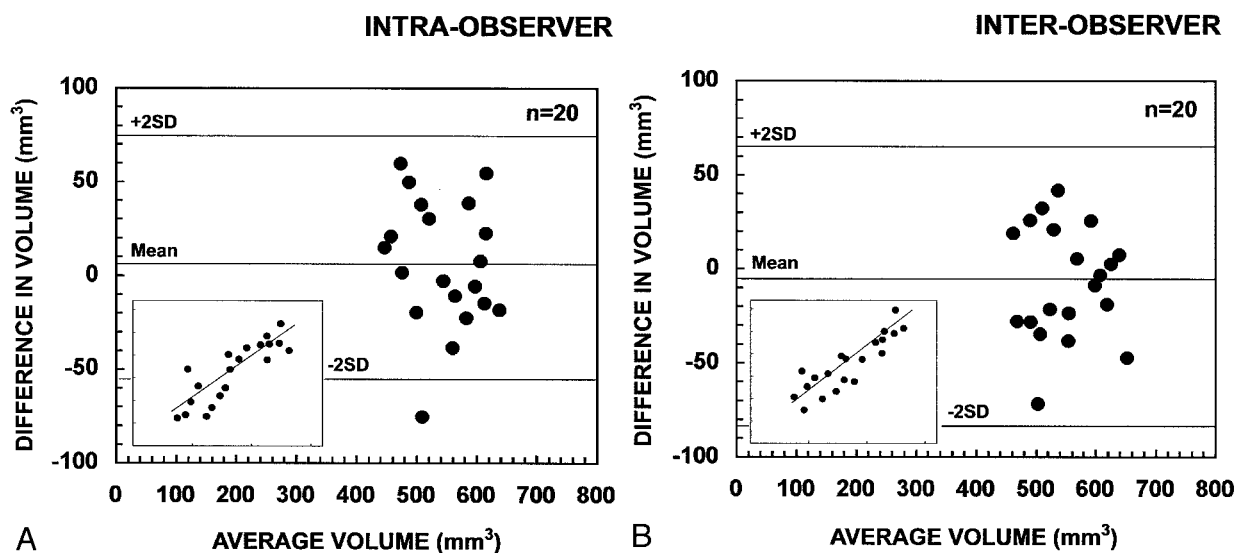

FIG 6. Scatter plots show the intra- and inter-observer variability of repeated measurements in the assessment of the right and left volume of the PCA of 10 control subjects. A, shows intra-observer measurement (P.M.G.P.); and B, inter-observer measurement (P.M.G.P. versus T.S.). The limits of agreement between the first and second measurements are expressed as the mean difference in volume: [volume in the first measurement minus volume in the second measurement (mm^3)] \pm 2 SD. Inserts in the lower left corner show the association between the first (x-axis) and second (y-axis). Mean indicates mean difference in volume; +2 SD, mean difference in volume plus two SD; -2 SD, mean difference in volume minus two SD.

the *sulcus semiannularis* is visible, the PCA extends from the fundus of the *endorhinal sulcus* to the fundus of the *sulcus semiannularis*. In the cases where the *sulcus semiannularis* cannot be identified, the approximate ventral limit of PCA was determined by the intersection of the line extending from the white matter under the amygdala (medial extension of the external capsule) to the surface of the brain, as defined previously (50) for the entorhinal cortex. The entire thickness of the cortex was included into the PCA. In more caudal sections where the rostral end of the hippocampus (uncus) appears (Figs 3D, 4H-I, and 5), the PCA is defined accordingly.

Step 6

At the caudal end of the amygdala (Figs 3E, 4J-K and 5), the *gyrus ambiens*, including the medial intermediate subfield of the entorhinal cortex, is replaced by the amygdalo-hippocampal area and the uncus, which is composed of the subiculum and the CA1 subfield (64, 65). At this level, the *endorhinal sulcus* becomes very narrow and locates in close proximity to the optic tract. The last section, in which the PCA was present, was usually coincident with the opening of the hippocampal fissure (Figs 3F, 4K and 5). The outlines of the PCA were drawn as in Step 5.

Once the PCA cortices were outlined on each of the coronal images, the final volume was calculated by using a program developed in-house for a standard work console.

Statistical Analysis

The mean, SD and coefficient of variation of the PCA volume, and the MR imaging data were computed by using SPSS/PC+ Statistical Software Package 11.0 (SPSS, Inc., Chicago, IL), and the normal distribution was analyzed by the Kolmogorov-Smirnov test.

As it is generally accepted that interindividual variability in head size affects the volumes of brain regions, we corrected the PCA volume to the individual brain area obtained at the level of the anterior commissure, according to Cendes et al (67) with modifications (68). Briefly, we used the formula: (overall mean control intracranial area/intracranial area for each subject) \times measured cortical raw PCA volume of the subject.

Ten randomly assigned control subjects were selected for intra- and interobserver tests, by using the method introduced by Bland

and Altman (69). Repeated measurements were performed for 10 control subjects. The limits of agreement between the first and second measurement were defined as the mean difference in volume (first minus second measurement) \pm 2 SD of the mean difference (Fig 6). The clinical significance of the intra- and interobserver variability was assessed by comparing the limits of agreement with (a) the total volume of the PCA, (b) the mean volume reductions, and (c) the volume considered to be a marker of volume reduction in individual analyses (> 2 SD from the mean of control subjects). The mean difference in volume was near zero and thus, not considered significant.

For statistical analysis, the patients were divided into two groups according to localization of the seizure focus: TLE patients with focus on the right and TLE patients with focus on the left. Because the initial statistical survey indicated that the parameters studied were not normally distributed and the number of subjects in each study group was small, nonparametric analyses were used. First, the mean PCA volumes between control subjects and patients with left or right TLE were compared by using the Kruskal-Wallis test. Differences between the study groups were determined by using the Mann-Whitney test with the Bonferroni adjustment ($\times 3$) for multiple comparisons. To assess the degree of volume asymmetry, the PCA asymmetry ratio was calculated according to Bernasconi et al (70): [Asymmetry (%) = $(100 \times (R-L)/((R+L)/2))$ where R refers to the volume on the right and L to that on the left. In control subjects, right-left asymmetry in the volumes was analyzed by using Wilcoxon's test with two related samples, and the effect of sex was analyzed by using a Mann-Whitney test. Subsequently, patients were divided accordingly to their measured hippocampal volumes (HCvol) in HS patients, if the volume was less than two SD from the control mean and without HS if HCvol was at least two SD from the control mean. A *P* value of less than .05 was considered statistically significant.

Results

Stereological Determination of PCA Volume in Control Subjects

The mean \pm 1 SD volume of PCA was $280 \pm 27 \text{ mm}^3$ (ranged between 254 to 331 mm^3). Figure 7 is the plot of the volume estimation for the PCA areas

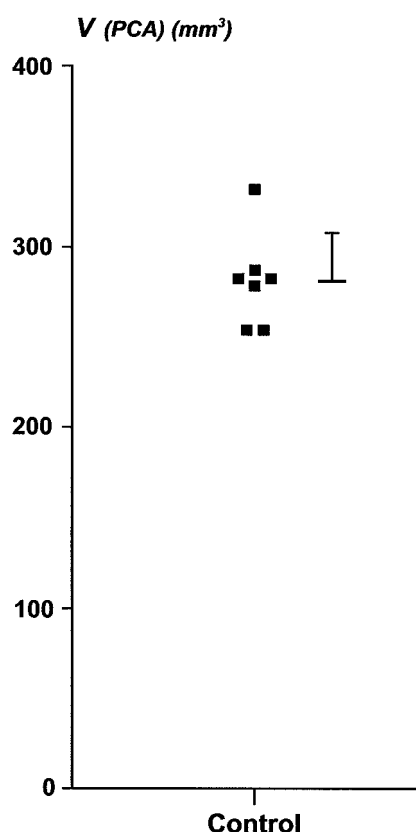

FIG 7. Plot of the individual volume estimation of the PCA, obtained by the stereological assessment of seven brain hemispheres (see Materials and Methods section for details). Each square represents a case. Group mean \pm 1 SD is indicated on the right side.

in the seven hemispheres quantified. The variability was not due to the method of volume estimation since the coefficient of error was, in average, less than 2%. In addition, the contribution of the point counting to the overall coefficient of error was approximately half of the contribution of the variability between sections. Values obtained were smaller compared with MR imaging determinations. This difference can be accounted for by the retraction of tissue (up to 48%, [Mouritzen Dam, 1979 #1795]) due to fixation in 4% paraformaldehyde and staining process.

Control Subjects

The mean normalized volumes and the asymmetry ratios of the PCA volumes in control subjects are shown in Table 2. There was no significant right–left asymmetry in the mean volumes. There was no sex difference in the PCA volumes. Also, there was no correlation between PCA volume and age.

Patients with TLE

The sex distribution and mean age did not differ between control subjects and patients with TLE. When control subjects and patients with right or left TLE were compared, there were differences in the mean PCA volumes between groups.

Patients with right TLE

The mean ipsilateral PCA volume was 18% smaller than in control subjects ($P < .001$). The mean contralateral PCA volume did not differ from that in control subjects (Table 2). Also, the mean asymmetry ratio was higher than that in control subjects ($P < .001$). There was a greater than 10% decrease in the right PCA volume in three patients and a greater than 20% volume decrease in 10 patients. Additionally, the mean right PCA volume was 15% smaller than that in left TLE patients ($P < .01$).

Patients with left TLE

The mean left PCA was 16% smaller than in control subjects ($P < .01$) and 19% smaller than in the right TLE group ($P < .001$). The mean right PCA did not differ from that in control subjects. The mean asymmetry ratio was higher than in control subjects ($P < .05$), indicating that PCA volumes were smaller ipsilateral to the focus. In this group, there was a greater than 10% decrease in the left PCA volume in five patients and a greater than 20% decrease in eight.

PCA atrophy was bilateral in 18% (7/39) of the patients (five patients with bilateral PCA volumes reduction were over 20% and two patients presented bilateral reductions over 10%).

PCA Volume in Patients With Hippocampal Atrophy

We assessed whether the volume reduction within the PCA is associated with hippocampal, amygdaloid, or entorhinal atrophy (Table 1). In control subjects, both right and left PCA volumes correlated with the volume of the right ($r = 0.447$, $P < .05$) or the left ($r = 0.524$, $P < .01$) hippocampus, respectively. There was no correlation with amygdala volumes, but the volume of the right PCA correlated with that of the right entorhinal cortex ($r = 0.467$, $P < .05$).

In all patients with TLE (Fig 8), the volume of the PCA ipsilateral to the seizure focus correlated with the ipsilateral hippocampal volume ($r = 0.756$, $P < .01$), ipsilateral amygdala volume ($r = 0.548$, $P < .01$), and ipsilateral entorhinal cortical volume ($r = 0.500$, $P < .01$). The contralateral PCA volume correlated with the contralateral hippocampal volume ($r = 0.363$, $P < .05$), contralateral amygdala volume ($r = 0.397$, $P < .05$), but not with the contralateral entorhinal volume ($r = 0.158$, $P > .05$).

To assess whether TLE patients with a hippocampal volume reduction of at least two SD on the side of the seizure focus have more substantial PCA atrophy than patients with milder hippocampal atrophy, the PCA volume in the TLE subgroups was evaluated (Table 2). Eight patients with right TLE and 11 patients with left TLE had a volume reduction of at least two SDs from the mean of control subjects (at least 19% volume reduction) in the ipsilateral hippocampus, and the mean hippocampal volume was reduced by 45% on average compared with the control group. In patients with right hippocampal atrophy, the mean right PCA volume was reduced by 28% ($P < .001$).

TABLE 2: Normalized volumes and asymmetry ratio of the right and left piriform-cortical amygdala in control subjects and patients groups and subgroups

Group		Right PCA	Left PCA	Δ PCA
Controls	(n = 23)	530 \pm 59 (422–644)	512 \pm 60 (406–610)	7.2 \pm 4.1
Right TLE	All Patients (n = 18)	436 \pm 71 (367–585)*** [^]	526 \pm 59 (408–612)	19.3 \pm 12.6***
	HS Patients (n = 8)	384 \pm 28 (367–430)*** ^{oo}	508 \pm 59 (408–607)	27.1 \pm 14.4***
	Without HS (n = 10)	476 \pm 69 (377–585)	541 \pm 58 (461–612)	13.0 \pm 6.3*
Left TLE	All Patients (n = 21)	512 \pm 70 (364–605)	427 \pm 68 (307–506)** ^{€€€}	19.2 \pm 16.0*
	HS Patients (n = 11)	492 \pm 83 (364–603)	388 \pm 61 (307–488)*** ^{¥¥}	24.0 \pm 18.0*
	Without HS (n = 10)	535 \pm 45 (458–605)	470 \pm 47 (375–509)	13.9 \pm 12.4

All volumes are presented as mean \pm one standard deviation of the mean (range) and given in mm³. Asymmetry ratios (Δ) are presented as mean \pm one standard deviation of the mean (range) and given in percentages. Nonparametric analyses with the Bonferroni correction were used to compare means over the study groups and to determine differences between the groups. * $P < .05$, ** $P < .01$, *** $P < .001$ compared to controls. [^] $P < .01$ compared to left TLE patients, ^{€€€} $P < .001$ compared to right TLE patients, ^{oo} $P < .01$ compared to right TLE patients without HS, ^{¥¥} $P < .01$ compared to left TLE patients without HS. HS indicates hippocampal sclerosis; PCA, piriform-cortical amygdala; TLE, temporal lobe epilepsy.

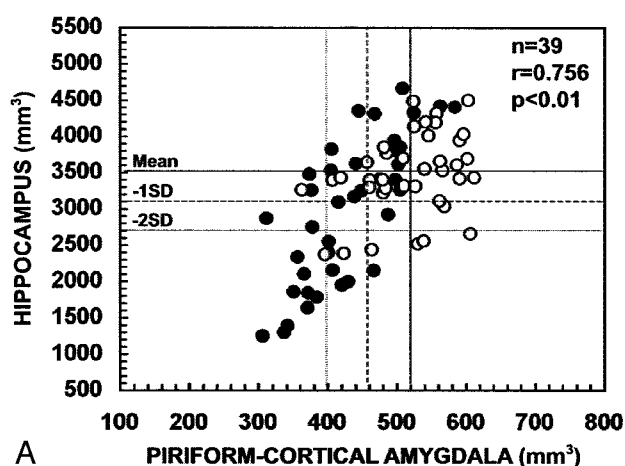

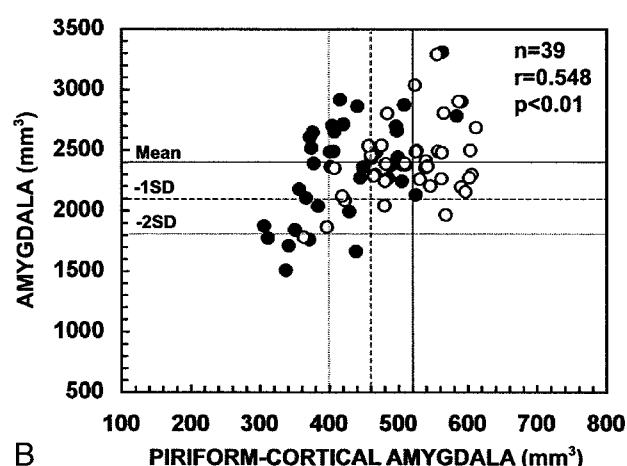

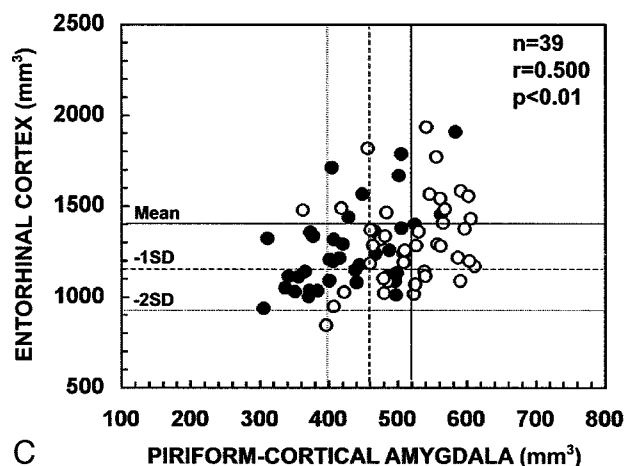

Fig 8. Scatter plots show the correlation between the ipsilateral and contralateral volumes of the PCA and the volumes of the hippocampus (A), amygdala (B), and entorhinal cortex (C) in patients with TLE. PCA volumes correlated with the atrophy in the hippocampus, amygdala, and entorhinal cortex. Closed circles refer to the ipsilateral values and open circles to the contralateral values. Mean indicates mean volume in control subjects; - 1 SD, mean volume in control subjects minus one SD; - 2 SD, mean volume in control subjects minus two SD; n, number of patients; r, Pearson's correlation coefficient.

compared with control subjects. In patients with left hippocampal atrophy, the mean left PCA volume was 24% smaller than in control subjects ($P < .001$). Additionally, the mean PCA volumes were 18% smaller in patients with hippocampal atrophy compared with patients without hippocampal volume reduction ($P < .01$, on both subgroups). Three patients without HS had a reduction of at least two SD in the

ipsilateral PCA volume and six patients with HS had normal PCA volumes.

PCA Volume in Patients with Amygdaloid Atrophy

Two patients with right TLE and one with left TLE had a volume reduction of the ipsilateral amygdala of

at least two SDs of the control mean. Both right TLE patients with amygdala atrophy had a PCA volume of at least two SDs below the control mean.

There were no patients with an entorhinal cortex volume reduction of less than two SDs from the mean of the control subjects (54).

Association of the PCA Volumes with Lifetime Seizure Number

The volume of the ipsilateral or contralateral PCA did not correlate with the lifetime seizure number.

Discussion

In the present study, we developed a method to measure the volume of the PCA in coronal MR images of the human brain. This method allowed us to assess the occurrence and severity of PCA atrophy in patients with TLE and its co-occurrence with volume reduction in the hippocampus, amygdala, or entorhinal cortex. Only patients with an unknown etiology for TLE were included in the study. After establishing the adequate methodological considerations, the study revealed four major findings. First, there was no hemispheric asymmetry of the PCA in control subjects. Also, the volume did not vary depending on the sex or age of the subjects. Second, in approximately 40% of patients with TLE there was at least a 20% volume reduction in the ipsilateral PCA. Third, PCA atrophy strongly correlates with HS and the side of the seizure focus. Fourth, there was no association between the PCA volumes and lifetime seizure number.

1. Methodological Considerations

The purpose of this study was to investigate the occurrence of damage in the PC and the cortical amygdala in patients with TLE by means of quantitative MR imaging. Based on histologic analysis, we have elaborated a protocol that can be used to measure the volume of the human PCA in 2.0-mm-thick coronal MR images, which provides additional information on the structural integrity of the medial temporal lobe. Our MR protocol was designed based on anatomic landmarks derived from the analysis of histologic sections from postmortem brains of healthy subjects. Thus, we were able to locate the different segments of the PCA and extrapolate the findings to determine the boundaries on MR images. The major difficulty was in determining the thickness of the piriform cortex. This cortical area appears embedded in the *entorhinal sulcus* on the first three MR images, starting at the LI, and there are no clear reference points to delineate this region on MR images. Therefore, we used the thickness of the neighboring perirhinal cortex as a reference. Consequently, it is possible that atrophy of the perirhinal cortex can bias the estimation of the volume of the PCA. It is, however, important to realize that this would compromise the thickness measurement in only three of 11 coronal sections, and the volume of this portion of the PCA

is no more than 18% of the total PCA volume. Also, volume reduction of the perirhinal cortex is relatively uncommon, even in patients with intractable epilepsy (8, 10, 71). Therefore, we concluded that the use of the perirhinal cortex to define the thickness of the piriform component of the PCA does not significantly affect the data evaluation. Contrary to the PC, the cortical amygdala and the amygdalo-hippocampal transition area (the remaining 82% of total PCA volume) are readily identified on T1-weighted MR images by their different contrast, allowing their separation from the adjacent amygdala and hippocampus.

The thickness and orientation of the MR images was set according to identical thickness and orientation of the histologic sections, facilitating in this way the identification of the boundaries and minimizing partial volume effects. Even so, partial voluming is an inherent property of the discretized image and would still persist if the contrast between tissues were maximal or if the thickness was sub-millimetric. Moreover, at 1.5T, the volumetrics of parahippocampal cortices should rely as much as possible in the correct recognition of the same anatomic boundaries as seen on histologic examination (50, 54, 72–74), which are crucial for accurate delineation of the region of interest (75, 76). Therefore, it is advisable to employ identical section thickness to use the minimum number of MR partitions to estimate the volumes (77).

Except for the hippocampus and amygdala, focal atrophies of the para-hippocampal cortices are virtually indiscernible with current cross-sectional high-resolution imaging. Similarly, PCA atrophies can only be detected quantitatively. It is possible, however, that MR imaging performed at higher fields than 1.5T with tailored sequences for the mesio-temporal cortices, could demonstrate such abnormalities qualitatively.

One novel result of this study was to identify PCA damage in drug-refractory TLE patients. Still, we were unable to confirm our data histologically. Indeed, to date there exists no gold standard consisting of MR imaging and histologic analysis of the same TLE cases. Future post-surgical or autopsy-based studies are needed to substantiate our data and to definitively establish the role that the human PC and cortical amygdala have as critical areas in epileptogenesis.

2. PCA Volume as a Marker for Seizure Lateralization

The results indicate a high concordance between PCA atrophies on one hand, and the EEG findings and the hippocampal atrophies, on the other.

In the present study, 44% patients had a PCA volume reduction of at least 2 SD below the control values. Of these patients, 76% had an asymmetry index higher than 2 SD of control subjects. The remaining 56% of patients had a normal PCA volume (within mean \pm 2 SD limits), but also had an asymmetry index with a trend toward abnormality on the side of the focus (32% of these patients had a volume

asymmetry higher than 2 SD of control subjects). These data suggest that a reduced PCA volume or abnormal asymmetry index can be a useful addition to the tools currently used to determine the side of the seizure focus.

3. PCA Atrophy is One Component of Overall Damage in the Temporal Lobe

Volumetric MR imaging measurements of the amygdala (7, 67), entorhinal (54, 70), perirhinal (10) and parahippocampal (71) cortices, thalamus, lenticular and caudate nuclei (78), fornix, and mammillary bodies (79, 80) support the concept that tissue damage in TLE is not limited to the hippocampus, but involves other associated limbic structures. Our data demonstrate that even though a most of patients with HS also have ipsilateral PCA atrophy, the PCA volume is normal in 31% of HS patients. Further, 15% of patients with normal hippocampal volumes had a volume reduction in the PCA. These data are consistent with previous data suggesting that structural atrophy secondary to cell loss often extends outside the hippocampus. Furthermore, in the absence of clearly identifiable HS in TLE, extra-hippocampal damage, including that in the PCA, can be part of the epileptogenic zone responsible for the symptomatic findings. Whether the damage in these various brain areas occurs at the same time or develops in parallel or sequentially later during the epileptogenic process (6) remains to be studied, along with the relative sensitivity, specificity and predictive value of the various quantitative MR imaging protocols that we have at our disposal to characterize the overall brain damage induced by TLE.

Conclusion

The volumetric measurement of the PCA is feasible in human MR images despite its small size. Atrophy of the PCA occurs in a subgroup of patients with TLE and the severity of the volume reduction correlates with hippocampal atrophy. These data demonstrate that the PCA is one component of the damaged temporal lobe network in humans. Furthermore, volumetric assessment of the PCA provides additional information to determine the lateralization of seizure focus.

Acknowledgments

We thank Professor Fernando Lopes da Silva for his constructive comments on the final version of this article. We thank Mrs. Teresa Carracho (the Grünenthal Foundation /Department of Design) for assistance in drawing Figure 5.

References

- Commission on Classification and Terminology of the International League Against Epilepsy. **Proposal for revised clinical and electroencephalographic classification of epileptic seizures.** *Epilepsia* 1981;22:489–501
- Commission on Classification and Terminology of the International League Against Epilepsy. **Proposal for revised classification of epilepsies and epileptic syndromes.** *Epilepsia* 1989;30:389–399
- Hauser WA, Kurland LT. **The epidemiology of epilepsy in Rochester, Minnesota, 1935 through 1967.** *Epilepsia* 1975;16:1–66
- Williamson PD, Wieser HG, Delgado-Escueta AV. **Clinical characteristics of partial seizures.** In: Engel JJ, ed. *Surgical Treatment of the Epilepsies.* New York: Raven Press, 1987; 101–120
- Falconer MA. **Mesial temporal (Ammon's horn) sclerosis as a common cause of epilepsy. Aetiology, treatment, and prevention.** *Lancet* 1974;2:767–770
- Mathern GW, Adelson PD, Cahan LD, Leite JP. **Hippocampal neuron damage in human epilepsy: Meyer's hypothesis revisited.** *Prog Brain Res* 2002;135:237–251
- Kälviäinen R, Salmenperä T, Partanen K, Vainio P, Riekkinen P, Sr., Pitkänen A. **MRI volumetry and T2 relaxometry of the amygdala in newly diagnosed and chronic temporal lobe epilepsy.** *Epilepsy Res* 1997;28:39–50
- Bernasconi N, Bernasconi A, Caramanos Z, Andermann F, Dubeau F, Arnold DL. **Morphometric MRI analysis of the parahippocampal region in temporal lobe epilepsy.** *Ann N Y Acad Sci* 2000;911:495–500
- Salmenperä T, Kälviäinen R, Partanen K, Mervaala E, Pitkänen A. **MRI volumetry of the hippocampus, amygdala, entorhinal cortex, and perirhinal cortex after status epilepticus.** *Epilepsy Res* 2000;40:155–170
- Jutila L, Ylinen A, Partanen K, et al. **MR Volumetry of the Entorhinal, Perirhinal, and Temporopolar Cortices in Drug-Refractory Temporal Lobe Epilepsy.** *AJNR Am J Neuroradiol* 2001;22:1490–1501
- Margerison JH, Corsellis JAN. **Epilepsy and the temporal lobes. A clinical, electroencephalographic and neuropathological study of the brain in epilepsy, with particular reference to the temporal lobes.** *Brain* 1966;89:499–530
- Pitkänen A, Tuunanen J, Kälviäinen R, Partanen K, Salmenperä T. **Amygdala damage in experimental and human temporal lobe epilepsy.** *Epilepsy Res* 1998;32:233–253
- Lopes da Silva FH, Wadman WJ. **Pathophysiology of epilepsy.** In: Meinardi H, ed. *The Epilepsies, Part I: Elsevier Science B. V., 1999*
- Lüders HO. **Mesial Temporal Sclerosis. Overview.** In: Kotagal P, Lüders HO, eds. *The Epilepsies. Etiologies and Prevention: Academic Press, 1999; 121–124*
- Vogt C, Vogt O. **General results of our brain research, second part: The nature of the architectural differences the cerebral cortex [in German].** *J Psychol Neurol (Leipzig)* 1919:292–360
- Insausti R, Amaral DG, Cowan WM. **The entorhinal cortex of the monkey: III. Subcortical afferents.** *J Comp Neurol* 1987;264:396–408
- Price JL. **Olfactory System.** In: Paxinos G, ed. *The Human Nervous System.* 2nd ed. San Diego: Academic Press, Inc., 1990; 979–998
- Zatorre RJ, Jones-Gotman M, Evans AC, Meyer E. **Functional localization and lateralization of human olfactory cortex.** *Nature* 1992;360:339–340
- Carmichael ST, Clugnet MC, Price JL. **Central olfactory connections in the macaque monkey.** *J Comp Neurol* 1994;346:403–434
- Gottfried JA, Deichmann R, Winston JS, Dolan RJ. **Functional heterogeneity in human olfactory cortex: an event-related functional magnetic resonance imaging study.** *J Neurosci* 2002;22:10819–10828
- Fujikawa DG, Itabashi HH, Wu A, Shinmei SS. **Status epilepticus-induced neuronal loss in humans without systemic complications or epilepsy.** *Epilepsia* 2000;41:981–991
- Bertram EH. **Functional anatomy of spontaneous seizures in a rat model of limbic epilepsy.** *Epilepsia* 1997;38:95–105
- Löscher W, Ebert U. **The role of the piriform cortex in kindling.** *Prog Neurobiol* 1996;50:427–481
- Clark M, Post RM, Weiss SR, Cain CJ, Nakajima T. **Regional expression of c-fos mRNA in rat brain during the evolution of amygdala kindled seizures.** *Mol Brain Res* 1991;11:55–64
- Maggio R, Lanaud P, Grayson DR, Gale K. **Expression of c-fos mRNA following seizures evoked from an epileptogenic site in the deep prepiriform cortex: regional distribution in brain as shown by in situ hybridization.** *Exp Neurol* 1993;1:11–19
- Sato M, Racine RJ, McIntyre DC. **Kindling: basic mechanisms and clinical validity.** *Electroencephalogr Clin Neurophysiol* 1990;76:459–472
- Ebert U, Löscher W. **Strong induction of c-fos in the piriform cortex during focal seizures evoked from different limbic brain sites.** *Brain Res* 1995;671:338–344
- Fujikawa DG. **The temporal evolution of neuronal damage from pilocarpine-induced status epilepticus.** *Brain Res* 1996;725:11–22
- Gorter JA, van Vliet EA, Aronica E, Lopes da Silva FH. **Progression of spontaneous seizures after status epilepticus is associated**

- with mossy fibre sprouting and extensive bilateral loss of hilar parvalbumin and somatostatin-immunoreactive neurons. *Eur J Neurosci* 2001;13:657–669
30. Gorter JA, Gonçalves Pereira PM, van Vliet EA, et al. Neuronal cell death in a rat model for mesial temporal lobe epilepsy is induced by the initial status epilepticus and not by later repeated spontaneous seizures. *Epilepsia* 2003;44:647–658
 31. Pirttilä TR, Pitkänen A, Tuunanen J, Kauppinen RA. Ex vivo MR microimaging of neuronal damage after kainate-induced status epilepticus in rat: correlation with quantitative histology. *Magn Reson Med* 2001;46:946–954
 32. Roch C, Leroy C, Nehlig A, Namer IJ. Magnetic resonance imaging in the study of the lithium-pilocarpine model of temporal lobe epilepsy in adult rats. *Epilepsia* 2002;43:325–335
 33. Roch C, Leroy C, Nehlig A, Namer IJ. Predictive value of cortical injury for the development of temporal lobe epilepsy in 21-day-old rats: an MRI approach using the lithium-pilocarpine model. *Epilepsia* 2002;43:1129–1136
 34. Honack D, Wahnschaffe U, Löscher W. Kindling from stimulation of a highly sensitive locus in the posterior part of the piriform cortex. Comparison with amygdala kindling and effects of antiepileptic drugs. *Brain Res* 1991;538:196–202
 35. Löscher W, Ebert U, Wahnschaffe U, Rundfeldt C. Susceptibility of different cell layers of the anterior and posterior part of the piriform cortex to electrical stimulation and kindling: comparison with the basolateral amygdala and “area tempestas”. *Neuroscience* 1995;66:265–276
 36. McIntyre DC, Kelly ME. The parahippocampal cortices and kindling. *Ann N Y Acad Sci* 2000;911:343–354
 37. Racine RJ, Moscher M, Kairiss EW. The role of the piriform cortex in the generation of interictal spikes in the kindled preparation. *Brain Res* 1988;454:262–274
 38. Kelly ME, Staines WA, McIntyre DC. Secondary generalization of hippocampal kindled seizures in rats: examining the role of the piriform cortex. *Brain Res* 2002;957:152–161
 39. Gale K. Progression and generalization of seizure discharge: anatomical and neurochemical substrates. *Epilepsia* 1988;29:S15–34
 40. Halonen T, Tortorella A, Zrebeet H, Gale K. Posterior piriform and perirhinal cortex relay seizures evoked from the area tempestas: role of excitatory and inhibitory amino acid receptors. *Brain Res* 1994;652:145–148
 41. Gale K, Zhong P, Miller LP, Murray TF. Amino acid neurotransmitter interactions in “area tempestas”: an epileptogenic trigger zone in the deep prepiriform cortex. *Epilepsy Res Suppl* 1992;8:229–234
 42. Gale K, Dubach M. Localization of area tempestas in piriform cortex of the monkey. *Soc Neurosci Abstr* 1993;19:21
 43. Jones-Gotman M, Zatorre RJ, Cendes F, et al. Contribution of medial versus lateral temporal-lobe structures to human odour identification. *Brain* 1997;120:1845–1856
 44. Van Paesschen W, King MD, Duncan JS, Connolly A. The amygdala and temporal lobe simple partial seizures: a prospective and quantitative MRI study. *Epilepsia* 2001;42:857–862
 45. Kevetter GA, Winans SS. Connections of the corticomedial amygdala in the golden hamster. II. Efferents of the “olfactory amygdala”. *J Comp Neurol* 1981;197:99–111
 46. Luskin MB, Price JL. The topographic organization of the associational fibers of the olfactory system in the rat, including centrifugal fibers to the olfactory bulb. *J Comp Neurol* 1983;216:264–291
 47. Gloor P. *The temporal lobe and the limbic system*. New York: Oxford University Press, Inc., 1997
 48. Gonçalves Pereira PM, Insausti R, Salmenperä T, Kälviäinen R, Pitkänen A. Magnetic resonance volumetric analysis of the piriform cortex and cortical amygdala in chronic temporal lobe epilepsy [Suppl]. *Epilepsia* 2002;43:300–301
 49. Insausti R, Tunon T, Sobrevieja T, Insausti AM, Gonzalo LM. The human entorhinal cortex: a cytoarchitectonic analysis. *J Comp Neurol* 1995;355:171–198
 50. Insausti R, Juottonen K, Soininen H, et al. MR volumetric analysis of the human entorhinal, perirhinal, and temporopolar cortices. *AJNR Am J Neuroradiol* 1998;19:659–671
 51. Gundersen HJ, Jensen EB. The efficiency of systematic sampling in stereology and its prediction. *J Microsc* 1987;147:229–263
 52. Howard CV, Reed MG. Estimation of reference volume using the Cavalieri method. In: Howard CV, Reed MG, eds. *Unbiased Stereology. Three-dimensional measurement in microscopy*. BIOS Scientific Publishers, 1998; 39–54
 53. Cruz-Orive LM. Systematic sampling in stereology. In: Inst BIS, ed. *Proceedings 49th session*. Florence, 1993; 451–468
 54. Salmenperä T, Kälviäinen R, Partanen K, Pitkänen A. Quantitative MRI volumetry of the entorhinal cortex in temporal lobe epilepsy. *Seizure* 2000;9:208–215
 55. Salmenperä T, Kälviäinen R, Partanen K, Pitkänen A. Hippocampal damage caused by seizures in temporal lobe epilepsy. *Lancet* 1998;351:35
 56. Brodmann K. *Comparative localization study of the brain according to the principles of cellular structures* [in German]. Leipzig: Barth, 1909
 57. Sorvari H, Soininen H, Paljarvi L, Karkola K, Pitkänen A. Distribution of parvalbumin-immunoreactive cells and fibers in the human amygdaloid complex. *J Comp Neurol* 1995;360:185–212
 58. Rose M. The allocortex in animal and human; first part [in German]. *J Psychol Neurol (Leipzig)* 1926:1–260
 59. Price JL. An autoradiographic study of complementary laminar patterns of termination of afferent fibers to the olfactory cortex. *J Comp Neurol* 1973;1:87–108
 60. Haberly LB, Feig SL. Structure of the piriform cortex of the opossum. II. Fine structure of cell bodies and neuropil. *J Comp Neurol* 1983;1:69–88
 61. Martinez MC, Blanco J, Bullon MM, Agudo FJ. Structure of the piriform cortex of the adult rat. A Golgi study. *J Hirnforsch* 1987;28:341–348
 62. Price JL, Russchen FT, Amaral DG. The Limbic Region. II. The amygdaloid complex. In: Björklund A, Hokfelt T, Swanson LW, eds. *Handbook of Chemical Neuroanatomy*. Amsterdam: Elsevier, 1987; 279–388
 63. Turner BH, Gupta KC, Mishkin M. The locus and cytoarchitecture of the projection areas of the olfactory bulb in Macaca mulatta. *J Comp Neurol* 1978;3:381–396
 64. Amaral DG, Insausti R. Hippocampal formation. In: Paxinos G, ed. *The Human Nervous System*. 2nd edition ed. San Diego: Academic Press, Inc., 1990; 711–755
 65. Rosene DL, Van Hoesen GW. The hippocampal formation of the primate brain. A review of some comparative aspects of cytoarchitecture and connections. In: Jones EG, Peters A, eds. *Cerebral Cortex*. New York City: Plenum Press, 1987; 345–456
 66. Klingler J. The macroscopic anatomy of Ammons’ formation [in German]. *Denkschr Schweiz Naturforsch Ges* 1948;78:1–80
 67. Cendes F, Andermann F, Gloor P, et al. MRI volumetric measurement of amygdala and hippocampus in temporal lobe epilepsy. *Neurology* 1993;43:719–725
 68. Kälviäinen R, Salmenperä T, Partanen K, Vainio P, Riekkinen P, Pitkänen A. Recurrent seizures may cause hippocampal damage in temporal lobe epilepsy. *Neurology* 1998;50:1377–1382
 69. Bland JM, Altman DG. Statistical methods for assessing agreement between two methods of clinical measurement. *Lancet* 1986;1:307–310
 70. Bernasconi N, Bernasconi A, Andermann F, Dubeau F, Feindel W, Reutens DC. Entorhinal cortex in temporal lobe epilepsy. A quantitative MRI study. *Neurology* 1999;52:1870–1876
 71. Bernasconi N, Bernasconi A, Caramanos Z, Antel SB, Andermann F, Arnold DL. Mesial temporal damage in temporal lobe epilepsy: a volumetric MRI study of the hippocampus, amygdala and parahippocampal region. *Brain* 2003;126:462–469
 72. Naidich TP, Daniels DL, Houghton VM, Williams A, Pojuna K, Palacios E. Hippocampal formation and related structures of the limbic lobe: anatomic-MR correlation. Part I. Surface features and coronal sections. *Radiology* 1987;162:747–754
 73. Watson C, Andermann F, Gloor P, et al. Anatomic basis of amygdaloid and hippocampal volume measurement by magnetic resonance imaging. *Neurology* 1992;42:1743–1750
 74. Juottonen K, Laakso MP, Insausti R, et al. Volumes of the entorhinal and perirhinal cortices in Alzheimer’s disease. *Neurobiol Aging* 1998;19:15–22
 75. Convit A, McHugh P, Wolf OT, et al. MRI volume of the amygdala: a reliable method allowing separation from the hippocampal formation. *Psychiatry Res* 1999;90:113–123
 76. Brierley B, Shaw P, David AS. The human amygdala: a systematic review and meta-analysis of volumetric magnetic resonance imaging. *Brain Res Brain Res Rev* 2002;39:84–105
 77. McNulty V, Cruz-Orive LM, Roberts N, Holmes CJ, Gual-Arnau X. Estimation of brain compartment volume from MR Cavalieri slices. *J Comput Assist Tomogr* 2000;24:466–477
 78. DeCarli C, Hatt J, Fazilat S, Gaillard WD, Theodore WH. Extra-temporal atrophy in patients with complex partial seizures of left temporal origin. *Ann Neurol* 1998;43:41–45
 79. Kuzniecky R, Bilir E, Gilliam F, Faught E, Martin R, Hugg J. Quantitative MRI in temporal lobe epilepsy: evidence for fornix atrophy. *Neurology* 1999;53:496–501
 80. Ng SE, Lau TN, Hui FK, et al. MRI of the fornix and mamillary body in temporal lobe epilepsy. *Neuroradiology* 1997;39:551–555