

Are your **MRI contrast agents** cost-effective?

Learn more about generic **Gadolinium-Based Contrast Agents**.



**FRESENIUS  
KABI**

caring for life

**AJNR**

## **Proper Masking to Show the True Activation**

Todd Parrish

*AJNR Am J Neuroradiol* 2006, 27 (2) 247-249

<http://www.ajnr.org/content/27/2/247>

This information is current as  
of April 19, 2024.

What is called the ICA bifurcation in the manuscript is, therefore, the termination of the rostral division of the ICA, whereas the termination of the ICA is in fact located at the level of the PcomA regardless of its size. No additional segment of the ICA distal to this point, named as such, can be envisaged.

Timo Krings and Pierre L. Lasjaunias

*Service de Neuroradiologie Vasculaire Diagnostique et Thérapeutique  
Centre Hospitalier Universitaire de Bicêtre  
Le Kremlin-Bicêtre, France*

## References

1. Gailloud P, Clatterbuck RE, Fasel JHD, et al. **Segmental agenesis of the internal carotid artery distal to the posterior communicating artery leading to the definition of a new embryologic segment.** *AJNR Am J Neuroradiol* 2004;25:1189–93
2. Lasjaunias P, Santoyo-Vazquez A. **Segmental agenesis of the internal carotid artery: angiographic aspects with embryological discussion.** *Anat Clin* 1984;6:133–41
3. Lasjaunias P, Berenstein A, Terbrugge KG. *Surgical neuroangiography*. Part 1. *Clinical vascular anatomy and variations*. 2d ed. Berlin: Springer-Verlag; 2001
4. Padgett DH. **The development of the cranial arteries in the human embryo.** *Contrib Embryol* 1948;32:205–62

## Reply:

We are grateful to Krings and Lasjaunias for their comment. It gives us an opportunity to re-emphasize a point central to our recent publication describing a case of segmental agenesis of a portion of the internal carotid artery (ICA) located distal to the origin of the posterior communicating artery (PcomA).<sup>1</sup> In our report, the absence of the involved segment was unequivocally documented by angiography and direct surgical observation.

It is often assumed that the embryonic ICA originally bifurcates into a rostral branch and a caudal branch. Following this view, principally based on the outstanding work of Padgett,<sup>2</sup> the rostral branch is the precursor of the anterior cerebral artery (ACA) and its secondary branches, including the middle cerebral artery (MCA) and the anterior choroidal artery (AchoA), while the caudal branch corresponds to the posterior cerebral artery (PCA), including a proximal portion that later becomes known as the PcomA. In their theory on the segmental development of the ICA, Lasjaunias and Santoyo-Vazquez<sup>3</sup> use this assumption to set the distal limit of the embryonic ICA segments at the PcomA, the adult equivalent of the embryonic caudal division. According to this perspective, as they state in their letter, no segment can be defined distal to the PcomA, because it would then belong to the rostral branch of the fetal ICA, not to the ICA per se.

More recent investigations, however, offer a convincing alternate developmental scenario for the distal ICA. Van Overbeeke et al<sup>4</sup> looked at the relative role of the PcomA and the proximal PCA (P1 segment) in the formation of the circle of Willis in human fetuses and infants from 12 to 60 weeks of age. These authors defined 3 patterns of blood supply to the PCA territory: (1) an adult configuration, in which the P1 segment is the dominant source of blood supply, (2) a transitional configuration, in which the P1 segment and the PcomA are equivalent in size, and (3), a fetal or embryonic configuration, in which the PcomA is the dominant source of blood. Note that the name given to the 3 configurations is derived from the developmental pattern expected from Padgett's conception of the distal ICA development—ie, a progressive transfer of the blood supply for the PCA territory from the ICA (fetal or embryonic configuration) to the basilar artery (BA; adult configuration), with an intermediate state of equivalent contribution (transitional configuration). The actual observations made by Van Overbeeke et al showed, however, a different pattern of development, with a largely dominant transitional config-

uration during the early fetal stages, which then progressively progresses in favor of either the adult or fetal/embryonic configurations. These findings strongly suggest that, in fact, the so-called caudal branch of the fetal ICA behaves as a carotid-basilar anastomosis, not as a dominant branch later annexed by the posterior circulation. In a superb publication dealing with the development of the PCA in the rat, Moffat<sup>5</sup> had already shown that the future territory of the PCA was, in the embryo, vascularized by the AchoA and not by the PcomA as initially believed, and later transferred to the cephalic end of the ipsilateral longitudinal neural artery (the future BA). This finding again suggests that the PcomA is, indeed, but the most cranial of the carotid-basilar anastomoses. If the concept of the ICA bifurcation into cranial and caudal branches is rejected, the assumption that the ICA terminates at the PcomA level becomes arbitrary, as does the rebuttal of a new embryonic segment based solely on that assumption.

We agree with Krings and Lasjaunias that the new segment documented in our publication is not located between the PcomA and the fetal ICA termination. Most likely, the distal end of this new segment is the AchoA, which is, as mentioned, a phylogenetically older vessel that plays a prominent role in the early development of the PCA. Unfortunately, the AchoA was visible neither angiographically nor during surgical exploration in our patient.

In summary, we have documented a segmental agenesis involving a previously unrecognized segment located distal to the origin of the PcomA.<sup>1</sup> This anatomic and angiographic fact does not fit in Lasjaunias and Santoyo-Vazquez theory of segmental development of the ICA as presently stated, but we think that it can be used, when combined with modern insight of the distal ICA development, to complete this theory.

Philippe Gailloud and Kieran J Murphy  
*Division of Interventional Neuroradiology  
Johns Hopkins Hospital  
Baltimore, Md*

## References

1. Gailloud P, Clatterbuck RE, Fasel JH, et al. **Segmental agenesis of the internal carotid artery distal to the posterior communicating artery leading to the definition of a new embryologic segment.** *AJNR Am J Neuroradiol* 2004;25:1189–93
2. Padgett DH. **The development of the cranial arteries in the human embryo.** *Contrib Embryol* 1948;212:205–61
3. Lasjaunias P, Santoyo-Vazquez A. **Segmental agenesis of the internal carotid artery: angiographic aspects with embryological discussion.** *Anat Clin* 1984;6:133–41
4. Van Overbeeke JJ, Hillen B, Tulleken CA. **A comparative study of the circle of Willis in fetal and adult life: the configuration of the posterior bifurcation of the posterior communicating artery.** *J Anat* 1991;176:45–54
5. Moffat DB. **The development of the posterior cerebral artery.** *J Anat* 1961;95:485–94

## Proper Masking to Show the True Activation

A recent article by Strigel et al addressed a very important issue facing clinical functional MR imaging (fMRI): how confident of an activation map can one be, in light of the different susceptibility issues in clinical fMRI?<sup>1</sup> The authors touch upon only the tip of the iceberg as they present an ad hoc method for demonstrating confidence in the activation map by calculating a signal intensity mask (SIM).<sup>1</sup> The main problem with this approach is that it is independent of the blood oxygen-level dependent (BOLD) signal intensity change and would incorrectly create the same mask if the change were 0.5% or 5%. The criterion used to generate the threshold is described as “thresholded to eliminate signal intensity from regions outside the brain.” This is problematic because the tissues outside the brain are for the most part



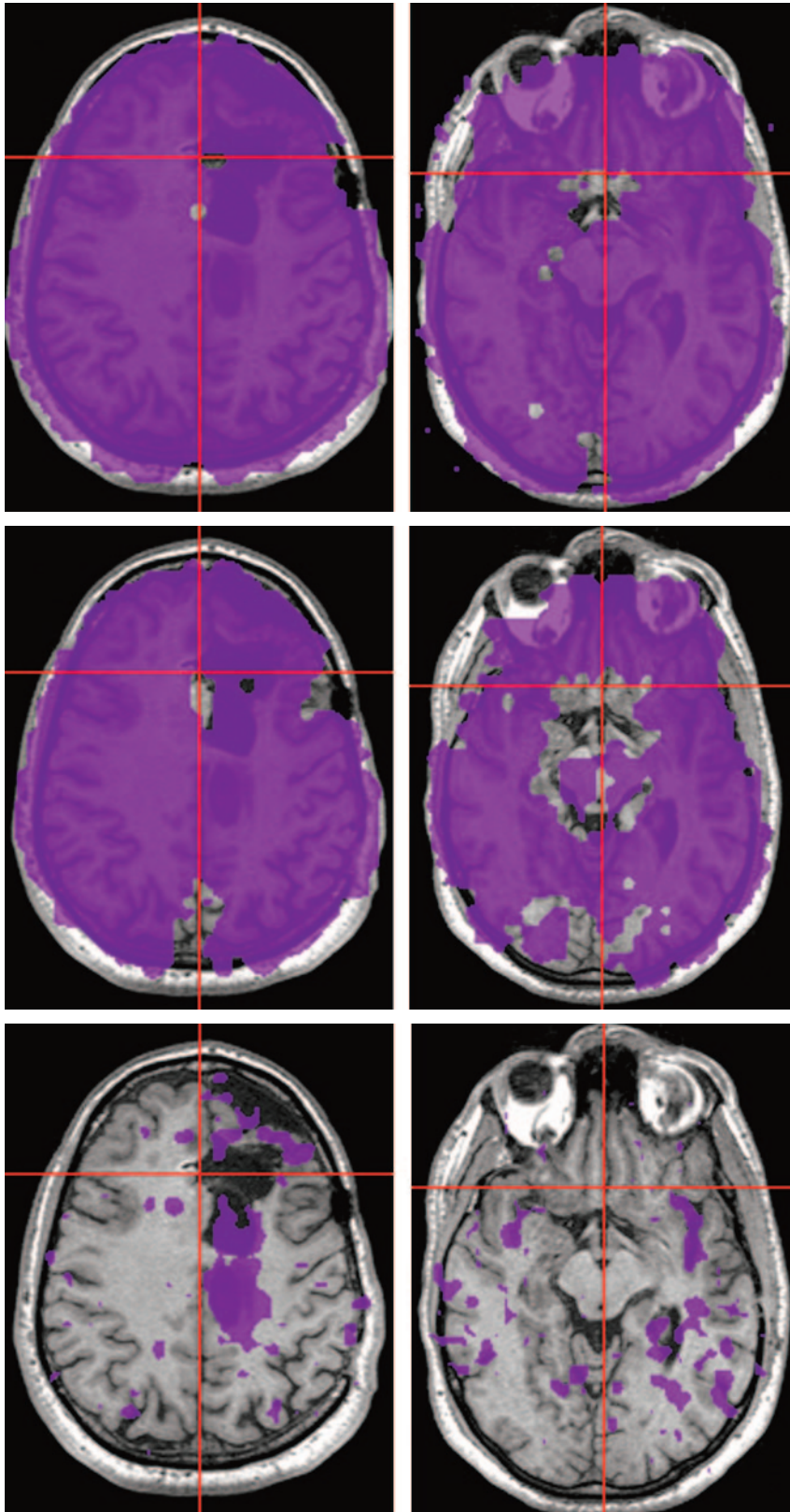

**Fig 1.** The color overlays represent regions that have sufficient levels of confidence to interpret the brain activation map. The 3 different rows represent different methods and conditions. The first row shows the SIM method based solely on the static image intensity. The second and third rows are based on a statistical model, BOLD signal intensity change and the temporal SNR. The second row indicates where it is possible to detect a 1% or greater BOLD signal intensity change. The third row represents where a 0.5% or greater BOLD signal intensity change can be detected. Smaller BOLD changes are likely to take place in clinical patients because of abnormal physiology and poor performance because of the presence of a lesion. It is clear that the temporal stability of these data are not sufficient to detect small BOLD changes.

to his or her anatomy and positioning in the coil. The SIM threshold will change if the service engineer makes an adjustment or upgrades the scanner software, altering the image intensity scale. The use of an intensity-based threshold, as suggested, may give a false sense of confidence.

The authors describe the method as “the initial EPIs” (echo-planar images) were used to generate the SIM.<sup>1</sup> This points to an even more fundamental problem. Functional imaging is based on detecting small signal intensity changes over time. Having a high signal intensity-to-noise ratio (SNR) in a single image is not sufficient to detect small signal intensity changes over time. The stability of the signal intensity over time is more important than the absolute level of the signal intensity. One needs to use temporal SNR, the signal intensity to noise calculated over the entire time course, as the basis of an activation map threshold.<sup>2</sup> By using the entire time series data, the method of screening the activation map is now sensitive to susceptibility signal intensity loss, spike artifacts, scanner instabilities (radio-frequency, gradient, and B0), and movement artifacts. The latter is critical around susceptibility-induced signal intensity voids, where small movements could mimic large signal intensity changes.

In 2000, I proposed a method that described the temporal SNR map and a method to threshold it on the basis of the imaging parameters, the desired confidence levels, and a computer model.<sup>2</sup> In that report, the idea of a BOLD sensitivity map independent of field strength, coil used, or signal intensity level was introduced. On the basis of this method and an expected BOLD signal inten-

skull, scalp, and muscle. Muscle has similar relaxation parameters as the brain, so yielding a threshold near brain intensity. With multichannel array coils becoming more mainstream, the images have significantly higher signal intensity near the surface coils, making the SIM threshold artificially high, and may even cause voids in the center of the image. The SIM threshold will vary for each subject according

sity change of 0.5% would require a minimum temporal SNR of 164 in an experiment with 80 volumes (10 on/10 off, repeated 4 times), a type I error of  $\alpha = 0.05\%$  and a power level of  $\beta = 0.95$ . The required minimum SNR is the same for any subject, does not change based on scanner manufacturer, coil used, or field strength. The results are scalable to meet any type of fMRI protocol. For example, if one

changed the level of BOLD signal intensity expected to 1%, the required minimum SNR decreases by a factor of 2, to 82. In a separate publication, we also showed how the BOLD sensitivity maps could be used to determine if the actual measured BOLD signal intensity change was detectable in the amygdala.<sup>3</sup>

What is the practical implication for real fMRI data? In Fig 1, 2 different anatomic levels of a postsurgical fMRI patient study are shown. In the first row, the mask was generated by the SIM method<sup>1</sup> by setting the threshold so that the tissue surrounding the brain in the raw BOLD EPI data was suppressed; signal intensity was 240. In the second row, the mask was generated by the SNR-based method,<sup>2</sup> with the parameters described above and an expected BOLD signal intensity change of 1% (SNR > 82). Note the large differences in the mask in the region where the sinus susceptibility artifact exists, as well as near the surgical site. The third row demonstrates a very different mask based on a 0.5% BOLD signal intensity change (SNR > 164). The lower level of BOLD change may be expected in patients with disease. The lower 2 rows are based on SNR, statistical confidence, and BOLD signal intensity changes, whereas the first row is based on the SIM, a number that has very little meaning.<sup>1</sup>

I am encouraged that the authors are concerned about the impact of image quality, artifacts, and signal intensity voids on the interpretation of clinical fMRI and have done some excellent work to illuminate this problem. We should, however, proceed carefully when developing a method to demonstrate confidence in the activation maps. Using an arbitrary method may “mask” the clinical utility of BOLD imaging.

Todd Parrish  
Department of Radiology  
Northwestern University Medical School  
Chicago, Ill

## References

1. Strigel RM, Moritz CH, Haughton VM, et al. **Evaluation of a signal intensity mask in the interpretation of functional MR imaging activation maps.** *AJNR Am J Neuroradiol* 2005;26:578–84
2. Parrish TB, Gitelman DR, LaBar KS, et al. **Impact of signal-to-noise on functional MRI.** *Magn Res Med* 2000;44:925–32
3. LaBar KS, Gitelman DR, Mesulam MM, et al. **Impact of signal to noise on functional MRI of the human amygdala.** *Neuroreport* 2001;12:3461–64

## Reply:

We thank Dr. Parrish for his comments on the relationship of susceptibility and signal intensity-to-noise ratio (SNR) for confidence levels in clinical functional MR imaging (fMRI). We welcome the discussion of these issues and laud him for his comprehensive investigation of the effects of temporal SNR on blood oxygen-level dependent (BOLD) time course analyses.<sup>1</sup>

The statements and example of a signal intensity map (SIM) that Parrish includes in his letter, however, do not match our experience. In our study, each SIM threshold was individually matched to the patient's echo-planar imaging (EPI) data, thus eliminating the possi-

bility for errors incurred by use of an arbitrary threshold applied across all datasets.<sup>2</sup> In our experience, as demonstrated by the examples for SIM formation in Figs 1–3 of our article, SIM is sensitive to regions of signal intensity loss produced by magnetic susceptibility effects when conventional echo-planar BOLD imaging is used. In all of our cases, EPI susceptibility effects in regions of frontal and basilar sinuses were delineated by the SIM. The intent of our report was to evaluate the SIM as an indication of susceptibility-induced artifact upon the interpretation of clinical fMRI mapping. These susceptibility-induced artifacts are substantially stable during the course of a fMRI time series acquisition. Therefore, within this limited assessment, the static SIM provides an adequate means for evaluation. A version of the SIM is relatively easy to produce on a clinical system and thus offers widespread utility to fMRI users.

Parrish et al<sup>1</sup> have applied the temporal nature of the fMRI acquisition to further evaluation of BOLD sensitivity. We appreciate the importance of their report and encourage fMRI users to become familiar with the significance of their findings. Temporal SNR measurements provide information about the BOLD signal intensity stability that is not contained within a static SIM, and indeed it is our practice to produce both types of signal intensity evaluation maps for our fMRI studies.

We regret any misunderstanding that might have led Dr. Parrish to question our report on the utility of a SIM. We are gratified by the forum for discussion of these issues, particularly when the opportunity leads toward increased awareness of limitations and capabilities for clinical fMRI.

Chad Moritz  
Roberta Strigel  
Howard Rowley  
Victor Haughton  
Department of Radiology  
University of Wisconsin  
Madison, Wis

## References

1. Parrish TB, Gitelman DR, LaBar KS, et al. **Impact of signal-to-noise on functional MRI.** *Magn Reson Med* 2000;44:925–32
2. Strigel RM, Moritz CH, Haughton VM, et al. **Evaluation of a signal intensity mask in the interpretation of functional MR imaging activation maps.** *AJNR Am J Neuroradiol* 2005;26:578–84

## Erratum

Due to a translation error, Chung Hwan Baek's name was misspelled in the published list of authors for the article “Nodular Fasciitis in the Head and Neck: CT and MR Imaging Findings” in the November/December 2005 issue. The correct author list should be:

Sung Tae Kim, Hyung-Jin Kim, Sun-Won Park, Chung Hwan Baek, Hong Sik Byun, and Young Mo Kim. (*AJNR Am J Neuroradiol* 2005; 26:2617–23.)