

Generic Contrast Agents

Our portfolio is growing to serve you better. Now you have a *choice*.



[VIEW CATALOG](#)

AJNR

Perspectives

Alex Lindqwister

AJNR Am J Neuroradiol 2020, 41 (10) 1759

doi: <https://doi.org/10.3174/ajnr.P0107>

<http://www.ajnr.org/content/41/10/1759>

This information is current as
of May 15, 2025.



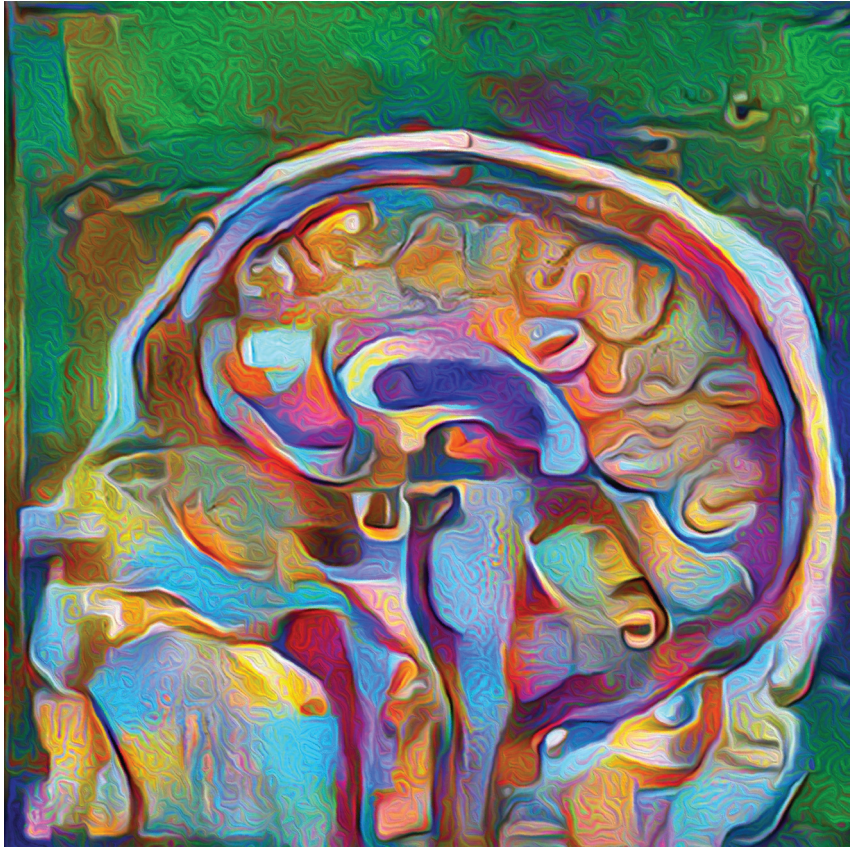

Title: Dx: Dermoid Cyst. The future of radiology will be profoundly augmented by artificial intelligence; as imaging specialists, it is imperative that we understand how these techniques will enhance our ability to draw meaningful conclusions from studies. As a medical student interested in neuroimaging and machine learning, I came across multiple visually appealing cases. I used a neural network style transfer technique to apply the stylistic motifs of pre-existing art with the cases I read. The rendered image is a sagittal T1 view of a ruptured dermoid cyst merged, with permission from the artist, with *Cat Lover #3* by Marlina Vera.

Alex Lindqwister, Geisel School of Medicine at Dartmouth, Hanover, New Hampshire