

Generic Contrast Agents

Our portfolio is growing to serve you better. Now you have a *choice*.



[VIEW CATALOG](#)

AJNR

Celebrating 35 Years of the AJNR: July 1987 edition

AJNR Am J Neuroradiol 2022, 43 (7) 1077

doi: <https://doi.org/10.3174/ajnr.P6843>

<http://www.ajnr.org/content/43/7/1077.citation>

This information is current as
of May 8, 2025.

Celebrating 35 Years of the AJNR

July 1987 edition

An Early CT Sign of Ischemic Infarction: Increased Density in a Cerebral Artery

Barry D. Pressman¹
E. James Tourje²
Joseph R. Thompson²

The diagnosis of ischemic cerebral infarction by CT usually is not possible until after the event. A sign that allows earlier diagnosis is increased density in a middle cerebral artery or one of its major branches visible on the initial patients subsequently clinically proven to have suffered a cerebrovascular event. Three cases angiographically confirmed the presence of embolus or thrombus on the CT scans. In several cases subsequent CT scans showed the density thereby confirming its nature as thrombus or embolus. Recognition of it allows earlier diagnosis of ischemic infarction, which may be important in appropriate therapeutic regimen.

The early diagnosis of ischemic infarction by CT depends on the often subtle changes of reduced attenuation and slight mass effect of cerebral infarction that may be present shortly after the ictus is seen in a major cerebral artery. Gacs et al. [3] reported this finding in a study, and they considered it most likely secondary to intraluminal clot.

We have found this sign to be useful in the early recognition of no cerebral infarction. It has been seen in a number of patients in the first ictus, and frequently it is the only CT finding or is an important finding in association with other subtle changes of infarction.



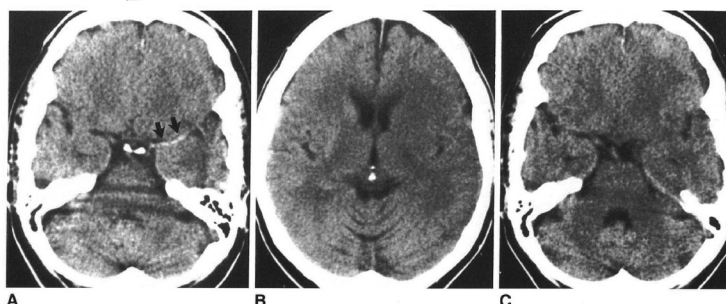

This article appears in the July/August 1987 issue of AJNR and the September 1987 issue of AJR.

Received June 25, 1986; accepted after revision January 13, 1987.

Presented at the annual meeting of the American Society of Neuroradiology, New Orleans, February 1985.

¹Department of Radiology, Cedars-Sinai Medical Center, 8700 Beverly Blvd., Los Angeles, CA 90048. Address reprint requests to B. D. Pressman.

²Department of Radiology, Loma Linda University Medical Center, 11234 Anderson Drive, Loma Linda, CA 92350.

AJNR 8:645-648, July/August 1987
0195-6108/87/0604-0645
© American Society of Neuroradiology

Carotid Cavernous Fistulae: Indications for Urgent Treatment

Van V. Halbach¹
Grant B. Hieshima¹
Randall T. Higashida¹
Murray Reicher²

Angiographic and clinical data from 155 patients with carotid cavernous fistulae were retrospectively reviewed to determine angiographic features associated with risk of morbidity and mortality. These features included presence of a large varix of the cavernous sinus, venous drainage to cortical veins, an venous outflow pathways distant from the fistula. Clinical signs and characterized a hazardous carotid cavernous fistula included increased pressure, rapidly progressive proptosis, diminished visual acuity, transient ischemic attacks. Cortical venous drainage from the carotid is secondary to occlusion or absence of the normal venous outflow pathway associated with signs and symptoms of increased intracranial pressure a risk of intracerebral hemorrhage. Angiographic demonstration of a varix, with extension of the sinus into the subarachnoid space, is associated with increased risk of fatal subarachnoid hemorrhage. Identification of these features provides a basis for making decisions about treatment.



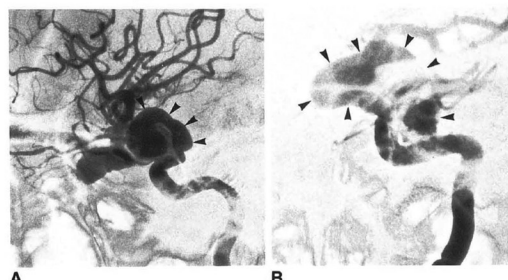

Carotid cavernous fistulae (CCFs) are spontaneous or acquire between the carotid artery and the cavernous sinus, and can be direct or indirect. Direct connections between the internal carotid artery and sinus may occur as a consequence of trauma, ruptured intracavernous aneurysms, collagen deficiency syndromes, arterial dissection, fibromuscular dysplasia, and direct surgical trauma [1-10]. Indirect fistulae are usually supplied from dural branches of the external carotid artery but can be supplied from dural branches of the internal carotid artery. Although the cause is often unknown, factors associated with the development of indirect fistulae include pregnancy, sinusitis, trauma, surgical procedures, and cavernous sinus thrombosis. Symptoms caused by CCFs are related to their size, duration, location, adequacy and route of venous drainage, and presence of arterial and venous collaterals [11].

Surgical and angiographic techniques that have been described for the closure of CCFs include carotid occlusion; trapping procedures; direct surgical exposure and closure; and embolization with muscle, glue, thrombus, wires, and, more recently, detachable balloons [12-19].

Unfortunately, the natural history of CCFs is incompletely understood. Spontaneous closure, which is more common in indirect than direct CCFs, as well as closure following diagnostic angiography, has been documented by Seeger et al. [20]. Carotid compression therapy has been successful in closure of 17% of direct and 30% of indirect CCFs [21]. While aggressive forms of therapy may be successful in closure of CCFs, no technique is without risk. Ideally, the decision to institute a potentially hazardous treatment should be based on full understanding of the disease's natural history.

To identify those patients whose poor natural history mandated the need for emergent or aggressive therapy, we evaluated the angiographic and clinical data from 155 patients with CCFs. The delineation of high-risk features enables rational choices to be made regarding the timing and method of treatment.

This article appears in the July/August 1987 issue of AJNR and the September 1987 issue of AJR.

Received August 20, 1986; accepted after revision December 31, 1986.

¹Department of Diagnostic and Interventional Neuroradiology, UCSF Medical Center, San Francisco, CA 94143. Address reprint requests to V. V. Halbach.

²Department of Radiology, UCLA Medical Center, Los Angeles, CA 90024.

AJNR 8:627-633, July/August 1987
0195-6108/87/0604-0627
© American Society of Neuroradiology