

Are your **MRI contrast agents** cost-effective?

Learn more about generic **Gadolinium-Based Contrast Agents**.



**FRESENIUS
KABI**

caring for life

AJNR

**Enlargement of the Internal Auditory Canal
and Associated Posterior Fossa Anomalies in
PHACES Association**

D.E. Meltzer, F. Blei, C.D. Robson and R.A. Holliday

AJNR Am J Neuroradiol published online 9 July 2015
<http://www.ajnr.org/content/early/2015/07/09/ajnr.A4395>

This information is current as
of June 2, 2024.

Enlargement of the Internal Auditory Canal and Associated Posterior Fossa Anomalies in PHACES Association

D.E. Meltzer, F. Blei,  C.D. Robson, and R.A. Holliday

SUMMARY: We noted enlargement of the internal auditory canal in several of our patients with posterior fossa malformations, hemangiomas, arterial anomalies, cardiac defects, eye abnormalities, and sternal or supraumbilical defects (PHACES) association and hence evaluated children with PHACES for the presence of an enlarged internal auditory canal and potential associated findings, including infantile hemangioma within the internal auditory canal, to understand the genesis of this enlargement. We reviewed our records to identify children with PHACES association who had been evaluated with MR imaging at our institutions. Imaging was reviewed for abnormal enhancement in the internal auditory canal, internal auditory canal enlargement, cerebellar hypoplasia, prominence of the petrous ridge, and deformity of the calvarium. We raise the possibility of an association between enlargement of the internal auditory canal in PHACES and a generalized malformation of the posterior fossa with cerebellar and calvarial hypoplasia.

ABBREVIATIONS: IAC = internal auditory canal; PHACES = posterior fossa malformations, hemangiomas, arterial anomalies, cardiac defects, eye abnormalities, and sternal or supraumbilical defects

Posterior fossa malformations, hemangiomas, arterial anomalies, cardiac defects, eye abnormalities, and sternal or supraumbilical defects compose the PHACES association.^{1,2} The regional facial infantile hemangiomas of PHACES association are frequently associated with ipsilateral cerebellar hypoplasia and ipsilateral anomalies of the intracranial internal carotid artery.^{3,4} More recently, attention has been drawn to the incidence of intracranial hemangiomas, especially in the internal auditory canal (IAC) and cerebellopontine angle cistern.⁵⁻⁸ The purpose of this study was to document the incidence and imaging appearance of anomalies of the IAC and the potential for associated posterior fossa anomalies in patients with PHACES association.

CASE SERIES

The index patient was a 25-year-old woman who presented with chronic hearing loss and a history of a facial hemangioma in infancy. Initial temporal bone CT revealed a funnel-shaped config-

uration of the prominent left IAC, prominence of the left posterior petrous ridge, hypoplasia of the left occipital bone, and findings consistent with a persistent left stapedia artery (Fig 1). Subsequent MR imaging demonstrated left cerebellar hypoplasia, enlargement of the left IAC, and an asymmetrically prominent left retrocerebellar CSF space (Fig 2). No abnormal enhancement was observed in the IAC or posterior fossa.

Subsequent review of clinical data bases at 2 institutions identified 44 patients (37 male, 7 female) diagnosed with PHACES association who underwent diagnostic MR imaging of the brain between 2003 and 2012. Institutional review board approval was obtained from the 2 participating institutions for this retrospective review. A neuroradiologist with 9 years of experience and a pediatric neuroradiologist with 20 years of experience performed a consensus review of MR imaging examinations of the brain from pediatric patients with an established diagnosis of PHACES association based on accepted clinical criteria.

MR imaging techniques varied slightly among the patients, depending on the location of their scans and whether the brain examinations were modified for inclusion of imaging of the face to evaluate facial hemangiomas. Typically, axial T2-weighted images were obtained by using an FSE or TSE technique at section thicknesses ranging from 2.5 to 5 mm, with a 0- or 1-mm gap. Multiplanar postgadolinium T1-weighted images were acquired at a 3- to 5-mm section thickness with a 0- or 1-mm gap, with or without a fat-saturation technique. All MR imaging studies were evaluated for asymmetric caliber or contour of the IAC, intracanalicular enhancement, cerebellar asymmetry, and asymmetric

Received December 31, 2013; accepted after revision March 17, 2015.

From the Department of Radiology (D.E.M., F.B.), St. Luke's-Roosevelt Hospital Center, New York, New York; Department of Radiology (C.D.R.), Boston Children's Hospital/Harvard Medical School, Boston, Massachusetts; Vascular Birthmark Institute of New York (F.B.), New York, New York; and New York Eye and Ear Infirmary (R.A.H.), New York, New York.

Paper previously presented as an electronic poster at: American Society of Neuro-radiology Annual Meeting and the Foundation of the ASNR Symposium, May 18-23, 2013; San Diego, California.

Please address correspondence to Daniel E. Meltzer, MD, Roosevelt Hospital, 1000 Tenth Ave, Suite 4C-12, New York, NY 10019; e-mail: dmeltzer@chpnet.org

<http://dx.doi.org/10.3174/ajnr.A4395>

size or morphology of the petrous and occipital bones (Fig 3). All abnormal findings were classified as ipsilateral or contralateral to the patients' facial hemangiomas (Fig 4).

Nineteen of 44 (43%) cases demonstrated unilateral funnel-

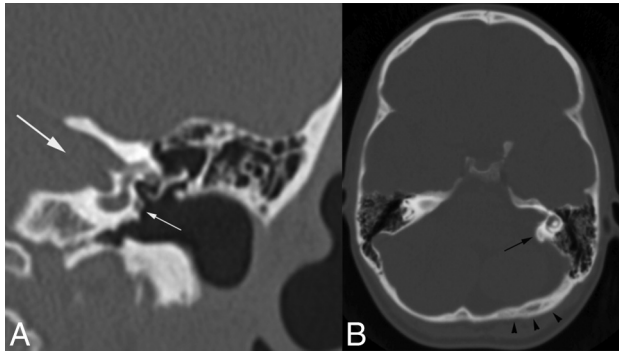

FIG 1. Coronal CT image of the left temporal bone (A) shows a prominent IAC (*large white arrow*) and a persistent stapedial artery (*small white arrow*). Axial CT image of the head (B) shows prominence of the left posterior petrous ridge (*black arrow*) and a relatively flattened, slightly thickened ipsilateral occipital calvarium (*arrowheads*).

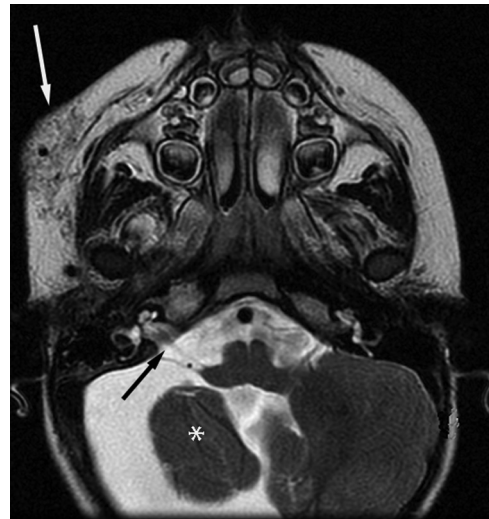

FIG 4. A 26-month-old girl. Axial T2-weighted image shows a right facial hemangioma (*white arrow*), ipsilateral to the enlarged right IAC (*black arrow*), and cerebellar hypoplasia (*asterisk*).

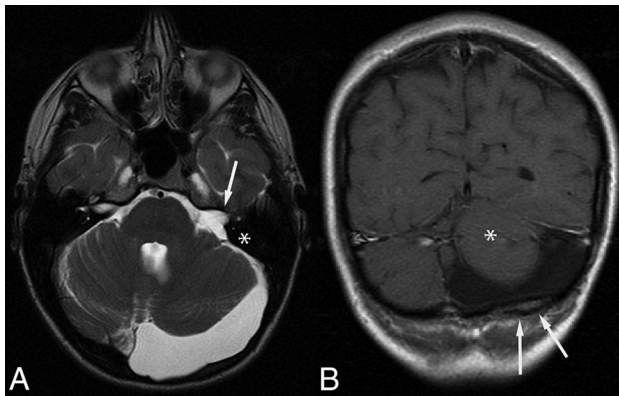

FIG 2. MR imaging of the same adult patient as in Fig 1. Axial T2-weighted image (A) shows prominent CSF in the left posterior fossa, enlarged left IAC (*white arrow*), and prominence of the posterior petrous ridge (*asterisk* in A). B, Coronal postcontrast T1-weighted image. The left cerebellum is hypoplastic (*asterisk* in B), and there is subtle calvarial deformity with focal thickening of the diploic space (*arrows* in B).

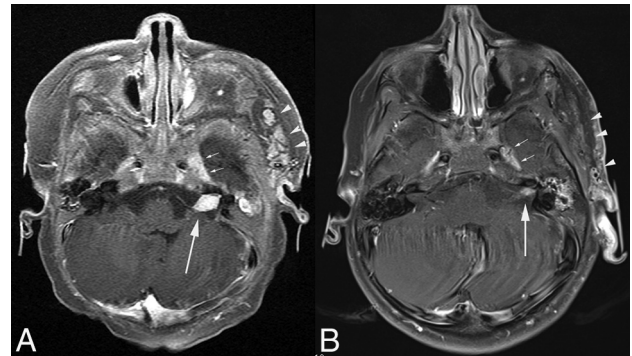

FIG 5. A 4-month-old girl. Axial postcontrast fat-suppressed T1-weighted images show an enhancing mass in the left IAC (*arrow* in A), which markedly diminishes in size on follow-up imaging at 3 years of age (*arrow* in B). Note the ipsilateral left facial and preauricular hemangioma, which similarly involutes (*arrowheads* in A and B). Note also mild prominence of the left cavernous sinus, thought to harbor an additional small hemangioma (*small arrows* in A and B). Minimal left cerebellar hypoplasia was better demonstrated on T2-weighted images (not shown).

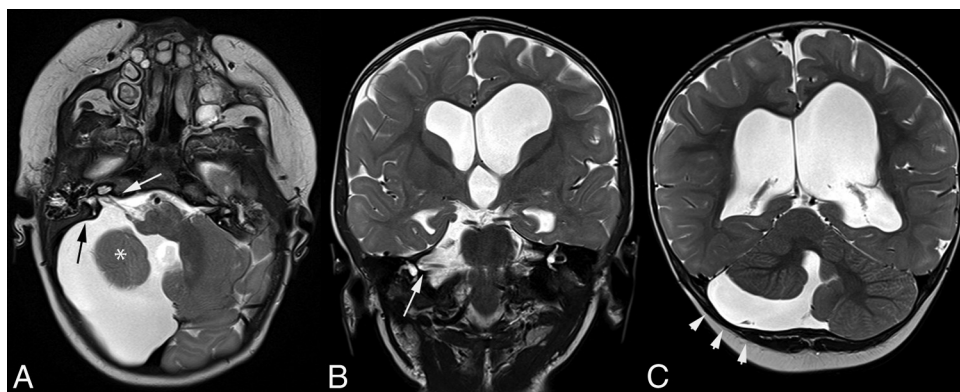

FIG 3. A 6-month-old girl. Axial (A) and coronal (B) T2-weighted images show unilateral enlargement and downsloping of the right IAC (*white arrows*). Note ipsilateral cerebellar hypoplasia (*asterisk* in A) and prominence of the posterior petrous ridge (*black arrow*). Additional coronal T2-weighted image (C) shows mild occipital calvarial flattening (*arrowheads*) ipsilateral to the cerebellar hypoplasia.

shaped IAC enlargement; this group of 19 patients included 16 female and 3 male patients between 8 days and 18 years of age (average age, 40 months) at the time of initial MR imaging. IAC enlargement was ipsilateral to the facial hemangioma in 17/19 patients and contralateral in 1/19. One patient with enlargement of the left IAC had bilateral facial hemangiomas.

Fifteen of 19 patients with unilateral IAC enlargement underwent contrast-enhanced thin-section imaging through the posterior fossa during the first 3 years of life. Of the remaining 4 patients, 3 were initially imaged with intravenous contrast at ages 8, 17, and 18 years. One neonate did not receive intravenous contrast.

Of the 15 patients in whom MR imaging was performed with



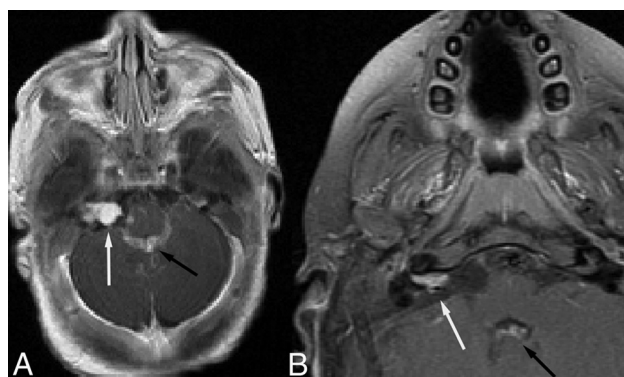

FIG 6. A 3-month-old boy. *A*, Axial postcontrast T1-weighted image shows an enhancing mass in the right IAC (white arrow). There is also abnormal enhancement in the fourth ventricle (black arrow), suspicious for an additional hemangioma. *B*, Fifteen-month follow-up imaging of the same patient. Fat-suppressed T1-weighted image shows diminished enhancement in the right IAC (white arrow). The previously seen enhancement in the fourth ventricle is also less conspicuous, beginning to resemble normal choroidal enhancement (black arrow). The cerebellum appears normal.

contrast during the first 3 years of life, 6 had avidly enhancing IAC masses consistent with hemangiomas. Asymmetric IAC enhancement without a discrete mass was identified in 1 patient. Follow-up studies were available on 4 of these 7 patients, all of which demonstrated resolution of enhancement or reduction in lesion size (Fig 5). IAC enhancement was ipsilateral to the facial hemangioma in 7/7 patients. Resolution of IAC enhancement appeared to parallel resolution of the facial hemangiomas.

In 2 of the 7 patients with IAC enhancement, there was also abnormal enhancement within the fourth ventricle, consistent with an additional intracranial hemangioma. Involution of this enhancement also paralleled the involution of the facial hemangioma (Fig 6).

Of the 7 patients with IAC enhancement, 6 demonstrated prominence of the ipsilateral posterior petrous ridge, 5 had ipsilateral cerebellar hypoplasia, and 5 had a deformity of the ipsilateral occipital bone.

Of the 12 patients without documented IAC enhancement, 10 demonstrated prominence of the ipsilateral posterior petrous ridge, 11 had ipsilateral cerebellar hypoplasia, and 11 had a deformity of the ipsilateral occipital bone.

Overall, 13/19 patients demonstrated a combination of enlargement of the IAC, ipsilateral cerebellar hypoplasia, prominence of the ipsilateral posterior petrous ridge, and deformity of the ipsilateral occipital bone.

The findings discussed above are summarized in the Table.

DISCUSSION

Approximately 36% of the pediatric patients with enlarged IACs imaged with contrast-enhanced MR imaging during the first 3 years of life had abnormal IAC enhancement indicating the presence of an ipsilateral IAC hemangioma. The percentage increased to 70% of patients when imaging was performed during the first year of life.

One limitation to the detection of IAC hemangioma is the requirement of MR imaging during infancy with intravenous contrast and thin-section, high-resolution T1-weighted images through the IAC. In 1 patient, the examination during infancy was performed without sedation, following feeding and swaddling, and contrast was not administered. In another, the initial facial lesion was mistaken for a port-wine stain, and imaging before 2 years of age was performed for evaluation of possible Sturge-Weber syndrome. Eight patients underwent initial imaging beyond infancy, at which time any intracranial hemangioma would presumably have involuted.

Eighty-four percent of patients with IAC enlargement had ipsilateral prominence of the petrous ridge, 79% had ipsilateral cerebellar hypoplasia, and 79% had ipsilateral abnormality of the over-

Posterior fossa anomalies in 19 patients with PHACES with IAC enlargement

Age at Initial MRI	Sex	IAC Enhancing	Posterior Petrous Prominence	Cerebellar Hypoplasia	Occipital Bone	Side of Facial Hemangioma
3 mo	F	Yes ^a	Yes	Yes	Smaller	Ipsilateral
1 mo	F	Yes ^a	Yes	No	No	Ipsilateral
2 mo	F	Yes ^a	Yes	No	No	Ipsilateral
4 mo	F	Yes ^a	Yes	Yes	Smaller	Ipsilateral
38 d	M	Yes	No	Yes	Larger	Ipsilateral
9 mo	F	Yes	Yes	Yes	Smaller	Ipsilateral ^b
29 mo	M	Yes	Yes	Yes	Smaller	Ipsilateral
24 mo	F	No	Yes	Yes	Smaller	Ipsilateral
18 mo	M	No	Yes	Yes	Smaller	Ipsilateral
15 mo	F	No	Yes	Yes	Deformed	Contralateral
4 mo	F	No	Yes	Yes	Smaller	Ipsilateral
24 mo	F	No	Yes	Yes	Smaller	Ipsilateral
21 d	F	No	Yes	Yes	Larger	Ipsilateral
32 d	F	No	Yes	Yes	Larger	Ipsilateral
18 y	F	No	Yes	Yes	Smaller	Ipsilateral
8 y	F	NA	No	Yes	Smaller	Ipsilateral
13 y	F	NA	Yes	Yes	Deformed	Ipsilateral
17 y	F	NA	No	No	No	Ipsilateral
8 d	F	NA	Yes	Yes	Larger	Ipsilateral

Note:—NA indicates that the patient did not receive intravenous contrast.

^a Enhancement involuted on subsequent study.

^b Facial hemangioma was bilateral.

lying calvarium. Sixty-eight percent of the patients with IAC enlargement had all 3 of these findings. This result would suggest that the enlarged IAC may be part of a spectrum of related posterior fossa abnormalities in a subset of patients with PHACES association, possibly due to abnormal embryogenesis, but 28% of patients with IAC enhancement did not have cerebellar hypoplasia or occipital deformities.

All 19 patients with IAC enlargement had segmental facial hemangiomas as expected in PHACES association. All except 1 of the facial hemangiomas were ipsilateral to their posterior fossa anomalies, consistent with the prevailing theories regarding the underlying pathogenesis of conditions such as PHACES association. PHACES is an example of a metamereric association, similar to other entities such as cerebrofacial venous metamereric syndromes and cerebrofacial arteriovenous metamereric syndromes. These syndromes share an underlying etiology related to the cephalic migration of neural crest cells.⁹⁻¹¹

Cerebrofacial venous metamereric syndromes and cerebrofacial arteriovenous metamereric syndromes tend to have an axial, segmentally arranged distribution of lesions, with lesions in a single metamere. In contrast, the anomalies in PHACES (sternal, aortic, arterial, ocular, and posterior fossa) suggest a longitudinal dysfunction in the migration of the cephalic neural crest cells. Krings et al⁹ suggested that the association between hemangiomas of the cerebellopontine angle and ipsilateral agenesis of the ICA indicates links between migrational aberrations affecting the third aortic arch, the third branchial arch, and the rhombencephalon.

Although the presence or absence of a hemangioma in the IAC or cerebellopontine angle cistern could be incidental to the other posterior fossa findings described, a hemangioma in this region occurs with a frequency that suggests, at least in some cases, a causal relationship. In addition, the demonstration of unilateral cerebellar hypoplasia with ipsilateral funnel-shaped IAC enlargement later in childhood or in adulthood may be helpful in suggesting a diagnosis of PHACES association. This finding is useful in distinguishing PHACES association from other causes of cerebellar hypoplasia. Detection of fetal cerebellar hypoplasia, particularly when unilateral, should prompt consideration of PHACES association in the differential diagnosis. A diagnosis of PHACES association should prompt questioning about a history of prior regional infantile hemangioma and a critical assessment with MR imaging and MRA for associated intracranial arterial anomalies and/or steno-occlusive disease.

CONCLUSIONS

We demonstrate a high incidence of funnel-shaped IAC enlargement in patients with PHACES association, and many of these patients were found to have hemangiomas within the enlarged

IAC, particularly when scanned with contrast-enhanced MR imaging during the first year of life. Those patients with IAC enlargement, in the presence or absence of an enhancing mass, have a high incidence of abnormalities of the petrous bone, occipital bone, or cerebellum. The results raise the possibility that the enlarged IAC in PHACES is related to a generalized malformation of the osseous components of the posterior fossa, in association with cerebellar hypoplasia and sometimes with IAC hemangioma. Unilateral enlargement of the IAC in an adult patient without an apparent mass in the IAC should prompt questioning and evaluation for possible PHACES association.

Disclosures: Caroline D. Robson—UNRELATED: Royalties: Amirsys, Comments: Editor and content author. Francine Blei—UNRELATED: Consultancy: Pierre Fabre, Comment: Medical Advisory Board; Grants/Grants Pending: Pierre Fabre,* Comments: Burden of Disease (Infantile Hemangiomas) Study. *Money paid to the institution.

REFERENCES

1. Frieden IJ, Reese V, Cohen D. **PHACE syndrome: the association of posterior fossa brain malformations, hemangiomas, arterial anomalies, coarctation of the aorta and cardiac defects, and eye abnormalities.** *Arch Dermatol* 1996;132:307-11
2. Metry D, Heyer G, Hess C, et al; PHACE Syndrome Research Conference. **Consensus statement on diagnostic criteria for PHACE syndrome.** *Pediatrics* 2009;124:1447-56
3. Oza VS, Wang E, Berenstein A, et al. **PHACES association: a neuro-radiologic review of 17 patients.** *AJNR Am J Neuroradiol* 2008;29:807-13
4. Hess CP, Fullerton HJ, Metry DW, et al. **Cervical and intracranial arterial anomalies in 70 patients with PHACE syndrome.** *AJNR Am J Neuroradiol* 2010;31:1980-86
5. Judd CD, Chapman PR, Koch B, et al. **Intracranial infantile hemangiomas associated with PHACE syndrome.** *AJNR Am J Neuroradiol* 2007;28:25-29
6. Poetke M, Frommelt T, Berlien HP. **PHACE syndrome: new views on diagnostic criteria.** *Eur J Pediatr Surg* 2002;12:366-74
7. Kim DH, Choi JH, Lee JH, et al. **PHACE association with intracranial, oropharyngeal hemangiomas, and an atypical patent ductus arteriosus arising from the tortuous left subclavian artery in a premature infant.** *Korean J Pediatr* 2012;55:29-33
8. Duffy KJ, Runge-Samuels C, Bayer ML, et al. **Association of hearing loss with PHACE syndrome.** *Arch Dermatol* 2010;146:1391-96
9. Krings T, Geibprasert S, Luo CB, et al. **Segmental neurovascular syndromes in children.** *Neuroimaging Clin N Am* 2007;17:245-58
10. Bhattacharya JJ, Luo CB, Suh DC, et al. **Wyburn-Mason or Bonnet-Dechaume-Blanc as cerebrofacial arteriovenous metamereric syndromes (CAMS): a new concept and a new classification.** *Interv Neuroradiol* 2001;7:5-17
11. Ramli N, Sachet M, Bao C, et al. **Cerebrofacial venous metamereric syndrome (CVMS) 3: Sturge-Weber syndrome with bilateral lymphatic/venous malformations of the mandible.** *Neuroradiology* 2003;45:687-90